

PROFORMA

- | | |
|--|---|
| 1- Full name of the Officer
(In Capital Letter) | : SUNIL KUMAR-I |
| 2- Father's Name | : LATE SRI BALRAM SINGH |
| 3- Date of Birth | : 05.01.1969 |
| 4- Home Town with address | : Village & Post-RONDA,
Distt.-Bulandshahar, U.P. |
| 5- Qualification | : LL.B. |
| 6- Designation with present
place of posting | : Spl. Judge, SC/ST
(Prev. of Atroci.) Act,
Moradabad |
| 7- Basic Pay(At present) | : 1,88,990/- |
| 8- Date of appointment/promotion
in U.P. Higher Judicial Services/
U.P. Nyayik Sewa. | :22.12.2003 in U.P. Judicial
Service & 06.10.2015 in U.P.
HJS Under Rule 22(1). |
| 9- Previous deputation, if any | : None. |
| 10- Name of the Deputation post | : Judicial Member Commercial
Tax Tribunal, Ghaziabad Only. |

Date-07.12.2023

Sunil
07/12/2023
Signature of the Officer

Note- Kindly consider this application only for Commercial Tax Tribunal at Ghaziabad, not for other benches.

प्रेषक,

सुनील कुमार-I,
विशेष न्यायाधीश,
एस0सी0/एस0टी0 (पी0ए0) एक्ट,
मुरादाबाद,

सेवा में,

श्रीमान महा निबन्धक,
माननीय उच्च न्यायालय,
इलाहाबाद,

द्वारा- श्रीमान जनपद न्यायाधीश,
मुरादाबाद,

विषय- माननीय उच्च न्यायालय, इलाहाबाद के पत्र सं0-826/CF(B)/2023, dated : Allahabad,
November 22, 2023 के द्वारा मांगे गये विकल्प के सम्बन्ध में।

महोदय,

ससम्मान निवेदन है कि माननीय न्यायालय के उक्त पत्र के द्वारा मांगे गये विकल्प के सम्बन्ध में मेरे द्वारा न्यायिक सदस्य, वाणिज्यिक कर न्यायाधिकरण, बेंच-I, गाजियाबाद का विकल्प निर्धारित प्रारूप पर चयनित किया गया है।

प्रार्थी, जनपद न्यायालय, मुरादाबाद में विशेष न्यायाधीश, एस0सी0/एस0टी0 (पी0ए0) एक्ट के पद पर कार्यरत है। प्रार्थी का स्वास्थ्य खराब है तथा प्रार्थी गम्भीर रूप से हृदय रोग से ग्रसित है। प्रार्थी को हार्ट अटैक व हार्ट फेल भी हो चुका है। प्रार्थी कार्डिएक डेथ सरवाइवर (cardiac death survivor) है। प्रार्थी को पहली बार हार्ट अटैक होने पर फोर्टिस एस्कोर्ट हार्ट इंस्टीट्यूट, नई दिल्ली में भर्ती कराया गया, वहां प्रार्थी के दिल में दो स्टेन्ट डाले गये। अस्पताल से डिस्चार्ज होने के अगले दिन ही दोबारा गम्भीर हार्ट अटैक व हार्ट फेल होने के कारण प्रार्थी की फोर्टिस एस्कोर्ट हार्ट इंस्टीट्यूट, नई दिल्ली में कारेनरी एन्जियोग्राफी व एन्जियोप्लास्टी की गयी तथा आर्टीफिशियल पम्प (IABP) द्वारा दिल को लगभग 14 घंटे कृत्रिम रूप से चलाकर प्रार्थी को जीवित रखा गया। प्रार्थी को एक सप्ताह में दो बार गम्भीर हार्ट अटैक व हार्ट फेल होने से प्रार्थी के दिल की ब्लड पम्प करने की क्षमता (LVEF) अत्यन्त कम मात्र 20 प्रतिशत रह गयी है और तभी से प्रार्थी को जीवन-रक्षक दवाएं दी जा रही हैं तथा तभी से लगातार प्रार्थी का इलाज फोर्टिस एस्कोर्ट हार्ट इंस्टीट्यूट, नई दिल्ली में चल रहा है, जिसके लिए प्रार्थी को बार-बार फोर्टिस एस्कोर्ट हार्ट इंस्टीट्यूट, नई दिल्ली जानना पड़ता है।

अतः श्रीमान जी से कर्बद्ध प्रार्थना है कि प्रार्थी की गम्भीर बीमारी पर सहानुभूतिपूर्वक विचार करते हुए प्रार्थी की नियुक्ति न्यायिक सदस्य, वाणिज्यिक कर न्यायाधिकरण, बेंच-I, गाजियाबाद के रिक्त पद पर करने की कृपा करें, जिससे कि प्रार्थी न्यायिक कार्य के साथ-साथ अपना इलाज फोर्टिस एस्कोर्ट हार्ट इंस्टीट्यूट, नई दिल्ली से सुचारु रूप से करा सके।

सादर,

भवदीय,

दिनांक-07.12.2023

संलग्नक-

1-निर्धारित प्रारूप,
2-चिकित्सीय प्रपत्रों की छायाप्रतियां,

(सुनील कुमार-I)
विशेष न्यायाधीश,

एस.सी./एस.टी. (पी0ए0) एक्ट,
मुरादाबाद

कार्यालय, जनपद न्यायाधीश, मुरादाबाद

पत्रांक- 2316/2023

दिनांक- 07/12/2023

श्रीमान महा निबन्धक, माननीय उच्च न्यायालय,
इलाहाबाद को सादर अग्रसारित,

जनपद न्यायाधीश,
मुरादाबाद

Date: 21/10/23

Name of Patient Mr. Sunil Kumar

Reg. No. 6031260

Salient Complaints

History

Weight: 71 kg

B.P.: 110/70 mmHg

Pain Score (0-10)

BMI: Low High

Within Limits

Systemic Examination

SPO₂ - 98%

Pulse - 82/min

Echo Cardiography
Investigations Advised

Treatment Advised

Continue same

medicines as before

Aspirin CV

10mg one day

Rosuvastatin 10mg

once daily

Carvedilol 3.125mg one day

X 12 mmHg

Dr. Manoj Jethi

Consultant Sign.:

ID No.:

Date 5/08/23

Name of Patient Mr Sunil Kumar

Reg. No. _____

Weight: 73 kg

B.P.: _____

Pain Score (0-10) _____

ECG: Low High Within Limits

Systemic Examination

100/60

pulse 66/min

Investigations Advised

Continue to take
medications as usual

Investigations advised / results

↓
Dr. Anil Jolly

Treatment Advised

Consultant Sign.:

ID No.:

Date: 27/06/2023

Name of Patient MR. SUNIL KUMAR

Reg. No. 6031260

Weight: 73kg

BP: 100/60

Pain Score 0-10

SAT Low High Within Limits Sp 97%

Systemic Examination

pulse 65/min

Condition unchanged

to continue

Investigations Advised

De plat cv

(1) 10mg m duf

Investigations advised / results

(2) Romipril 1.25mg twice
(Cardiac) daily

(3) Camidocl 3.25mg once
daily

Treatment Advised

X OR ments

Amegge

Di King Jaf

Consultant Sign.:

ID No.:

Date: 25/03/2023

Name of Patient MR. SUMIL KUMAR

Reg. No. 6031260

Weight: 73 kg

B.P.: 110/70 mm/Hg

Pain Score (0-10) 0

SME: Low High Within Limits

SpO2 - 97+

PR - 87 bpm

Systemic Examination

Status quo

Investigations Advised

Continue Same

medication

Investigations advised / results

13 weeks



kneg job

Treatment Advised

As per Dr. Jaf

Dr. (Col.) VINEY JETTY
MD (Medical) DMR (Medicine)
DM (Cardiology)
Director Invasive Cardiology
Fortis Escorts Heart Institute
G-10 Road, New Delhi

Consultant Sign.:

ID No.:

TS
TE

ght

38
9

Date: 09/01/2023

Name of Patient Mr. Sunil Kumar

Reg. No. 65126

Weight: B.P.:

Pain Score (0-10)

BMI: Low High Within Limits

Systemic Examination

not done
not done

Investigations Advised

(1) Aspirin 100mg once daily

Investigations advised / results

Aspirin 100mg
Atorvastatin 10mg

Treatment Advised

(2) Rosuvastatin 10mg twice daily
(Continue)
(3) Canadarel 300mg once daily

X 300mg

Dr. Vinay Jethi

Dr. (Gt.) VINAY JETHI
MD (Medicine) DNB (Medicine)
DM (Cardiology)
Director Invasive Cardiology
Fortis Escorts Heart Institute
Okhla Road, New Delhi-110025

Consultant Sign.:

ID No.:

Date: 17/11/2022

Name of Patient MR. SUNIL KUMAR

Reg. No. 4131260

Weight:

B.P.:

Pain Score (0-10)

BMI: Low High Within Limits

Systemic Examination

NO/NO

pulse 6x/100

Investigations Advised

Being well

Investigations advised / results

Continued same

no change as before

x 3 units

Treatment Advised

Aspirin

Atorvastatin

Dr. COLVINEY JETLEY
MD (Medicine), DM (Cardiology)
Director, Invasive Cardiology
Fortis Escorts Heart Institute
Clinic Road, New Delhi-110025

Consultant Sign:

ID No.:

Date: 17/02/2022

Name of Patient MR. SUNIL KUMAR

Reg. No. 6031260

Salient Complaints

History

Weight: 71.5 kg

B.P.: 100/60

Pain Score (0-10)

BMI: Low High Within Limits

pulse 74 / min

Systemic Examination

SpO2 98%

status quo

Investigations Advised

(1) Replatt CV 10mg once daily

{ Clevidipine 7.5g
Ecosprin 75g
Atenasha 10g }

Treatment Advised

(2) Rosuvastatin 1.2g twice daily
(Cardiac)

(3) Canis delo 3.12g once daily

x 2 mths

g

~~Amegast~~

Dr. Honey Jy

Consultant Sign.:

ID No.:

Date: 07/07/2022

Name of Patient: MR. SUNIL KUMAR

Reg. No. 6031260

Weight: 71. KG BP: 100/60

Pain Score (0-10)

BM: Low High Within Limits

Systemic Examination

SpO2 - 97%
Pulse - 75/min

Investigations Advised

Investigations advised / results

- ① Aspirin 100 mg daily
- Clonidine 75 mg daily
- Ecosprin 75 mg daily
- Atorvastatin 10 mg daily

Treatment Advised

② Rosuvastatin 1.2 mg twice daily
(Continue)

③ Canideb 3.125 mg once daily

X-rays

hnezzun

Consultant Sign:

ID No.:

5

ght

10
56

Date: 13/05/2022

Name of Patient: MR. SUNIL KUMAR

Reg. No. 6031266

Weight: 71 kg

BP: 100/70

Pain Score (0-10)

HR: Low High Within Limits PULSE - 72/min

Systemic Examination

SpO2 - 95%

Investigations Advised

(1) Deplot CV 10g once daily
[Clopidogrel 75
Ecosprin 75
Atorvastatin 10g]

Investigations advised / results

(2) Dimpel 125 - twice daily
(Cardac)

(2) Carvedilol 3.125 once daily

Treatment Advised

~~X 3 Mths~~
↓
~~honey~~
or honey Jolly

Consultant Sign.:

ID No.:

Date: 26/03/22

Name of Patient MR. Sunil Kumar

Reg. No. 6031260

Weight:

BP: 64/min.

Pain Score (0-10):

AMI: Low High Within Limits

SpO2 = 95%

Systemic Examination

BP = 90/60

Investigations Advised

R
① Tab Deplatt-CV (10mg) once daily

(Clopidogrel 75mg
Ecosprin 75mg
Atorvastatin 10mg)

Investigations advised / results

② - Ramipril 1.25mg - twice daily
(Cardiac)

③ Carvedilol 3.125mg - once daily

Treatment Advised

↓
Amigo

A King Jeth

26/03/2022

Consultant Sign.:

ID No.:

5
E

or
13

Date: 26/02/22

Name of Patient Mr. SUNIL KUMAR

Reg. No. EA 31260

Weight: 71 kg

B.P.:

Pain Score (0-10)

BMI: Low High Within Limits

pulse - 67/beat

Systemic Examination

SpO₂ - 96%

100/70

- 90/60

Investigations Advised

DUS₃ (r)

to continue

(1) Aspirin

10mg one daily

Investigations advised / results

cloned 75

Aspirin 75

Atorvastatin 10g daily

Treatment Advised

(2) Rosuvastatin 1.25g twice daily
(Lodane)

(3) Clopidogrel 75mg daily

all for 2 weeks

Dr. King

Dr. King JCY

Consultant Sign.:

ID No.:

26/02/22

Date: 28/12/21

Name of Patient: MR. Sunil Kumar

Reg. No. 603/260

Salient Complaints

History

Weight: 72 kg

BP: 100/70 mm of Hg

Pain Score (0-10)

BMI: Low

High

Within Limits

Pulse - 86/min

Systemic Examination

SpO2 - 95%

Investigations Advised

• Debridement CV

(1)

10mg meto day

clopidogrel 75mg once day

Aspirin 75mg day

Atorvastatin 10mg day

Treatment Advised

• (2) Rosuvastatin 1.25mg twice day
(Cardiac)

• (3) Carvedilol 3.125mg day

all for 2 wks

↓
Signature
Consultant Sign.

ID No.:

Date 06/11/2021

06/11/2021

Name of Patient MR. SUNIL KUMAR

Weight 60 KG

BP: 90/65

Pulse Low High Within Limits

Systemic Examination

Pulse 84/min

Investigations Advised

Continue some medicines

for 03 mths

Investigations advised / results

↓
Diagnosis
Diagnosis Tally

Treatment Advised

Consultant Sign:

ID No.:

25/9/2021

Name of Patient Mr Sunil Kumar

Reg. No. _____

Weight: 68 Kg

B.P.: 90/60

Pain Score (0-10) _____

BP: Low High Within Limits

Examination

pulse 68/min

SpO₂ 99%

Investigations Advised

Continue same

medication x 3 months

Investigations advised / results

(d)

Deplak CV

10mg once daily

Clopidogrel 75mg daily

Europrin A 75mg daily

Treatment Advised

Atorvastatin 10mg daily

Ramipril 1.25mg twice daily
(Ordone)

Canidehl 3.125mg daily

all for 02 months



Consultant Sign: _____

ID No. _____

[Handwritten signature]

22/07/2021

Name of Patient MR. SUNIL KUMAR

Reg. No. 504349-1

BP: 90/60

Pain Score (0-10)

Low High Within Limits

Systemic Examination

SPO₂ = 99
HR = 68 / min

Investigations Advised

Continue same
medication x 5 mths.

Investigations advised / results

Deplat CV
10mg daily
Clonidine 75
Ezetimibe 75
Atorvastatin 10mg

Treatment Advised

Rosuvastatin 1.25 mg daily
(Continue)

Canideb 3.125 mg daily
all for 02 months

~~Dr. Honey Selly~~
Dr. Honey Selly

Consultant Sign.

ID No.:

Fortis
UTE

might

prior
sking

Date: 29/5/21

Name of Patient _____

Reg. No. _____

Salient Complaints SUNIL KUMAR

History POST COVID

19 April 21

Weight: _____ B.P.: _____ Pain Score (0-10) _____

BMI: Low High Within Limits

Systemic Examination Normal
Sense of systolic dysfunction

Investigations Advised

SpO2 99
90/m

BP - 120/80

to continue

Treatment Advised

Deplatt CV
10mg one day

(Clopidogrel 75
Ecosprin 75
Atorvastatin 10mg)

Review after 2 months Cardiac Rompun 1.25mg one day

Cardinal 3.125mg day

all for 2 months

Consultant Sign.: [Signature]
ID No.: [Signature]

Fortis

might

prior

Date:

Name of Patient Mr. Suresh Kumar

Reg. No. 6031260

Weight:

B.P.:

Pain Score (0-10):

BMI: Low High Within limits

pulse 88/mt

Systemic Examination

SpO2

BP - 110/70

Investigations Advised

Deplan CV

10mg one day

Investigations advised / results

clopidogrel 75g day

Aspirin 75g day

Statins 10g day

Treatment Advised

Cardas

Remiprid 1-25g + more
day

Camidrel 5-125g day

all for 02 months



Amisyon

Dr. Umey V. Chy

Consultant Sign.:

ID No.:

Name of Patient MR. S. M. Ramesh

Reg. No. 6031267

Weight:

B.P.:

Pain Score (0-10)

BMI: Low High Within limits

Systemic Examination

BP - 94/60

Investigations Advised

pulse - 62/min

Medicine

Investigations advised / results

- (1) Deplast CV 10mg once daily
- Clopidogrel 75mg daily
- Escopon 75mg daily
- (2) Atorvastatin 10mg daily

Treatment Advised

- (1) Cardone
- Romeprid 1.25g twice daily
- (2) Curindol 3-100mg daily

12 mths
all for 12 days 12 mths

Emergency

Dr. Ramesh

Consultant Sign.:

ID No.:

Name: SUNIL KUMAR, 52 Study Date: 24-Nov-2023 12:51 PM
 MRN: 6031260
 DOB: (dd-MMM-yy) Gender: Male
 Age:

Interpretation Summary
2D ECHO DOPPLER REPORT

HR 74 BPM

1. LV IS DILATED (6.3 / 5.2cm). APEX, IVS, ANTERIOR SEPTUM, MID ANTERIOR AND MID LATERAL WALL ARE AKINETIC. OTHER SEGMENTS ARE HYPOKINETIC. LVEF 20%. GRADE 1 DIASTOLIC DYSFUNCTION (MITRAL A>E). MITRAL E/E' >15.
2. LA IS NORMAL IN SIZE.
3. MILD MITRAL REGURGITATION.
4. NO TRICUSPID REGURGITATION JET SEEN. RV/RA SIZE AND RV SYSTOLIC FUNCTION IS NORMAL.
5. NO INTRACARDIAC MASS OR CLOT SEEN.
6. NO PERICARDIAL EFFUSION.

Left Ventricle

Dilated LV. LVEF 20%. The transmitral spectral Doppler flow pattern is suggestive of impaired LV relaxation. There are regional wall motion abnormalities as specified.

LAX	SAX	4C	2C							
I WMSI = 2.69 % Normal = 0										
5 - Cannot Interpret 1 - Normal 2 - Hypokinetic 3 - Akinetic 4 - Dyskinetic				<table border="1"> <thead> <tr> <th>Segments</th> <th>Size</th> </tr> </thead> <tbody> <tr> <td>1-2</td> <td>small</td> </tr> <tr> <td>3-5</td> <td>moderate</td> </tr> </tbody> </table>	Segments	Size	1-2	small	3-5	moderate
Segments	Size									
1-2	small									
3-5	moderate									
5 - Akinetic small										

Segment	Size
LA	normal
RA	normal
LV	normal
RV	normal

Right Ventricle

The right ventricle is normal size.

Atria

The left atrial size is normal. Right atrial size is normal.

Mitral Valve

There is mild mitral regurgitation.

Tricuspid Valve

No tricuspid regurgitation.

Aortic Valve

No aortic regurgitation is present.

Pulmonic Valve

There is no pulmonic valvular regurgitation.

Great Vessels

The aortic root is normal size.

Pericardium/Pleural

There is no pericardial effusion.

MMeds / 2D Measurements & Calculations

RVDd: 2.3 cm

LVIDd: 6.3 cm

Ao root diam: 3.3 cm

IVSd: 0.80 cm

LVIDs: 5.2 cm

ACS: 1.7 cm

IVSs: 0.80 cm

LVPWd: 0.90 cm

LA dimension: 3.4 cm

LVPWs: 1.2 cm

Doppler Measurements & Calculations

MV E max vel:

Ao V2 max:

TV V2 max:

PA V2 max:

56.0 cm/sec

117.0 cm/sec

42.0 cm/sec

93.0 cm/sec

MV A max vel:

93.0 cm/sec

MV E/A: 0.60

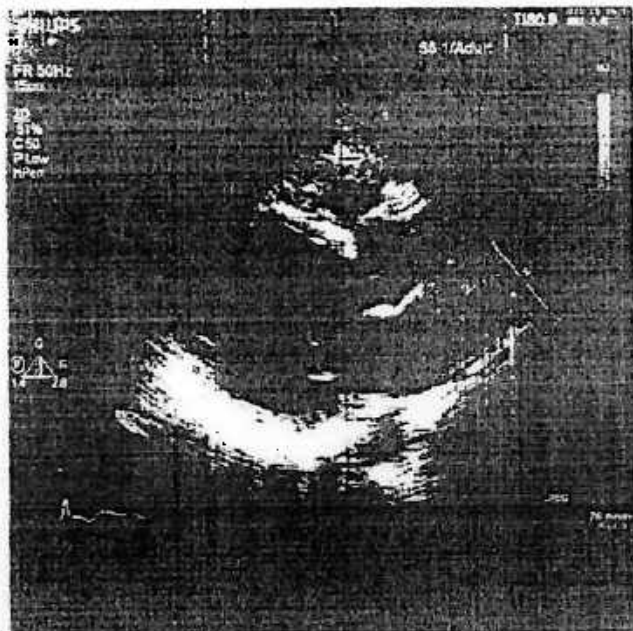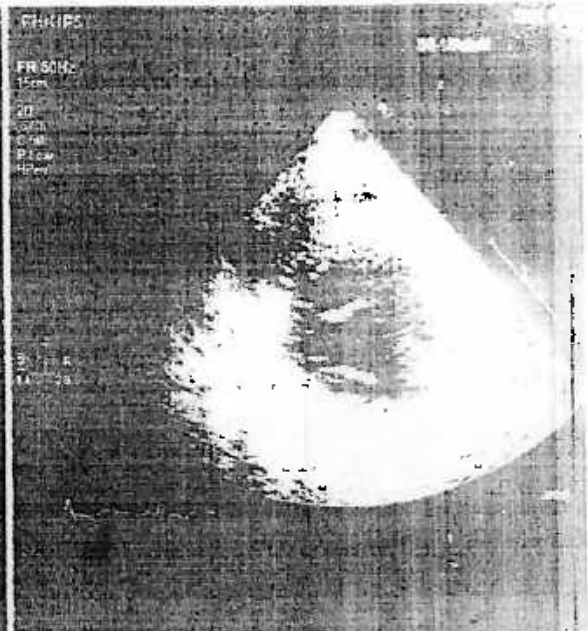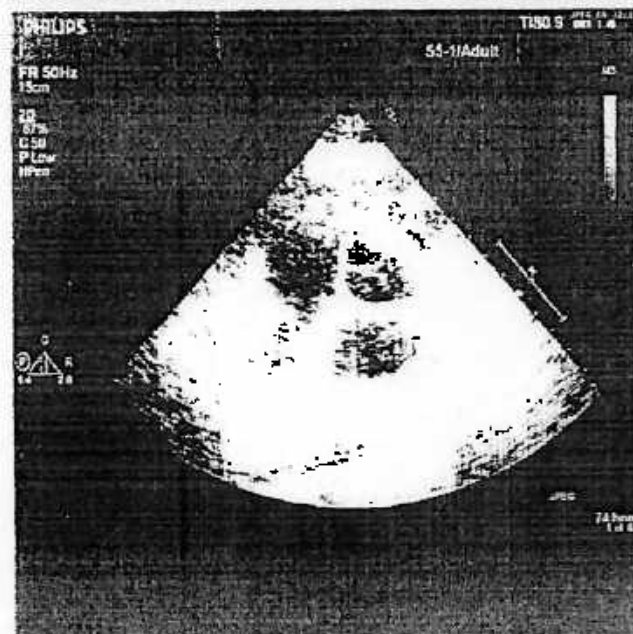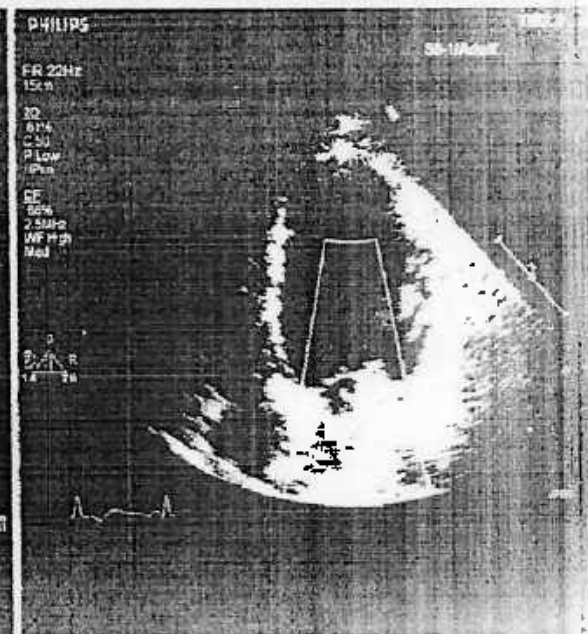

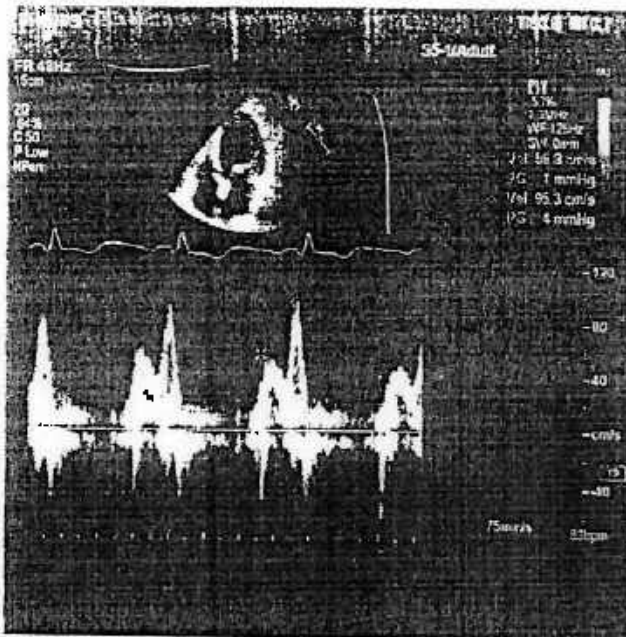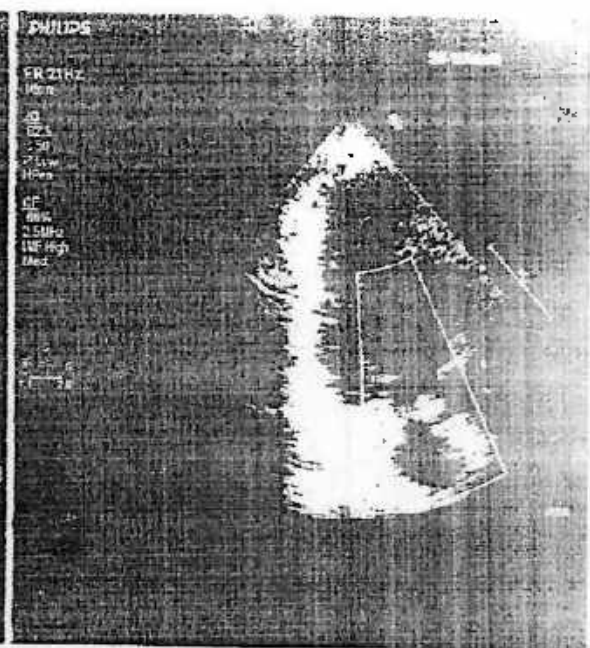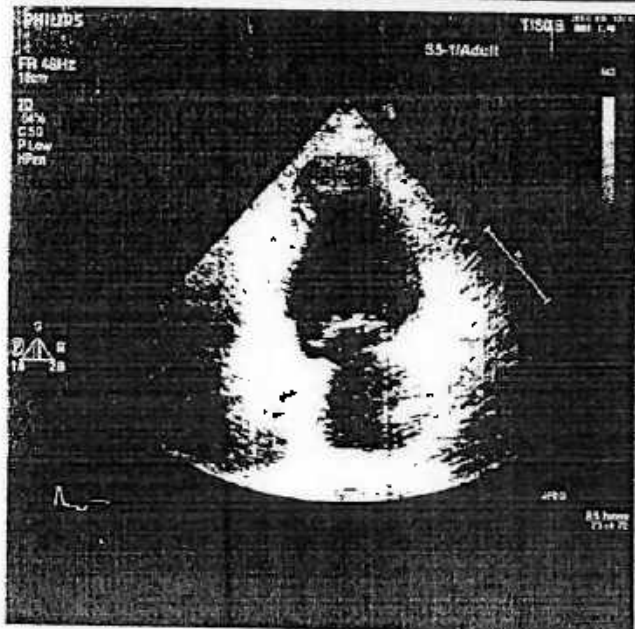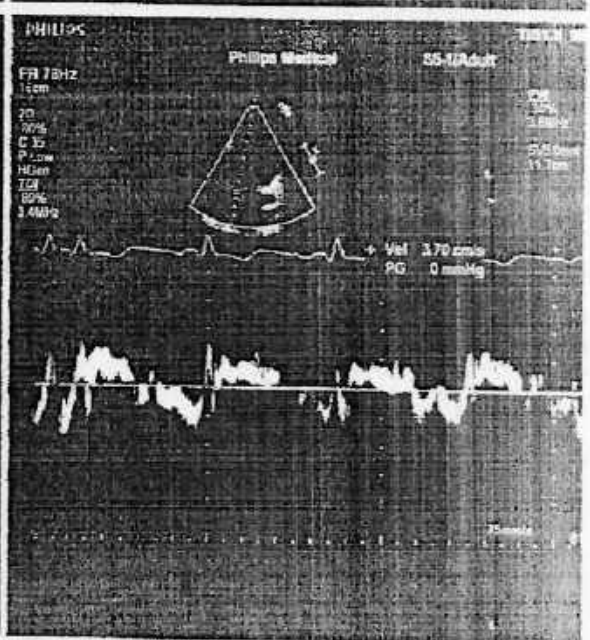

Reading Physician: _____

DR. VINAY SHARMA MD, DM(Card) Senior Consultant Non
Inv Card. 24-Nov-2020 01:16 PM

Name of Patient: MR. SUNIL KUMAR

Reg. No. _____

BP: Low High Within limits

Pain Score (0-10) _____

Physical Examination

Echocardiography

90/60

Investigations Advised

ECG 20%

70/MT

dx: (H)

Consistent with Anterior wall MI

Dr. Vijay Jolly

Investigations advised / results

The individual is a sudden cardiac death survivor. He had suffered from an ACS

STEMI Thrombolysis in 2013 from which he recovered with residual severe LV systolic

Treatment Advised

dysfunction of LVEF 20%

He will require continuous medical management throughout his life due to the severe left ventricular systolic dysfunction of LVEF 20%.

He is required to remain under continuous medical supervision of a cardiologist and to be carefully monitored.

Consultant Sign: _____
ID No. : _____

Name of Patient _____

Reg. No. _____

B.P.: _____

Low High Within limits

Physical Examination

to continue

Investigations Advised

(1) Aspirin 100mg daily
(Elopurin 75mg daily
Atorvastatin 10mg daily)

Investigations advised / results

(2) Cardiac
Aspirin 100mg daily

Treatment Advised

(2) Clopidogrel
75mg daily
all for 12 months

Flu quadrivalent

2022

dose to be given

single dose

As long as possible

Consultant Sign.:

ID No.:

Date: 26/09/2020

Fortis Escorts

Name of Patient

MR. SUNIL KUMAR

Reg. No.

00504395

Weight:

B.P.:

Pain Score 10-10

BMI: Low High Within limits

Systemic Examination

Investigations Advised

① ~~2~~ Tab Deplat G.V 10mg
once daily

(Escorbin 75mg
clopidogrel 75mg
Atorvastatin 10mg) ~~once~~
no daily

Investigations advised / results

② Cordax
Rimipril 10mg twice daily

Treatment Advised

③ Carnideb
3-10mg daily

all for 02 months



Signature
Dr. Viney Jetley
Dr. (Col) VINEY JETLEY
MD (Medicine) DNB (Medicine)
DM (Cardiology)
Director Invasive Cardiology
Fortis Escorts Heart Institute
Okhla Road, New Delhi-110026

Consultant Sign :

ID No. :

Date: 25/07/2020

Name of Patient MR. SUNIL KUMAR

Reg. No. 54349

Salient Complaints

History

Weight: BP: 110/70 Pain Score (0-10)
BMI: Low High Within limits 64/min

Systemic Examination

Investigations Advised

① Rx Tab- Deplatt CV (10mg) OD
(Ecosprin 75mg) once daily
(Clopidogrel 75mg) once daily
(Atorvastatin 10mg)

Treatment Advised

② Tab- Cardace (1.25mg) twice daily
(Ramipril)
③ Tab- Carvidilol (3.125mg) once daily

all for 02 Months

Viney Jetley
Dr. (Col) VINEY JETLEY
MD (Medicine) DNB (Medicine)
DM (Cardiology)
Director Invasive Cardiology
Fortis Escorts Heart Institute
Okhla Road, New Delhi-110025

Consultant Sign:

ID No.:

Date 13/06/2020

St Fortis Escorts

Name of Patient MR. SUNIL KUMAR

Reg. No. 504349-D

Weight: _____ BP: _____

Pain Score (0-10)

MI: Low High Within limits

Systemic Examination 110/70

Aspirin 75 +

Investigations Advised

(4)

Clopidogrel 75 +

Atorvastatin 10g daily

Investigations advised / results

1. Cardiac

Ramipril 1.25mg twice daily

Treatment Advised

2. Cardiac

125mg daily

all for 12 weeks



Miney Jetley

Consultant Sign.

ID No.:

Dr. (SO) MINEY JETLEY
MB (Medicine) DNB (Medicine)
DM (Cardiology)
Director Invasive Cardiology
Fortis Escorts Heart Institute
Okhla Road, New Delhi-110002

Date 08/03/2020

Fortis Escorts
HEALTHCARE

Name of Patient MR. SUNIL KUMAR

Reg. No. 504349

Weight :

B.P. :

Pain Score (0-10)

MI : Low High Within limits

Systemic Examination

Investigations Advised

R
Tab - Deplatel CV (10mg) OD
(Ecosprin 75mg + Clopidogrel 75mg)
+ Atorvastatin 10mg OD

Investigations advised / results

Tab Cardace (1.25mg) BID

Treatment Advised

Tab. Casvidelal
3.125mg daily

all for 12 months

(Signature)
Dr. Vinay K. Gupta
MD (Medicine) DNB (Medicine)
DM (Cardiology)
Director Invasive Cardiology
Fortis-Escorts Heart Institute
Okhla Road New Delhi-110025

Consultant Sign. :

ID No. :

Date 21/02/2020

Fortis Escorts

Name of Patient Mrs. SUNIL KUMAR

Reg No. 53334

Weight :

BP: 100/60

Pain Score (0-10)

MI: Low High Within limits

72/min

Systemic Examination

POST CARDIAC ARREST

Survivor

Severe LV systolic dysfunction

heart failure

Investigations Advised

Aortic wall NT

2.

Doppler a - 10% sig

XUS (+)

(Aspirin 75 +

clopidogrel 75)

Investigations advised / results

Aortic atherosclerosis sig

Restricted physical activity

2.

Continue

activity

Aspirin

Treatment Advised

125mg twice daily

3.

Carvedilol

all for 02 weeks

3.125mg daily

Dr. Viney Jetley

Dr. Viney Jetley

Dr. (Col.) VINEY JETLEY
MD (Medicine) DNB (Medicine)
DM (Cardiology)
Director Invasive Cardiology
Fortis Escorts Heart Institute
Okhla Road, New Delhi-110025
Consultant

ID No. :

Date 26/12/2019

12 Fortis Escor

Name of Patient MR. SUNJEL KUMAR

Reg No. 5222

Weight:

BP:

Pain Score 0-10

BMI: Low High Within limits

Systemic Examination

100/70

Investigations Advised

- (1) Deplat CV 10 mg daily
- (2) Aspirin 75 mg
- Clopidogrel 75 mg
- Atorvastatin 10 mg daily

Investigations advised / results

1. Cardiac
1.25 mg + 1 unit daily

Treatment Advised

3. Camdial
3.125 mg daily

~~Aspirin 75 mg daily~~ all for O2 units

Zole-f

~~Aspirin 75 mg daily~~

meconazole + fluind

Dr. VINAY JETLEY
 MD (Medicine) DNB (Medicine)
 DM (Cardiology)
 Director Invasive Cardiology
 Consultant ECG Heart Institute
 Gyan Ganga, New Delhi - 110025

ID No. 1

Date 26/10/19 21ST OCTOBER 2019

Name of Patient Mr - Sunil Kumar

Reg. No 50734

Salient Complaints

CAD / AWWMI 09/5/18
(ABSORB XL) DISTAL +
STENT THROMBOLYSIS

History

- Post ANTERIOR WALL MI
LVEF: 25-30%

Weight: 69kg

B.P.:

Pain Score (0-10)

BMI: Low High Within limits

Systemic Examination

Investigations Advised

Influenza Vaccine
- 2019

Tab - Deplatt cv (10mg) o.d

(Ecosprin 75 +
Clopidogrel 75 +
Atorvastatin 10mg)

Treatment Advised

- Cardace 125mg t.i.d

- Carvedilol (20mg) b.i.d

All medications on for 2 months (7 months)


Dr. (C) VINEY JETLEY
MB (M) (Medicine) DNB (Medicine)
DM (C) (Cardiology)
Director Invasive Cardiology
Senior Head Institute
Consultant, Singapore
10/16

Name: MR. SUNIL KUMAR, 51 YRS	Study Date: 02-Sep-2019 12:28 PM
MRN: 504349D	
DOB: (dd-MMM-yy)	Gender: Male
Age:	
Reason For Study: CAD, OLD AVM	

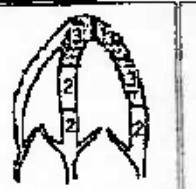

Interpretation Summary
2D ECHO DOPPLER REPORT

HR 73 BPM

1. DILATED LV (6.6/5.8cm) WITH AKINETIC MID ANTERIOR SEPTUM, APEX ANTERIOR, MID LATERAL, MID INFERIOR WALL AND MID POSTERIOR WALL. OTHER SEGMENTS ARE HYPOKINETIC. GLOBAL LVEF 20%.
2. MILD TO MODERATE MITRAL REGURGITATION.
3. NO TRICUSPID REGURGITATION.
- NORMAL RV FUNCTION. IVC 15mm WITH MILDLY BLUNTED RESPONSE
4. NO INTRACARDIAC CLOT OR MASS.
5. NO PERICARDIAL PATHOLOGY.

Left Ventricle

Dilated LV, LVEF 20%. There are regional wall motion abnormalities as specified.

LAX	SAX	4C	2C											
I WMSI = 2.63 % Normal = 0														
														
X - Cannot Interpret 5 - Aneurysmal				<table border="1"> <thead> <tr> <th>Segments</th> <th>Size</th> </tr> </thead> <tbody> <tr> <td>1-2</td> <td>small</td> </tr> <tr> <td>3-5</td> <td>moderate</td> </tr> <tr> <td>6-14</td> <td>large</td> </tr> <tr> <td>15-16</td> <td>diffuse</td> </tr> </tbody> </table>	Segments	Size	1-2	small	3-5	moderate	6-14	large	15-16	diffuse
Segments	Size													
1-2	small													
3-5	moderate													
6-14	large													
15-16	diffuse													
1 - Normal 2 - Hypokinetic 3 - Akinetic 4 - Dyskinetic														

Right Ventricle

The right ventricle is normal size.

Atria

The left atrial size is normal. Right atrial size is normal.

Mitral Valve

There is mild to moderate mitral regurgitation.

Tricuspid Valve

No tricuspid regurgitation.

Aortic Valve

No hemodynamically significant valvular aortic stenosis. No aortic regurgitation is present.

Pulmonic Valve

There is no pulmonic valvular regurgitation.

Great Vessels

The aortic root is normal size.

Pericardium/Pleural

There is no pericardial effusion.

MMode/2D Measurements & Calculations

IVSd: 0.90 cm	LVIDd: 6.6 cm	Ao root diam: 3.5 cm
IVSs: 0.90 cm	LVIDs: 5.8 cm	ACS: 1.7 cm
	LVPWd: 0.90 cm	LA dimension: 3.5 cm
	LVPWs: 1.4 cm	

Doppler Measurements & Calculations

MV E max vel:	Ao V2 max:	TV V2 max:	PA V2 max:
88.0 cm/sec	122.0 cm/sec	40.0 cm/sec	86.0 cm/sec
MV A max vel:			
66.0 cm/sec			
MV E/A: 1.3			

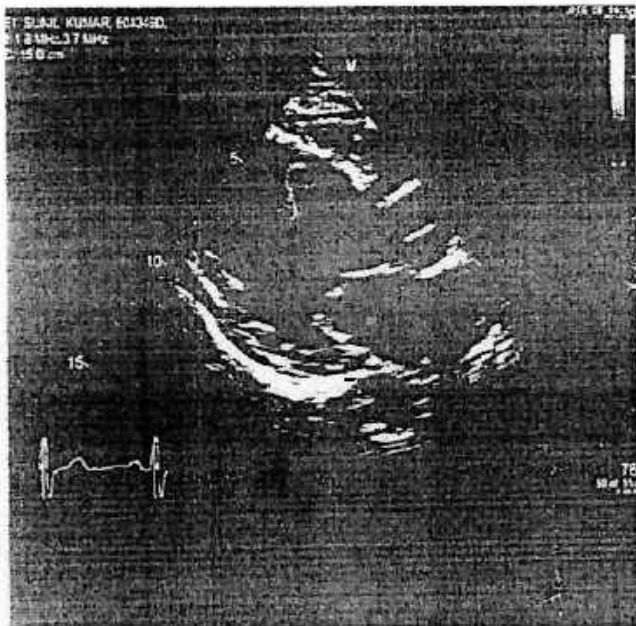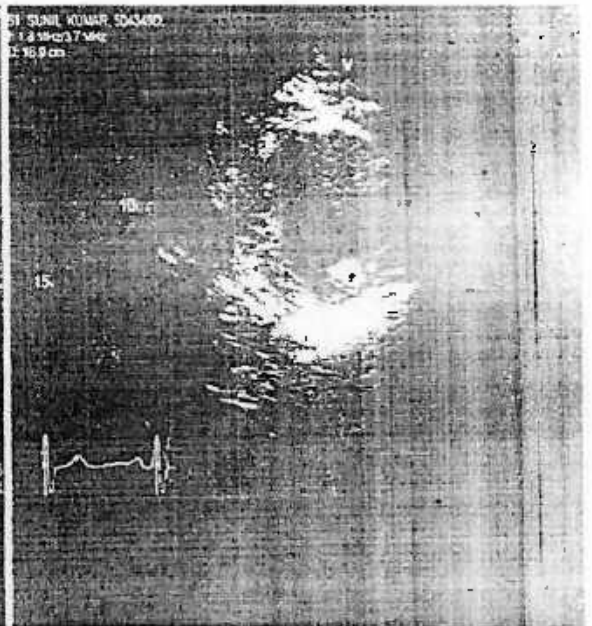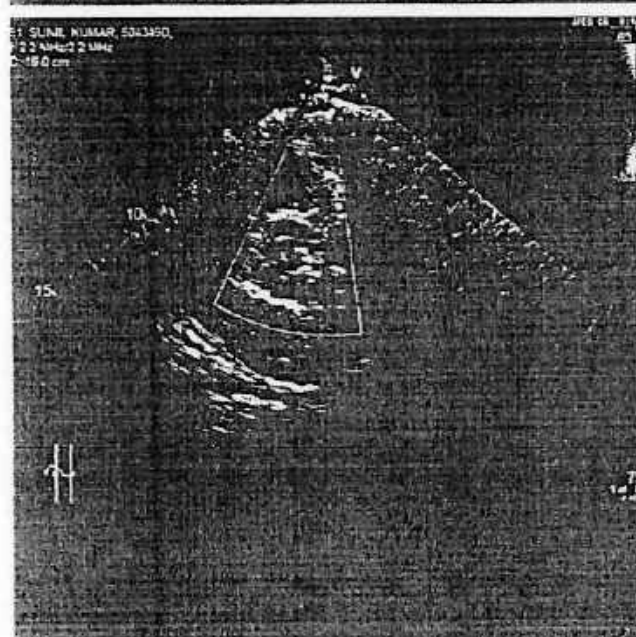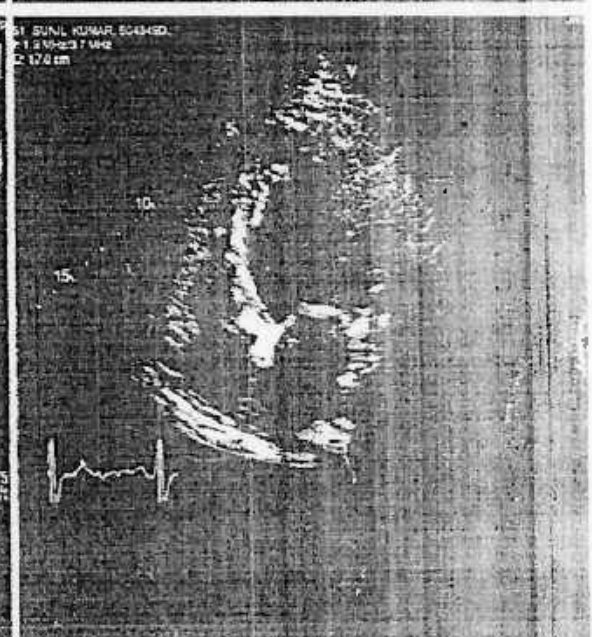

SONIC KUMAR 501340
22/08/62 3 MINS
170 cm

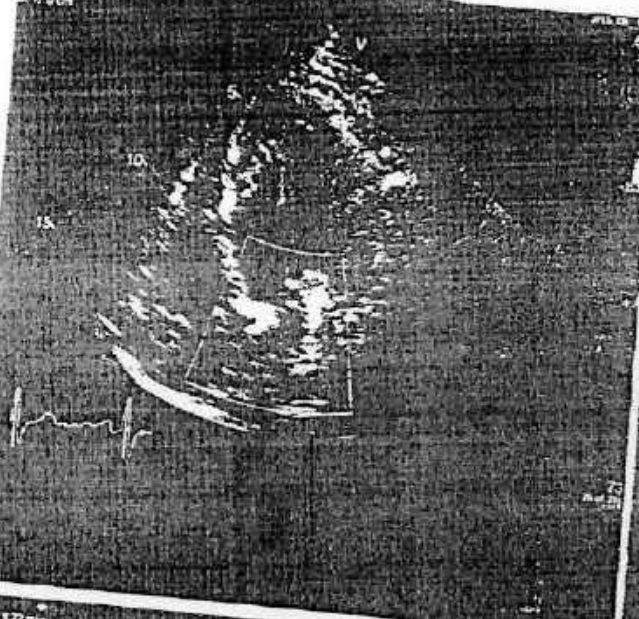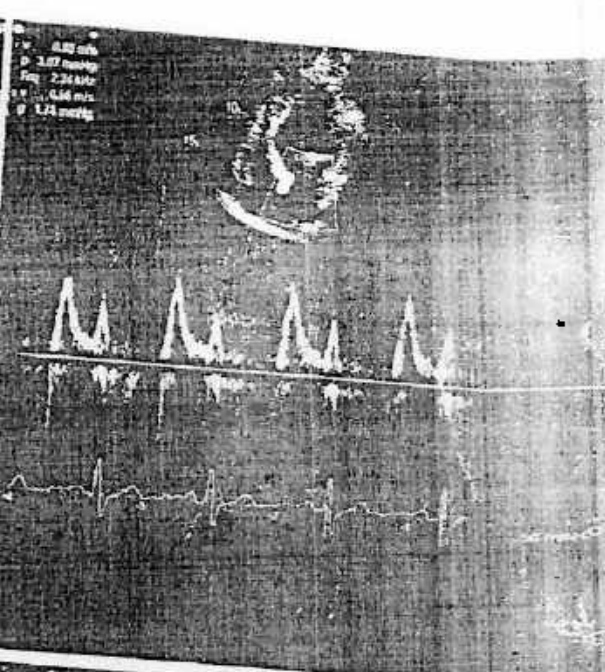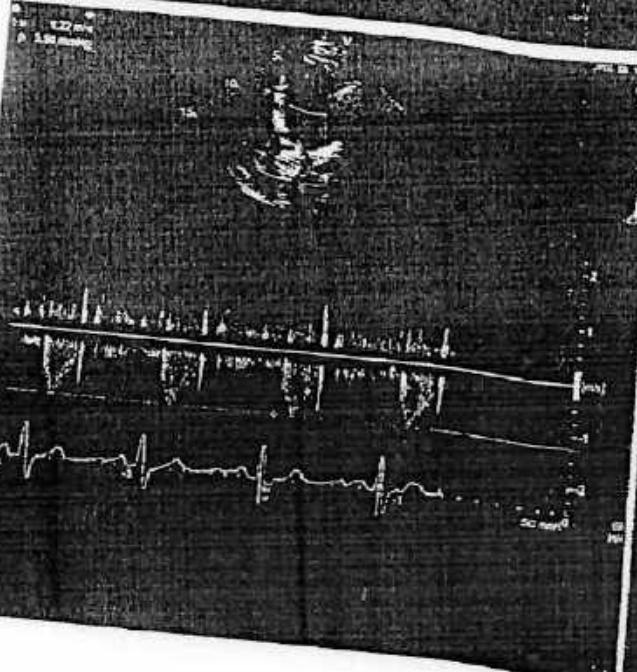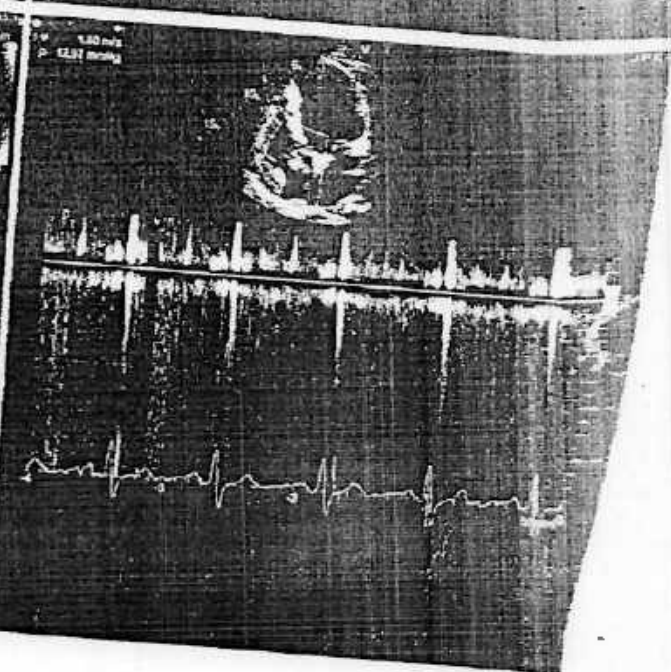

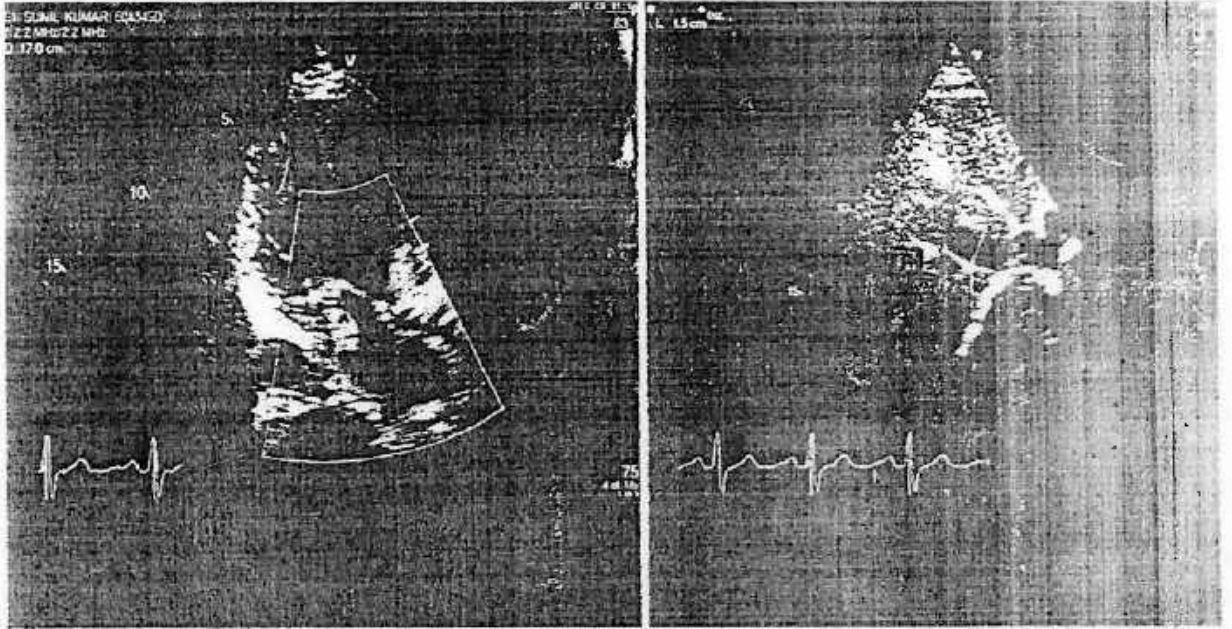

[Handwritten signature]

Reading Physician: _____

DR. VIVEK KUMAR MD, Additional Director Cardiology 02-Sep-2019 01:03 PM

Date 02/09/2019

Name of Patient Mrs. Sunil Kumar

Reg. No 54612

Weight :

BP :

Pain Score (0-10)

BMI : Low High Within limits

Systemic Examination

110/70

heavy meal yesterday

Investigations Advised

Ecg ✓
Echo ✓

Emet 16 hr
med ban

Investigations advised / results

↑ Cardiac

1207 - 1208

Treatment Advised

at rest

Vizylar on med ban
1mg/kg

Dr Honey Singh

Consultant Sign. :

ID No. :

SOE

02/9/19

HR = 73 bpm

① Dilated LV (6.6 [SD]) 2 minutes
anterior Septum, Apex, anterior mid lateral
mid inferior wall to mid chest wall.
Other segments are hypokinetic. Low EF

② Mild to Moderate MR

③ No TR. ④ Rv Function.

IVC 15 mm 2 mildly blunted response

⑤ No Clot / mass

⑥ No P.P.

Dr Virek

Date 20/02/19

Name of Patient Mr. Louis K...

Reg. No. 50...

Weight: 68kg

BP: 90/60

Pain Score (0-10)

BMI: Low High Within limits

Systemic Examination

GO/OK

dx S₂(+)

Investigations Advised

Continue all
meds

① Deplaut CV 10y day

Investigations advised / results

Cozprin 75+

Chapizol 75

all for 2 wks

Atorvastatin 10y day

Treatment Advised

② Cardac 1.20y day

③ Caumelil 3.125y day



unly jily

unly jily

Consultant Sign. :

ID No. :

Date: 11/5/15

Name of Patient: Dr. Sunil Kumar

Reg. No. 5000000000

Weight:

B.P.:

Pain Score: 0-10

BMI: Low High Within limits 100/60

Systemic Examination

pulse 60/min

Investigations Advised

hN₂(+)

Continue all
medication

Investigations advised / results

hN₂(+)

Asplint CV 10 mg daily

① Cerepra 75+

Deplopa 75+

Atenastabala daily

Treatment Advised

✓ ② Cordax 1-2 5mg daily

③ Canidela

3-1 25 mg one daily

Wingard

Consultant Sign: Wingard

ID No.:

Date 11/5/19

Name of Patient Mr. Samir Kumar

Reg. No. SC/45678

Weight: 67 kg

BP: 100/60 mm of Hg

Pain Score (0-10)

BMI: Low High Within limits

Systemic Examination

Investigations Advised

~~Echocardiography~~

↓
urgently

At times Betty

Investigations advised / results

Treatment Advised

2 D Echo

11 May 2019

- 1) dilated WC 7.0/6.1 cm
- TR + sca med ant septum - IVV open - Mid out wall
- Other segments are fine
- Wef 20-25%
- Grade II DD
- 2) Mild Lt MR
- 3) dilated LA (4.2 cm)
- 4) Trace TR - normal PAF
- IVC is normal in size
- 6) normal 250 cc
- 5) no ic clot/wef
- 6) no PP

Consultant Sign.:

ID No.:

Date 14/12/20

Fortis Escor

Name of Patient _____

Reg No. _____

Weight : _____

B P : _____

Pain Score: 0-10

BMI : Low High Within limits

Systemic Examination

90/6

malon 9.5 22/12

64/46

Investigations Advised

respiratory sounds

Continue all

Investigations advised / results

medications

[Signature]

De Greef J. Elly

Treatment Advised

Consultant Sign. :

ID No. :

Date 02/01/18

Name of Patient Mr. Suresh Kumar

Reg. No. 5000000000

Salient Complaints

History

CAD AWHI (09/5/18)
Abnch Y2-ostial + multivessel
Stent thrombosis

Weight: 65 kg 171 177 cm B.P.:

BMI: Low High Within limits

Pain Score (0-10)

Systemic Examination

20 ↓ Low Risk
PTCA + Thrombolysis + SABC

Investigations Advised

13/5/18
AECF 25-30%

Treatment Advised

100/70

60/120

to continue

①

Aspirin 100mg once daily
Clopidogrel 75mg
Atorvastatin 20mg daily

②

Tel. Glibenclamide 25mg daily

③

Tab. Carvedilol 3.125mg once daily

Unusually
Dr. Anand K. Verma

Consultant Sign. :

ID No. :

29/8/12

100/70

64/44

No fresh complaint

Continue all
medications
x 3 wks

Wang

Dr Wang Jif

Date: 03/03/18

Name of Patient: Dr. SUNIL KUMAR

Reg. No. 50326

Weight: 68 kg BP: 100/60

Pain Score (0-10)

BMI: Low High Within limits 21 72/min

Systemic Examination

status quo

Investigations Advised

caution

all made caution

x 3 units

Investigations advised / results

amigo

Dr. Unny & et al

Treatment Advised

25/05/2018

100/70

72/min

Aspirin - CV

(1) 100 mg daily

(2) Ee (Gastric 75 mg)
Clopidogrel 75 mg
Atorvastatin 20 mg

dyslipidemia vaccine

2018

one year

amigo

(3) Cardene 100 mg daily

(3) Cardene 100 mg daily

Dr. Unny & et al Consultant Sign:

ID No.

Date: 11/12/2017

St Fortis Escorts

Name of Patient: Mr. Sunil Kumar

Reg. No. 504 249

Weight:

B.P. 100/70

Pain Score 10/10

MI: Low High Within limits

68/min

Systemic Examination

ECG

Investigations Advised

Echo Cardiography

Continue

all medicine

Investigations advised / results

Dr. Virendra

Treatment Advised

Ceclor (11.12.17)

Dr. Virendra

1. LV is dilated (6.4/5.6)

Apex, IVS, ant. Septum & mid ant. wall aknetic. Other segment contractile. LVEF 25%.

Gr II diastolic dysfunction. Mitral E/A < 15

2. LA is normal in size

3. mild to moderate MR

4. NO TR jet seen

RV/RVLA are normal in size

5. No TdC noted on Clot

6. No P.E

Dr. Virendra

Consultant Sign :

ID No :

Date 17/7/17

Name of Patient Mr. Sunil Kumar

Reg. No.

Weight:

BP:

Pain Score (0-10)

BMI: Low High Within limits

Systemic Examination

115/74/9	CBC	90/60	Hb 14.9	Tc 13.5
100/62/22	KFT	✓ 64/104	A 62/22	
F 07	KFT			

Investigations Advised

Lipid Profile LDL 51 HDL 35 TG 75
 Sugar (N) HbA1c TC 131
 ECG T & T4 T5 3.99 1.26 0.997
 Echocardiography ✓

Tball 0.75

Continue all medicals

Investigations advised / results

Serum 20

Serum 23

Tball 0.997

X 3 months

Dep. out CV

Treatment Advised

Aspirin

✓ Aspirin 75mg

In therapy Daily

✓ Aspirin 75mg

Cardiac long daily

Continue all

medicals x 2 months

3125 mg once daily

Consultant Sign.:

ID No.:

Date 13 June 2017

Name of Patient _____ Reg. No. _____

Weight : _____ BP : _____ Pain Score (0-10) _____

BMI : Low High Within limits

Systemic Examination

status quo
90/60 64/min

Investigations Advised

~~Influenza~~ ~~varicella zoster~~ ~~Investigations advised / results~~
Continue all medication as prescribed
None advised

Dr. Henry J. de J.

Treatment Advised

Consultant Sign. :

ID No. :

Date 28/9/17

Name of Patient Mr. Sunil Kumar

Reg No. 50334

Salient Complaints

1. CAD - ...

History

(LVEF - 25% on 27/1/17) (Member ...)

Weight: 66kg, Ht-177cm, BP: 100/70

Pain Score 0-10

BMI: Low High Within limits $21 \frac{60}{\text{min}}$

Systemic Examination

Card Risk - Moderate

Functionality - ...

Investigations Advised

(1) - TAB - DEPLATT CV 100mg

ASPIRIN 75 mg
CLOPIDOGREL 75 mg
ATORVASTATIN 10 mg

(2) TAB - CARDACE 125mg

Treatment Advised

(3) TAB - CARVEDILOL 3.25mg

all for 2 minutes

lunch 10:30

started on

medications

Dr. Viney Jetley

(Circled signature)

mainly / 6 weeks

Dr. (Col.) VINEY JETLEY
MD (Medicine), DNB (Medicine)
DM (Cardiology)
Associate Director, Invasive Cardiology
Fortis Escorts Heart Institute
Sector 32, New Delhi-110028

Consultant Sign.

ID No.

nonary
ns
n
B
ive
ricle

ory
y

T

HEART STATION

2D ECHO DOPPLER REPORT

Name : SUNIL KUMAR	Age : 49 yr	Sex : Male
Lab No : 462360	Date : 27-01-2017	Regn No : 00504349
Tape No :		
Clinical Diagnosis :		

PROCEDURES :

MEASUREMENTS

		Normal
Aortic Annulus	-	-
Aortic root diameter	3.4 cm	2.0 - 3.7 cm < 3.2 cm
Aortic valve opening	1.8 cm	1.5 - 2.6 cm
Right ventricular dimension	-	0.7 - 2.6 cm < 1.4 cm
Right ventricular thickness	-	0.3 - 0.9 cm
Left atrial dimension	3.3 cm	1.9 - 4.0 cm < 3.2 cm
Left ventricular ED dimension	6.3 cm	3.7 - 5.6 cm < 3.2 cm
Left ventricular ES dimension	3.5 cm	2.2 - 4.0 cm
Interventricular septal thickness	ED 0.7 cm ES 0.7 cm	0.6 - 1.2 cm
Left vent PW thickness	ED 0.8 cm ES 1.1 cm	0.5 - 1.0 cm

INDICES OF LEFT VENTRICLE FUNCTION

LV Ejection Fraction	25 %	55 - 75 %
LV Mass	-	-



HEART STATION

Name : **SUNIL KUMAR**

Lab No : **462360**

Regn No : **3**

FINAL DIAGNOSIS

HR 65 BPM

1. LV IS DILATED (6.3/5.5cm).
APEX, IVS, ANTERIOR SEPTUM AND MID ANTERIOR WALL IS AKINETIC.
OTHER SEGMENTS ARE HYPOKINETIC.
(EF 25% (2D SIMPSON'S METHOD)).
2. MILD DIASTOLIC DYSFUNCTION (MITRAL A>E).
LVEDP IS ELEVATED (MITRAL E/E' > 15).
3. ALL CARDIAC CHAMBER DIMENSIONS ARE NORMAL.
4. CARDIAC VALVES ARE NORMAL.
MILD MITRAL REGURGITATION.
5. NO TRICUSPID REGURGITATION JET SEEN.
6. NO INTRACARDIAC MASS OR CLOT.
7. NO PERICARDIAL EFFUSION.

Dr. VINAY KUMAR SHARMA
MD, DM (Cardiology)
Senior Consultant, Non Invasive Cardiology



Date 05/12/16

FOLLOW UP VISIT



Name of Patient _____

FEHI No. _____

Salient Complaints _____

Investigations advised/results _____

General Examination

~~FEV~~ status good

Heart Rate

has tachycardia

Blood Pressure

no abnormality

Weight

Others

94/60

Treatment Advised

Systemic Examination

Continue all

medication

Xosmeto

Amelogy

Artery Day

Consultant Sign. :

ID No.:

FOLLOW UP VISIT

Date 13/08/2014



Name of Patient _____

FEHI No. _____

Salient Complaints

Investigations advised/results

spurts of giddiness

General Examination

while getting up.

Heart Rate

Blood Pressure

Weight

Others

no syncope

Treatment Advised

Increase water intake by 250 ml
fluid

Systemic Examination

during summer months.

100/60

In case of recurrence
of symptoms to
inform.

to continue all
medication
as advised

Holets & alpha
during rest

Consultant Sign.:

ID No.:

[Signature]
Dr. Viney Telesy

Date 02/6/2016

FOLLOW UP VISIT

Name of Patient _____

Fortis Escorts
HEART INSTITUTE

Salient Complaints _____

FEHI No. _____

Investigations advised/results _____

General Examination

Heart Rate

Blood Pressure

Weight

Others

POST MI
LOW ejection fraction
POST PICA 6 AM (MAY 15)
NO CHL
100/60

Treatment Advised

Aspirin

Systemic Examination - (1)

INFLUENZA

VACCINE YEARLY
/VACC

DAPTAL 10mg daily

(EASPAIN 75mg daily)

- CLOPIDOGREL 75mg daily

ATORVASTATIN 10mg daily

(2)

CARDACE

10mg daily

(3)

CARDIOCAL 3/25 mg daily

1 mg daily
in the
day

Consultant Sign. : _____

ID No. : _____

19

2015

Date 03/10/15

Fortis Escons
HEART INSTITUTE

Name of Patient Mrs. Suvil Kumar

FEHI No. 504343

Salient Complaints	Investigations advised/results

General Examination

Heart Rate

Blood Pressure 150/70

Weight 65 Kg

Others

Treatment Advised

Systemic Examination Stable

Complete blood count
 KFT
 LFT
 Lipid Profile
 Sugar (H)
 TBAIC
 ECG
 Echocardiography

Continue all
 medications
 * Statins
 /
 Manage

Consultant Sign.: Dr. Vignesh
 ID No.:
 15

FOLLOW UP VISIT

Date 14/7/15

Fortis Escorts HEART INSTITUTE

Name of Patient Nri Sund Kumar

FEHI No. 504317

Salient Complaints Investigations advised/results

to rest 4-5 min

in the morning

Asuf

94/6

General Examination

Heart Rate

Asuf - 76/mt

Blood Pressure

Weight

Others

Treatment Advised

Systemic Examination

Do, please CV 10 mg daily

1st Arterio
wall m/

(6) Aspirin 75 mg daily

clopidogrel 75 mg daily

Atorvastatin 10 mg daily

CV SYSTEMIC
EXAMINATION

(1) Metoprolol 50 mg daily

(Ator) 6
(SERENE)

(3) Cordarone

1.25 mg daily

(ART)

(4) Cardinal 3.12 mg daily

(AD)

4 mg daily

Asuf staff

Consultant Sign. :

ID No.:

FOLLOW UP VISIT

Date 28/11/15



Name of Patient _____

FEHI No. _____

Salient Complaints

Investigations advised/results

General Examination

Heart Rate

BP - 96/60
pulse - 72/min

Blood Pressure

Weight

Others

Treatment Advised

Systemic Examination

Cardiac

Medication

Aspirin

Diuretic only

Consultant Sign. :

ID No.:

FOLLOW UP VISIT

Date 27/11/15

Fortis Escorts
HEART INSTITUTE

Name **SUNIL KUMAR** Regn No **00504349** EHI No. _____
 F/H Name **BALRAM SINGH** Age/Sex **47 Year/Male** /results _____
 Doc Name **DR. VINEY JETLEY** _____

General Examination	
Heart Rate	96/6 pulse 64/min
Blood Pressure	
Weight	
Others	Treatment Advised

Systemic Examination
 (1) Aspirin 100 mg
 (2) Clopidogrel 75 mg (daily)
 (3) Atorvastatin 10 mg

Remon (4) Vizylac 1 tab
 XDS Mktg (3) Remon (Andare) 1.0 mg daily

*unusually
 D. Vinay Verma*

Consultant Sign. :
 ID No. :

FOLLOW UP VISIT

Date: 25/10/14

Fortis Escorts
HEART INSTITUTE

Name of Patient: _____ FEHI No. _____

Silent Complaints _____ Investigations advised/results _____

70/120

100/70

General Examination

Heart Rate _____

Blood Pressure _____

Weight _____

Others _____

Treatment Advised

Systemic Examination

Deplat 10 HS (H)

Viglac 1 or 2 M.

6-7 months

[Signature]
(9810075923)

Consultant Sign. :

ID No.:



FOLLOW UP VISIT

Date 01/08/14 Drs. Chandra



Name of Patient: Mr. Suresh Kumar FEHI No. _____

Salient Complaints	Investigations advised/results

General Examination

Heart Rate

Blood Pressure

Weight

Others

*ECG, Xg
100
175*

Treatment Advised

Systemic Examination

- Decollet. CV in 1.48

(N)

- Clear

- 100/60

M.

OS NAD

Dr. S. Chandra

[Signature]

Consultant Sign. :

ID No.:

FOLLOW UP VISIT

Date 2/15/14 Dr. S. Chandra

Fortis Escorts
HEART INSTITUTE

Name of Patient Sunil Kumar

FEHI No. 5042149

Salient Complaints 70/sep/14
100/70

Investigations advised/results

General Examination

Heart Rate

Blood Pressure

Weight

Others

D
X

BRILINTA 90 BD

Georgin 75 HR

Treatment Advised

Irbesartan 2.5 BD

Cardene 1.25 OD

Systemic Examination

Lansoprazole 10 HR

Lizybac 1 OD

ECG screening

TMT

Q

Bilateral LV (6.5 cm) with akinesis mid ant
septum, abax balance mid posterior and
anterior wall. Global LVEF 30%. Grade
diastolic dysfunction.
MTR (-) MR. Dilated LA (4.4 cm)
MTR (trace) TR.

Consultant Sign.:

ID No.:

(TMT)

S. S. Chandra

9 TMT

Q

FOLLOW UP VISIT

Date 06/11/13.

646

Fortis Escorts HEART INSTITUTE

Name of Patient Mr. Suresh Kumar FEHI No.

Salient Complaints Investigations advised/results

Top reply.
100/70
Chest clear

General Examination

Heart Rate
Blood Pressure
Weight
Others

2

Treatment Advised

Systemic Examination

• BP 90/60 RR 0
• ECG 75 HR
• CXR 1.25 0/0
• WBC 2.5 RR 0
• T. count 10 US
• Sugar 104 US
• Urea 1 US

eg. Alprazolam 0.25 5/5

4. TAYO 600 u. 1/week (10)

Stim Thellain
Heller - 244

3 - Smoker

Signature

Consultant Sign.

ID No.

7

FOLLOW UP VISIT

Date _____



Name of Patient _____ FEHI No. _____

Salient Complaints _____ Investigations advised/results _____

General Examination _____

Heart Rate _____

Blood Pressure _____

Weight _____

Others _____

Treatment Advised _____

Systemic Examination: _____

31/10/13

Repeat Exam / week

Consultant Sign. :

ID No.:

6

Dr. R. Dhalawan

FOLLOW UP VISIT

Date 31/7/13



Name of Patient Dr. Sunil Kumar

FEHI No. _____

Salient Complaints _____ Investigations advised/results _____

General Examination

Heart Rate 76

Blood Pressure 100/70

Weight Chd. obs

Others Chd. S, S, S

W 2

Treatment Advised

- Fit to work on 31/7/13
- Diltiazem 90 BD
- Esomeprazole 25 HS
- Carvedilol 1.25 OD
- Verapamil 2.5 BD
- Torvastatin 20 HS
- Zoflora 10 HS
- Aspirin 100

Systemic Examination

ECG Screening

[Aspirin 100 HS]

Large Sinus



(Dr. Sunil Kumar)

Consultant Sign. :

ID No.:

[Signature]

FOLLOW UP VISIT

Date 22/11/13

Fortis Escorts
HEALTHCARE

Name of Patient Sumit Kumar

FEHI No.

Salient Complaints	Investigations advised/results

General Examination *OK*

Heart Rate *100/70*

Blood Pressure

Weight

Others

Treatment Advised

Cholesterol

*Stat x 1 month w/f 1/7/13
Lipitor 90 80*

Systemic Examination

Exam 75 HS

Cardiac 1-3 80

Lungs 20 4

Abdomen 2.5 80

Reflex 10 4

Vegitae 1 4

adv

Hear Screening

Holla 24th







(UP.MCI-28928)

Consultant Sign. :

ID No.

15/6/13

Results of Investigations	Treatment Advised	
82/40		
100/70		
Cholesterol		
		• Pant x 2 continue
		• Brilinta 90 2x1
		• Etoposin 25 1x1
	• Cardiac 1.25 1x1 → 1x1	
	• Toradol 40 1x1	
	• Gabapentin 1 1x1	
	• Zolpidem 10 1x1	
	• VALBEAT 2.5 1x1	

Final Diagnosis	
Renal ses	
L - Lungs	
	L - Monitor 1x1 → 1x1
• Hct 24%	

Consultant Sign. :
ID No:

संज्ञा

FIRST VISIT

Date 31/5/13

St Fortis Escorts
HEART INSTITUTE

Name of Patient Sewil Kumar

EE 13/5

FEHI No.

Salient Complaints Provisional Diagnosis

CAD - Anx (P/5-HA) 9/5/13. Hx of ...
SAT (13/5/13) - Intermittent ...
Sp O₂ % - 40%.

General Examination Chest Anx (12/5/13) - Satisfactory

Heart Rate 80/minute

Blood Pressure 90 systolic

Weight 62 kg

Others

Investigations Advised

Screening for Pain (if applicable)

Cardiovascular System

ECG Rest x 1 month

ECG 90 bpm

ECG 75 bpm

Respiratory System (RAMPRI) Capnometry 1.25 mmHg

Papox 80 mmHg

Capnometry Total 1.8 mmHg

- 30% ... 10 ...

Neurological Examination

Postil 0.25 ...

Abdomen

Rest x 1 month

Signature

Other Systems

Consultant Sign. :

ID No.:

Out Patient Record

Please Bring This Record With You

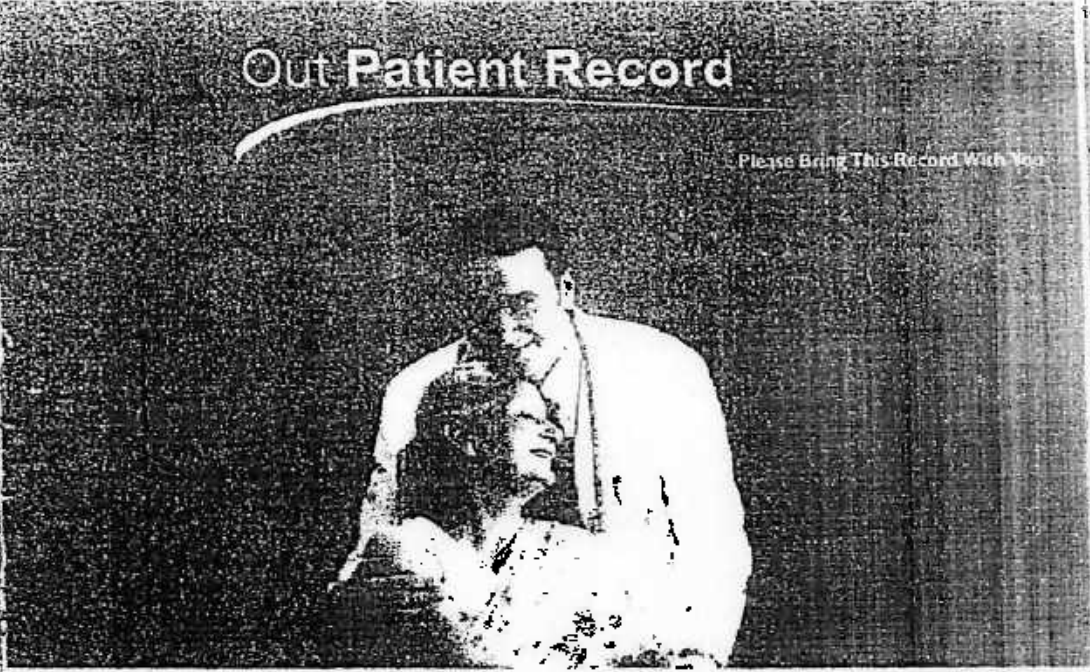

Date of Registration 09/05/13 Registration No. 509349

Name SUNIL KUMAR Regn No 00504349

FAT Name BALRAM SINGH Age/Sex 47 Year/Male

Doc Name DR. VINEY JETLEY

Phone No. _____

Booklet No. _____

PRIMARY PTCA/BALLOONING

Name : MR SUNIL KUMAR		
Regn.No. : 00504349	IPD No: IP00291675	
Address : A-C-J-M,CIVIL COURT ALIGARH U P aa		
Age : 45	PTCA No: 45689	PTCA Date : 13.05.2012

PERFORMED BY:

DR. VINEY JAITLEY

ASSISTED BY:

DR. SUBHASH CHANDRA / DR. SATBIR

INDICATIONS:

Acute AAMI

ANGIOGRAPHIC DETAILS :

Lesion in LAD.

PROCEDURE DONE :

Primary PTCA to LAD.

Guiding Catheter :

XB 3.0 7F.

Balloon :

1.25 x 10 mm balloon at 5 atms.
2 x 12 mm balloon at 16 atms.

Guide Wire :

BMW guide wire / Rinato guide wire.

PROCEDURAL DETAILS :

LMCA was hooked with XB 3.0 7F guiding catheter, lesion was crossed with BMW guide wire & then with Rinato guide wire. Thrombosuction was done with Thrombuster catheter. Then LAD lesion was dilated with 1.25 x 10 mm balloon at 5 atms & with 2 x 12 mm balloon at 16 atms with good end result.





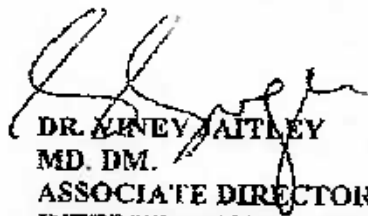




Escorts Heart Institute
 Research Centre Ltd.
 Okhla Road, New Delhi - 110025
 Tel: +91-11-26464111
 Emergency Tel: +91-11-26464111
 Fax: +91-11-26464111
 E-mail: info@fortis Escorts.com
 Website: www.fortis Escorts.com
 A NABH and JCI Accredited Centre

FOLLOW-UP PLAN :

- A. Diet : As advised and detailed in discharge summary.
- B. Activity : As advised and detailed discharge in summary.
- C. Medication : As advised and detailed discharge in summary.
- D. Follow-up : To attend Dr. Jaitley's OPD after 1 week.


DR. ARNEY JAITLEY
MD. DM.
ASSOCIATE DIRECTOR
INTERVENTIONAL CARDIOLOGY



**Escorts
INSTITUTE**

MR SUNIL KUMAR

Escorts Heart Institute
Research Centre Ltd.
Okhla Road, New Delhi - 110 023 (India)
Tel: +91-11-47135000
Emergency Tel: +91-11-102010
Fax: +91-11- 2632-5013
E-mail: fch@forahealthcare.com
Website: www.foraescorts.in

Regn No. : 00504349

IPD No : 2700966

Dominance :

LMCA	RCA
LAD	100% occluded
LCX	Normal
RCA	Normal
	Normal

Summary

Recommendation

- LMCA occluded
- LV Angio Not done
- Primary PTCA

Dr. Satbir Singh
DNB (MEDICINE), D
JR. CONSULTANT CA
INTERVENTIONAL C
CARDIOLOGIST,
LOGY

DR. SUBHASH CHANDRA
Associate Director Interventional



Fortis Escorts

CART INSTITUTE

Ja Road, New Delhi-110025
NABH and JCI Accredited Institute

CORONARY ANGIOGRAM

Cath No.

Angle No.

Date 13/5/13

Name Sankar Age/Sex 45/M

Dr. Dr. Chandra

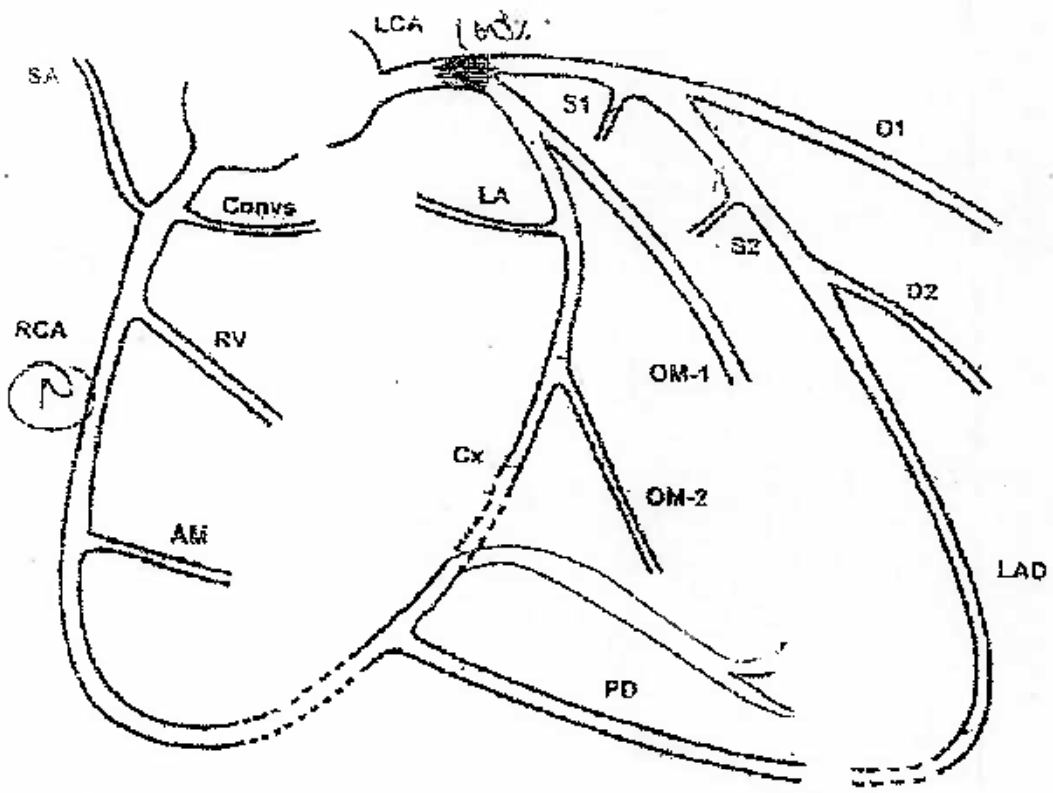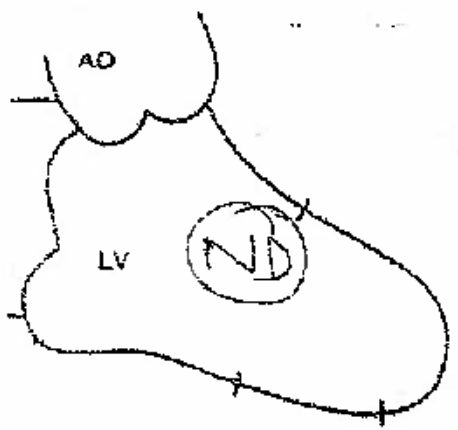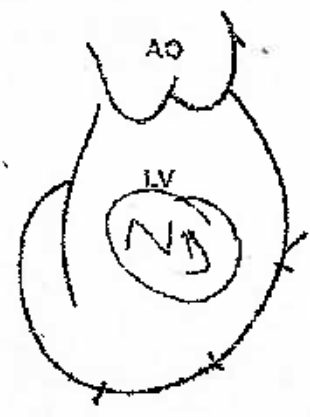

EDV.

LAO

441

CORONARY ANGIOPLASTY REPORT

Name: MR SUNIL KUMAR		
Regn No : 00504349	IPD No: IP00291510	
Address : LAMKHAN NAGAR JUPIENT A C COLONY ua		
Age : 45	PTCA No : 45663	PTCA Date : 09.05.2013

Performed by: DR. SUBHASH CHANDRA

Assisted by: DR. SATBIR SINGH

Indications: Unstable angina.

Angiographic details: Lesion in LAD

Procedure done: PTCA / Stent to LAD.

Guiding Catheter: XB 3.0 7F.

Balloon: 2.5 x 12 mm balloon at 12 atms.
Absorb stent 2.5 x 18 mm at 12 atms.
Absorb stent 3.5 x 18 mm at 12 atms.
3.75 x 12 mm balloon at 16 atms.

Guide Wire: BMW guide wire.


Procedural details:

LMCA was hooked with XB 3.0 7F guiding catheter, lesion was crossed with BMW guide wire & predilated with 2.5 x 12 mm balloon at 12 atms. It was then stented with Absorb stent 2.5 x 18 mm deployed at 12 atms. Another Absorb stent 3.5 x 18 mm was deployed at 12 atms & post dilated with 3.75 x 12 mm balloon at 16 atms with good end result.



Follow-up plan:

- A. Diet : As advised and detailed in discharge summary.
- B. Activity : As advised and detailed in discharge summary.
- C. Medication : As advised and detailed in discharge summary.
- D. Follow-up : To attend Dr. Chandra's OPD after 1 week.



DR. SUBHASH CHANDRA
MD. DM.
ASSOCIATE DIRECTOR
INTERVENTIONAL CARDIOLOGY



ESCORTS HEART INSTITUTE AND RESEARCH CENTRE
BILL

(Patient's Copy)

Bill No. : 13/NBG1-H03204/Ca/IH001495 Bill Date : 22/05/2013
Reg No. : 00504349 IPD No. : IPGD2M167E
Patient Name : MR SUNIL KUMAR Bed No. : DLWD5A-442
Sex / Age : M / 45 Admission Date: 19/05/2013
Address : A-C-J-M, CIVIL COURT ALIGARH Discharge Date: 22/05/2013
U P NA
Doctor(s) : DR. SUBHASH CHANDRA

S.No.	Particulars	Amount	Contract Subsidy	Charged
1	ROOM CHARGES	70000	0	70000
2	DOCTOR CHARGES	6270	0	6270
3	ANGIOGRAPHY	16000	0	16000
4	CHECK ANGIOGRAPHY	10650	0	10650
5	ANGIOPLASTY	150000	0	150000
6	ECHO	4050	0	4050
7	RADIOLOGY	1300	0	1300
8	MICROBIOLOGY CULTURES	2160	0	2160
9	LAB TESTS	19713	0	19713
10	CONSUMABLES (B)	32400	0	32400
11	COST OF IABP	45950	0	45950
12	BALLOON	30000	0	30000
13	GUIDE WIRE (B)	33600	0	33600
14	COST OF DEVICE	35810	0	35810
15	MEDICINE & INJECTIONS (B)	14697	0	14697
16	MISCELLANBOUS CHARGES	500	0	500
17	ADMISSION CHARGES	1000	0	1000
Totals		474180	0	474180
Addl. Subsidy				50000
Net Amount				418180

Patient Share
Advance
Net Payable

Payment Details

Receipt No. _____ Date _____ Amount _____



Name : MR SUNIL KUMAR	Regn No. : 00504349	IPD No : IP00291510
Address : LAMKHAN NAGAR SUPPLEMENT A C COLONY NA UTTFAR PRADESH 1151003		
Age : 45 yrs	Cath No : 159538	CathDate : 09/05/2013

Indication : Chest Pain Evaluation

Previous Procedure : None

Procedure Details

Route : Right Femoral

Sheath Size : 5F

Catheter :
RCA JR
LCA JL

Contrast : Non-ionic

Complications : Nil

Hemodynamic Status

Aortic Pressure(S/D/H) : 130/80/ mmHg

LV Angiography

- Not Done

Coronary Angiography

Origin : Normal



HEART INSTITUTE

Okhla Road, New Delhi-110025

AIIMS and JCI Accredited Institute

CORONARY ANGIOGRAM

Cath No.

Angio No. 159538

Date 9/5/13

Name Sanil Kumar

Age/Sex 45/M

Ch. Dr. Sachdev

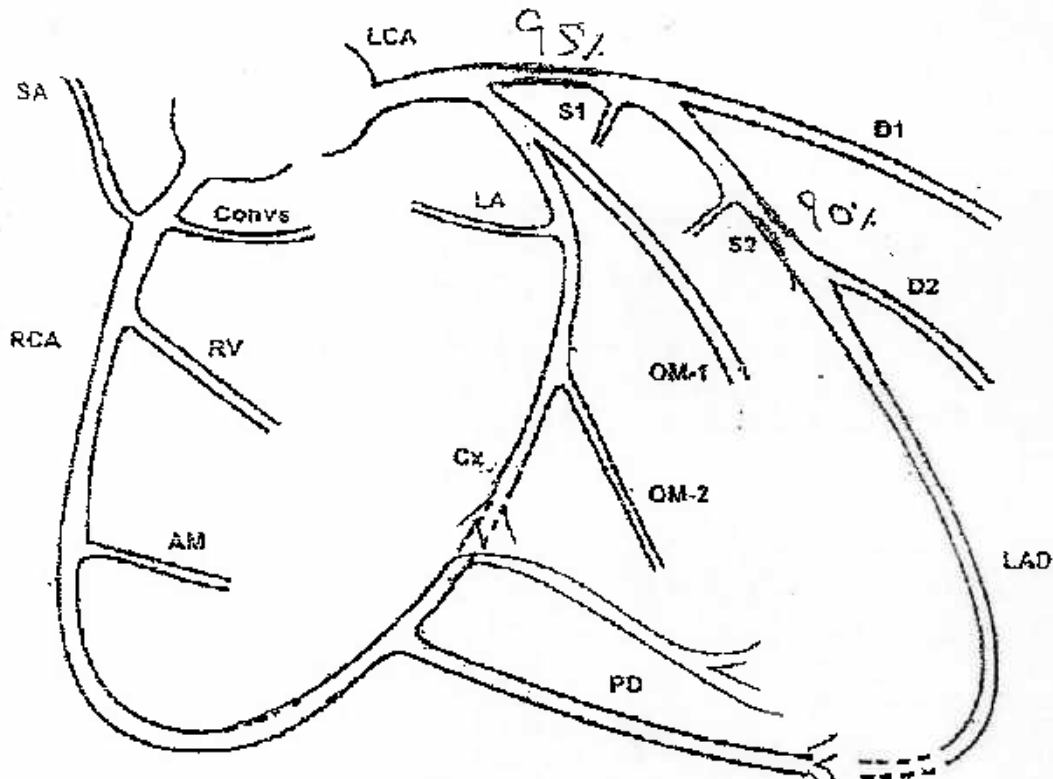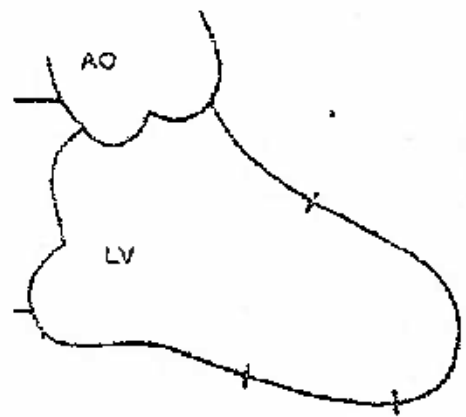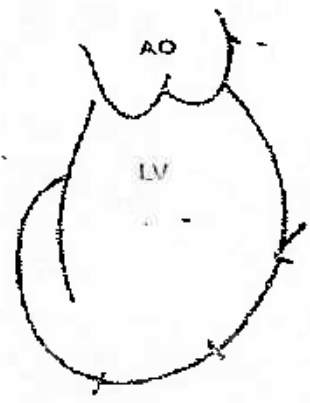

EDV

ESV

LAO

ES