

# Dr. Athar Kamal (D.M)

DM Cardiology (Dr. R.M.L. Hospital, New Delhi)

MD Medicine (J.N. Medical College, AMU)

PGDDM (Middlesex University, London, UK)

Senior Interventional Cardiologist & Diabetologist

Formerly D.O. JN Medical College, AMU

Dr. Kamal Hospital & PGIMER, New Delhi

सुखच चर्च अस्पताल/टीएच रोड गीजियाबाद



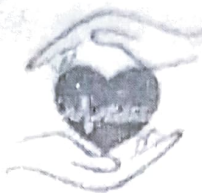

# KAMAL HEART CARE CENTER

+91 7618343343 | +91 7617780780

Shop No.2, Central Tower Apartment,  
Kela Nagar Chauraha, Aligarh (UP) 202001

DATE: 07/06/2023

## To Whom It May Concern

This is to certify that MR. ROJU (C/O: MR MOHD NASIM) Age/Sex: 66yr/M, R/O: H-NO 905, BASOLLA PATTI, PASONDA, SAHIBABAD, GAZIYABAD, U.P. He is a diagnosed case of CAD, OLD MI, POST PCI+STENTING (10 JUNE 2023) and He is under my treatment since (06/10/2022) and will require lifelong treatment for the same.

Self Attested  
सुखच चर्च अस्पताल/टीएच रोड गीजियाबाद

Dr ATHAR KAMAL  
DM CARDIOLOGY (Dr RML Hospital)  
PGDDM (MIDDLESEX UNIVERSITY, UK)

दिनांक 07/06/23

Not for Medical/Legal Purpose

दिनांक 07/06/23

अथवा : सीकर से साक्षर  
सुखच चर्च अस्पताल/टीएच रोड गीजियाबाद

साक्षर अथवा

- ECG (12 lead) (सी.सी.टी.) • IMI (EKG) • Ruler (स्केल) • Artificially P. Monitoring (आपक वरिष्ठ अर्थ)
- Echo (2D) & Stress Echo (2D) • Dopamine Stress Echo • Pediatric Echo (बच्चों के लिए एको)
- Pacemaker (पेसमेकर) • PTT (आर.टी.टी.) • Angiography (अंगुली) • Angioplasty (अंगुली)