

**DEPTT. OF CARDIOLOGY, SGPGIMS, LUCKNOW
CORONARY ARTERIO GRAM**

Name Lata Prasad Age 51 Sex M CR No. 201375612 Procedure: CART/PTCA PTCA No: _____
 Clinical Diagnosis HTN, CAD, A/E II (2 months), Ang B, LV dysfunction
 Cath No. 67166 Angio No. 58928 Date 20.0.15 Unit 2 Consultant Dr P. K. Goc

c = Conus
 RV a = anterior
 i = Inferior

STENOSIS IN PERCENTAGE DIAMETER LOSS

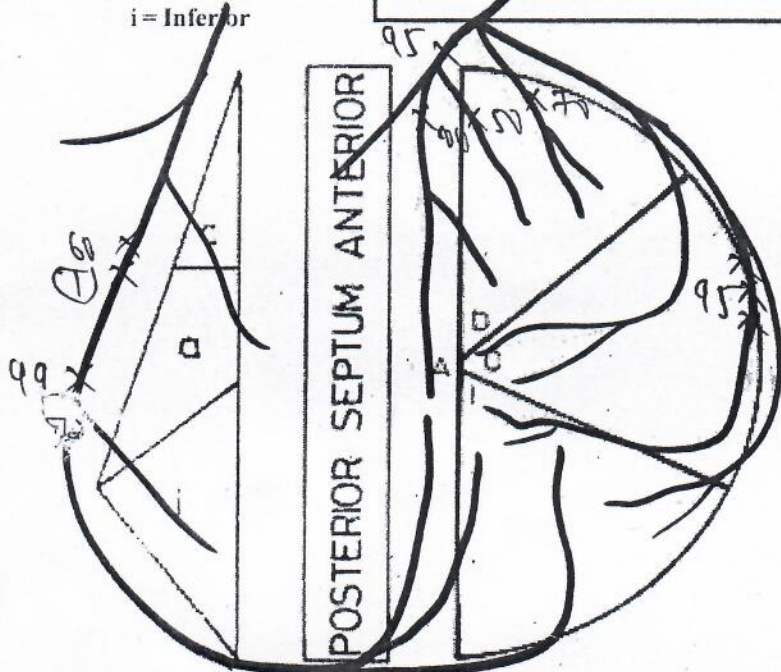

A = Apex
 D = Diagonal
 O = Obtuse Marginal
 I = Inferior
 (Diaphragmatic)

Route: RA, Arm, Groin
 Catheter: 567/8 F
 RCA: BCS
 LCA: BCS
 Any Other: _____
 LVEDP: _____ mmHg
 Aortic Pressure: _____ mmHg
 LV Wall Motion
 Normal = 0
 Hypokinetic = 1
 Akinetic = 2
 Dyskinetic = 3
 EDV: _____ ml, ESV _____ ml
 EF: _____ %

Artery	Branch	Myo Val	Grade	Score	Distal Vessel Quality
LAD	LAD	5	a	5	
	Dx	1	a	1	
RAMUS	PL	1	b	0.8	
Cx	DWA1	1.5	a	1	
	DWA	2.0	a	2	
	LCx	0.5	-	-	
RCA	PDA	2	a	2	
	IW	2	a	2	
TOTAL		15.0			



Grade	Diameter Stenosis	Score
a	90-100 %	Full
b	70-89%	4/5
c	50-69%	3/5
d	30-49%	2/5
e	<30%	1/5

Comments LAD - maximal severe ds. Cx - distal severe ds
RA - mild severe ds

SYNTAX _____ Go CARS _____ EGFR _____

Recommendation: CABG/PTCA to

- (1) LAD (2) Cx (3) RA
 (4) _____ (5) _____ (6) _____

Senior Resident [Signature]

Medical Officer [Signature] Consultant