

From,  
Dr. Lucky  
CJM Prayagraj

To,  
The Registrar General  
Hon'ble High Court  
Prayagraj.

Through,  
The District Judge  
Prayagraj.

Subject: Submitting medical documents of Mother and Wife.

Sir,

With due respect I want to submit medical Documents in support of my representation for transfer. My representation has been moved in the category of other grounds in which I've mentioned the medical ground of Mother and Wife.

I'm submitting the medical Documents of my Mother from District Shahjahanpur, Lucknow and Allahabad, where she underwent treatment. As I'm unable to get the certificate made from Shahjahanpur due to distance, lack of time and procedural difficulties, I'm submitting the medical certificate of CMO Prayagraj after getting my mother treated here.

**The latest development post filing my representation is that my first baby girl was born in RAINBOW Hospital Agra after a long treatment from Dr. Nirmala Yadav from Agra. My wife continues under observation under Dr. Nirmala Yadav. Now my wife is one and a half months pregnant. She is getting treatment from Dr. Nirmala Yadav.(Document attached)**

Considering my hardships please allow my application. I shall be highly obliged.

Thank you.

Office of the District Judge, Prayagraj  
Letter No. 67411 Dated, 23.02.2024

Forwarded

District Judge, Prayagraj  
23.02.24.

Yours Sincerely

  
(Dr. Lucky)

Chief Judicial Magistrate  
Prayagraj

Attachment:-

1. Medical paper of Mother from Beli Hospital Prayagraj (Proforma-I of CMO).
2. Medical paper of Mother by Dr. Gera, Shahjahanpur.
3. Medical paper of Mother by Dr. Y.K. Singh, Shahjahanpur.
4. Medical paper of Mother from PGI, Lucknow.
5. Medical paper of Wife from Beli Hospital Prayagraj.
6. Medical paper of Wife by Dr. Nirmala Yadav, Agra.
7. Medical paper of Wife from RAINBOW Hospital, Agra.

Feb 26, 2024, 19:10

**PROFORMA - I**

Remarks/assessment of Chief Medical Officer/Chief Medical Superintendent along with verified/countersigned papers

I, Dr. Navin Kumar Giri Dy CMO (Medical Board)  
[Name] . . . . . CMO/CMS, . . . . .

have perused the documents presented before me by Sri . Dr. Laxay [Name of the Officer]. . . . ., ID No. 44692 Designation . . C.I.M. . . . . .

and place of posting . . . Prayagraj . . . . . OR on his behalf by Sri . . . . . Relation with the officer . . . Mother . . . . .

Phone No. . . 9992532328 . . . . .

I. I have personally examined Sri/Smt./Sushri. . . Ram Dulani . . . . . who is suffering from the disease/syndrome/disability Diabetes Mellitus [Name of the disease] . . . . . and in my opinion he/she may require frequent hospitalization for treatment/management. Definitely in Breach.

II. I also verify that Sri/Smt./Sushri. . . Ram Dulani . . . . . is suffering from the disease/syndrome/disability/disorder Diabetes Mellitus [Name of the disease] . . . . . and the disease(s) find(s) mention at Definitely in Breach. paragraph no. . . . . of the Annexure-1 enclosed herewith.

III. In my professional opinion and assessment, I am convinced that the treatment/management of the above-mentioned disease/syndrome/disability/disorder in paragraph two above is possible at the districts mentioned by the officer in his/her application submitted to Hon'ble High Court.

IV. The treatment/management of the above-mentioned disease/syndrome/disability/disorder in paragraph two above is also available at the districts namely . . . . .

V. I am aware that this document may be presented by the competent authority/applicant for further use by a competent Medical Board.

VI. This document shall be valid only for . Life long months only.

Navin  
Signature with seal  
(C.M.O./C.M.S.)  
22/02/24

Name: . . . . . डा०. नवीन. कुमार गिरि  
ID No.: . . . . . नोडल. अधिकारी. मेडिकल बोर्ड  
Designation: . . . . . कृते. मुख्य. चिकित्सा. अधिकारी  
Telephone No. . . . . प्रयागराज. . . . .  
Mobile No. (9450616616)

- 1. Concerned District Judge/Officers in equivalent rank to get these matter expedited from the office of CMO/CMS.
- 2. The CMO/CMS are requested to retain the copy of this documents and documents placed before them for issuance of this document for future reference.



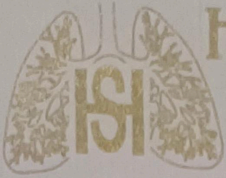

# HARIDAYA SUPERSPECIALITY CENTRE

FELLOW : College of Chest Physicians, USA

- Training in interventional Bronchoscopy Marseille, France
- Training in Pediatric Bronchoscopy Paris, France
- Training in Sleep Medicine Edinburgh, U.K.

## Dr. Ashish Tandon

M.D. (CHEST MED.) FCCP (USA)  
Respiratory, Critical Care &  
Specialist for Sleep Medicine  
Mobile : 9415214339  
E-mail : tandona21@gmail.com

### OPD TIMING

10 AM to 2 PM  
Monday to Saturday  
Sunday Closed

Token UHID : HSC/047095 OPD No : OPD/19531

Opd Date : 16-Feb-2024 8:55 pm

5 Patient Name : MRS. RAM DULARI

Age - Sex / 85 YEARS - FEMALE

Prescribed By : DR. ASHISH TANDON (MBBS, MD, FCCP)

OPD T2DU H7W

Wt - 38 Kg

Temp - 97.4 F

SPO2 - 94%

PR - 112/min

Co. Nausea

• Vomiting

• Cough

• Soreness in mouth

at PR (seen) Due

occ. Rinitis

• chest up

• BP - 150/90

del

• ECG

• Sputum for

seen chest. seen for AFB

• Aerobic Ct.

• CBE is, creatinine

• RMI 5.560 / 5.5487

Tab Telarbis 400mg 10D →

Tab. Folfir 100 →

Tab Vomilind 4mg 10D Co x 4 day

Cap Kaptopril 114/100

Tab Deriphyllin 150mg 10D Co

Nebulised Duolin Respule 6hly

Budicort 0.5mg Respule

Tab Cefixime 200mg 10D x 6 day

Tab Pilsen 200mg 10D x 10 day

Tab Alya phage 500mg 10D →



Enquiry & Appointment : 9792456999, 9336281819, 8004915141



## Sanjay Gandhi Post Graduate Institute of Medical Sciences

Raebareli Road, Lucknow - 226 014 ,India

Department of Microbiology

Lab Name: Mycobacteriology

R No: 2019387567

Status: OP

Unit: UNIT-1

Department: Pulmonary Medicine

Name : Ram Dulari /75 Y / F

Lab Id: L090530071905435

Specimen : Tubercular

Consultant: Abhinav Chaudhary

Collected On: Jul 30, 2019 12:22 PM

Test Name : Xpert MTB/RIF Assay & Routine Culture for Tuberculosis

Test On: BAL

Comments: Mycobacterium tuberculosis complex not detected by GeneXpert Assay.

Growth Code H-Heavy

Sensitivity Code MS- Moderately Sensitive

M-Moderate

R-Resistant

NS-Not Significant

S-Sensitivity

S-Significant

Sc-Scanty

DS-Doubtful Significant

PS-Predominant Significant

Report Date : Jul 30, 2019 3:39 PM

Report By: Dr. Richa Misra

COMPUTER GENERATED REPORT - NO SIGNATURE REQUIRED

Opp. Shah Colony,

Ram Du

**LAKSHYA CANCER HOSPITAL**  
UNDER RUN BY BIMRET, INDIA  
HARDOI ROAD, NEAR ANDHE KI POLICE CHOWKI, LUCKMOW  
PHONE : 0522-2996000,9453046000,9793283033,9412006000

**MONEY RECEIPT**

Receipt No.	: R/000721/19-20	Receipt Date	: 13.12.2019	11:14:59	
Patient Name	: SMT RAM DULARI	Age	: 80 Y	Sex : FEMALE	
Admission No.	: A-001680/19-20	BED No.	: 6	Admission Date	: 13.12.2019
ADDRESS	: VILL- LODHIPUR POST MULLA PUR P/S PATHIGAWAN, DIST LAKHIMPUR KHIRI, UP				
Under Doctor	: NAVAL KISHORE MS (KGMU) FICS (AMERICA)				

Received With Thanks The Amount of Rs. 300.00 (Rupees three hundred and zero paise only) For Patient SMT RAM DULARI

Payment Nature : Payment Vide CASH

For : LCHP

Print Date & Time : 13/12/2019 11:14:59

Received By : Admin

*Pooja Rawat*

गुणवत्ता कार्ड धारक है/नहीं है



UHID: 20240036749

Tej Bahadur Sapru Hospital  
Stanley Road Allahabad Uttar Pradesh

CONSULTING ROOM NO : 1, TOKEN NO : 4  
Clinic CA detection OPD  
Days: MON, TUE, WED, THU, FRI, SAT

OUT PATIENT RECORD

Name : MS. CHETNA SINGH

Department : CA Detection

Dept No. : 2024/072/0001102

Date of Registration : 23-02-2024 09:24:52 AM

Unit : CA Detection Unit -1

Age : 36Y

Billing Type : General

Mobile No :

Address : k, PRAYAGRAJ, UTTAR PRADESH, INDIA  
Patient Type: NON MLC

Fee : 1.00

Sex : Female

W/O k

Occupation : OTHER

Prepared by: Mr. Hari Shankar Shukla

Date and Time of initial assessment :

Clinical History :

CMP 10 Jan 24.

Amenorrhoe 1/2 mths

Nausea

Examination Findings :

G2 P1+0

P1 - LSCS 1 1/2 yr  
♀ alive

Investigation :

UPT

Diagnosis :

CBC

Treatment :

T3T4T8  
Anti HCG  
GP, RIBS.

Follow-up advice :

HBAIG, VDRL

HIV

USG → GA  
Gwre.  
FHS 1435/m'

U/B

USG Abclene for  
well being of  
Pregnancy

Doctor's Name  
Signature / Date

डॉ० भावना शर्मा  
एम.बी.बी.एस., डी.जी.ओ  
वरिष्ठ परामर्शदाता  
बहादुर सपू चिकित्सालय  
प्रयागराज (उ०प्र०)

22

# Department of Radiology and Ultrasound

T.B. Sapru Hospital, Prayagraj

Patient Name Ms. Chitra Singh Age 36 Years Sex F

Address \_\_\_\_\_

Skg. No. \_\_\_\_\_ OPD No. 36749 Ward/Bed \_\_\_\_\_

Ref. By Dr. \_\_\_\_\_ B.B. 23/02/2024

Part to be Examined \_\_\_\_\_

Paid/Fee(Poor/PGS/SS/Other) \_\_\_\_\_

## ULTRASOUND EXAM REPORT

- Liver : Normal in Size, Shape and echo-pattern/Texture. no focal parenchymal lesions seen. IHBR not dilated.
- Gall Bladder : Wall thickness and contents are normal.
- Bile Ducts : CBD..... mm in diameter. Visible lumen appears clear, IHBR's are normal.
- Pancreas : Margins well defined. Gland size & Texture normal. Panc duct is normal
- Spleen : Normal size, shape & echo-texture.
- Right Kidney : Normal size, shape & echo-pattern. No calculus/Sol/hydronephrosis Seen.
- Left Kidney : Normal size, shape & echo-pattern. No calculus/Sol/hydronephrosis Seen.
- Ureters : Not dilated, Presumed normal.
- Urine Bladder : Well distended, wall thickness normal, no evidence of calculus.
- Uterus Adnixa : Normal size shape, Both ovaries are Normal in size and echo-pattern No. sol in Pelvis.
- Others : No Ascites/Fluid-collection seen. No dilated loops of bowel seen No SOL/lymphadenopathy seen.

### IMPRESSION

A gravid uterus containing single gestation sac with an embryo hump

Please correlate clinically  
 CRL measuring 0.76 cm  
 with H. Noli measuring 143 b/m

Corresponding to 6 weeks udd

< MP2 10.01.2024  
 EDD → 16-10-2024  
 EDD (Amn) = 14-10-2024

Radiologist

*(Signature)*

*R. D. G. D. Memorial*

# LIFE CARE HOSPITAL/NURSING HOME

SUBSIDIARY- PRAKASH DIAGNOSTIC CENTRE

## डा. (श्रीमती) निर्मला यादव

एम.बी.बी.एस., डी.जी.ओ., डी.एम.आर.डी., एफ.आई.सी.एम.सी.एच.

पी.एम.एच.एस. पूर्व (सी.एम.ओ. आगरा)

वरिष्ठ परामर्शदाता स्त्री एवं प्रसूति रोग

एवं विशेषज्ञ-अल्ट्रासोनोलोजिस्ट

लाइफ मेम्बर - फोगसी

-ए.ओ.जी.एस.

-UPMC Reg. No.-23279

## डा. विनय यादव

एम.बी.बी.एस., डी.टी.सी.डी., एम.एन.सी.सी.पी., आई.सी.ए.ए.आई.

पी.एम.एच.एस. पूर्व (सी.एम.ओ. हाथरस-महामाधानगर)

टी.बी. एवं फेफड़ों के रोगों के वरिष्ठ परामर्शदाता

UPMC Reg. No.-18485

R<sub>x</sub>

This is to certify that Smt. Chetana Singh W/o DR.

Lucky R/o Commissioner Compound, Prayagraj is

under my treatment. she's having 6 weeks 2 days

pregnancy. her first pregnancy also was under my

treatment which was quite critical as it was a case of

high risk pregnancy.

Dr. Nirmala Yadav

M.B.B.S., D.M.R.D.O.G.O.

UPMC Reg. No. 23279

R.D.G.D. Memorial Life Care Hospital

Purana Mill Compound, HATHRAS

स्थान- पुराना मिल कम्पाउण्ड, आगरा रोड, हाथरस

दूरभाष- 98972 57149, 9058540260 05722-232149