

APD2.0000109981 14-SEP-2018 10:58:40
MRS. PIHU .
JUGE COLONY
BAREILLY
UTTAR PRADESH, INDIA, 000000



APD2.0000109981 ,14-SEP-2018 10:58:40
MRS. PIHU .
JUGE COLONY

BAREILLY
UTTAR PRADESH, INDIA, 000000



14-SEP-2018 10:58:40

APD2.0000109981

MRS. PIHU .
VINAY KUMAR (SPOUSE)
JUGE COLONY

BAREILLY
UTTAR PRADESH
INDIA, 000000
91-9453092435

2YR 5MTH 21DAYS
FEMALE

MARRIED

DATE : 14-SEP-2018 10:58:40

MRS. PIHU .

150

ONE HUNDRED AND FIFTY ONLY

UHID : APD2.0000109981

NAME : MRS. PIHU .

DATE : 14-SEP-2018 10:58:40

CONTACT# : 91-9453092435

**PLEASE BRING THIS CARD
WHENEVER YOU REACH OUR
HOSPITAL**



GEETA KUMARI ARYA (113323)
NABH & NABL accre

E-2, SECTOR - 26, NOIDA - 201301 (U.P.)

PH. : 0120-4012000 / 2445353, FAX. : 0120-2445355, 0120-2445356

• Highest number and safe delivery at Apollo Noida
• Infection free environment for any surgery
<http://10.10.9.118:8385/Registration...>

• Friendly neighborhood hospital
• For best comprehensive health checkup come to Apollo Noida

Radiology

Patient Details : Mrs. PIHU . | Female | 2Yr 5Mth 21Days
UHID : APD2.0000109981 **Patient Location:** OP
Patient Identifier: NO11OPP442127 
DRN : 218341530 **Completed on :** 14-SEP-2018 12:35
Ref Doctor : Dr. OTHERS DOCTORS

ULTRASOUND KUB

Report ::

Both Kidneys are normal in position, have smooth outlines and show a uniform parenchymal echogenicity. There is no evidence of calculi or calyceal dilatation seen on either side.

Right kidney measures 7.5 x 3.5cm

Left kidney measures 7.1 x 3.4cm

The Urinary Bladder is normal in size.

IMPRESSION:

NORMAL STUDY.

PLEASE CORRELATE CLINICALLY

--- END OF THE REPORT ---


KAVITA BAHADURIA
Radiologist

Printed on : 14-Sep-2018 12:36

Printed By : 15479

Keep the records carefully and bring them along during your next visit to our hospital

Reported By : 15479

Page 1 of 1

For enquiry : 0120-4012060 / 2445353 OPD Appointments : 0120-4012026/30

Apollo Hospitals, E-2, Sector 26, Noida-201301 (U.P.)

Phone : 0120-4012000 / 2445353 Fax : 0120-2445355 / 4129404 www.apollohospitals.com e-mail: helpdesk_noida@apollohospitals.com
NABH & NABL Accredited

Discharge Summary

Dept. of PAEDIATRIC NEPHROLOGY

General Information

UHID	APD1.0010925354	Patient Identifier	DELIP227036
Ward/Bed No	5th Floor Tower-II , 5th Floor T2 Ward, Bed no:3531		
Name	Baby PIHU .		
Age	2Yr 6Mth 6Days	Sex	Female
Address	JUDGES COLONY, Bareilly, Uttar Pradesh		
Primary Consultant	Dr. A. S. VASUDEV PAEDIATRIC NEPHROLOGY		
Admission Date	28-Sep-2018		
Discharge Date	30-Sep-2018		
Allergies	No Known allergy		
Diagnosis	"		

First Episode of INS admitted with steroid induced hypertension

Present Illness

History of Present Illness

Baby PIHU 2 years old female child and was admitted with high blood pressure. She was diagnosed have idiopathic nephrotic syndrome few days back and was started on oral steroids. Now had complaints of high BP associated with irritability and was admitted for monitoring and dose correction.

Clinical Examination

On Examination Conscious, oriented



Afebrile
 Pulse Rate: 80/minute
 Blood Pressure: 120/80 mmHg
 Respiratory Rate: 20/minute
 No clubbing / cyanosis / pedal edema / icterus / pallor / lymphadenopathy
 Chest: Bilateral clear
 CVS: S1, S2 Normal / No murmur / rub / gallop
 P/A: Soft, No tenderness, No distension
 CNS: No focal neurological deficit

Course In The Hospital & Discussion

She was admitted in ward and her BP's were closely monitored and dose of antihypertensives modified. As she continues to be in remission the dose of steroids was decreased to 20 mg / day (1mg/kg/day). She is now being discharged in stable condition with follow up and BP monitoring at home advised as BP are fluctuating.

ADVICE ON DISCHARGE

Diet Normal diet advised

Physical Activity As tolerated

Discharge Medication Syp. Omnacortil Forte 3.5 ml per oral twice daily
 Tab. Labetalol 100 mg 1/3rd tab twice daily at 6 am & 6 pm
 Tab. Envas 1 tab per oral 2.5 mg at 12 am and 5 mg at 12 pm.

To monitor BP at home.

Follow Up Review in physician office with Dr. A.S. Vasudev after 1 week with prior appointment. Kindly confirm your appointment on 011-26925858/26925801/2987
 AVAIL OF APOLLO HOME SAMPLE COLLECTION SERVICE (DELHI & NCR COVERED)

MONDAYS TO SUNDAYS : 7 AM – 5 PM

PLEASE CALL 011-29871090 & BOOK YOUR APPOINTMENT

Please note that Home Collection is complimentary

Pending Reports Kindly bring a copy of your bill to collect the pending reports from gate no-4(from respective labs & Gate No:7 for Radiology Reports)on week days,Monday to Saturday(8am-8pm)and Sunday(8am-2pm)

**IF you have any of the following symptoms, please contact your doctor or our CMO on
 +911126925888 / 26825555 / 29872001/2003**



1. Fever Of 101°F
2. Onset of new pain or worsening of previous pain.
3. Vomiting.
4. Breathing difficulty.
5. Altered level of consciousness.
6. Discharge from the operative wound.
7. Worsening of any symptoms.
8. Other significant concerns.

Please visit our website: www.apollohospdelhi.com

Dr. A. S. VASUDEV
PAEDIATRIC NEPHROLOGY
Primary Consultant


Registrar/Resident

India's First Internationally Accredited Hospital

Indraprastha Apollo Hospitals

Please understand your discharge prescription from your doctor before using the medicines.

You can contact Emergency Room Physician, INDRAPRASTHA MEDICAL CORPORATION LIMITED at 26925858 or 1066.

Typed by 149991

Page 3 of 3

IF PATIENT IS SHIFTED TO AN ICU/HDU, ATTENDANTS WILL BE REQUIRED TO VACATE THE BED/ROOM, AND MOVE TO THE ICU/HDU WAITING LOBBY.

ATTENDANT PASS

Patient's Name :

I.P. No. :

Room/Bed No. :

Date of Issue :

Issuing Authority



APDI.00109253547BELIP227036

Baby PIHU.

F/2Yr 28/Sep/2018 08:27:54 AM

Dr. A. S. VASUDEV



INDRAPRASTHA APOLLO HOSPITALS

Sarita Vihar, Delhi-Mathura Road, New Delhi-110 076

Phone : 2692 5858 / 2692 5801 Fax : 2682 3629

C. CIVIL Judge.

अ० भा० आ० सं० अस्पताल / A.I.I.M.S. HOSPITAL
बहिरंग रोगी विभाग / Out Patient Department



HOSPITAL PREMISES

New Patient

Dept Reg. 2018/003/0025447

General / ₹ 10

OPR-6

Paediatrics/Paediatric /Unit-I

कमरा/Room: 7

Name: BABY PIHU

Days: Mon, Thu (सोम, गुरु)

नाम: बबु पीहु

2Y महिला/F

D/O VINAY KUMAR

पिता: विनाय कुमार

Ph. 8218494213



UHID: 104020606

Date: 24/09/2018

no/O.P.D. Regn. No.

पता/Address

निदान/Diagnosis

दिनांक/Date

उपचार/Treatment

Info: Mother.

DOB: 24/3/2016

21

18kg
94cm

yo.

- Swelling of body - 04/9/18. →

- sup associated

? Red colored urine on a lute of illness (not true).

⇓

hw & managed at Bareilly

- Laxi

Enva 5-5mg
antidip 2.5

- Pred. fstr 13/9/18 →

(one - 4ml - 4ml) & 13ml/day.

⇓

Symptoms resolved.

Past h/o

fever/lower stool.
9m of age
by ~~fast~~

XBT

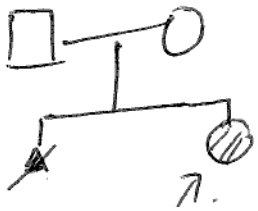

fam h/o: musculoskeletal

CLEAN AND GREEN AIIMS / एम्स का यही संकल्प, स्वच्छता से काया कल्प

अंगदान-जीवन का बहुमूल्य उपहार / ORGAN DONATION - A GIFT OF LIFE

O.R.B.O., AIIMS, 26588360, 26593444, www.orbo.org Helpline - 1060 (24 hrs service)

hr / Document Rev

< 3yr



18
94
SA 0-68

2/9/18

2/9/18

uenc: clb ⊖

0-1 urbc
no rbc

hb 13.2

TLC 16000 (N63 L34)

P/C 592 x 10³

WBC chcl. = 346

clb = 0.6

LDH = 808 U/L

creat = 0.1

ALT/AST = 26/48

uenc: 3+ rest

blt trace

2-3 urbc

0-1 rbc

granular casts +

Imp: Nephrotic Syndrome

initial episode

PLI

S. Albumin Ng
S. Creatinine U

T: Antidiuretic (ADP)

urine r/m

T: Envas 5 - 5

Now # 2055 9am }
3rd floor

P/E: mild dusky pink

sys MAD

No edema

Room no 6 = (BP) = 107/41

amb. off
envas 5

Ornamental forte
7-6 ml ml x 6wk (total)

2 meals started 13/9/18

- Cl Envas

2-wk