

DISCHARGE SUMMARY

NAME :	MR GORAKH NATH VERMA	DATE OF ADMISSION :	25/06/2015
SEX :	Male	DATE OF DISCHARGE:	03/07/2015
DOB/AGE :	69 Yrs	REGISTRATION NO	00594614
EPISODE NO	IP00326313		
CONSULTANT :	DR. YUGAL K MISHRA		

FINAL DIAGNOSES :

1. TYPE 2 DIABETES MELLITUS
2. CORONARY ARTERY DISEASE
3. TRIPLE VESSEL DISEASE
- * LVEF 45-50%

HISTORY OF PRESENT ILLNESS :

The patient is normotensive, diabetic, non smoker has no family history of ischemic heart disease. He underwent ortho surgery in the recent past. He is also diagnosed as acute onset LBBB and ACS. He underwent CAG which revealed severe triple vessel disease. He was admitted to FEHI for further management.

CLINICAL EXAMINATION :

At the time of admission, the patient 's pulse was 72/minute and BP was 140/80 mmHg. General: JVP was normal. No jaundice, pallor, clubbing, cyanosis or edema. CVS: S1, S2 normal. No murmur. Respiratory: Normal breath sounds. No added sounds. Abdomen: No hepatosplenomegaly. CNS: The patient is conscious and oriented to time, place and person. No neurological deficits.

PROCEDURE DONE :

SURGERY DONE BY DR. Y.K. MISHRA : OPCAB X 3, LIMA to LAD MID, RSVG to RCA DISTAL , RSVG to RI PROXIMAL through Sternotomy on 26/06/2015

undefined

Attested

HOSPITAL COURSE :



PATIENT NAME :	MR GORAKH NATH VERMA		
REGISTRATION NO	00594614	IPD NO :	IP00326313

The patient underwent OPCAB X 3, LIMA to LAD MID, RSVG to RCA DISTAL, RSVG to RI
 PROXIMAL through Sternotomy on 26/06/2015. Post operatively patient was put on inotropic support
 (infusion Norepinephrine and Dobutamine), due to hemodynamic instability, which was gradually
 tapered off on 2nd post op day. He is being transfused one unit of PRBC in view of low Hb(7.4) and at
 the time of discharge his (Hb 8.7). His general condition at the time of discharge is satisfactory.

MEDICATIONS DURING HOSPITAL STAY :

omeprazole+domperidone (pan -d),ketorolac (ketanov),fondaparinux (arixtra),frusemide (lasix),frusemide +
 furosemide (lasix),ramipril (cardace),bromhexine (bromhexin),human insulin regular
 (insure-r),paracetamol,n-acetylcysteine (mucosys),atorvastatin,Deplatt A,Neutrolin B,Haem Up

DIAGNOSTIC STUDIES:

2D ECHOCARDIOGRAPHY + COLOR DOPPLER 25/06/2015. Akinetic basal posterior, basal IVS, basal
 lateral, basal inferior wall. EF 45-50%. LA is dilated. Rest normal cardiac chamber dimension. DRA (A>E).
 Trace TR. PASP normal. No intracardiac clot/vegetation and PE.

CAROTIDS COLOR DOPPLER ULTRASOUND 25/06/2015. Bilateral normal vertebral arteries. Right -
 plaque in carotid bulb causing 20% luminal narrowing extending to prox RICA causing 20-25% luminal
 narrowing. Left - plaque in CB causing 20-30% lumina narrowing.

ARTERIAL PERIPHERAL COLOR DOPPLER ULTRASOUND (RIGHT LOWER LIMB) 25/06/2015

CONDITION ON DISCHARGE :

able.

Attested




Shri Ram Babu Gupta Heart & Medicine Center

DR. SUBHASH CHANDRA

डॉ. सुभाष चन्द्रा

M.D. (Hons.) M.R.C.P.(U.K.) D.T.M.&H. (U.K.) D.T.C.D.

परामर्श काय चिकित्सक एवं हृदय रोग विशेषज्ञ

डॉ. सुमित चन्द्रा

M.B.B.S. (Manipal), MRCP (Internal Medicine)
MRCP (Pulmology & Emergency Medicine)

Hospital : 85, Old Vijay Nagar Colony
Agra

निवास : 85, पुरानी विजय नगर कॉलोनी, आगरा

Mr. Gurukul Nath Verma


06/08/19
C.S.T

Dr. Mrs. Manju Gupta
MBBS. Medical
Superintendent

Dr. S.N. Yadav
M.D. (Stu.) F.C.C.S./CTLS

Dr. Manish Upadhyay

Rx.
1 Tab Atarva 10mg HS.
2 Tab Telma - H 40 100
3 Tab Concor 5mg 1/2 OD
4 Tab Amroyl 1mg OD
5 Tab Resuphyllin R 150 BD



Attested.
&

Diabetes
Hypertension
Post CABG (2018)

Actv
Diabetic diet
Explain about Hypoglycemia
Salt Restriction

नोट : कृपया वही दवा दें जो
लिखी है।

पूछताछ एवं नम्बर के लिए-9927437294

Facilities for - Cardiac, Monitring, Cardiac Pace Making, Computerised Tread Mill
Echocardiography, UGI Endoscopy, Colonoscopy + Haemodialysis & X-Ray are available

Shri Ram Babu Gupta Heart & Medicine Center

DR. SUBHASH CHANDRA

डॉ. सुभाष चन्द्रा

M.D. (Hons.) M.R.C.P.(U.K.) D.T.M.&H. (U.K.) D.T.C.D.

परामर्श काय चिकित्सक एवं हृदय रोग विशेषज्ञ

डॉ. सुमित चन्द्रा

M.B.B.S. (Manipal), MRCP (Internal Medicine)

MRCP (Pulmology & Emergency Medicine)

Hospital : 85, Old Vijay Nagar Colony

Agra

निवास : 85, पुरानी विजय नगर कॉलोनी, आगरा

Dr. Mrs. Manju Gupta

MBBS. Medical
Superintendent

Dr. S.N. Yadav

M.D. (Stu.) F.C.C.S./CTLS

Dr. Manish Upadhyay

Mr. Gorakhnath Verma
72 Y/M

5/02/19

C-S.T

as at Fortis

Func of

T₂DM

e-

HTN

I

CAD

① Tab. Atonva 30 HS

② Tab. Telma-H-40 OD

③ Tab. Concor 5 mg 1/2 OD

④ Tab. Amaryl 1 mg OD

⑤ Tab. Dantiphylin R 150 BD

Post CABG : 2015

Adv.

• Diabetic diet

• Explain about Hypoglycemia

• Salt restriction

Attestd

नोट : कृपया वही दवा दें जो
लिखी है।

पूछताछ एवं नम्बर के लिए-9927437294

Facilities for - Cardiac, Monitring, Cardiac Pace Making, Computerised Tread Mill
Echocardiography, UGI Endoscopy, Colonoscopy + Haemodialysis & X-Ray are available

Shri Ram Babu Gupta Heart & Medicine Center

DR. SUBHASH CHANDRA

डॉ. सुभाष चन्द्रा

M.D. (Hons.) M.R.C.P.(U.K.) D.T.M.&H. (U.K.) D.T.C.D.

परामर्श काय चिकित्सक एवं हृदय रोग विशेषज्ञ

डॉ. सुमित चन्द्रा

M.B.B.S. (Manipal), MRCP (Internal Medicine)

MRCP (Pulmology & Emergency Medicine)

Hospital : 85, Old Vijay Nagar Colony
Agra

निवास : 85, पुरानी विजय नगर कॉलोनी, आगरा

Dr. Mrs. Manju Gupta
MBBS. Medical
Superintendent

Dr. S.N. Yadav
M.D. (Stu.) F.C.C.S./CTLS

Dr. Manish Upadhyay

Mr. Gopal Nath Verma

6/05/19

CST.

Rec of
T₂DM
e-
Hm
&
CAD
e-
Post CABG : 2015

① Tab. Atova 10 HS
② Tab. Telma H-40 OD
③ Tab. Concor 5 1/2 OD
④ Tab. Amoyal 1 mg OD
⑤ Tab. Clariflun R 150 BD

Adv.

- Diabetic diet
- Explain about Hypoglycaemia
- Salt restriction

↓
S.S.
→

Attested
by

नोट : कृपया वही दवा दें जो
लिखी है।

पूछताछ एवं नम्बर के लिए-9927437294

Facilities for - Cardiac, Monitoring, Cardiac Pace Making, Computerised Tread Mill
Echocardiography, UGI Endoscopy, Colonoscopy + Haemodialysis & X-Ray are available

Dr. Naushad Ahmad
 MBBS, D.Card
 Clinical Cardiologist
 Divine Heart Hospital, Lucknow
 Formerly at Fortis Escorts, New Delhi

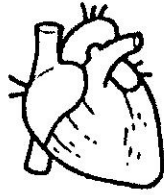

परामर्श का दिन
 महीने का दूसरा और चौथा रविवार
 समय
 सुबह ९ बजे से २ बजे तक
 शाम ४ बजे से ७ बजे तक

मनने का दिन
 महीने का दूसरा और चौथा अतवार
 وقت:
 सुबह ९ बजे से २ बजे तक
 शाम ४ बजे से ७ बजे तक

Name Mr. Gopalakrishna Verma

Age/Sex 74 Y-M

21 JUL 2019

Diabetes
 Hypertension

Wt 67 Kg

Post CABG (2015)

Pulse min

BP 140/80 mmHg

Chest-Clear BL

Adm. Cap. Ecosprin - AV 75 mg HS

Tab. Telma - H 40 mg OD

Tab. Concor 5 mg $\frac{1}{2}$ Tab OD

Tab. Alovra 10 mg OD Tab. Amaryl 1 mg OD

Tab. Deriphylline - R 150 mg BD

Patient can go for
 Cataract surgery
 with gap of 4 days
 of Aspirin 75

(N) 2 months

Attested,

Shri Ram Babu Gupta Heart & Medicine Center

DR. SUBHASH CHANDRA

डॉ. सुभाष चन्द्रा

M.D. (Hons.) M.R.C.P.(U.K.) D.T.M.&H. (U.K.) D.T.C.D.

परामर्श काय चिकित्सक एवं हृदय रोग विशेषज्ञ

डॉ. सुमित चन्द्रा

M.B.B.S. (Manipal), MRCP (Internal Medicine)

MRCP (Pulmology & Emergency Medicine)

Hospital : 85, Old Vijay Nagar Colony
Agra

निवास : 85, पुरानी विजय नगर कॉलोनी, आगरा

5/8/15

Dr. Mrs. Manju Gupta
MBBS. Medical
Superintendent

Dr. S.N. Yadav
M.D. (Stu.) F.C.C.S./CTLS

Dr. Manish Upadhyay

To whom it may concern

This is to certify that Shri Govind
- Nath Verma aged 72 yrs has been

suffering with Post CABG (Fortis Escort)
2015

also
He is suffering with Diabetes Mellitus
and hypertension.

He is under my 2 and

Supervision for last six months

Attested

&

नोट : कृपया वही दवा दें जो
लिखी है।

Dr. Subhash Chandra
M.D. (Hons.) M.R.C.P.(U.K.) D.T.M.&H. (U.K.) D.T.C.D.

पूछताछ एवं नम्बर के लिए-9927437294

Facilities for - Cardiac, Monitring, Cardiac Pacing, Computerised Tread Mill
Echocardiography, UGI Endoscopy, Colonoscopy, Haemodialysis & X-Ray are available



CENTRE FOR SIGHT

Every eye deserves the best

Dr. MAYANK MAHAJAN

MRD No: CFS-AGRA3/27500

Mr. G.N VERMA, 72 Y, MALE

DATE: 02-May-2019 10:27:57

SCFRI

Complaint/s LE- Blurring of vision.

Ophthalmic Examination

VISION UNAIDED

Right Eye
6/18

Left Eye
6/36P

Tonometry Record

NCT

18.0mmHg

Right Eye

Left Eye
12.0mmHg

Systemic Illness

- ✓ CAD+ 4 Years & By pass surgery done 4 years back
- ✓ Hypertension Since 4Year(s)
- ✓ Diabetes Mellitus Since 21Year(s) 11Month(s) 30Day(s)

Optometrist findings

	Sph	Cyl	Axis	Add	DVA	NVA
RE	plane	-	-	+2.50	6/18 with ph 6/18	n12
LE	0.0	-1.50	100	+2.50	6/36 with ph 6/18	n18

Advice/ Plan of Care

OTHER

Next visit on [With Prior Appointment]

Diabetes

Retina opinaoa

SLE ← NS2
NS2 → ALL
(BE) NS1-2 + PSC

Fundus

Attested

⊙ Cataract

⊙ S/P Grid laser *Dr. MAYANK MAHAJAN*

① → will receive repeat review & retina after 2 weeks

② → Cataract Sx ↓ VV GUP only after retina and cardiac clearance

A UNIT OF NEW DELHI CENTRE FOR SIGHT LTD.

Regd. Office: B-5/24, Safdarjung Enclave, New Delhi-110029 Tel: +91- 11-45738888, 41644000 Fax: +91-11-41651744 Website: www.centreforsight.net

Safdarjung Enclave 011-45738888	Przet Vihar 011-43097930/31/34	Dwarka 011-41524300/01/05	Villapuri 011-25412976/77	Rohini 011-43099700/03	Rajouri Garden 011-47401363/64	Ashok Vihar 011-43728774/75	Pusa Road 011-30633991/90	Okhla 011-41059300/01/02	Gurgaon Sec 29 0124-4210317/18	Gurgaon New Railway Road 0124-2220101/1101/2101	Fardeshah 0129-400441/42	
1. Durgam 0171-2638870	Agra 7060411160	Moradabad 0591-2452405/07	Jalpur Bahiya Nagar 0141-4910713	Jalpur Vahabi Nagar 0141-4303024	Ajmer 0145-2442000/888	Jodhpur 0291-2613242/44	Indore Vijay Nagar 0731-4001400	Indore Agrasa Square 0731-4090877	Vadodra Ganga Circle 0265-539911/05	Indapur Viji 057434559	Bhopal 0672-2440611	
Anand 0260-245300	Surendranagar 0155062555	Bhavnagar 0278-2365542	Rajkot 0281-2240241	Hyderabad Banjara Hills 040-40043500	Hyderabad Kukatpally 040-42045594/95	Hyderabad Saifabad 040-66364808	Mumbai 022-26283610	Karnal 0851-8253276	Kathua 0856-2258877	Rajahmundry 0883-2448555	Vijaywada 0866-2548050	Vizag 0891-2507475