



ADVANCE DIAGNOSTIC CENTRE MOHAN PATHOLOGY LAB 16 SLICE CT SCAN



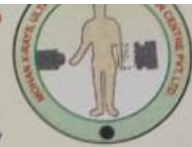

CT & PLAIN X-RAY, ULTRASOUND, COLOUR DOPPLER & PATHOLOGY
14, Gandhi Nagar, Opp. City Station, Near Roadways Bus Stand, Rampur Road, Moradabad-244001
Mob.: 9219558663, 9219558664
Timing : Monday to Saturday 9:00 AM to 8:00 PM, Sunday 9:00 AM to 2:00 PM

Dr. Ram Mohan Agarwal
M.B.B.S., F.C.G.P., F.I.C.N., D.M.R.E. (Gold Medalist)
M.R.I.A., M.I.C.R., M.I.F.U.S.M.B. (Radiologist & Sonologist)
SENIOR C.T., M.R.I. & U.S. SPECIALIST
Professionally Trained AT: S.G.P.G.I (Lucknow)
P.G.I (Chandigarh), A.I.I.M.S., M.A.M.C. (Delhi)
J.K. Institute of Radiology & Cancer Research (Kanpur)

Dr. (Mrs.) Rekha Agarwal
M.B.B.S., D.G.O., P.G.D.C.P., M.I.F.U.S.M.B.

Dr. Rajat Agarwal
M.B.B.S., M.D. (Radiodiagnosis)

Dr. (Mrs.) Priya S. Agarwal
M. D. Pathology

(16 SLICE CT SCAN MACHINE AVAILABLE)

NAME:- MRS. ARCHANA SINGH AGE/SEX. 36YRS/F.

REF.BY:- DR. A.K. SINGH MS, M. Ch

DATE : 18.6.2019

MRI CERVICAL SPINE.

Multiplanar MR imaging of the cervical spine was done in sagittal and axial planes using a dedicated spine array coil on a 1.5 Tesla . T1, T2 weighted and STIR weighted images were obtained in sagittal and axial planes.

- Straightening of cervical spine is noted with loss of normal curvature.
- T2 weighted images demonstrates diffuse postero-lateral disc bulge at C5/C6 & C6/C7 inter-vertebral levels indenting the thecal sac & narrowing it .
- Cervical discs are desiccated.
- Vertebral bodies are normally aligned with normal cortical and marrow signals else where.
- Posterior neural arches are normal.
- Facet joints are congruent.
- Cord is central & normal in caliber and shows normal signal intensity.
- Thecal sac is normal else where.
- Epidural fat planes are maintained.
- Pre and para vertebral soft tissues are normal.

IMPRESSION: - These findings are suggestive of :-

- (1) Straightening of cervical spine noted with loss of normal curvature.
- (2) Diffuse postero-lateral disc bulge noted at C5/C6 & C6/C7 inter-vertebral levels indenting the thecal sac & narrowing it .
- (3) Desiccated cervical discs .

Advised:- Further investigations, if needed.
Thanks for referral

Rajat
DR. RAJAT AGARWAL
M.D. Radiodiagnosis

DR. RAM MOHAN AGARWAL
Consultant Radiologist

Self Attested
Archana

NOTE • These Findings should always be considered in correlation with the Clinical and other Investigation findings.
• Discourage Sex Determination to Stop Female Feticide. • **NOT FOR MEDICOLEGAL PURPOSE**
• Please dont leave the films exposed to Sunlight