

03/07/2020 07:56 \*\* CONTINUED FROM PREVIOUS PAGE \*\*

BP - 130/80  
PR - 96 / MIN  
RR - 18  
AFEBRILE

ANTHROPOMETRY - WT - 64 KGS  
HT - 1.67 M  
BMI - 22.9

NO PALLOR , CYANOSIS , ICTERUS , CLUBBING

BREASTS AND THYROID NORMAL

CVS & RS - NAD

P/A - SOFT , VAGUE SUPRAPUBIC MASS PALPABLE  
PREV SCAR OF OPEN CYSTECTOMY + HEALTHY

P/S - CERVIX HEALTHY , NULLIPAROUS OS , NO DISCHARGE , VAGINA HEALTHY

P/V - AP MASS FELT OF ABOUT 14 WEKS SIZE , MOBILE , FIRM .

LEFT FORNIX - FULL , VAGUE CYSTIC MASS FELT - NON TENDER , NOT FIXED , UT NOT FELT SEPARATELY FROM THE MASS , UT BULKY

P/R - RECTAL MUCOSA FREE , NO NODULARITIES , ANT WALL - VAGUE MASS FELT - 4\*5 CM SIZE , NON TENDER

HOSPITAL COURSE:

PATIENT ADMITTED AND INVESTIGATIONS SENT . PATIENT TAKEN UP FOR SURGERY AFTER PAC CLEARANCE

SURGICAL PROCEDURE:

LAPAROTOMY + ADENOMYOMECTOMY + ENDOMETRIOTIC CYST DRAINAGE UNDER GA BY DR APARNA / DR ANAMIKA / DR SUSHMITHA / DR AKANSHA / DR DEEKSHA

INTRA OP

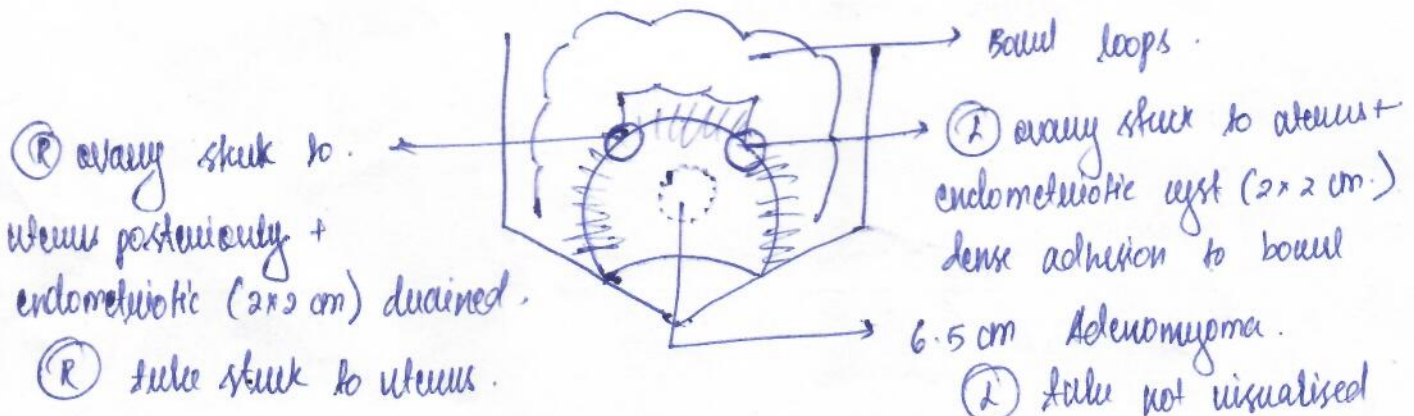

\*\* THIS NOTE CONTINUED ON NEXT PAGE \*\*