

"WE TREAT, HE CURES"

आलोक हॉस्पिटल

Amit B. Patel with Sciences LLP

Block - 4F, अक्ली, बादागली
दूरभाष 0542-2813787 9400306200



5

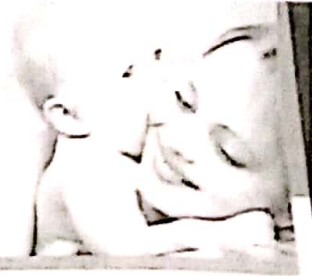

उत्तमजैलो नुविधा उपलब्ध

डॉ. प्रगति
3-10

आयु: 27/11 दिनांक 6/12/19

डॉ (श्रीमती) अर्चना मिश्रा

एम० बी० बी० एस०, एम० डी० (गाइनी० एंड आब्ज०)
एफ.आई.सी. एम.सी.एच.

C/o Pain in Rt. breast.

Adv.

(सर्वोत्तम एवं संपूर्णतः परीक्षा द्वारा)

आई.एम.एस., बी.एच.एच.

परिचय प्रसूति एवं स्त्री रोग विभाग

रजि० न० : 20054

Sonomammography
for both breast. (11)
6/12/19

प्राथमिक का समय

सुबह 10 से 12 बजे तक

साय 4 से 6 बजे तक

दृष्टिकार अवरुद्ध

Prognosticated

A. Mishra

Self attested
Pragati
23/11/2020

Scanned with CamScanner

| | | | |
|--------------|--------------------|----------|------------|
| Patient: | MISS PRAGATI | Sex/Age: | 27 yrs/F |
| Ref. Doctor: | Dr. ARCHANA MISHRA | Date: | 06/12/2019 |

ULTRASOUND BREASTS

Both breasts show fibro-fatty parenchyma with areas of glandular parenchyma.

A well-defined hypoechoic mass of about 12.7 x 12.0 mm is seen in outer upper quadrant of right breast at 9 - 10 O'clock position with minimal internal vascularity and on elastography showing benign characteristics. Surrounding breast parenchyma appears normal.

No obvious skin thickening or nipple retraction is delineated.

No obvious collection or ductal ectasia is delineated.

No obvious axillary lymphadenopathy is delineated.

OPINION:

FIBROADENOMA RIGHT BREAST
FIBROADENOSIS BOTH BREASTS


Dr. Aaditya Kumar Singh, MD

Self attested
Pragati
29/11/2020

Scanned with CamScanner

11RD - 3511185
UNIVERSITY STUDENTS HEALTH CARE COMPLEX
विश्वविद्यालय छात्र स्वास्थ्य सेवा संकुल

काशी हिन्दू
विश्वविद्यालय



BANARAS HINDU
UNIVERSITY

(HEALTH DIARY/ स्वास्थ्य पुस्तिका)



(Dr. K. L. Ganguly)
Chief Medical Officer In-charge

DIARY NO: LAW-2122
SEX: F
D. O. B: 03-05-1992
SUBJECT: -----
FACULTY: LAW
F, REC. NO: V800308
ISSUE DATE: 07-12-2019
VALIDITY: 29-02-2020

NAME: PRAGATI
B-GROUP:
CLASS: PH.D
SESSION: 2019-2020
ENROLL NO: 315329
F. REC. DATE: 12-04-2019
COPY NO: 05

*Self attested
Pragati
29/12/2020*

Scanned with CamScanner

| तिथि | विवरण |
|-----------------|--|
| 10/12/19 218 | Amulya H. Prasad Gachhi. |
| | UTG! (2x7mm x12.0mm Schneider Schneider |
| | R |
| | o - Tamoxifen (20) 125 mg |
| | o - Cycet 90 125 mg |
| | o - Simvast 17 125 mg x 1m |
| | Repeat follow up |
| | Dr. A.R. KHANNA Dr. PUJHET Dr. S.K. TIWARI प्रीति एंकेडिंग डॉ. प्रतीति इंटरनेट केंद्र Tuesday / मंगलवार कमरा नं०-114 SOPD |

| तिथि | विवरण |
|---------|--------------------------------|
| 11/1/20 | R |
| | o - Tamoxifen (20) 125 mg |
| | o - Simvast 17 125 mg |
| | o - Simvast Plus 125 mg x 1m |
| | Ultrason 125 for |
| 29/2/20 | R |
| | o - Tamoxifen (10) 125 mg |
| | o - Neutrim fort 125 mg |
| | o - Neutrim MR 125 mg x 10 |
| 7/4/20 | R |
| | o - Tamoxifen (10) 125 mg x 1m |
| | - Neutrim MR 125 mg x 10 |
| | o - Anril Plus 125 mg x 15 |

self attested
Pragati
29/4/2020

11/1/2020

- Rx
- o - Tamoxifen (20) 125 mg
 - o - Simvastatin 17 125 mg
 - o - Simvastatin Plus 125 mg x 10

Ultracet 125 for

[Signature]

29/2/2020

- Rx
- o - Tamoxifen (10) 125 mg
 - o - Meloxicam forte 125 mg
 - o - Meloxicam MR 125 mg x 10

[Signature]

7/4/20

- Rx
- o - Tamoxifen (10) 125 mg x 10
 - Meloxicam MR 125 mg x 10
 - o - Amitriptyline 125 mg x 15

[Signature]

self attested
Pragati
20/11/2020

12/02/2020

Hand in hand
Plan in the shoulder
Kantaban (amv)
for 6 months

0 - Election (12/1/20)
- (yours) document
0/0 - Prayers (1000) (12/1/20)
+ 2 m

[Faint handwritten notes]

Self attested
Pragati
29/11/2020