

**Dr. Ratan Rathod**  
D.M. (Cardiology)  
CARDIOLOGIST & PHYSICIAN  
Professor & HOD Cardiology,  
MGM Medical College, Navi Mumbai



**HEALTHY  
HEART**

ATTACHED TO

**MGM NEW BOMBAY HOSPITAL**  
Sector-3, Vashi, Navi Mumbai  
TEL.: 2250666777 / 2266464748

**FORTIS HIRANANDANI HOSPITAL**  
Sector-10, Vashi. TEL.: 3919 9222

Date: 28/9/19

Rx

Mr Upadhyay

12/10/20

Asw  
Lipid profile  
↓ Uric acid 3.3 T  
↓ Creatinine 1.5  
Chol  
Mr sugar  
T ASA 20  
1-0  
T Loda 2.5  
1-0  
T Ranexa 2.5  
1-0  
T ~~Zivast~~ Zivast 6  
0 1/2 alt day  
T Felvix 40 mg  
0 1

CLINIC: Maratha Bhavan, Shop No. 10, Sector-15, Vashi, Navi Mumbai  
TIME: 6.00 to 8.00 p.m. TEL: 2789 1120 / 9869 449406

Self Attest  
Arjun Prabhakar  
29/11/20

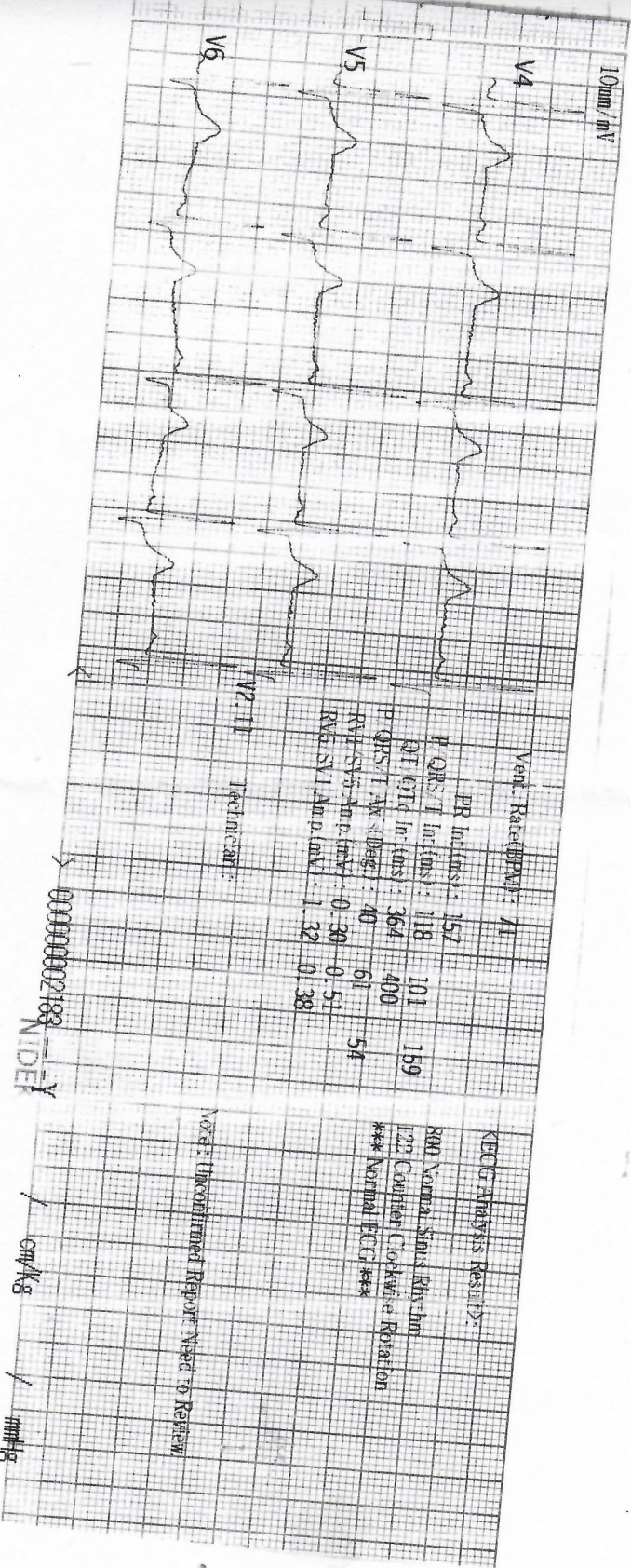

Vent. Rate (bpm): 71  
 PR Interval: 157  
 P-QRS-T Int. (ms): 118  
 QT (ms): 364  
 P-QRS-T Ax (Deg): 40  
 RV/STV: m.p. (mV): 0.30 0.51  
 RV6 SV1 Amp. (mV): 1.32 0.38

V2, T1 Technician:

00000002183 NIDER

ECG Analysis Results:

800 Normal Sinus Rhythm  
 122 Couplet Clockwise Rotation  
 \*\*\* Normal ECG \*\*\*

Note: Unconfirmed Report Used for Review

cm/kg mmHg

Self Affair  
 Grandfather  
 02.11.2020

# ELECTROCARDIOGRAPHIC REPORT



**Dr. Ratan Rathod**

D.M. (Cardiology) (Bom)  
CARDIOLOGIST



NAME: M.R. Upadhyay AGE / SEX: \_\_\_\_\_

ADDRESS \_\_\_\_\_

*Signature*

*Self A/E  
Arjun Bhatnagar  
29-11-19*

MACSO ENG ADS 2019-09-28 19:14:16

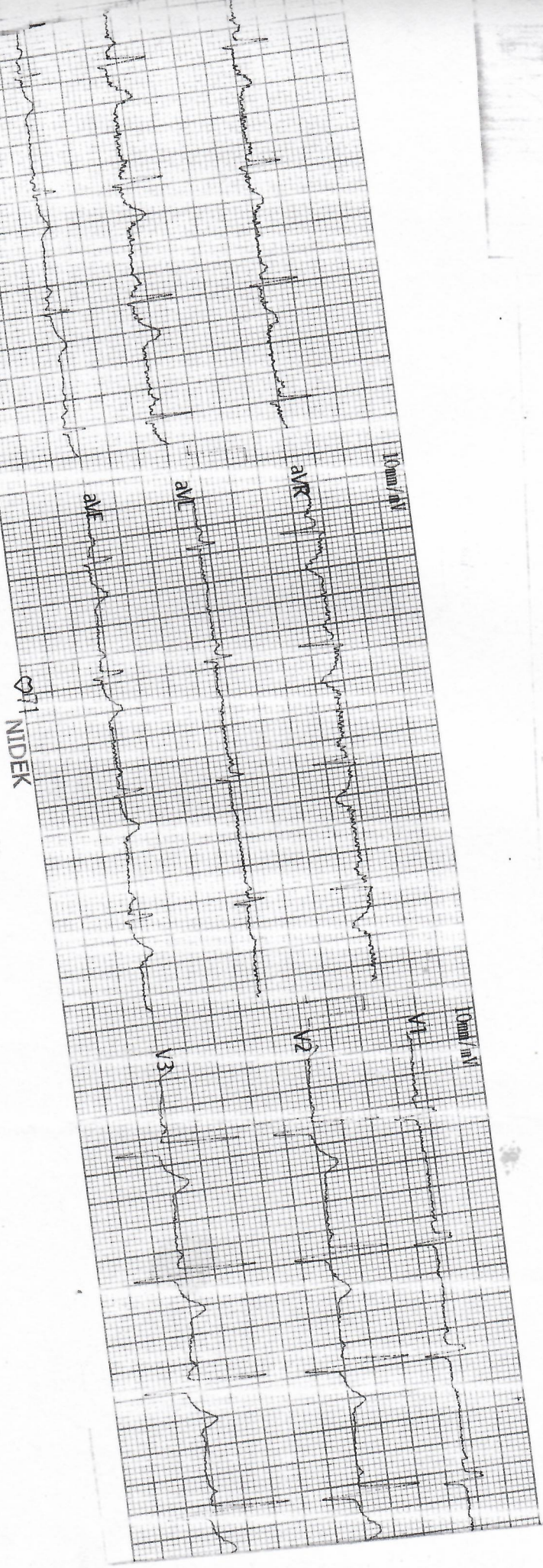

Q71 NIDEX

Self Atrial  
Revised by  
30.11.19