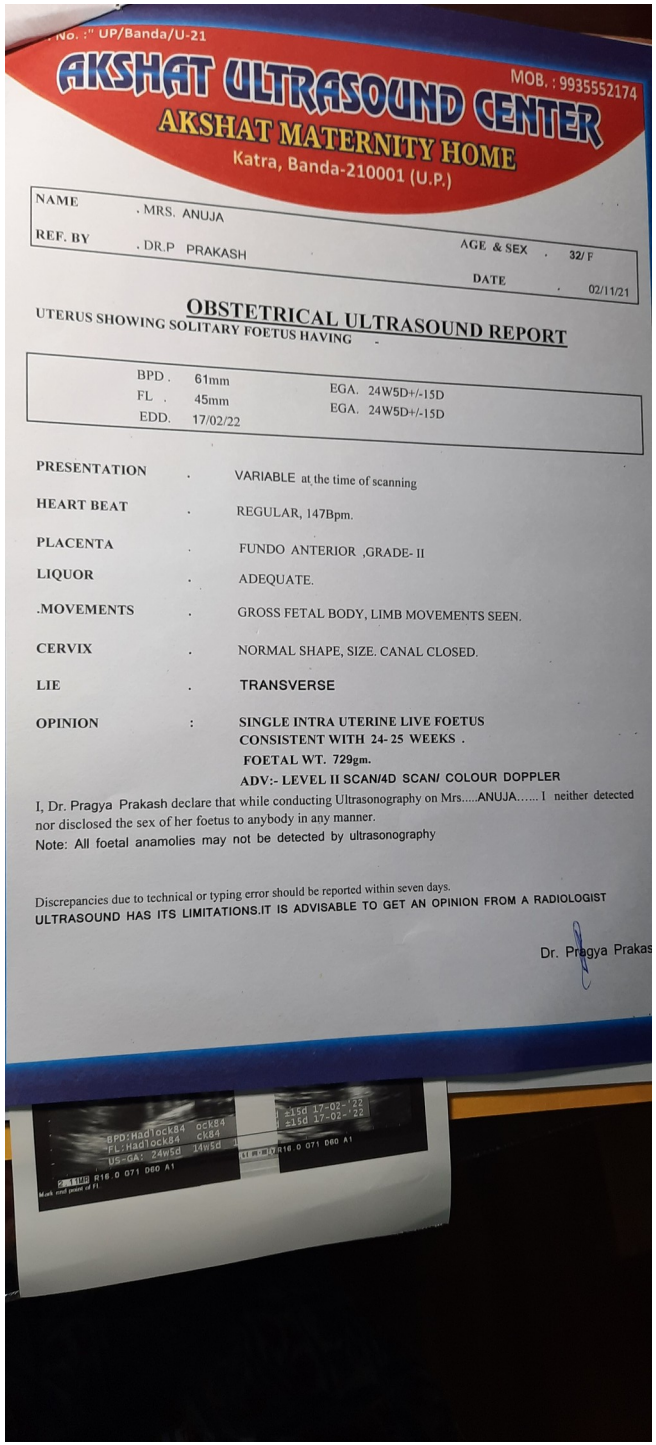

No. :" UP/Banda/U-21

AKSHAT ULTRASOUND CENTER

MOB. : 9935552174

AKSHAT MATERNITY HOME

Katra, Banda-210001 (U.P.)

NAME . MRS. ANUJA

REF. BY . DR.P PRAKASH

AGE & SEX . 32/ F

DATE . 02/11/21

OBSTETRICAL ULTRASOUND REPORT

UTERUS SHOWING SOLITARY FOETUS HAVING -

BPD .	61mm	EGA. 24W5D+/-15D
FL .	45mm	EGA. 24W5D+/-15D
EDD.	17/02/22	

PRESENTATION . VARIABLE at the time of scanning

HEART BEAT . REGULAR, 147Bpm.

PLACENTA . FUNDO ANTERIOR ,GRADE- II

LIQUOR . ADEQUATE.

.MOVEMENTS . GROSS FETAL BODY, LIMB MOVEMENTS SEEN.

CERVIX . NORMAL SHAPE, SIZE. CANAL CLOSED.

LIE . TRANSVERSE

OPINION : **SINGLE INTRA UTERINE LIVE FOETUS CONSISTENT WITH 24- 25 WEEKS .**
FOETAL WT. 729gm.
ADV:- LEVEL II SCAN/4D SCAN/ COLOUR DOPPLER

I, Dr. Pragya Prakash declare that while conducting Ultrasonography on Mrs.....ANUJA..... I neither detected nor disclosed the sex of her foetus to anybody in any manner.

Note: All foetal anamolies may not be detected by ultrasonography

Discrepancies due to technical or typing error should be reported within seven days.

ULTRASOUND HAS ITS LIMITATIONS.IT IS ADVISABLE TO GET AN OPINION FROM A RADIOLOGIST

Dr. Pragya Prakas