

DR. SATYARTH CHAUDHARY

M.D.(MEDICINE), D.M. (GASTROENTEROLOGY)
EUS FELLOWSHIP (C.M.U. , SHENYANG)
ESD POEM FELLOWSHIP (FUDAN UNIVERSITY, SHANGHAI)

ENDOSCOPY

Patient Name : SUSHIL KUMAR SINGH

Age/Gender : 37/Male

Date : 09/Jan/21

Referred By SELF

Unit No

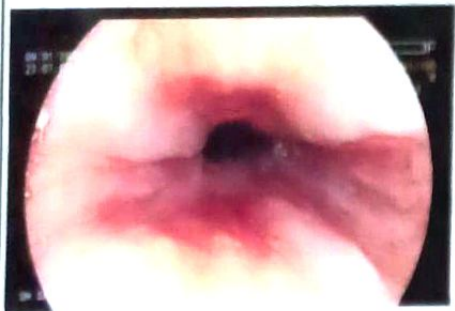

MEDICATIONS : Topical xylocaine Viscous (2%).

PROCEDURE : Esophago-Gastro-Duodenoscopy

Esophagus : Normal

STOMACH : Normal

DUODENUM :

1st Part : Normal.

2nd Part : Normal.

IMPRESSION : NORMAL STUDY

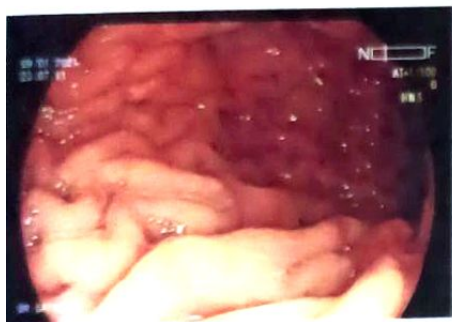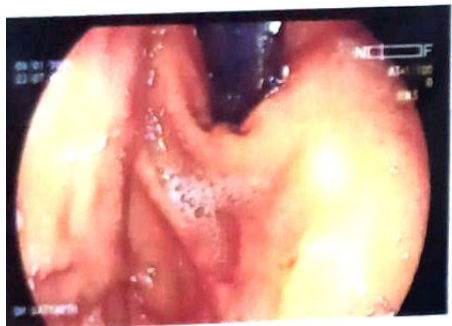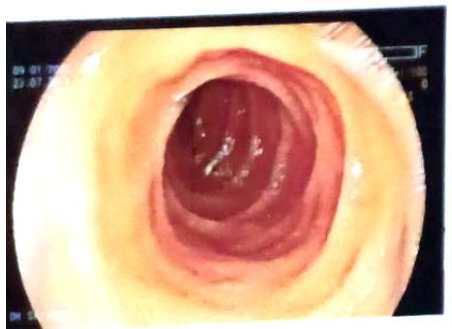

DR SATYARTH CHAUDHARY
M.D(Medicine),D.M(Gastroenterology)

DR. SATYARTH CHAUDHARY

M.D.(MEDICINE), D.M. (GASTROENTEROLOGY)
EUS FELLOWSHIP (C.M.U. , SHENYANG)
ESD POEM FELLOWSHIP (FUDAN UNIVERSITY, SHANGHAI)

COLONOSCOPY

Patient Name : SUSHIL KUMAR SINGH

Age/Gender : 37/Male

Date : 09/Jan/21

Referred By : SELF

Unit No :

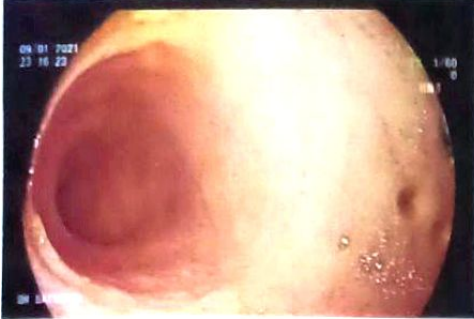

MEDICATIONS : IV Tramadol, IV Buscopan

PROCEDURE : Flexible Full length colonoscopy.

INSTRUMENT : Olympus video Colonoscope.

ANAL CANAL : Normal.

RECTUM : Grade 2 internal hemorrhoids

SIGMOID COLON : Normal.

DESCENDING COLON : Normal.

Tr. COLON : Normal.

ASCENDING COLON : Normal.

CAECUM : Superficial ulcer seen

I.C. Valve : Gaping of I/C valve

T.Ileum : Normal.

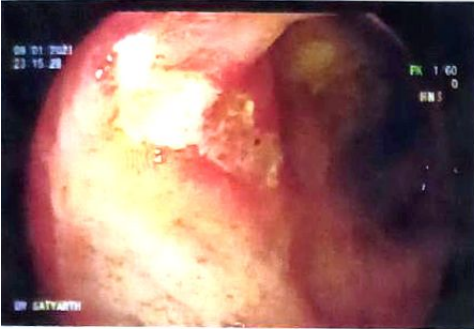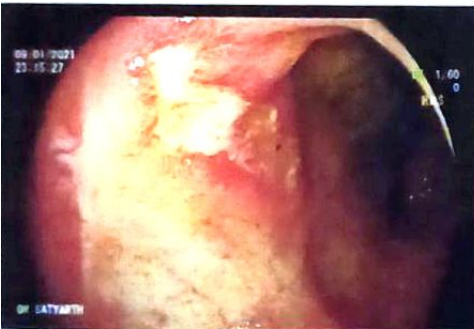

IMPRESSION : GRADE 2 INTERNAL HEMORRHOIDS
COLONIC ULCER, BIOPSIES TAKEN

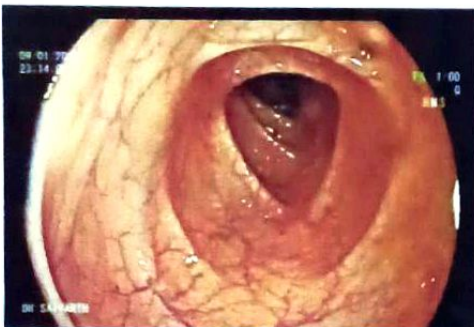

DR SATYARTH CHAUDHARY
M.D(Medicine),D.M(Gastroenterology)

डा० सत्याथ चौधरी पेट, आँत एवं लिवर क्लीनिक

Dr. SATYARTH CHAUDHARY

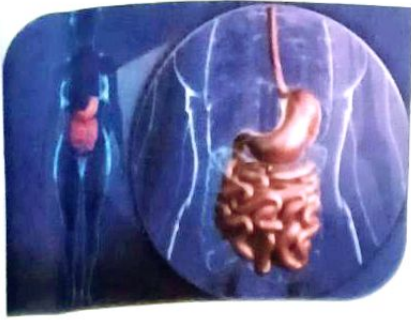

POE

UPMC Reg No. : 81952

M.D. (Medicine), D.M. (Gastroenterology)
EUS Fellowship (C.M.U. Shenyang, China)
ESD POEM Fellowship (Fudan University, Shanghai)
D.B. ENTEROSCOPY Fellowship
(Jichi Medical University, Japan)
Ex. Senior Resident ILBS, New Delhi
Consultant Gastroenterologist
Hepatologist & Interventional Endoscopist
पेट, आँत एवं जिगर रोग विशेषज्ञ

Rx Ms. SUSHIL KUMAR, 37/M

DATE 09/01/2024

- No of motions = 2/day
- PR bleed on straining
- Vomiting.
- Pain in abdomen around umbilicus

Ascending Colon
Bx: Lymphocytic
Colitis

- Adv
- Peglax in 2L of water
(2-4 pm).
 - Colonoscopy @ 8 pm
 - UQUIDS rally.

/A-6, रामा प्लाजा काम्प्लैक्स, स्टेट बैंक कॉलोनी, गढ़ रोड, मेरठ-250002

म्पर्क करें - 7900977778

इमरजेंसी सम्पर्क - 7055277778

पहर 12.00 बजे से सायं 3.00 बजे तक

पर्चा 5 दिन के लिये मान्य हैं
रविवार पूर्ण अवकाश

NOT FOR MEDICO LEGAL PURPOSE

Adv.

- Mantoux
- CBC, ESR

- Rx.
- Mesacol CR 1g | Pentasa 1g
1 _____ 1
 - Tab. Akusit - 4
4 _____
 - Tab B-long 40g
1 _____
 - Tab Drotin-DS
1 _____

for 1 week

- Cap. Razo-L
1 _____
30 min before breakfast

for 1 week

- Lactifiber powder

for 1 week 2ty
ns ↓

24/1/2024

S/B Dr. Satyarth Chaudhary

- Rx.
- Tab PRUVICT 1mg
_____ 1ty
 - Lactifiber powder
x _____ 2ty
 - Tab. Akusit - 4
4 _____
 - Tab. B-long 40g
1 _____
 - Mesacol CR 1g
1 _____
 - Cap. Razo-L
_____ x

for 1 month

डा० सत्यार्थ चौधरी पेट, आँत एवं लिवर क्लीनिक

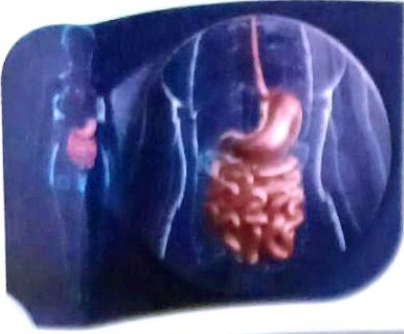

Dr. SATYARTH CHAUDHARY

M.D. (Medicine), D.M. (Gastroenterology)

F.I.S. Fellowship (F. M. U. Shenyang, China)

F.O.R. Fellowship (Fudan University, Shanghai)

F. R. ENTEROLOGY Fellowship

Osaka Medical University, Japan

F. Senior Resident I.D.S. New Delhi

Consultant Gastroenterologist

Hepatologist & Interventional Endoscopist

पेट, आँत एवं जिगर रोग विशेषज्ञ

UPMCI Reg No. : 81952

FOC

Rx SUSHIL KUMAR, 37/M

DATE 03/4/2021

ATT started on 09/01/2021

- Tab Relinex (300/600mg) ^{1p}
- Tab B-long 40mg
- Tab. Meberex SR 200mg
- Mucosal CR 1g
- Cap. Razo-L
- Tab Folvite 5mg

for Imonty ^{each fiber} powder

1/A-6, रामा प्लाजा काम्प्लैक्स, स्टेट बैंक कॉलोनी, गढ़ रोड, मेरठ-250002

सम्पर्क करें - 7900977778

इमरजेसी सम्पर्क - 7055277778

दोपहर 12.00 बजे से सायं 3.00 बजे तक

रविवार पूर्ण अवकाश

NOT FOR MEDICO LEGAL PURPOSE

पर्चा बनने की तिथि से 5 दिन के लिये मान्य