



www.sgrh.com



Sir Ganga Ram Hospital

Ganga Ram Institute for Postgraduate Medical Education & Research
Rajinder Nagar, New Delhi



Dr. (Prof.) Ashish Kumar

MBBS, MD, DM (Gastro)

Senior Consultant Gastroenterology

SPECIALIST OF LIVER & DIGESTIVE DISEASES

Visiting Fellow National Cancer Center, Japan

Awarded Best Research Paper Award by GRIPMER

Registration No. : DMC 26640

Clinic: F-93, Sir Ganga Ram Hospital

Time : 8 - 10 AM, Mon. to Sat.

Mobile : +91-9312792573

E-mail : ashishk10@yahoo.com

Website : www.DrAshishKumar.com

Twitter : @DrAshish_Kumar

For Appointments Call :

+91-11-25750000, 42254000

or book online at : www.sgrh.com/appointments

26-Feb-2021

MR V.K. SINGH

wt 63

M 54

- Diagnosis :-
- ① Diabetes Mellitus
 - ② Recurrent Acute Pancreatitis
Underlying Chronic Pancreatitis
 - ③ Whipple's Surgery . (2012)
 - ④ Iron deficiency Anemia

Rx

+ (A) TAB CREON 25000	① — ① — ①
+ (B) TAB ANTOXIPAN	① — x — x
+ (C) CAP PANTOCID-DSR	① — x — x
+ (D) TAB GLYCIPHAGE SR 4gm	① — x — ①
✓ (E) TAB LUPINEME	x — x — ①

6 months

FOR ANY EMERGENCY CONTACT : 91-9650066604

20-Aug-2021

TAB LUPINEM

x ——— (1) ——— x

TAB GEMCAL-D₃

x ——— x ——— (1)

x 3 months

1
/



www.sgrh.com



Sir Ganga Ram Hospital

Ganga Ram Institute for Postgraduate Medical Education & Research
Rajinder Nagar, New Delhi



Dr. (Prof.) Ashish Kumar

MBBS, MD, DM (Gastro)

Senior Consultant Gastroenterology

SPECIALIST OF LIVER & DIGESTIVE DISEASES

Visiting Fellow National Cancer Center, Japan

Awarded Best Research Paper Award by GRIPMER

Registration No. : DMC 26640

Clinic: F-93, Sir Ganga Ram Hospital

Time : 8 - 10 AM, Mon. to Sat.

Mobile : +91-9312792573

E-mail : ashishk10@yahoo.com

Website : www.DrAshishKumar.com

Twitter : @DrAshish_Kumar

For Appointments Call :

+91-11-25750000, 42254000

or book online at : www.sgrh.com/appointments

RND
1000045-

21-Feb-2020

MR V.K. SINGH

Wt 63

M 53

Diagnosis :- ① DIABETES MELLITUS

② RECURRENT ACUTE PANCREATITIS

2007
May 2012
Oct 2012
July 2018

(Underlying chronic pancreatitis)

③ FOLLOW UP CASE OF WHIPPLE'S SURGERY
IN APR 2012 FOR PERI-AMPULLARY CA.

- Hemogram ✓
- LFT ✓
- KFT ✓
- HbA_{1c} -
- Lipids ✓
- FSH ✓
- Iron profile ✓
- Vit B₁₂ -
- HbS Ag ✓
- VID -
- B/Surgeon (F) -

Rx

- | | | | |
|---------------------------|---|---|---|
| ① TAB CREON 25000 | ✓ | ✓ | ✓ |
| ② TAB ANTOXIPAN | ✓ | ✓ | ✓ |
| ③ CAP PANTOCID-DSR 40 | ✓ | ✓ | ✓ |
| ④ TAB CIPLAR LA 40 | ✓ | ✓ | ✓ |
| ⑤ • TAB LIBOTRYP 125/5 | ✓ | ✓ | ✓ |
| ⑥ TAB GLYCIHAGE SR 1gm | ✓ | ✓ | ✓ |
| ⑦ • CAP LUMIA 60K | ✓ | ✓ | ✓ |
| ⑧ TAB COBADEX-CZS | ✓ | ✓ | ✓ |
| X ⑨ • RESOURCE DIABETIC X | ✓ | ✓ | ✓ |
| ⑩ • TAB BILYASA 4mg | ✓ | ✓ | ✓ |

B/Surgeon F/PP
CA 19-9

FOR ANY EMERGENCY CONTACT : 91-9650066604



17.3.12 V. K. Singh. 45.

604.

19. 4. 12. Whipple's

- [Hx. well differentiated adenocarcinoma of Vot.
- Mitosis low 0-2/10 HPF.
- No lymphovascular penetration.
- Margins free.
- L/H 0/15]

Appetite ↓ Gas. No fever. Stool low viscosity in

bowels - / Milder

o/t Leads use



In 7. Shyam Aggarwal 98110 75870
Gastric Res

After my coming off Family dispute

Some this
From some father's part start on (+)

Leave FJ

(A) (S)

L.

R3.5.12. (100)

No vomiting No fever

Appetite -> Bowls -> Mict ->

O/E Looks well. (100)

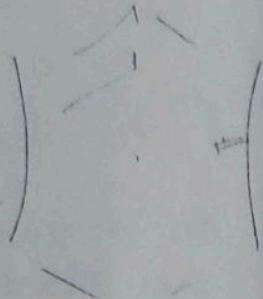

Advis

1. Stone clinic - please remove FI
2. Take Donatal 1 t.d.s. before meals.

1/2 paracet

J.H.

TCA 2/5/21

29.6.12 Well. wear. No vomiting

64k.

Appetite - Bowls - 2x Micta - weight ↑ 4k.

O/E Looks well.

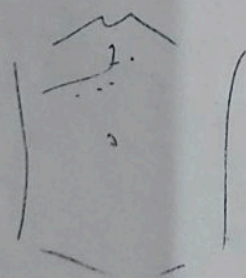

No vom.

Cbc
 CA19-9
 US abd

TCA (P/12)

L

26.2.21 Sycan paracet

66k.

24.2.21 HECT - NO fever.

CA19-9 3.1

Hb 10.7 Tlc 7.00 Rf 25800

Drug
 Cicon
 Ancofip
 Pantocid
 94-100

Well. Working full time
 Appetite - Bowls 2x/day Mict - weight ↑ 2k
 O/E Looks well
 Advise Paracetamol 1 t.d.s. before meals

No m
TCA Hb

J.H.