



R.B. RAO MEMORIAL DIAGNOSTIC CENTER (RAO ULTRASOUND)

Infront of District Hospital, Near Axis Bank ATM, Station

Patient Name	: MISS ANKITA BAUDHI	DATE	
[SINGH]			
Referred By Name	: SELF		
Investigation	: Ultrasound Fetal Well being		

OBSERVATION

L.M.P:- 10/06/2022 GA by USG:- 5 W 2 D

- ❖ Bulky gravid uterus with single intrauterine corresponding to 05 weeks 02 days.
- ❖ ~~CUL~~ SAC SEEN. NO FETAL POLE SEEN, NO YOLK SAC SEEN
- ❖ Decidual reaction present.
- ❖ No suggestion of ectopic pregnancy.
- ❖ Bilateral ovaries are unremarkable.
- ❖ No free fluid in cul-de-sac.
- ❖ Internal os closed.

Impression-

✓ Early pregnancy corresponding to 05 weeks 2 days.

ADV= REVIEW SCAN AFTER 13 DAYS for cardiac activity

Declaration of Doctor conducting ultrasonography

I, Dr. KIRAN RAO declare that while conducting ultrasonography / image scanning on Mrs.-ANKITA I have neither detected nor disclosed the sex of her fetus to any body in any matter.

- Medical Note*
- ◆ Ultrasound is not the modality of choice to rule out subtle bowel lesions.
 - ◆ Please intimate us for any typing mistakes and send the report for correction within 7 days.
 - ◆ The science of Radiological diagnosis is based on the interpretation of various shadows produced by both the normal and abnormal tissues are not always conclusive. Further biochemical and radiological investigations if required is required to enable the clinician to reach the final diagnosis.
- The report and films are valid for medico-legal purpose.*

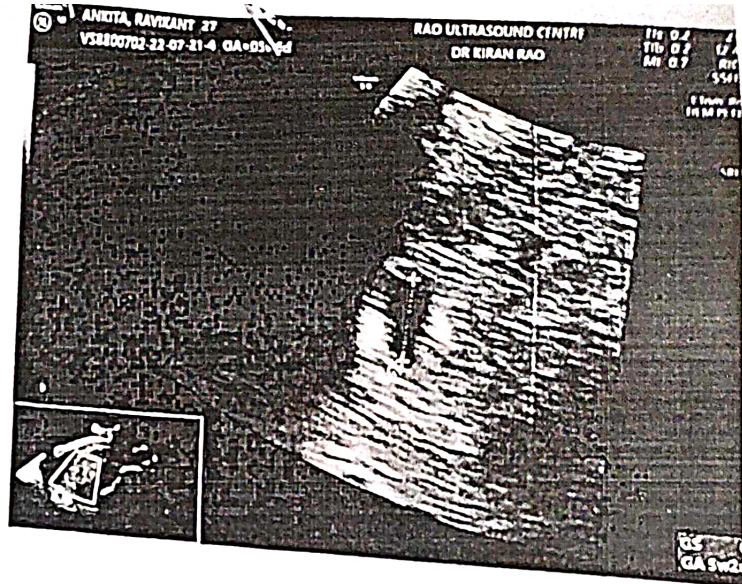

R.B. RAO MEMORIAL
DIAGNOSTIC CENTER

Self attested
Ankita Baudhi