

Dr Sukriti Verma
M.B.B.S., M.D. (Radio Diagnosis)
Consultant & Intervention Radiologist
UPMC Reg. No. 9442

Former
Assistant Professor
Govt Doon Medical College, Dehradun, U.K.

NAME	: MRS.SHIPRA SINGH	ID	: GDIC-4678
AGE/GENDER	: 32 years /F	ORDERED ON	: 09/04/2021
REFERRED BY	: DR. NALINI SINGH	REPORTED ON	: 09/04/2021

USG Antenatal

LMP : 14.02.2020

Uterus is anteverted & normal in size 6.7 x 4.5 x 4.1 cm.

Endometrial thickness is thick and echogenic 1.3 cm with altered echotexture .
No Gestation sac seen in the Uterine cavity.

Well defined thick walled cystic structure meas 1.37 cm with solid component meas 0.71 cm corresponding to 6 weeks 4 days with cardiac activity (127 bpm) seen in the right adenexa showing peripheral vascularity on CDFI with adjacent fat stranding and inflammatory changes

Self Attached
Shipra Singh
Dr. P. L. Gupta
M. S. (Surgon)
GUPTA SURGICAL
NARAI BANDH MAU
10.5.21
CNO

Impression : Early live intrauterine pregnancy of 6 weeks 4 days - Ectopic

Suggested – Clinico-pathological correlation

[Signature]
Dr. Sukriti Verma
MBBS, MD(Radiodiagnosis)



Gupta Surgical Hospital

Narai Bandh, Near District Hospital, Mau---275101

Phone:0547-2220358

Web: www.guptasurgicalhospital.com Email: guptasurgicalhospitalmau@gmail.com

DISCHARGE SUMMARY

NAME : MRS.SHIPRA SINGH
PHID : GDIC-4678
MOBILE : 8934873482
ADDRESS : JUDGES COLONY,
MAU

AGE/GENDER : 32 YEARS /F
IP NO : GSH-IP124
ROOM : 205

D.O.Admission: 09/04/2021

D.O.Discharge: 11/04/2021

D.O.Surgery: 09/04/2021

DIAGNOSIS

Ruptured Right tubal Ectopic Pregnancy

CONSULTANTS

Dr. P.L. Gupta M.B.B.S., M.S.(General Surgery)(General Surgeon, Laparoscopic surgeon)

PROCEDURE DONE

Right Sided Salpingectomy with Removal of Ruptured Gestation Sac with Aspiration of hemoperitoneum fluid done under Spinal Anesthesia on 09/04/2021

COMPLAINTS

Pain in the lower abdomen with p/v bleeding.

EXAMINATION

VITALS(at the time of admission)

Pulse Rate(/min): 96 Blood Pressure (mm Hg): 116/64 Spo2 (% at RA): 98

VITALS

Pulse Rate(/min): 82 Blood Pressure (mm Hg): 95/86 Spo2 (% at RA): 97

INVESTIGATIONS

10/04/2021

HB - 10.2 MG/DL

DLC - 95/01/01/03/0

PLATELET COUNT - 125000

BLOOD UREA - 15 MG/DL

BT/CT- 2:6/5:5 MIN/SEC

USG Antenatal 09/04/2021 - Early live intrauterine pregnancy of 6 weeks 4 days - Ectopic.

Self Anesthetical
Shipra Singh
Dr. P. L. Gupta
M.S (SURGERY)
GUPTA SURGICAL HOSPITAL
NARAI BANDH MAU

18.05.21
OMO

Gupta Surgical Hospital

Narai Bandh, Mau (275101), U.P.



Dr P.L. Gupta
M.B.B.S., M.S., F.A.I.S.
General & Laparoscopic Surgeon
UPMC Reg No. 9983



Dr Abhishek Gupta
M.B.B.S., M.S. (Gold Medalist)
General & Laparoscopic Surgeon
UPMC Reg No. 74236

Medical Certificate

TO WHOMSOEVER IT MAY CONCERN

Patient Mrs Shipra Singh Age 32 years/F with Diagnosis Ruptured Right Tubal Ectopic Pregnancy was admitted as an emergency indoor patient on 09/04/2021 and discharged on 11/04/2021.

Patient was operated for Ruptured Right Tubal Ectopic Pregnancy with Severe Hemorrhagic Shock on 09/04/2021
Procedure Name - Right Sided Salpingectomy with Removal of Ruptured Gestation Sac with Aspiration of Hemoperitoneum fluid and Lavage of Peritoneum.

Patient has been advised rest till 20/05/2021 and fit to resume normal activity/work from 21/05/2021

Dr P.L. Gupta

Consultant Surgeon
Gupta Surgical Hospital

Date

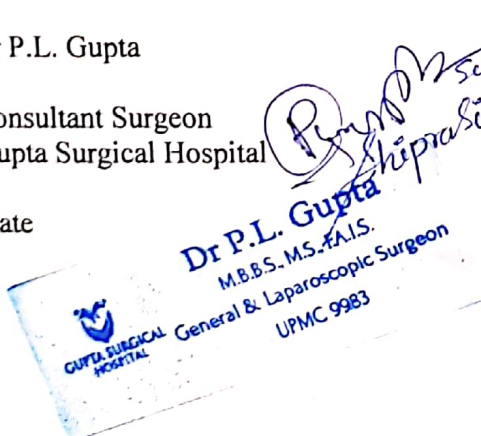

प्रतिदल्लकारित

CHIEF MEDICAL OFFICER

MAU 07-06-2021

ओ.पी.डी. समय दोपहर 1.00 बजे से रात्रि 8.00 बजे तक

रविवार बन्द

जब भी आये पचा साथ लाना ना भूलें।
एक सप्ताह बाद पुनः परामर्श शुल्क लगेगा।
फोन द्वारा नम्बर लगाने के लिए इन नम्बरों पर
मो. 0547-2220259

Scanned with CamScanner