



# Shriram Memorial Hospital

(A Multi-Speciality Medical & Surgical Centre)  
 A-1030, Shalimar Crossing, Indira Nagar, Lucknow  
 Phone : 0522-4068210 (24 Hours), 8189002029 (24 Hours)  
 E-mail : shrirammemorialhospitallucknow@gmail.com  
 Website : www.shriramhospital.in



Medical & Surgical Departments	Dr. PUSHPA JAISWAL M.S.(Gynae. & Obst.), FICMCH Gynaecologist & Obstetrician	Reg. No. : 29150	Consultation Time Morning : 11:00 AM to 4:00 PM
NF Unit	Mrs. Jyoti Bora	31y/F	12/10/2022
IUI Lab	w/o Mr. Abhinav		
NICU Ward	MIL - 12 May 2022		FUC of ANC
Gynae. & Obstetrics	Poto		22-24 wk pregnancy
Laposcopic Surgery	LMP - 29/04/2022		
General Surgery	EAD - 5/2/23	Rx	
Paediatrics	BP - 126/86	- T. Bonydi 1xOD 1 month	
Paediatric Surgery	Pubc - 74	- Argent sachet 1xOD 2 cup of water	
Orthopaedics	wt - 24.6 kg		
Medicine	On thyronorm	- T. ferrosya x OD 1 month	
Plastic Surgery	25 mg	- Lucera gel apply on wet abdomen	
Gastro Surgery		- Poshniva PL powder 2x 2 cup of milk 1 month	
Urology		- T. Iso... 1xOD	
Ultrasonology		(2x 2x 2x 2x 2x 2x)	
Pathology		- ready check up	

*Thobas*  
23/10/22



Note: Medicines are available at Shriram Medical Store, Cell: 8189002029



*The best to enhance the face of disease*

# Shriram Diagnostics

(A unit of Shriram Memorial Hospital)  
Tel. Ph. - 0522-2390141

NAME :: MRS JYOTSANA  
W/O MR. ABHINAV

AGE :: 31 YRS

DATE :: 22/06/2022

LMP :: 29/04/2022

## USG PELVIS

UTERUS:: Is anteverted and normal in size shape and outline. There is a single gestational sac seen with an embryonic pole and CRL corresponding to 06 weeks 06 days of GA. FHR is 154 BPM. There is no perisac collection seen. Myometrium echocomplexes are normal. No focal mass lesion seen. Cervix is normal.

Both ovaries are normal in size shape and echotexture. Both adnexa are unremarkable.

URINARY BLADDER:: is distended normally with echofree lumen. No mass lesion or calculus seen.

No free fluid is seen in pouch of Douglas.

Cervical length measures 3.85 cm.

EDD by LMP is 03/02/2023    EDD by CVA is 06/02/2023

### IMPRESSION ::

SINGLE LIVE INTRAUTERINE PREGNANCY OF 06 weeks 06 days of G.A....

I declare that while conducting ultrasonography on Mrs. JYOTSANA, I have neither detected nor disclosed the sex of her fetus to anybody in any manner.



*Jyotsana*  
*23/6/22*  
SONOLOGIST

Clinical Correlation is essential for final diagnosis. • If test result are unsatisfactory please contact personally same day

Shriram Memorial Hospital  
A-100B, A-Block, Indira Nagar  
(Near Shalimar Chauraha)  
Lucknow - 226 010  
Tel. Ph. - 0522-2400070

Shriram IVF Centre  
A-100B, A-Block, Indira Nagar  
(Near Shalimar Chauraha)  
Lucknow - 226 010  
Tel. Ph. - 0522-2400070

(10)

9/11/22

BP 116/86mmHg  
WT 74.9kg

△ 26-28 wks Breech first

~~week 12-2022~~  
~~2000~~

Angiogram x ASD Co  
e wal  
? Gestational SR x (BI)  
(42 55 211) (NS) 21/1 UC  
Mamma protein x 2 (BI)  
e milk 0  
? Fasting x (BI) 210  
Haemostats  
Calc x (BI) 150  
Rich glow exam (21/1) 1/2 UC

IV line Doghop  
IV RL  
IV 107 dy

IM Dexamethasone

Apple

watch for mont 8 hrs  
come after 15 days  
40 ved fetamont x (BI)

(3)  
7/12/22

BP 116/86mmHg  
WT 77.8kg

△ 30-32 wks live preg.

Adv  
~~Color Doppl~~  
ANC Blood test  
ECG  
20 Rebrised  
Molarguan

continue same tutant  
~~monthly checkup~~  
watch for mont 8 hrs  
Admit if you baby bleed  
low / diminished mov  
w by checkup

50 Eosopin 75 → 70 days



# Shriram Memorial Hospital

(A Multi - Speciality Medical & Surgical Centre)  
 A-1030, Shalimar Crossing, Indira Nagar, Lucknow  
 Phone : 0522-4068210 (24 Hours), 8189002029 (24 Hours)  
 E-mail : shrirammemorialhospitallucknow@gmail.com  
 Website : www.shriramhospital.in

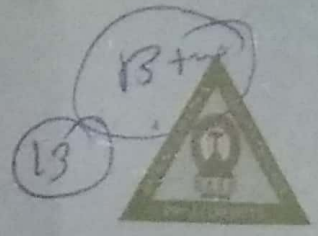

Medical & Surgical Departments	Dr. PUSHPA JAISWAL M.S.(Gynae. & Obst.), FICMCH Gynaecologist & Obstetrician	Reg. No. : 29150	Consultation Time Morning : 11:00 AM to 4:00 PM
IVF Unit	Mrs. Tyabana	31/F	15/12/22
IUI Lab	W/O - Mr. Abhay		
NICU Ward	M/L - 12 May 22	C/O - FUG 16 ANC	
Gynae. & Obstetrics	Poto		
Laparoscopic Surgery	LMP - 29/04/22		
General Surgery	EDD - 05/02/22	Co, $\Delta 32$ - <del>30</del> wbs lie bug	
Paediatrics	On Hypertension	- Continue same treatment	
Paediatric Surgery	BP - 114/86 mmHg	- Watch for movement	
Orthopaedics	PR - 82/min	3 hourly	
Medicine	WT - 77.8 kg	- Admit if any pain,	
Plastic Surgery	Adm	leaking, Bleeding,	
Gastro Surgery	ANC Blood Prebil	Diminished movemts.	
Urology	Ech		
Ultrasonology			
Pathology			

*Pushpa*  
23/12/22



Note - (a) Medicines are available at Ulster Medical Store, 1st Floor, Hospital  
 (b) 24 Hours emergency facility for already booked patient only

18/12/22

Argitektura 12

12 RL

10 D.

-  $q_i$  Duesel +  $q_i$  Carbon

3 vles.

quds  
23/12/22