

Name of Patient: Mrs. Anita Yadav
Referred By: Dr. Laxman Devdatt

Date: August 31, 2022
Age / Sex: 30Yrs/F

USG for Fetal well Being (NT/ NB SCAN)

- ❖ Fetal number - Single
- ❖ Presentation -- Breech at the time of scan
- ❖ Fetal Body movements- Present
- ❖ Placenta – Fundo Anterior , Low lying reaching within ~2.0cms from internal Os
- ❖ Placental maturity - Grade 0
- ❖ Fetal Heart activity – Present (136-BPM)
- ❖ Liquor Amnion - Adequate
- ❖ Internal OS - Closed
- ❖ Cervix - (~3.8cms)
- ❖ Foetal parts are normal. No obvious congenital anomaly seen. Fetal movements are normal.

❖ Parameter	Weeks	Days	Length
CRL	11	5	50.6mm

IMPRESSION:-

- ✓ Single live foetus in Breech presentation of Gestational age 11 weeks 5 day.
- ✓ Liquor - Adequate
- ✓ NT= 0.8mm
- ✓ NB= Present (ossified)
- ✓ Internal Translucency: Not obliterated
- ✓ Ductus venous waveform pattern is normal
- ✓ Uterine artery RI (right ~0.4 / left ~0.6) PI (RT~0.4 / LT~0.6). No notching seen
- ✓ Bilateral adnexa are unremarkable
- ✓ EDD=17/03/2023

Dr. Sunil Mittal
MD (Radiodiagnosis)

(Signature)
Dr. Somit Mittal

M.B.B.S, MD (Radiodiagnosis), EDIR (Europe), Diplomate of ICRI
PDCC (Neuro vascular Intervention, SGPGIMS, Lucknow)
Fellow Fetal Medicine (Colombatore)
EX. SR KGMU & SGPGI, Lucknow
FMF Accredited Practitioner (London, UK)



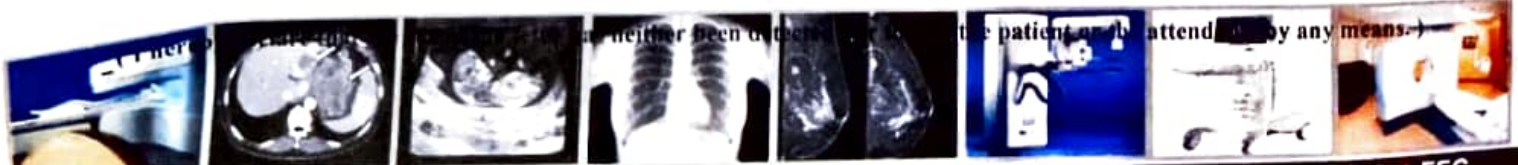

CT SCAN • COLOUR DOPPLER • LEVEL II • MAMMOGRAPHY • ECHO CARDIOGRAPHY • OPG • EEG
FETAL ECHO • 3D / 4D IMAGING • GROWTH SCAN • NT / NB • FNAC / BIOPSY • DIGITAL X-RAY • PATHOLOGY