

CLINIC :
111A/80, ASHOK NAGAR, KANPUR - 12 INDIA
१११ए/८०, अशोक नगर, कानपुर- १२
(मोतीझील चौराहे के पास)
TEL. : (0512) 2550502
TIMING : 10 A.M. to 5 P.M.
Saturday Morning - 10 A.M. - 1 P.M. Only

SUNDAY CLOSED

डॉ० अनूप अवस्थी
Dr. Anoop Awasthi
M.B.B.S., M.D.(Medicine) (Reg. No. 32804)
CONSULTANT PHYSICIAN, DIABETOLOGIST & INTENSIVIST

Allergies :
Ref. :
Date 10-10-21
Weight : 90.7kg
Age : 45 yrs

Justice Raman kr. Swaraj

DBS 102

On Orders 57

Hyponat 1250/day

On FORACORT 200K

DTOM/HT/Allergic Bronchitis/
AN

Subacute

① फ्रेश (Sugar free diet) Daily Walk

② Tab TENDIA-M-FORTE — 0 BF

③ Tab CONTACT (10p) — 0/कम

④ Gp Remynin-DX — 0/कम

Adv
- DPP Bl.

Sugar

⑤ Tab BILASURE-M — 0/कम

Continue Glucos

⑥ Tab Retin-MD (0.25g) — 0/कम

⑦ Tab ZOSERT (50g) — 0/कम

आवश्यक निर्देश

- + असुविधा से बचने के लिए सुबह 9-30 से 10-00 के मध्य नाम लिखा दें। (व्यक्तिगत रूप से)
- + पुराने पत्रों अवश्य लायें + अत्यन्त गम्भीर बात होने पर ही टेलीफोन करें।
- + घर जाकर मरीज नहीं देखे जायेंगे + समय का ध्यान रखें।
- + 15 वर्ष से कम आयु के बच्चों को नहीं देखा जाता है।
- + अत्यन्त गंभीर मरीज को सीधे क्लीनिक न लाकर अस्पताल या नर्सिंग होम ले जायें।
- + इमर्जेन्सी हेतु मधुराज नर्सिंग होम टोल फ्री नं० (18001208700) (0512-2556715 to 717 पर सम्पर्क करें एवं तुरन्त पहुँचें।
- + इस पत्रों को संभालकर रखें/दवा मंगाने वक्त फोटोकापी इस्तेमाल करें।
- + एलर्जी या नुकसान होने पर तुरन्त दवा बंद कर दें और तुरन्त परामर्श लें।

सोम से शुक्र : समय - सुबह 10 से सायं 5 बजे तक
शनिवार : समय - सुबह 10 से अपराह्न 1 बजे तक

शनिवार शाम बन्द • रविवार पूरा बन्द

MEDICOLEGALLY INVALID

Visit card May 2020 (Home Visit)

DR. RAJEEV KACKER
 DTCD, MCAI, FCCP (U.S.A.)
 Interventional Pulmonologist & Sleep Specialist
 Regency Hospital Ltd.
 Reg. No. 27356 MC-UP

DR. RISHABH KACKER
 MBBS, MD (Respiratory Medicine)
 Reg. No. 2014/09/4399

Diys

Feb March 2020 / Cold flu like
 Cough + | 5 days. | Discomfort
 Pressure

Mr PHADAN
MR
MR
HR
Disturbance

MR
TRDY
HYPERCALCAEMIA
BETTER
PND

URGENT
MEANS
IN
ON
OF

7/10 Cough Sore throat - 2012
SORE

Vaccines: → 1st dose 9/5/2021
→ 2nd dose (also 21 days)

FEB - 14/2021
PPH - 25/2021

HRP



SP - ECG
RUE (ERY)
Subacute (MII) TUE
CE20M
130C

Advice
Use of ICS specific Inhibitor
Aspergillus Fungicides

Dr. Kacker's CHEST SLEEP & ALLERGY CLINIC 17/3-4th Floor, Mahindra Estate, Meghdoor Hotel, (Behind Kotak Mahindra Bank), The Mall, Kampur-208 001, Mob.: 9670735359, 0512 2504010

REGENCY HEALTH
 BHAROSE KA SPECIALIST
 Sarvodaya Nagar,
 Kampur
 Monday to Saturday
 OPD (12.00 to 3.30 p.m.)
 Sunday Closed

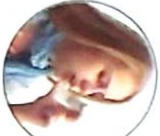

Asthma

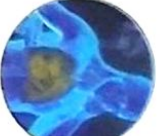

COPD



Allergy

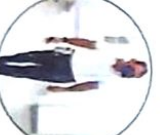

6 Min Walk test

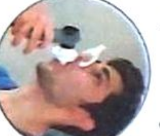

Spirometry



FeNo



Sleep Study



Fit Mate



Body Box

REGENCY HEALTH
 BHAROSE KA SPECIALIST
 Block-K, Govind Nagar
 Near Nandlal Chauraha,
 Kampur
 Monday to Saturday
 OPD (10.00 to 12.00 a.m.)



NEW AVON ULTRASOUND CENTRE

15/288, Civil Line, Kacherari Road, Opp. of Bhargav Hospital, Kanpur, Mob.: 8707289947

C.T. Scan, Echo-Cardiography, Colour Doppler, Colour Ultrasound, E.C.G., Digital X-Ray & Pathology

4D Ultrasound

Patient's NAME-...Mr. Pawan KumarAGE/SEX...41/Male.....

Adv..By.Dr.....DATE...08.10.2021.....

DR.N.P.S.KOCHHAR
MBBS,DCH DNB.
(sonologist)

MIAP, MRSH(LONDON)
Ex-ECHO-CARDIOLOGIST(ESCORTS HEART
INSTITUTE & RESARCH
CENTRE NEW DELHI)

DR.VINEETA KOCHHAR
MBBS,MD.

Ex. Associate Professor,
Christian Medical college Ludhiana
Life member of Indian Radiological
and Imaging Association

X- Ray Chest P.A. View

Trachea is central.

Bony cage is normal.

Cardiac shadow is normal.


Both lung fields increased bronco vesicular markings.

Rt hilar prominent.

Domes of diaphragm are normal and angles are clear.

**IMPRESSION- BRONCHITIS WITH RT.
HILAR PROMINENCE.**

(Advise: Investigate and correlate clinically.)


Dr. Vineeta Kochhar

Dr.N.P.S.Kochhar

28-11-1970

VED - PATHOLOGY

0512-2555912
0512-2545575

7/199, Swaroop Nagar, L.L.R. Hospital (Adj. Swati Restaurant) Kanpur

Website : www.vedpathology.com • E-mail : info@vedpathology.com

40 yrs, standing in :- Genuine Charges • Quality & Dedication • Consideration for Poors

Approved with National Quality control (IAPM & N.E.Q.A.P.) Programme of Nation

Estd. by : Dr. Ved Nath Tripathi

B. N. Tripathi

B.S., M.D., (Path & Bact.) D.C.P. - K.G.M.C, Lucknow
Professor Pathology G.S.V.M. Medical College, Kanpur

Dr. (Mrs.) Divya Tripathi

M.B.B.S., M.D. (Path.)
Formerly at, CMC, Vellore, Apollo BSR Hospital

Case No. : 10-07/****18	Date : 07/10/2021
Patient : MR. PAWAN KUAMR SRIVASTAVA	Sample Received On : 07/10/2021
Age/ Sex : Male Age : 41 Years	Report Printed On : 07/10/2021
Referred By : Dr..	Center : -
Investigation : CBC (G.B.P.), F. & P.P. PLASMA GLUCOSE, CREATININE, URIC ACID, S.G.P.T, S.G.O.T, LIPID PROFILE, GLYCOSYLATED HAEMOGLOBIN	

Test	Observed Values	Normal Values
HAEMATOLOGY		
<u>HAEMOGLOBIN</u>	12.5 Gm. %	13.5-16
<u>T.L.C.</u>	7,220 /cub.mm.	4-10 THOUSAND
<u>D.L.C</u>		
<u>NEUTROPHILS</u>	62 %	50 - 70 %
<u>LYMPHOCYTES</u>	32 %	35 - 40 %
<u>EOSINOPHILS</u>	02 %	1 - 6 %
<u>MONOCYTES</u>	04 %	2 - 10 %
<u>ABNORMAL IMMATURE CELLS</u>	00 %	00%
<u>R.B.C. COUNT</u>	4.82 million/cub.mm.	4.4-5.5 million
<u>P.C.V</u>	39.2 %	38.0 - 54.0
<u>M.C.V.</u>	81.4 Fl.	80 - 99.9
<u>M.C.H.</u>	26.0 Pg.	27 - 31
<u>M.C.H.C.</u>	31.9 G/dl.	32 - 36
<u>PLATELET COUNTS</u>	1.58 Lacs / cub.mm.	1.5-4.5 LACS

GENERAL BLOOD PICTURE

RBCs are normocytic-normochromic.
WBC picture is as mentioned above.
Platelets are adequate.
No immature cells seen.

(C.B.C. 6 PART BY HORIBA FRANCE) .

BIOCHEMISTRY

DIABETIC PANEL

<u>FASTING PLASMA GLUCOSE</u>	142 mg/dl	70-100 mg/dl.
METHOD :	GOD POD	
<u>POST PRANDIAL PLASMA GLUCOSE</u>	256 mg/dl	100-140 mg/dl.
METHOD :	GOD POD	

Pathologist

Dr. Divya Tripathi

Pathologist

Dr. B N. Tripathi

This report is to help Clinician for better patient management. This is not valid for medicolegal purpose. Discrepancies due to technical or typing errors should be reported within three days for correction. No Compensation liability stands.