

Fallopian Tubes : uterus (N). POD free upper abdomen (N). B/L
 Length : fallopian tubes healthy. B/L ovaries healthy.
 Colour :
 Adhesions :
 Tortuosity :
 Chromopertubation :

Dye. Test

Fallopian Tubes		Ovaries	
Rt.	Lt.	Rt.	Lt.
↓	↓	Size	Size
free spill ⊕	cornual block	(N)	(N)
		Cyst	

Broad Ligaments : (N)
 Uterosacrals : (N)

HYSTEROSCOPY FINDINGS

- Ecc (N), cavity pink
 + proliferative
 - All other (N)

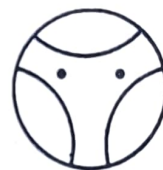

● Treatment

- T. BACTOCLAV 0 — 0
 - T. PANTIUM 40 — 0
 - T. Capoli 650 0 — 0
- } 5 days.

● Future Plan

o Tab. Hifenac plus 0 — 0 — 0 a 5 days

zydes 0I + 00I.

Sucral-MU

→ Tab. Cocar once daily
 x 15 days

2/11

Renew on 6/10.

LMP = 15.11.23

o Tab. Letroz 2.5mg 2 tab (00) days for 5 days
 o Cap. Ultra 2300 once daily x 10 days
 10.3 AM
 6.3 PM.

[Signature]
 Signature



MANAS CLINIC & FERTILITY CENTRE

140, JANAKPURI, OPP. RAJENDRA NAGAR KIPPS SUPER MARKET, BAREILLY

DISCHARGE SUMMARY

Patient's Name... SHIKHA GANGWAR Age... 30y W/o... ANUBHAV
Address :... BSNL Compound, Civil Lines Bly.
D.O.A. ... 27/9/23. D.O.D. ... 28/9/23.

VIDEO-HYSTERO-LAPAROSCOPY REPORT

Indication :... Primary infertility.
Married Life :...
Obstetrical History :... Para
Menstrual History :... Cycles Regular
Previous Treatment :... took ATT for 9mt
History :... ↓ HSG, Follicular study
Husband Semen Analysis :... WNZ.
Investigations done :...

LAPAROSCOPY FINDINGS

Uterus :

Size
Fundus | (N)
Mobility | (N)

Shape
Ant. wall | (N)
Postil wall | (N)

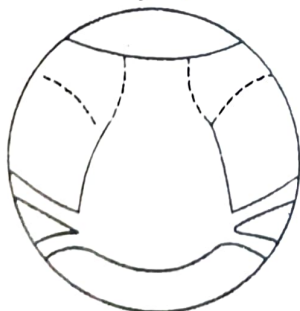

Ant.



Post.

Signature