

KRISHNA ULTRASOUND & X-RAYS CLINIC

Near Old Roadways Bus Stand & Telephone Exchange, Station Road, Amroha - 244221 (U.P.)

*Dr. D.K. Sirohi*M.B.B.S, M.S.
C.C.U.S. (Apollo Hospitals, Madras)

FORMERLY AT :

APOLLO HOSPITAL MADRAS
SUBHARATI MEDICAL COLLEGE MEERUT
BRD MEDICAL COLLEGE GORAKHPUR
MLB MEDICAL COLLEGE JHAHSI

Working Hours : 9 am to 5 pm

SUNDAY CLOSED**ABDOMINAL ULTRASOUND EXAMINATION**

(W/O Mr. KALEY SINGH)

PATIENT'S NAME : **Mrs. VED WATI** AGE : 54 DATE : 10/08/2023
REFERRED BY : **CHC AMROHA** SEX : FEMALE**SONOGRAPHY FINDINGS**

LIVER : LIVER MARGINALLY ENLARGED (MEASURES >156 MM IN CRANIO-CAUDAL SPAN), SLIGHT FATTY CHANGES SEEN, Portal vein 12 mm in diameter.

GALL BLADDER : NOT SEEN (H/O CHOLECYSTECTOMY +)

BILE DUCT : COMMON BILE DUCT MEASURES >08 MM IN DIAMETER IN IT'S PROXIMAL PORTION, REST OF THE DUCT MASKED BY BOWEL GAS SHADOWS. BILIARY DUCTS NOT DILATED.

PANCREAS : Size and shape normal, APPEARS HYPER-ECHOIC.

RIGHT KIDNEY : APPEARS MARGINALLY ENLARGED, ECHOTEXTURE ALMOST MAINTAINED. Corticomedullary demarcation is preserved, Calyces slightly dilated. Some very small stones like shadows seen inside the right kidney.

LEFT KIDNEY : NOT SEEN (H/O SURGERY FOR ?)

URETERS : MASKED BY BOWEL GAS SHADOWS.

BLADDER : PARTIALLY DISTENDED, WALL SHOWS INCREASED THICKNESS. (CYSTITIS likely), NO STONES.

LYMPHNODES : Lymph nodes not ruled out.

SPLEEN : MASKED BY BOWEL GAS SHADOWS.

OTHERS : SLIGHT COLLECTION SEEN INSIDE THE LOWER ABDOMEN. GASEOUS DISTENSION & FECOLITHS SEEN INSIDE THE LARGE BOWEL LOOPS. UTERUS IS SLIGHTLY BULKY (POST-MENOPAUSAL STAGE), MEASURES >78 * 51 * 33 MM IN SIZE, ENDOMETRIUM IS THIN. MYOMETRIUM SHOWS NON-UNIFORM ECHOTEXTURE. SLIGHT COLLECTION SEEN INSIDE THE CUL-DE SAC BOTH OVARIES MASKED BY BOWEL GAS SHADOWS.

ADVISED CBC, LIVER FUNCTION TESTS, WIDAL TEST, RBS, RENAL FUNCTION TESTS / IVP, CXR & OTHER NEEDFUL INVESTIGATIONS.

IMPRESSION : 1= MARGINALLY ENLARGED LIVER,
2 = MARGINALLY ENLARGED RIGHT KIDNEY WITH ALMOST MAINTAINED MORPHOLOGY (COMPENSATORY HYPER-TROPHY),
3 = ABSENT LEFT KIDNEY (H/O NEPHRECTOMY),
Bowel pathology not ruled out.

(OLD H/O SURGERY FOR LEFT SIDED NEPHRECTOMY FOR TRAUMATIC PATHOLOGY)
Please correlate with clinical findings.

D.K. SIROHIsave **GIRL** child for a better tomorrow**Facilities :** Ultrasound | Colour Doppler | X-Rays | Pathology | Dental Clinic



संजीवनी नर्सिंग होम SANJEEVANI NURSING HOME



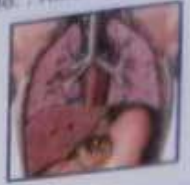

Opp Avas Vikas IInd, Atrasi Road, Amroha (U.P.) 244211

Dr. Rajeev Singh

M.B.B.S., M.S.

General & Laparoscopic Surgeon

Reg. No. : 039675

Ex Surgeon :

- Maulana Azad Medical College (Irwin/Loknayak Jai Prakash Hospital, Delhi)
- Guru Teg Bahadur Hospital, Delhi
- Sushruta Trauma Centre, Delhi



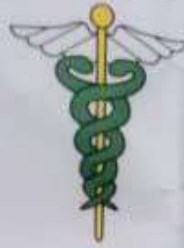

Dr. Anju Singh

M.B.B.S., M.D. (Medicine)

General Physician

Reg. No. : 041495

Ex Physician :

- Maulana Azad Medical College
- (Irwin/Loknayak Jai Prakash Hospital, Delhi)
- Sai Hospital, Moradabad

INVESTIGATION

Am Vedaate

Date 25/9/2023

Hy symf

MC = hena e walaak e pani
uph abeh in hnt
hroden.

BP = 130/70
HR = 90

3d

- Montegony
- an hant
- W. nail 5/14/20
- Aba (G. sand)
- Mantenee R

→ Vasagin 1505
(20/9/20)

25/9/2023

Valid for 7 days

Sunday Closed

Not For Medico Legal Purpose

Timing : Morning : 9.00 am to 2.00 Pm
Evening : 6.00 pm to 8.00 pm