

Date: 17.11.2023

TO WHOMSOEVER IT MAY CONCERN


CHRONIC DISEASE CERTIFICATE

This is to certify that Mrs. Arpana Singh, 38 years old female, MRD No. BLKH.1012075, is a diagnosed case of Pagets disease Right Breast, post Surgery (23.09.2023), which is a chronic disease.

She came to us for follow up and further treatment. She is evaluated and investigated for the same and she has been advised for monthly follow up for clinical examination of 3 months and thereafter regular follow up.


Dr. Ashwani Sharma
Director - Surgical Oncology
BLK-MAX Super Speciality Hospital,
Pusa Road, New Delhi, India
DMC No.- 50757

Dr. Ashwani Sharma
MS, DNB (Surgical Oncology)
Director-Surgical Oncology
Department of Surgical Oncology
Dr. B. L. Kapur Memorial Hospital
Pusa Road, New Delhi-110 005
DMC Regn. No.-50707

Self Attested

22-12-23
ABJ/Secretary
D.L.S.A.
LAJITPUR



BLK-MAX

Super Speciality Hospital

Surgical Oncology & Robotic Surgery

Dr. Ashwani Sharma

MBBS, MS, DNB (Surgical Oncology)
 Director - Surgical Oncology &
 Robotic Surgery
 DMC Reg. No. 50757
 Ex Senior Consultant (Fortis Hospital (FMRI)
 Gurgram, Haryana
 Ex Consultant (Rajiv Gandhi Cancer Institute,
 Rohini, New Delhi)
 Email : drash12@gmail.com

For Appointment : 8800644089/9999935612/9971888910

Patient Name	Arpame Singh
Age / Sex	38/F
Date	17.10.23
BLK-MAX ID	1012075

Renewed All Papers @
 pt's No
 Adv. Rpt. last 20/10/23

Clinical work up / Bone RPT

Adv Agency
 →
 → Cap Pregablin 75mg bd
 x 1 month
 → Renew i reports x 1 week

Dr. AMIT JAIN
CLINICAL ONCOLOGIST

M.D., D.N.B. (Tata Memorial Hospital (TMH), Mumbai)
Radiation & Chemotherapy Specialist
E-mail : dramit2001@gmail.com
Mobile : +91 9410816252
Reg. No. : MCI-21580

31/10/23

Mrs. ARPANA w/o Sh. Kuldeep Singh
50y/F
Add: D-172,
Shastri Nagar,
Meerut

DCIS (R) Breast
Post RCS

Concludes Whole Breast RT

to Cyberknife to 26 Gy in 5#

Tolerated very well

To see Dr. Ashwini, BLK for
further management - Hormonal/Etc.
if reqd.

Dr. Amit Jain

M.D. D.N.B. (TMH Mumbai)
Consultant Radiation & Clinical Oncologist
Valentis Cancer Hospital, Meerut

Reg. No. MCI-21580

Empaneled With

- | CGHS
- | ECHS
- | CAPF
- | ESIC (U.P.)
- | SGHS (Covering all Uttarakhand Govt. Employees)
- | UPPCL
- | BSNL
- | PNB
- | All Major TPAs

- ✦ STEREOTACTIC RADIOSURGERY - CYBERKNIFE S7
- ✦ Advanced Cancer Surgery with Frozen Section Assistance
- ✦ Chemotherapy/Targeted Therapy
- ✦ Haemato- Oncology
- ✦ High Precision Radiation Therapy
(IMRT, IGRT, Stereotactic Radiosurgery, PET-guided RT, X-Knife)
with Dual Energy Digital Linear Accelerator
- ✦ Nuclear Medicine Therapy
- ✦ Next Generation PET-CT Scan

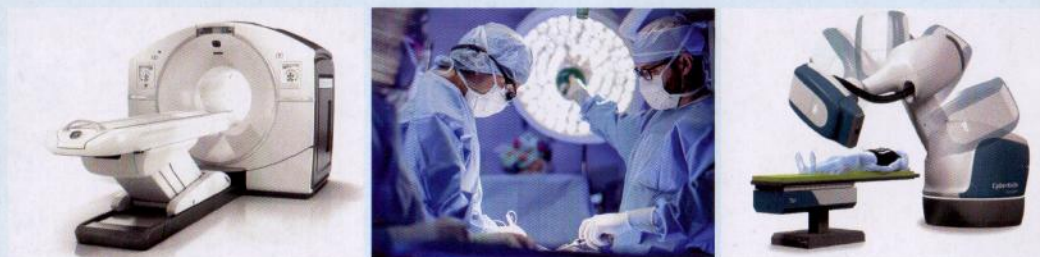

Committed to make you **Smile!**



Valentis Cancer Care Hospital Pvt. Ltd.
Mussoorie, Mawana Road, Meerut (U.P.), INDIA
Ph.: +91 121 2887700, 2887800, 2887900
Helpline : 7599201717, 7599221100

info@valenticancerhospital.com
www.valenticancerhospital.com

Design & Print by Bal Graphics # +91-99072-21571, 84306 02558

C-1K



Valentis Cancer Care Hospital Pvt. Ltd.
Mussoorie, Mawana Road, Meerut-250001 (U.P.)
Ph.: +91 121 2887700, 2887800, 2887900
Helpline : 7599201717, 7599221100
info@valenticancerhospital.org
www.valenticancerhospital.org

RADIATION THERAPY APPOINTMENT CARD

TREATMENT DAYS : MONDAY - FRIDAY

NAME *Mrs. Arpana* *W/o. Sh. Kuldeep Singh, B-132, Sector 14, Noida* S/o, D/o, W/o
 AGE *50* GENDER MALE FEMALE
 RT NO *5014* UH ID *26838*
 CONSULTANT *Dr. Anantam* Tomo Therapy CyberKnife
 REPORTING TIME *11:00 AM* WEEKLY REVIEW DAY
 DOSE: PHASE I *26.00184* NUMBER OF FRACTIONS *5#*
 PHASE II NUMBER OF FRACTIONS
 PHASE III *Ca @ Breast* NUMBER OF FRACTIONS

FRACTION	DATE	THERAPIST SIGN.	REMARKS / REVIEW DATE
1	<i>26.10.23</i>	<i>Kyeg?</i>	
2	<i>27.10.23</i>	<i>As. S. C.</i>	
3	<i>28.10.23</i>	<i>Kyeg?</i>	
4	<i>30.10.23</i>	<i>As. S. C.</i>	
5	<i>31.10.23</i>	<i>As. S. C.</i>	
6			
7			
8			
9			
10			
11			
12			
13			
14			





BLK-MAX

Super Speciality Hospital

Surgical Oncology & Robotic Surgery

Dr. Ashwani Sharma

MBBS, MS, DNB (Surgical Oncology)
 Director - Surgical Oncology &
 Robotic Surgery
 DMC Reg. No. 50757
 Ex Senior Consultant (Fortis Hopital (FMRI)
 Gurgram, Haryana
 Ex Consultant (Rajiv Gandhi Cancer Institute,
 Rohini, New Delhi)
 Email : d rash12@gmail.com
 For Appointment : 8800644089/9999935612/9971888910

Patient Name	Ashwani Singh
Age / Sex	28 / F
Date	11. 10. 23
BLK-MAX ID	1012075

Status Inspectory Central / OPS / SURG 23/9/23

PTIS No

Clinically NED

Adv

Post op Rpt.

Valentis Meent-

Dr. B. L. Kapur Memorial Hospital
 (A Unit of ~~Lehore~~ Hospital Society)
 Pusa Road, New Delhi-110 005
 24-Hour Helpline: +91-11-3040 3040
 E: info@blkhospital.com
www.blkmaxhospital.com

ASmea
 11. 10. 23

Dr. ASmea



Organization Accredited by
 Joint Commission International
 H-2010-0054
 Sep 9, 2022 - Sep 8, 2025
 Since Sep 9, 2010



Laboratory Investigation Report

Patient Name	: Mrs.Arpana Singh	Centre	: 1566 - BLK Superspeciality Hospital
Age/Gender	: 38 Y 11 M 4 D /F	OP/IP No/UHID	: IP/125866/BLK-NS C BLOCK (5F)/535 D/
MaxID/Lab ID	: BLKH.1012075/1298092342769	Collection Date/Time	: 23/Sep/2023 08:19PM
Ref Doctor	: Dr.Surender Kumar Dabas And Team	Reporting Date/Time	: 29/Sep/2023 04:09PM

Histopathology



Histo Biopsy Large (<15 Blocks)

Histopathology Number : S-13361/23

Clinical Details:- Paget's disease

Gross Description:-

Specimen received in 2 containers labeled as "ARPANA SINGH" & designated as.

SPECIMEN I: Sentinal lymph node right - frozen : Received fibrofatty tissue piece measuring 6.5x 4x 1.2 cm. All tissue submitted in cassettes 1A-1M.

- 1A: One lymph node
- 1B: Two lymph nodes
- 1C: Two lymph nodes
- 1D: Three lymph nodes
- 1E: Three lymph nodes
- 1F: Six lymph nodes
- 1G: Two lymph nodes
- 1H-1M: Fat ? lymph nodes

SPECIMEN II: Right breast lump - frozen : Received specimen of wide local excision of right breast measuring 6x 5.5x 2 cm. Skin flap measures 4x 3 cm. Nipple measures 1.3x 1 cm and appears retracted. An ill defined grey white area is identified in the breast beneath the nipple measures 2.2x 1x 1.5 cm.

Distance of lesion from margins:-

- Superior margin: 1 cm
- Inferior margin: 1.2 cm
- Medial margin: 1.5 cm
- Lateral margin: 1.8 cm
- Posterior margin : 2.5 cm

Representative sections submitted in cassettes 2A-2N (2A-2H: Frozen section).

- 2A: Superior margin
- 2B: Inferior margin
- 2C: Medial margin
- 2D: Lateral margin
- 2E: Posterior margin
- 2F: Nipple with underlying grey white area
- 2G: Nipple with underlying grey white area
- 2H: Skin with underlying grey white area
- 2I-2L: Nipple areola complex with underlying breast
- 2M-2N: From surrounding breast

Diagnosis/Comment:-

Test Performed at :1566 - BLK Superspeciality Hospital, Pusa Road Radha Swami Satsang Rajendra Place Delhi
Booking Centre :1566 - BLK Superspeciality Hospital, Pusa Road Radha Swami Satsang Rajendra Place Delhi
The authenticity of the report can be verified by scanning the Q R Code on top of the page





Laboratory Investigation Report

Patient Name	: Mrs.Arpana Singh	Centre	: 1566 - BLK Superspeciality Hospital
Age/Gender	: 38 Y 11 M 4 D /F	OP/IP No/UHID	: IP/125866/BLK-NS C BLOCK (5F)/535 D/
MaxID/Lab ID	: BLKH.1012075/1298092342769	Collection Date/Time	: 23/Sep/2023 08:19PM
Ref Doctor	: Dr.Surender Kumar Dabas And Team	Reporting Date/Time	: 29/Sep/2023 04:09PM

Histopathology



Procedure : Right breast conservation surgery (Post excision biopsy)

Tumor size : 0.7 cm (microscopically)

Tumor histologic type : Paget's disease

No invasive malignancy seen

Architectural pattern: Paget's disease

Nuclear grade: Grade II (Intermediate)

Necrosis : Not identified

Microcalcification : Not identified

Margins : Negative for malignancy
Closest margin : 1.0 cm, superior margin

Regional lymph nodes:
Total number of lymph node found : 13
Total number of lymph node positive : None

Lymphovascular invasion : Not identified

Pathologic staging (pTNM): pTis N0

Frozen Diagnosis:

SPECIMEN I: Sentinal lymph node right - frozen :

Frozen section : 09 lymph nodes examined. All negative for malignancy.

Permanent section : 13 lymph nodes examined. All negative for malignancy.

SPECIMEN II: Right breast lump - frozen :

Frozen section : All margins are negative for malignancy

Permanent section : All margins are negative for malignancy

Final Diagnosis :-

SPECIMEN I: Sentinal lymph node right:

-All 13 lymph nodes examined are negative for malignancy (0/13).





Laboratory Investigation Report

Patient Name	: Mrs.Arpana Singh	Centre	: 1566 - BLK Superspeciality Hospital
Age/Gender	: 38 Y 11 M 4 D /F	OP/IP No/UHID	: IP/125866/BLK-NS C BLOCK (5F)/535 D/
MaxID/Lab ID	: BLKH.1012075/1298092342769	Collection Date/Time	: 23/Sep/2023 08:19PM
Ref Doctor	: Dr.Surender Kumar Dabas And Team	Reporting Date/Time	: 29/Sep/2023 04:09PM

Histopathology



SPECIMEN II: Right breast lump :

- Paget's disease
- No invasive malignancy seen
- Margins - Negative for malignancy

Pathologic stage - pTis N0

** Slides & blocks for second opinion will be issued to the patient / attendant after 48 hours of submitting a formal request, slides are chargeable (Time between 9 AM to 5 PM)

*** End Of Report ***

Aditi Dua

Dr. Aditi Dua
Consultant
Reg No 46875

Inc xh



Surgical Oncology & Robotic Surgery

Dr. Ashwani Sharma

MBBS, MS, DNB (Surgical Oncology)
Director - Surgical Oncology &
Robotic Surgery
DMC Reg. No. 50757
Ex Senior Consultant (Fortis Hospital (FMRI)
Gurgaon, Haryana
Ex Consultant (Rajiv Gandhi Cancer Institute,
Rohini, New Delhi)
Email : drash12@gmail.com
For Appointment : 8800644089/9999935612/9971888910

Patient Name	Mrs Arpana Singh
Age / Sex	38 / F
Date	05 / 09 / 23
BLK-MAX ID	1012075

Alc @ nipple x 6 mms.

Excision biopsy GA 17/8/23

HPE → Pagets disease ✓

Clinically

① breast/well normal

Induration @ nipple

no axillary sym front Lx.

Ash

MRI breast & Contrast

(Dynamic)



Laboratory Investigation Report

Patient Name	: Mrs.Arpana Singh	Centre	: 1566 - BLK Superspeciality Hospital
Age/Gender	: 38 Y 9 M 29 D /F	OP/IP No/UHID	: IP/120885/BLK-Emergency Care Unit I/ECU I 01/
MaxID/Lab ID	: BLKH.1012075/1298082328646	Collection Date/Time	: 17/Aug/2023 12:21PM
Ref Doctor	: Dr.Rajan Madan /DrPrem Kumar Aror	Reporting Date/Time	: 23/Aug/2023 06:30PM

Histo Biopsy Medium Specimens

Histopathology



Histopathology Number: S-11268/23

Clinical History:- Non healing ulcer right nipple x 6 months; ? Paget's disease ? Eczema

Specimen Type:-Ulcer biopsy

Gross Description:-

Specimen received in container labeled as "ARPANA SINGH".
Received two skin tissue pieces, larger measuring 1x0.3x0.3 cm (labelled as ulcer base) and smaller measuring 0.7x0.7x0.7 cm (labelled as skin margin). All tissue submitted in cassettes A-B.

- A: Larger tissue piece
- B: Smaller tissue piece

Final Diagnosis:-

Both specimens show, Paget disease of the breast.

** Slides & blocks for second opinion will be issued to the patient / attendant after 48 hours of submitting a formal request, slides are chargeable (Time between 9 AM to 5 PM)

*** End Of Report ***

Prashant Mane

Dr. Prashant Mane
Associate Consultant
DMC: 91920

Test Performed at :1566 - BLK Superspeciality Hospital, Pusa Road Radha Swami Satsang Rajendra Place Delhi
Booking Centre :1566 - BLK Superspeciality Hospital, Pusa Road Radha Swami Satsang Rajendra Place Delhi
The authenticity of the report can be verified by scanning the Q R Code on top of the page

Page 1 of 1

Dr. B. L. Kapur Memorial Hospital
(A Unit of Lahore Hospital Society)
Pusa Road, New Delhi-110 005
24-Hour Helpline: +91-11-3040 3040
E: info@blkhospital.com
www.blkmaxhospital.com



Organization Accredited by
Joint Commission International
H-2010-0054
Sep 9, 2022 - Sep 8, 2026
Since Sep 9, 2010