



# जिला चिकित्सालय सीतापुर (उ०प्र०)

113903

वाह्य रोगी टिकट

वैधता की अवधि 15 दिन

रुपया

1

RUPEE

ओपीडी संख्या: आयुष्मान लाभार्थी हैं  नहीं  कार्ड संख्या

कक्ष संख्या: रोगी का नाम

श्रेणी: वर्ग: लिंग: अनुमानित आयु: दिनांक:

निदान: 2/2/21

Rx  
विवरण/जाँच/उपचार  
Foc of. Hypothalamism to HPTA,  
(Thyroidism) to dyslipidemia.  
on Olanzapin +  
Amleodipin  
Thiazide.

26 MAR 2021 mixed breathlessness on Exertion

HC - Acute weakness  
B1-116/76 mmHg  
B/C Ex. Prolonged  
Urea Arterial N.  
T.G. N.

- 1. T. Thyroidism 100 Igm OD
- 2. T. Olanzapin 40 OD
- 3. T. Colace 10mg OD
- 4. TAB. Dolo. 650 BD
- 5. T. Cardiac - 200 BD

1. आपका अपना शौचालय है या नहीं।
2. अपने निजी व्यक्तिगत शौचालय का निर्माण कराकर उसका उपयोग करें।

नोट- कुत्ता काटे का इन्जेक्शन प्रत्येक सामुदायिक स्वास्थ्य केन्द्र पर उपलब्ध है। अतः अपने निकटतम सामुदायिक स्वास्थ्य केन्द्र पर ही कुत्ता काटे का इन्जेक्शन लगवायें।

1. ईकोकार्डियोग्राफी तथा रक्तकोष में रक्त की सुविधा उपलब्ध है।
2. एक्स-रे/अल्ट्रासाउण्ड व पैथॉलोजी की जाँच का समय प्रातः 8.00 बजे से 11.00 बजे तक एवं एक्स-रे 8.00 बजे से 1.00 बजे तक।
3. क्षय एवं कुष्ठ रोगियों के लिए निःशुल्क सुविधाएं उपलब्ध है एवं कटरेक्ट का निःशुल्क आपरेशन
4. चिकित्सालय में धूम्रपान करना एवं पान व पान मसाला खाकर प्रवेश करना वर्जित है। पकड़े जाने पर 200/- जुर्माना देना होगा।
5. सार्वजनिक/राजकीय अवकाश एवं हर माह के द्वितीय शनिवार को ओपीओडी का पूर्वा 11 बजे तक ही बनाया जायेगा।
6. 24 घंटे आकस्मिक एम्बुलेंस सेवा उपलब्ध है।
7. राष्ट्रीय स्वास्थ्य बीमा योजना की सेवायें उपलब्ध है। बीओपीओएलओ कार्ड धारक एवं निर्धन मरीजों का मुफ्त उपचार।

चिकित्सालय आपका है इसे स्वच्छ रखने में सहयोग प्रदान करें। छोटा परिवार सुखी परिवार

JUSTICE RASHMI SINGH 41Y/F ...

5C1  
\*Abdomen  
TIB: 0.73  
TIC: 3.82  
TIS: 0.73  
MI: 1.09  
34fps  
99%

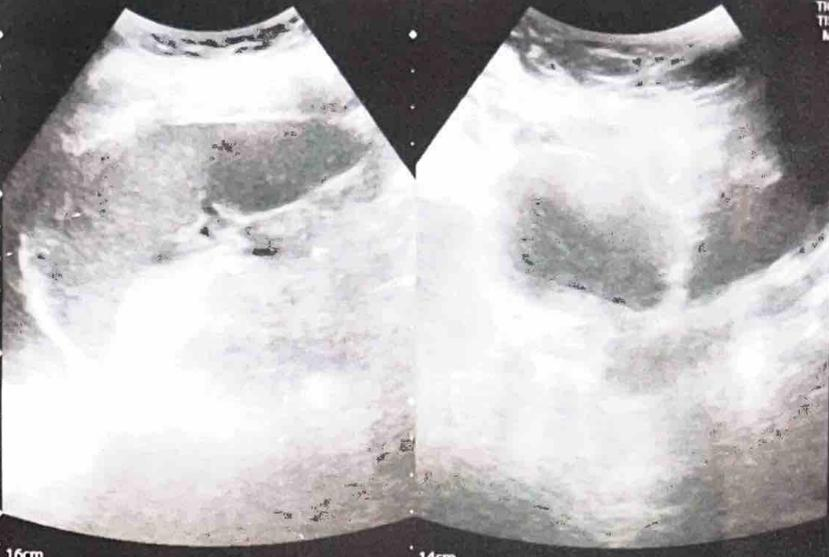

16cm

14cm

11/1/2021 07:03:05 PM

JUSTICE RASHMI SINGH 41Y/F ...

5C1  
\*Abdomen NEW  
TIB: 0.66  
TIC: 3.46  
TIS: 0.66  
MI: 1.09  
31fps  
99%

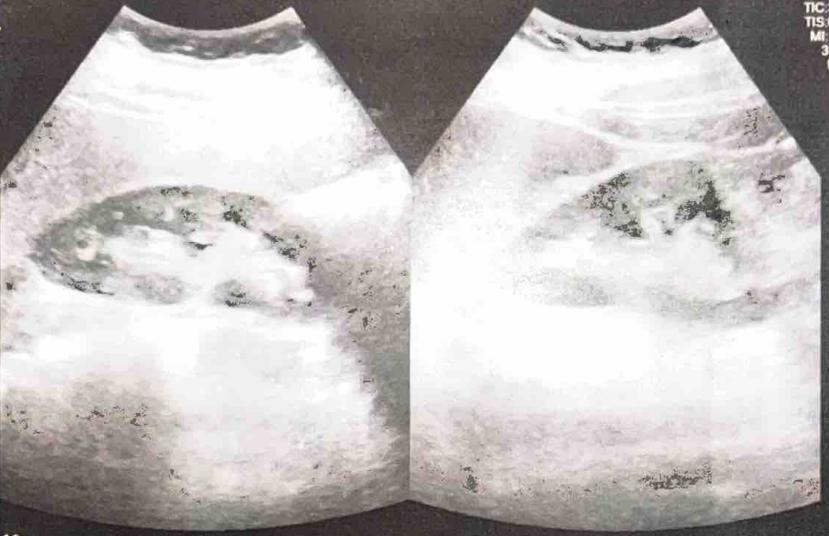

16cm

11/1/2021 07:02:40 PM

JUSTICE RASHMI SINGH 41Y/F ...

5C1  
\*Abdomen NEW  
TIB: 0.71  
TIC: 3.72  
TIS: 0.71  
MI: 1.21  
29fps  
99%

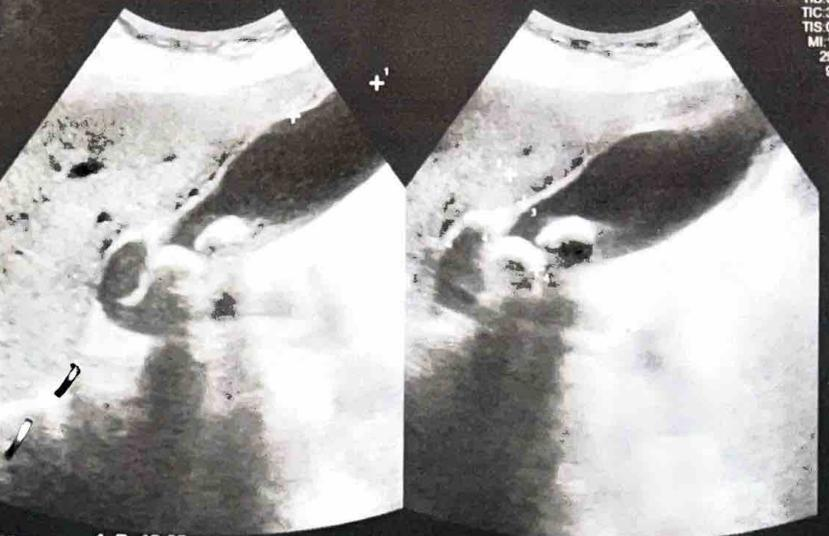

17cm

1 D=12.32 cm  
2 D=3.62 cm  
3 D=4.85 cm

डा० ए० पी० सिंह  
**DR. A.P. SINGH**  
 M.D. (Medicine)  
 Consultant Physician  
 Reg. No.: 26474

**RESIDENCE & CLINIC**  
 52A/28, C.Y. Chintamani Road,  
 Georgetown, (Near Bank of Baroda)  
 Allahabad  
 Phone : 8005313274  
 Fax : 0532-2466576

Rachmi Singh

42 yrs ♂

△ all obesity, Hypertension & HTN.  
 & Dyslipidemia.

Body wt - 84 kg

Go. Joint Pain.  
 Burning in toes

No pedal edema

FT3 - 100 / 80000  
 Full report  
 for report

✓ P.

✓ Tab Thyronorm - (100 µg) - 100 - 64m

✓ Tab Ofmelar - (40) - 100 ] 500E  
 - 100 ]

✓ Tab Cilacar - (10)

✓ Tab Chelcal / Sural - 10 - रात - 0

✓ Diet - as advised

✓ Regular walk

× marks

Adv.  
 FT3 FT4 TSH.  
 Hb%, TLE CRP  
 ROS, LFT, KFT  
 L. Cholesterol, Lipid  
 Urine exam

DR Veena Saxena  
 Pathology  
 Civil Line

11-0-21

11/01/21

⇒ Thyronorm - (12.5) Mg tab daily → morning  
 (100 + 12.5)

↓

1 month

FT3 FT4 TSH

— Luro - (300) mg one MS — 0 रात को

— Vasoliv / Utilite - (300) tab 100E

× 1 month

11-0-21

मिलने का समय : दिन में 11 से 2 बजे, सायंकाल 6 से 8 बजे तक, रविवार बन्द

श्री ०००



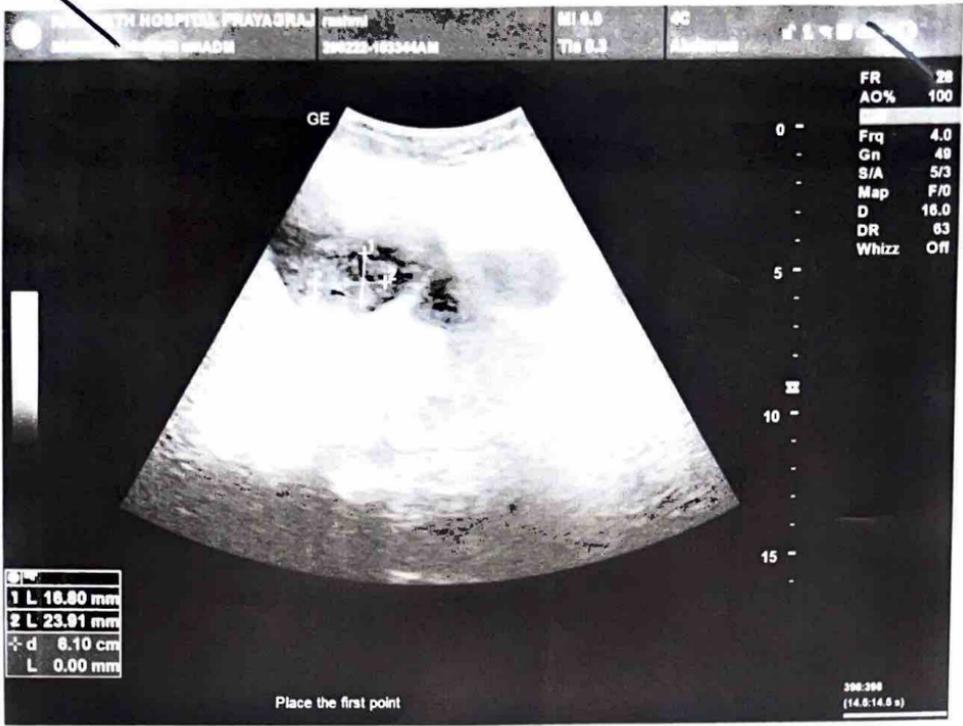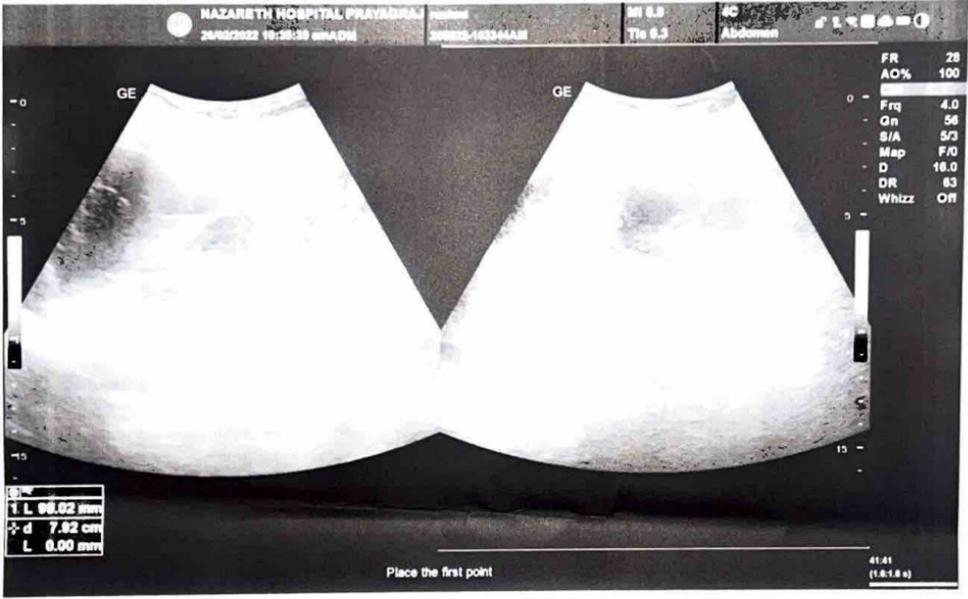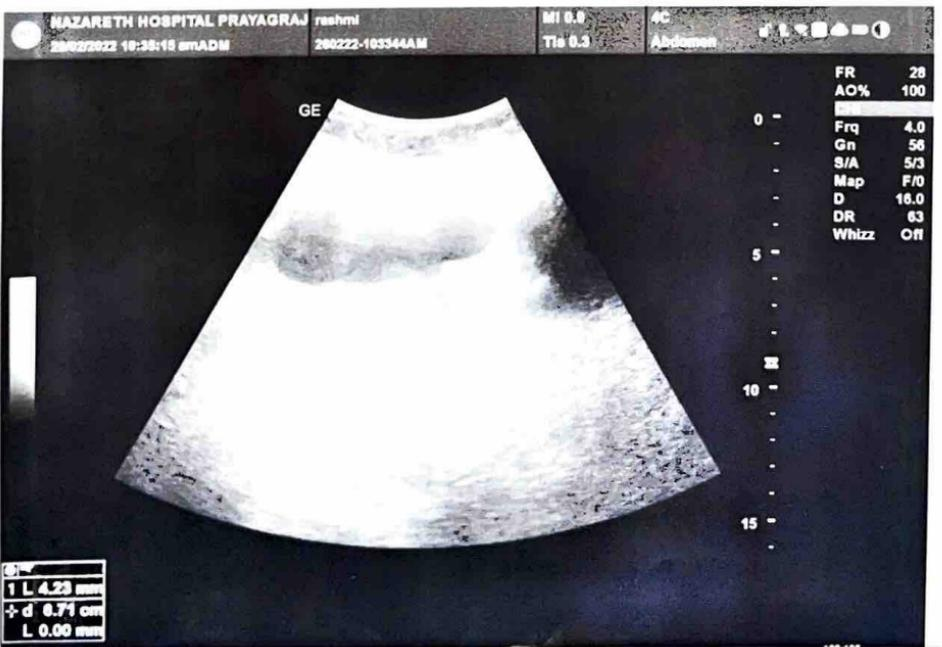

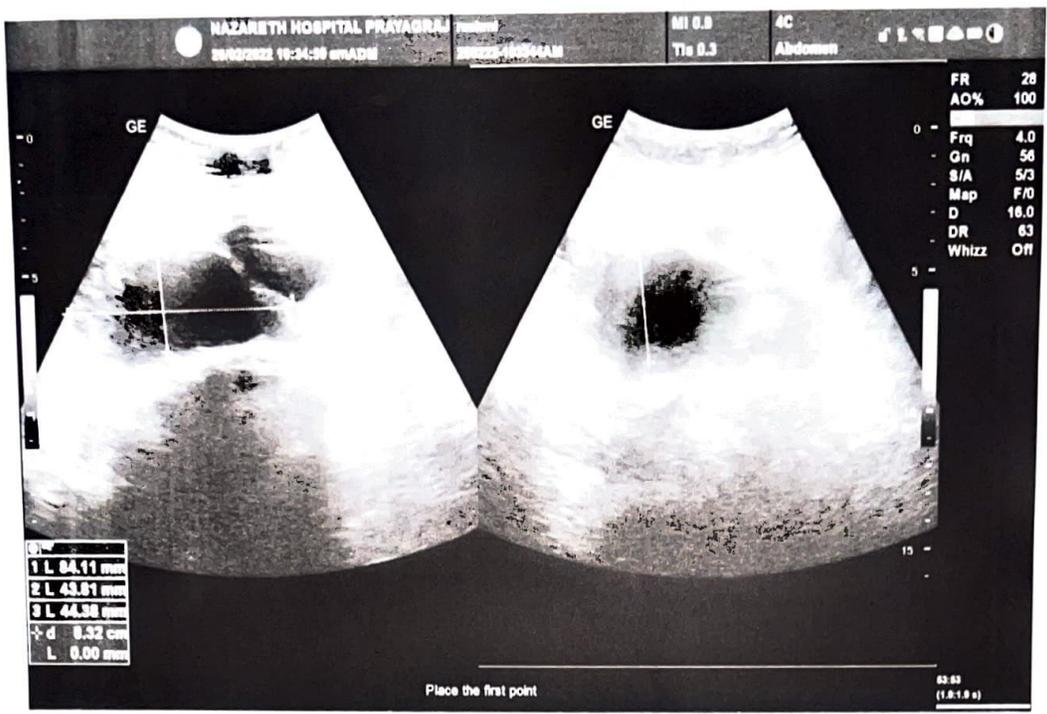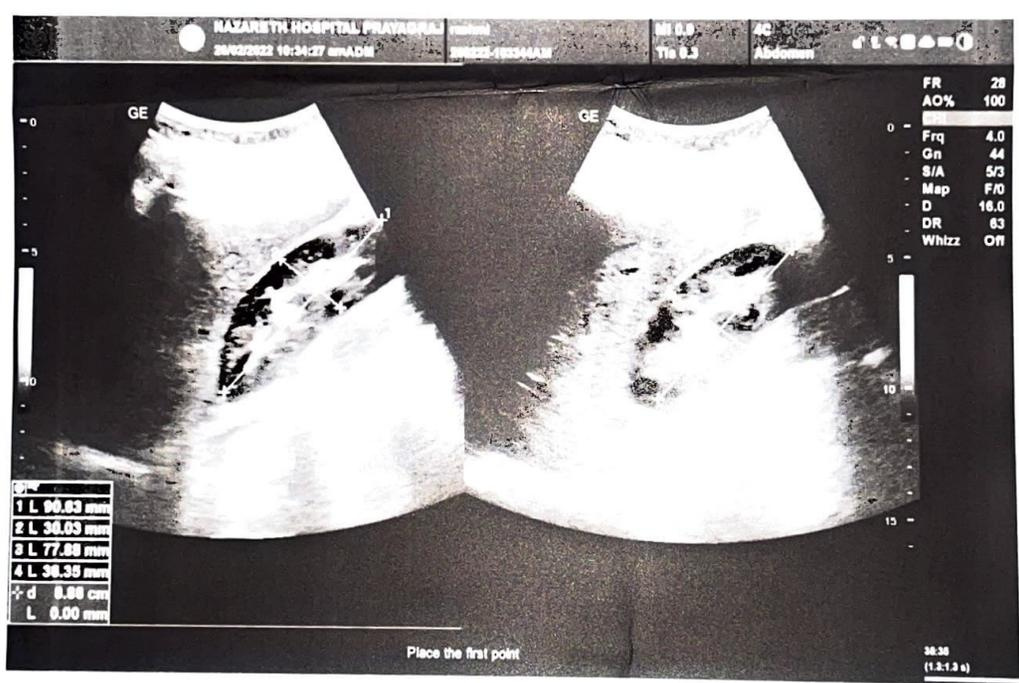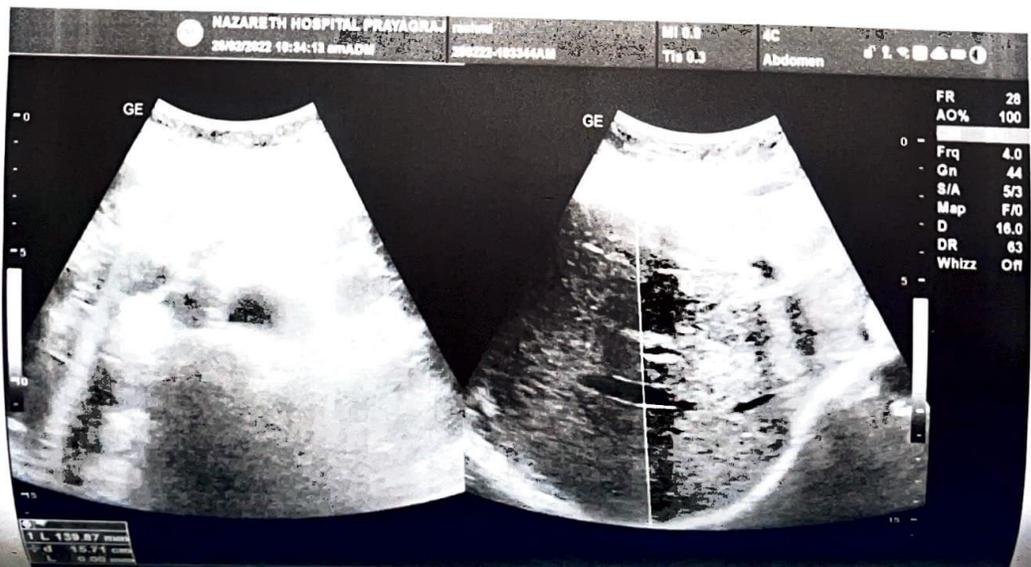





# NAZARETH HOSPITAL

13-A, Kamla Nehru Road  
Prayagraj-211001

Phone No.: 2408288, 2407310, 2407430

13

## Pathology Test Report

**Patient Name** : Rashmi Singh

**Date & Time of Sample Collection** : 26/Feb/22 10:50 AM

**Age** : 42 Year **Sex** : Female

**Date & Time of Reporting** : 26/Feb/22 11:46 AM

**O.P. No.** : 32038 **Bed** :

**Referred By Dr.** : \*

Urine Test	Result	Units	Bio. Ref. Range
<b>PHYSICAL EXAMINATION</b>			
Colour	Pale Yellow		
Appearance	Slight Cloudy		
Specific Gravity			
<b>CHEMICAL EXAMINATION</b>			
Reaction (pH)	Acidic		
Protein	Trace		
Sugar	Nil		
* Ketone Bodies			
* Bile Salts			
* Bile Pigments			
* Urobilinogen			
* Chyle			
<b>MICROSCPIC EXAMINATION</b>			
Red Blood Cells			
Pus Cells	10-15/HPF		
Epthilial Cells	4-6/HPF		
Casts			
Crystals			
Others	BACTERIA PRESENT		
Turbidity			
Deposit			
Phosphate			
Microscopic			
Done on Request			

**Interpretation (if any)**

"END OF REPORT"

**Lab Incharge :**

Examined By  
Dr. Apurva Ghosh  
M.D. (Path)

Printed By  
SOFISUNNY

डा० ए० पी० सिंह  
DR. A.P. SINGH  
M.D. (Medicine)  
Consultant Physician  
Reg. No.: 26474

CLINIC :  
52A/28, C.Y. Chintamani Road,  
Georgetown, (Near Bank of Baroda)  
Allahabad  
Phone : 8005313274

Mrs Rashmi Singh

42 years

△ KIC Obesity & Hypothyroidism  
& Dyslipidemia

Body wt - 79.7 kg

TSH 2.7

BP - 150/90 mmHg

रुग्ण - Thyronorm (25) 1/2 tab one or

रुग्ण - atorvastatin - 40 mg tab one or

रुग्ण | Nexovas (10) cap one HS  
folic acid tab one HS

- diet as advised

- Regular walking.

A.P. Singh

26-2-22

# DR. VEENU SAKSENA PATHOLOGY LABORATORY & CLINIC

Clinic : Opposite Palace Cinema,  
20, M. G. Marg, Civil Lines, Prayagraj  
Phones : 2624234, 9919644400

Dr. (Mrs.) Parul Saxena  
M.B.B.S. (Gold Medalist), M.D. (Path.)  
Pathologist

Name : Mrs. RASHMI SINGH

Ref.By : Dr.

Date : 26-Feb-2022

Test	Patient Value	Ref. Range
	<b><u>HORMONE ASSAY</u></b>	
Serum TSH (Quantitative Automated Enzyme Linked Fluorescent Assay [ELFA]-VIDAS)	2.73 $\mu$ IU/ml	0.25 - 5.0 $\mu$ IU/ml

Parul Saxena

Dr. (Mrs.) Parul Saxena  
Pathologist



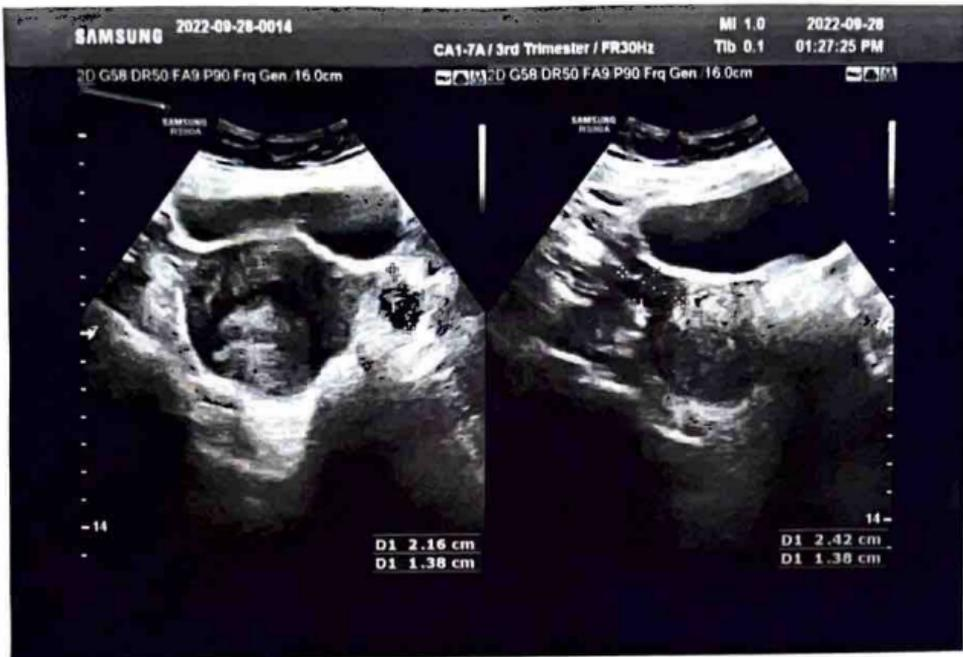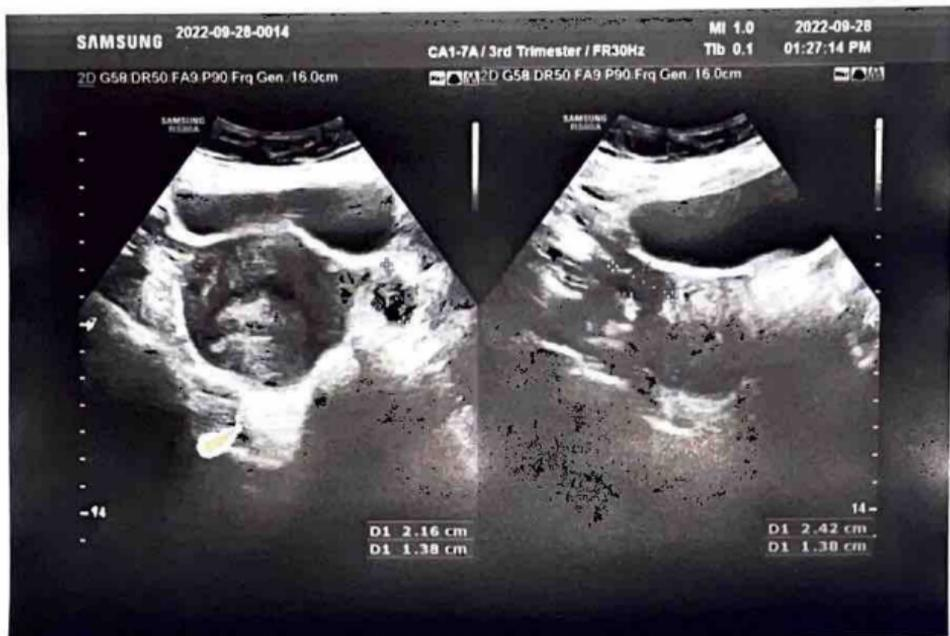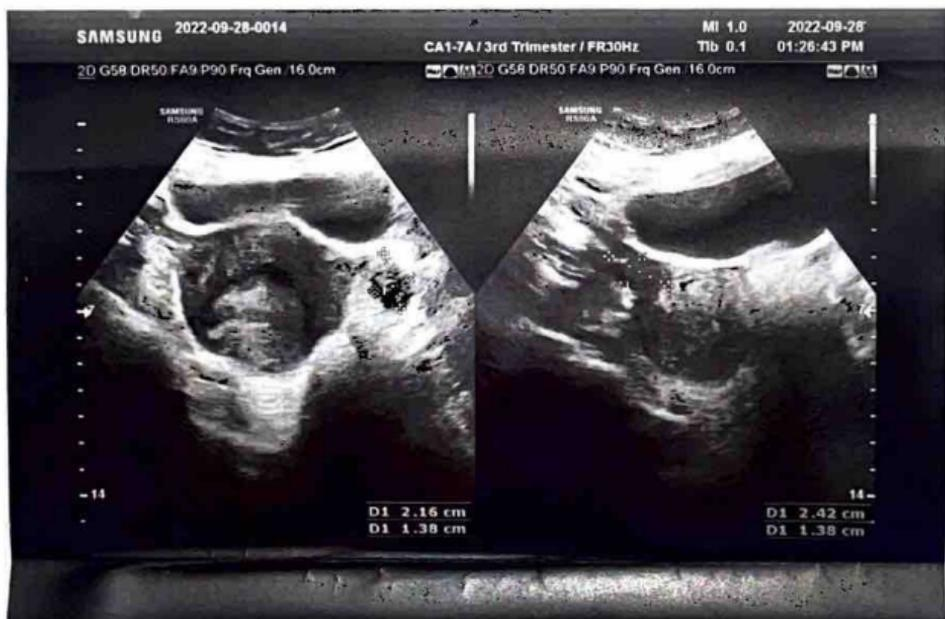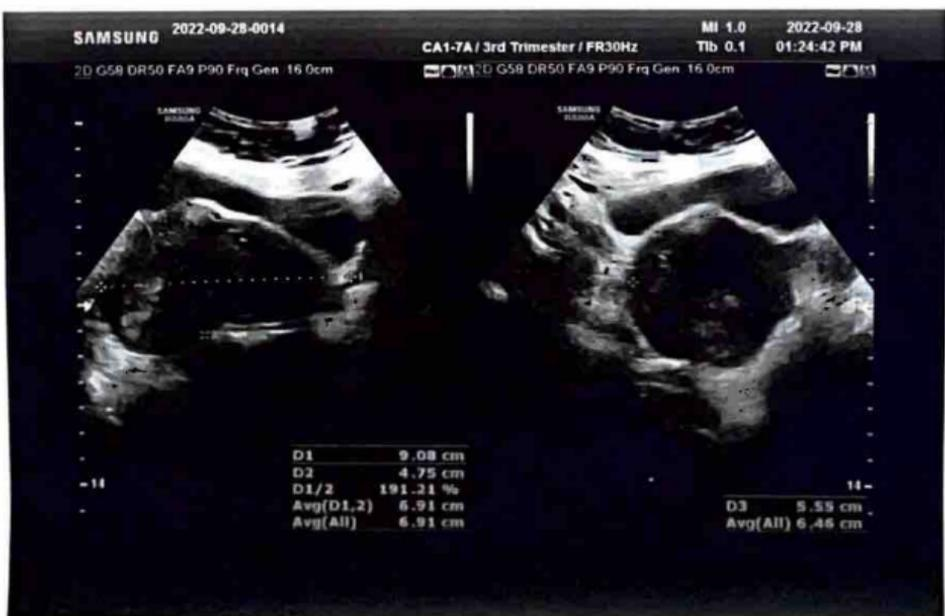

# District Women Hospital, Allahabad

## Department of Radiology and Ultrasound

Patient's Name Rasmi Singh Age ..... Sex ..... F .....  
 USG No. ....  
 Ref. by Dr. .... Date 28-09-22

### Ultrasound Exam. Report

- Enlarge* *ulcers*
- Leaver : Normal is size a shape and echopattern. No Parenchymal lesions are seen. Vascular elements are within <sup>at</sup> normal limits.
  - G.B. : Normally distended. Lumen is clear. Wall thicknes normal.
  - B Ducts : IHBR are within normal limits. CBD is normal in Caliber.
  - Pancreas : Normal in size shape and echopattern.
  - Spleen : Normal in size shape and echopattern.
  - Lt. Kidney : Normal in size shape and echopattern. No Calculus seen. CM differentiation is intact. No. Hydronephrosis seen.
  - Rt. Kidney : Normal in size shape and echopattern. No calculus seen. CM differentiation is intact. No. Hydronephrosis seen.
  - U Bladder : Normally distende. Lumen is clear.
  - Ureters : Not dilated, Presumed Normal
  - Uterus : Normal in size shpae and echopattern. Endometrial central cavity is clear.   
*Bulky*  
(9.08 x 4.75 x 5.55cm) Bilayer endometrial complex thickness is normal.
  - Adnexae : Both the ovaries arenormal. .No adnexal mass seen.
  - Others : No free fluid seen, No tymphadenopathy seen.

IMPRESSION .....  
 1. Hepato megnly with fatty liver  
 2. Bulky ulcers  
 RT ovary - 2.42 x 1.38cm      LT ovary - 2.16 x 1.38cm

GI and appendicular lesions not ruled out.

NOTE : This opinion is not valid for medicolegal purpose

Sonologist

Mr. Rakesh Singh

①

✓ 10 mg      ✓ 100 mg      ✓ 10 mg

from  
15/11/22

weight reduction

AC Bilyspa

6 mg

e

②  
 → DT, NSAID, LNU  
 → Abiricin

LF 7  
 lipid profile

5/10/22

## FibroScan

SINGH  
RASHMI  
(F)

IQR	CAP (dB/m)	E (kPa)	IQR
49	MEDIAN	MEDIAN	0.2
	<b>256</b>	<b>3.0</b>	IQR/med.
			7%

Exam M (Liver)  
Operator : Operator  
Valid measurements : 12  
Total measurements : 15



Comments : STEATOSIS GRADE S1 FIBROSIS GRADE F1

FibroScan 502 Touch (SN:F611030013) - Probe M (SN:71199) - C3.2

FibroScan® is a medical device intended as an aid for the management of patients with liver disease. Measurements should be performed by a certified operator. The values obtained must be interpreted by a physician experienced in dealing with liver disease, taking into account the complete medical records of the patient, the number of valid measurements and their dispersion. Probes must be calibrated according to the manufacturer's recommendations.

echosens™

PATIENT NAME	Mrs. RASHMI SINGH	AGE	42	F
REF BY	GLOBE HOSPITAL			
DATE OF INV.	Wednesday, October 5, 2022	UHID NO.	-	

## USG WHOLE ABDOMEN

**Liver:** It is normal in size, shape & echotexture. Intra hepatic biliary radicals are not dilated and biliary confluence is patent. No focal or diffuse lesion seen. IVC and hepatic veins are normal.

**Portal Vein:** It is normal in diameter.

**Gall Bladder:** It is not visualized – post operative.

**CBD:** It is normal in diameter (~6mm). Lumen is anechoic.

**Pancreas** is normal in size. Margins are regular. Parenchyma shows normal echotexture. Pancreatic duct is not dilated. No focal area of altered echogenicity or calcification is seen.

**Spleen** is normal in size and position. Margins are regular with uniform parenchymal echogenicity.

**Kidneys:** Both kidneys are normal in position and size. Margins are regular. Parenchymal thickness is adequate with normal cortical echogenicities. No evidence of backpressure changes seen in the pelvicalyceal system. Both the ureters are not dilated. No calculi are seen.

**Urinary bladder** is not distended.

**Uterus** is bulky in size (~89 x 59 x 47mm) and echotexture. No obvious mass lesion seen. Endometrial thickness is normal with triple line (~7mm).

**Both ovaries** appear normal in size and echotexture. No obvious adnexal mass seen.

- ❖ No significant abdominal lymphadenopathy seen.
- ❖ No free fluid in peritoneal cavity.
- ❖ No bowel wall thickening or bowel mass.

### IMPRESSION:

- Slightly bulky uterus.

Please correlate clinically

  
**DR. SUHAIL AHMAD, MD**  
 (Ex-S.R.) S.G.P.G.I., Lko

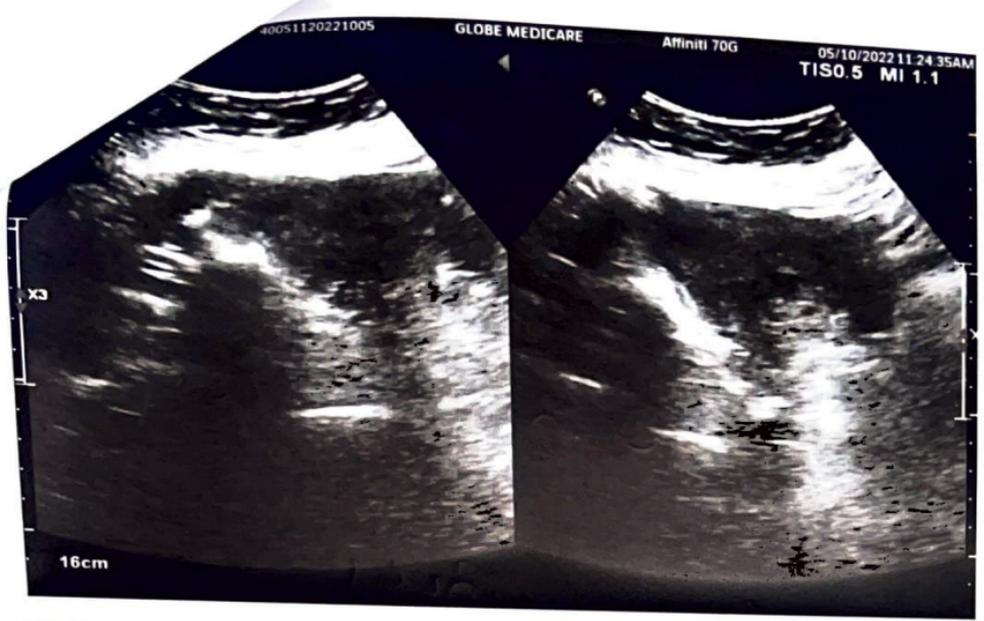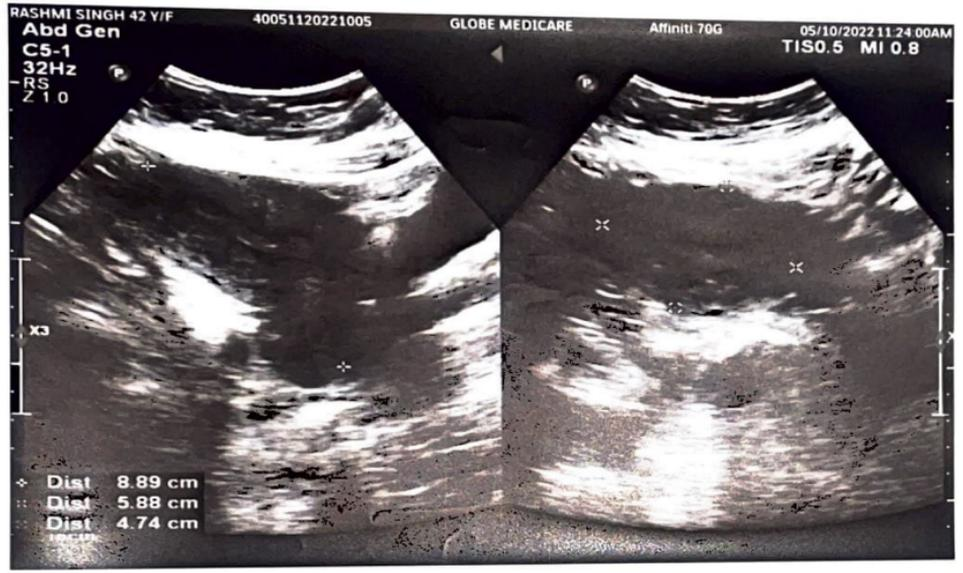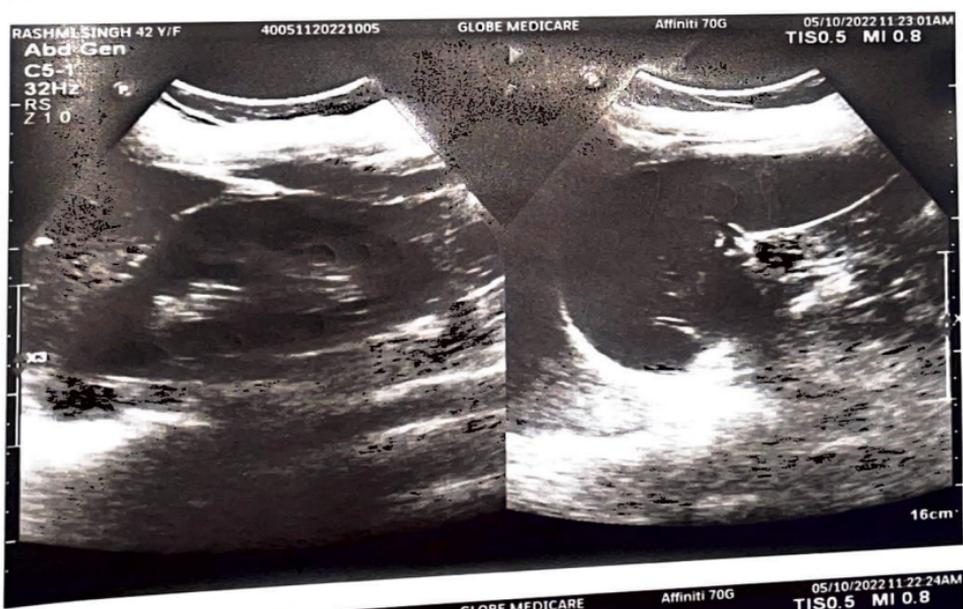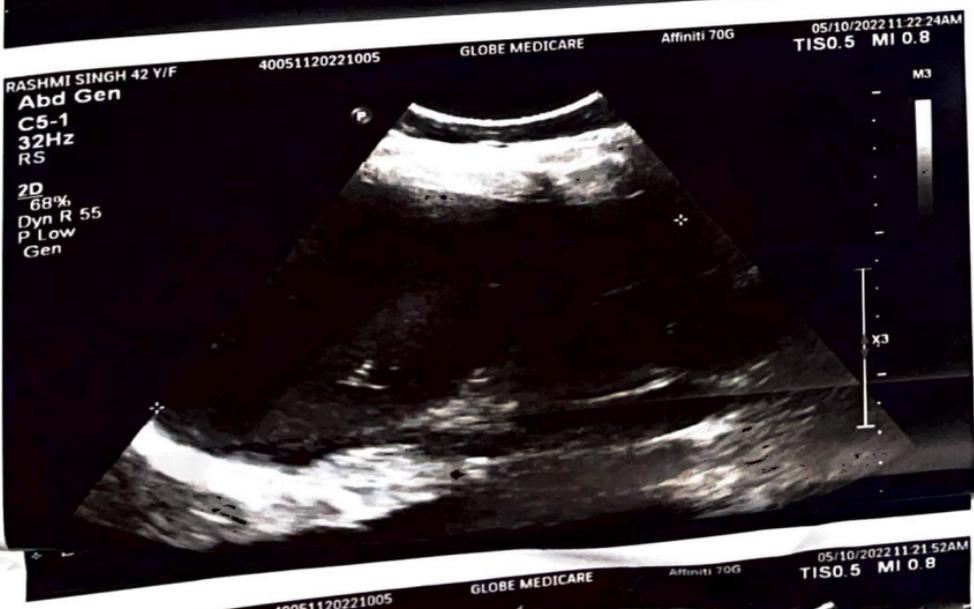

**Dr. Vivek Agarwal**

M.D. (Med.)

Regd. No. 35183

Consultant Physician & Diabetologist

Time : 10.00 AM to 6.00 PM (Mon. to Fri.)



रविवार अवकाश

शनिवार समय 10 बजे से शाम 5 बजे तक

**Dr. Mita Agarwal**

D.G.O.

(स्त्री रोग विशेषज्ञ)

Regd. No. 040463

Mo. : 10.00 to 1.00 \* Eve. : 6.30 to 7.30

Clinic : A1-15, Sector-H, Raj Palace Chauraha, Aliganj, Lucknow Mobile : 9235402196

Mrs. Rashmi

Date : 21/1/23

anne

• HWT, — 2012

Olmesartan H  
40

f  
cr  
Thy / N. S

Thy 125 S+E

• Biotin — 0

• USA wh.

• Thyronor 125 — 0

• Olmesartan H  
40 — 0

• walk

Levonor

h

परामर्श 5 दिनों के लिए मान्य

रविवार प्रातः 9.00 से 11.00 बजे तक फोन द्वारा समय लेकर घर पर दिखा सकते हैं।  
Residence : C-84, Sector-H, Aliganj, Lucknow-226 024 Tel. : 8176003222

hypothyroid  
Thyronorm - 100mg.

HTM - 11 yrs

- DM
  - CKD
  - CVA
  - IHD
- ⊖

Rashmi Singh  
42y/f

PR - 90  
BP - 160/100

TSH - 3.0  
(3 months prior)

Adv

10 day

- Salt restricted diet
- ✓ Tab CTD - MT (40/12.5/50) x OD 1-0-0
- Tab Thyronorm 100mg x OD x BBF 1-0-0
- ✓ Tab skeletal 500mg x 1 x BD 1-0-0
- ✓ Tab Ultracet x 1 x SOS  $\frac{0}{55}$

In

- Vitamin D<sub>3</sub> level
- Lipid profile
- Free T<sub>3</sub>
- Free T<sub>4</sub>
- TSH
- uric acid
- UCR

Hb - 13.1

BS < 6 - 72

PP

uric acid - 7.8

TSH - 3.84

Tchol - 157

TR - 163

LDL - 78

Vitamin D - 53

UCR - 4-6 pm ul.

5/5/23

FXC of HTN

dx - burning sensation & pin

- PR - 76
- BP - 130/80

Adv Salt restricted diet

- 1 month
- Tab Pregabalin ~~150~~ x 1/2
  - Tab COO - MO (40/12.5/50) x 1/2
  - Tab Thyronorm 100mg x 1/2 x BB F
  - Tab Ultracet x 1 x 505





Date 8/9/2023

Rashmi Singh

42 / F

फाल्गुण मकर.

hb - 12.1  
TLC - 7200  
Mk 7.61  
BS (F) - 86  
urea - 6.2  
Ca - 8.9  
ser - 139  
K - 3.22  
TSH - 7.82

PR - 60/min  
BP - 140/90

Ad.

- 1 Tab Pregab - mms x 1 x n/s
- 1 Tab CTD - ms (40/12.5/50) x 50
- 1 Tab Thyronorm 100 mg x 50 x BBF
- 1 Tab Shelcal 500mg x 1 x BD
- 1 Tab calbone D3 60k once weekly

1 month

Vitamin D

Handwritten signature or mark.

UPMCI Reg No: 61247

**Dr. Vinay Pandey**

डा. विनय पाण्डेय

M.D., D.M.

Interventional Cardiologist (Adult & Pediatric)

Former Consultant KEM Hospital Mumbai



C.M.O. Reg. No. RMEE2226929

**ACE** Accountability  
Compassion  
Empathy

GASTRO-CARE AND MULTISPECIALITY HOSPITAL

**HEART CARE CENTRE**

Date 10/11/23

Rashmi Smt

43

Hb 12.3

TLC 8600

FBS 100

Serum UA 120

SD 139

SP 5.5

BP 145/100

PR. 75

Ael

1 Tab Pregab - MNTX 1 ml 000

CTD-MP (40/125/50) x 2 D

Tab Thyrox 100 x 00 x BB

Tab Sheload 800 mg

Tab carbamazepin are under

Imax

L

10/11/23