

19 Sep 2022

Health City

Trauma Centre & Super Speciality Hospital



- Ashok Kumar Asthana

- 784/m.

[ → ep Dysnea  
→ frequent urination ] x 10 days.  
→ Difficulty in walking  
H/O Chronic Smoker.

→ FVC COPD & Acute Exacerbation & Cor pulmonale

⊂ BPH Grade III ⊂ OA Knee (B/L) ⊂ HTN  
⊂ Deformity

Blood Pressure : 142/92  
SpO2 : 94%  
Weight :  
Temperature : 98.6 F  
Pulse : 78 bpm

Rx

Tab. Augmentin Duo — BD

Tab. Doxolen 400 — BD

Tab. Telma 40 — OD

Syp. Becarox A 10ml — TDS

Cap. Pan 40 — OD

Neb ⊂ Foracort Sypulms — BD

→ Nebzant G — BD

Budeent — BD

Tab. Dylor 80 mg

- Inhaler — [ Foracort-Glycoshale ] SOS

Health City Superspeciality Hospital is now NABH accredited.

The highest national recognition for quality patient care and safety.



Lucknow Health City Trauma Centre & Super Speciality Hospital Pvt. Ltd.

NH-A & B, Vijay Khand -2, Health City Road, Gomti Nagar, Lucknow - 226010, Uttar Pradesh

☎ : +91 522 2304177, 4063608 ☎ : +91 522 2304377 Helpline : +91-9455335566

✉ : healthcitylko@gmail.com 🌐 : www.lucknowhealthcity.com

- pulmoclear powder BD.
- Tab. Lisdol 2mg — (HS)
- Tab. Ultracet — BD/SOS.
- Physiotherapy Alternate days. at Hospital
- Rehabilitation for chest.

- Adv
- Avoid alone travelling (long distance)
  - Good Support at home.
  - In case of Exacerbation of Asthma or  
Asthma immediately contact to Emergency  
and get admitted.



**Dr. Anand Kumar**  
**M.B.B.S.**  
 Medical Officer  
 Health City Trauma Centre &  
 Superspecialty Hospital, Lucknow  
 Reg. No.-101936 UP

27 Oct 2022

# Health City

Trauma Centre & Super Speciality Hospital



- Acute Exacerbation of COPD
- Op Dysnea, Palpitation

O/E - wheezing ⊕  
Rhonchi ⊕

Blood Pressure : 144/94  
SpO2 : 90%  
Weight :  
Temperature : 98.2 F  
Pulse : 110 bpm

Rx

- Neb.  $\bar{c}$  - Formant - TDS  
Duster - BD.
- Tab. Doxalin 400mg - BD
- Sol. Bicarbonate - STAT
- Cap. pulmoclear - BD
- Tab. Telma 40 - OD.

- Immediately get Admitted to  
care of admission

Dr. Anand Kumar  
M.B.B.S.  
Medical Officer  
Health City Trauma Centre &  
Super Speciality Hospital Lucknow

Health City Superspeciality Hospital Lucknow  
The highest national recognition for quality patient care and safety.



Lucknow Health City Trauma Centre & Super Speciality Hospital Pvt. Ltd.  
NH-A & B, Vijay Khand -2, Health City Road, Gomti Nagar, Lucknow - 226010, Uttar Pradesh  
☎ : +91 522 2304177, 4063608 ☎ : +91 522 2304377 Helpline : +91-9455335566

✉ : healthcitylko@gmail.com 🌐 : www.lucknowhealthcity.com



# ST. JOSEPH'S HOSPITAL

Vishal Khand, Lucknow  
Tel.: 0522-4054200, 4054228

## OPD

D : 22/035495

Name : Mr. ASHOK KUMAR ASTHANA  
Age : 77.3 YRS G. Name : S/O LATE SRI SRI NARAYAN  
Sex : Male Mob : 9415803266  
Physician Name : Dr. SHAILESH SRIVASTAVA  
Date & Time : 26-Nov-2022 08:20 AM  
Address : B-29 BUTLER PALACE COLONY HAZRATGANJ



H/O AFI - 1 Month

Rec'd UTI

Chief Complaints :

General Physical Examination

Plw Polyarthralgia ? Reactive

Weight :

2? Chk

Temp :

KFT - OK

PR :

SpO2 98%

BP :

Allergy if any

108 blwt  
142/70 mmHg

Past / Present History

Examination

Systemic Examination

Provisional Diagnosis

T Famogidol - (1) ARF

Investigation

TREATMENT

Advised

Rx

C Albaday - (1) } AH-BF

T Defcor 12 - (1) }

T Tapestat ER (50) - (1) HS x10d

T Oadom MD (4) + eos for Nalms

Dynapar & PS plw.

aplay

vvv  
vvv f 4  
vvv

RA 109

T Febutan 40 - (1) ARF

T Sulfam (B) - (1) JE

Name & Signature Of Doctor

Advise :

SJH/02



1160/23

OPD SLIP 350 10-05-2023

UHID: 20230207415 (S.NO: 127)  
ASHOK KUMAR ASTHANA / M / 78Y  
Respiratory Medicine UNIT-3112

यूनिट-3  
डॉ० आर० ए० एस० कुशवाहा  
डॉ० दर्शन कुमार बजाज  
डॉ० अमित कुमार  
बुधवार एच शामिनार

Follow through case of COPD since 25 yrs. & HT.

△ COPD with Acute Exacerbation & Cor pulmonale

Adv

- Haemogram (0.12)
- Chest X-ray (PA)
- Liver fn test (0.12)
- Kidney fn test (0.12)
- Blood sugar (F) (0.12)
- Lipid profile (0.12)
- Serum creatinine uric acid (0.12) (5.61)
- Spirometry / ICS

Ex-Chronic Smoker

- Ch. cough & expectoration
- Breathlessness
- Fever
- Weakness
- Bil. Swelling in lower limbs
- Abt. discomfort
- HR 92/min
- RR 20/min
- BP 130/88
- SpO2 92%

Chest: Bil. Rhonchi & crepts

Rest & Back rest  
40 Tab. Augmentin Duo 600mg 1gm x 7 days

- Tab. Doxalen 400 1 Box
- Sp. Bricarex-A 10ml 1 Box
- Tab. Telma 40 to be contd.
- Cap. Pan-40 2 Box
- Nebulizer: fova cort nebulules (1mg) Box
- Nebzmauf-G Box
- Tab. Dytis 50 mg Budecort 2mg Box
- O2 inhalation
- Pulmocare powder सूख के पिये
- Review after 2 wks

chest X-ray (PA)

201



# ST. JOSEPH'S HOSPITAL

Vishal Khand, Lucknow  
Tel.: 0522-4054200, 4054228

OPD

D : 23/022807

Name : Mr. ASHOK KUMAR ASTHANA

Age : 77.10 YRS G. Name : C/O NIVEDITA ASTHANA

Sex : Male Mob : 8318057585

Referral Name : Dr. SHAILESH SRIVASTAVA

Date & Time : 19-Aug-2023 10:09 AM

Address : B-29 BUTLER PALACE HAZRATGANJ LKO



COPD

AF I

Chief Complaints :

### General Physical Examination

Weight : 73 kg

Temp :

PR : — 99 / ont

RR :

BP : — 143 / 71 mmHg

SpO2 : —

Allergy if any

96 %

### Systemic Examination

Past / Present History

R/L Rhel ⊕

Examination

Provisional Diagnosis

### Investigation

Advised

CBC

C&E

ENT

Sent

U-RM

### TREATMENT

- ① FOLACT (1.0) Respule ———— < } far
- + Nebulizer
- ② Neb & montz - G Respule ———— < }
- ③ G Nexpro RD 40 ———— ⊕ order
- ④ T Farosiem ER (300) < ⊙ } Pe
- ⑤ G Ecotrim (250) ———— < ⊙ }
- ⑥ T DOXOMAX - XP ———— < ⊙ }
- ⑦ T Defort 30 ———— < ⊙ }
- ⑧ T Montan Le ———— < ⊙ }

Advise :

Next Follow-Up :

Name & Signature Of Doctor

T Felipinil 660 L 508 9211

78



# ST. JOSEPH'S HOSPITAL

Vishal Khand, Lucknow

Tel.: 0522-4054200, 4054228

OPD

Patient Name: Mr. ASHOK KUMAR ASTHANA  
 Age: 78.2 YRS G. Name: C/O NIVEDITA ASTHANA  
 Sex: Male Mob: 8318057585  
 Doctor Name: Dr. SHAILESH SRIVASTAVA  
 Date & Time: 31-Aug-2023 12:18 PM  
 Address: B-29 BUTLER PALACE HAZRATGANJ LKO



COPD

Chief Complaints :

Still smoky

General Physical Examination

Weight :

Temp :

PR :

RR :

BP 0

SpO2 :

Allergy if any NS

Systemic Examination

Past / Present History

Examination

FORAM 1.0 Rsp/hr  
 +  
 Nebulmentz 4 Rsp/hr

Provisional Diagnosis

Investigation

Advised

TREATMENT

Fosghyn plm Rsp/hr  
 = Perashin

Rx

Q Nexpa RD 40 — ① B2

T Douphyllin retard (300) < 0

T Moxon le — 0

x 109

~~RD 40~~

T Azee 500 — 0  
 Q Eowill — 0

Advise :

Next Follow-Up :

Name & Signature Of Doctor

**KING GEORGE'S MEDICAL COLLEGE**

**LUCKNOW(U.P)**

**DEPARTMENT OF RESPIRATORY MEDICINE**

Last name	ASTHANA	Age	77 years	BMI	19.6
First name	ASHOK KUMAR	Height	175.0 cm	Visit ID	
Date of birth	6/20/1945	Weight	60.0 kg	Smoker	NO
Patient Id	12	Gender	male	Diagnosis	

Pre: 5/12/2023 10:03 AM  
 Post: 5/12/2023 10:19 AM

Ambient: 30.2 °C 1062 hPa 50 %  
 Ambient: 29.5 °C 1062 hPa 50 %

5/12/2023 10:22 AM LFX 1.8.0  
 Ref. module: ECC593

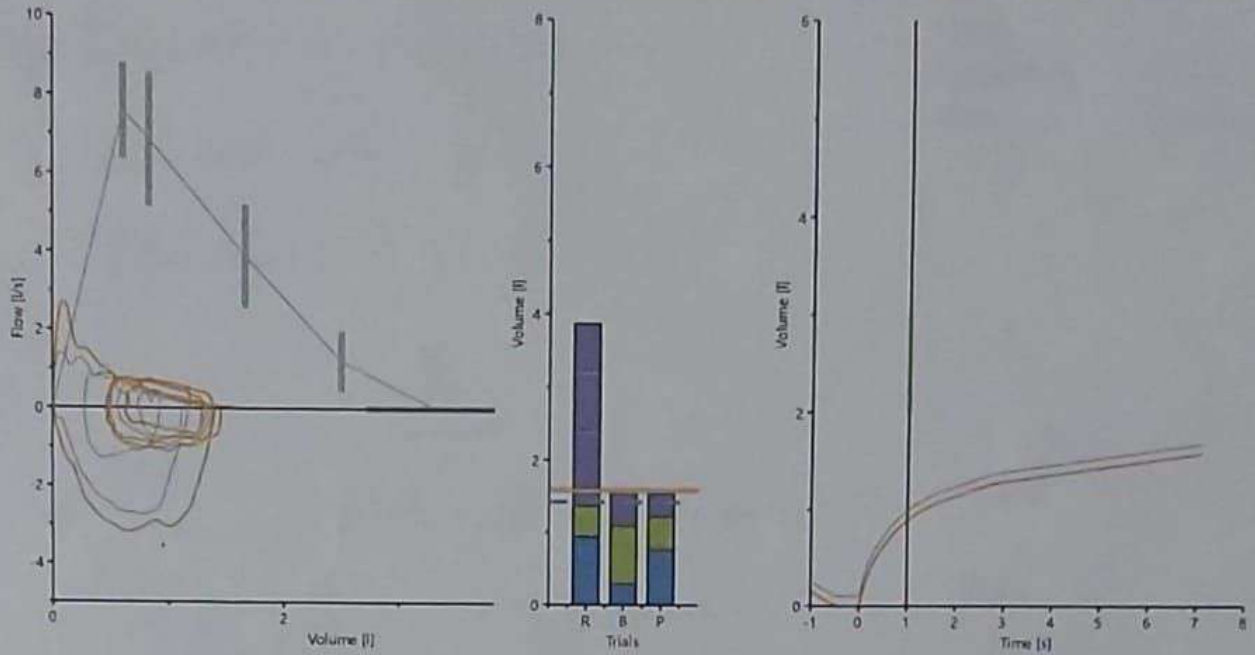

		Pred	Pre	Pre % Pred	Post	% Pred	Z-Score	% Change
<b>FVC</b>	[L]	3.33	1.55	47 %	1.57	47 %	-2.9	2 %
<b>FVC IN</b>	[L]	3.44	1.10	32 %	1.40	41 %	-3.6	27 %
<b>FEV 1</b>	[L]	2.49	0.79	32 %	0.89	36 %	-3.1	13 %
<b>FEV1%FVC</b>	[%]	73.35	51.04	70 %	56.76	77 %	-2.3	11 %
<b>MEF 75</b>	[L/s]	6.85	0.85	12 %	1.14	17 %	-3.3	34 %
<b>MEF 50</b>	[L/s]	3.90	0.37	10 %	0.52	13 %	-2.6	40 %
<b>MEF 25</b>	[L/s]	1.23	0.14	12 %	0.17	14 %	-1.4	20 %
<b>MMEF</b>	[L/s]	2.78	0.33	12 %	0.40	14 %	-2.3	21 %
<b>PEF</b>	[L/s]	7.58	1.41	19 %	2.72	36 %	-4.0	93 %

Δ COPD  
 [Signature]