



# YATHARTH SUPER SPECIALTY HOSPITAL

NOIDA EXT SEC- 1PH: 08800110086

## DEPARTMENT PULMONOLOGY

ID : 196756

Visit Date : 31/10/2023

Name : MRS.SARINDRI DEVI

Referred by : DR PUNEET GUPTA

Age : 67Yrs, Female

Consulted by : DR PUNEET GUPTA

### BRONCHOSCOPY REPORT

Diagnosis : B/L bronchiectasis with mediastinal LAP

Medication : Lox 2% xylocaine

Throat : Normal

Upper airways : Normal

Oral cavity : Normal

Stomach : Normal

Right Main Bronchus : Normal

Right Upper Lobe Bronchus Intermedius : Subdivisions are Normal ( Mucosa and Shape )

Right Middle Lobe Bronchus : Subdivisions are Normal ( Mucosa and Shape )

Right Lower Lobe Bronchus : Subdivisions are Normal ( Mucosa and Shape ). Mucopurulent secretion present.

Left Main Bronchus : Subdivisions are Normal ( Mucosa and Shape )

Left Upper Lobe Bronchus : Subdivisions are Normal ( Mucosa and Shape )

Left Lower Lobe Bronchus : Subdivisions are Normal ( Mucosa and Shape ). Mucopurulent secretion present.

Findings: Mucopurulent secretion present in bilateral lower lobe.

Procedures: Suctioning done. There was no intra-bronchial bleed or growth seen at subsegmental levels. BAL sample was taken and sent for analysis.

Procedure performed: BAL

Post-procedure advise: NPO for 2 hours, Vital monitoring till stabilization

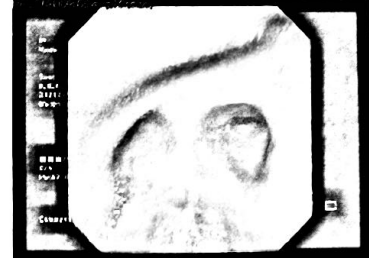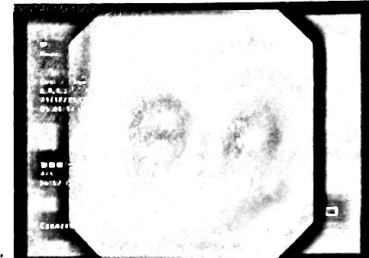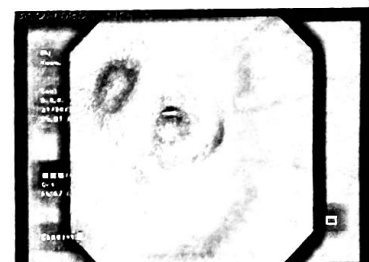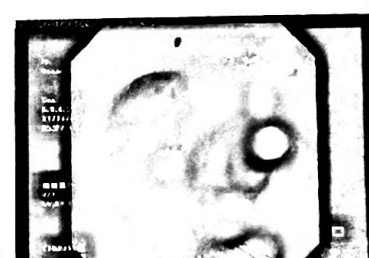

**DR PUNEET GUPTA**

MBBS, MD(Pulmonary Medicine), FIP,  
Head Department of Pulmonary & Critical Care