

104

# YATHARTH

SUPER SPECIALITY HOSPITALS  
OPDECARD



Pt Id. : 10021234	Reg. date : 29/05/2024
Name : Mr. DAYA WATI	Consultant : Dr. ABHISAR KATIYAR
Age/Sex : 70/ M	Specialisation : ORTHOPAEDICS
Tel No. : 9811315742	Qualification : D.ORTHO,DNB(ORTHO),MNAMS
Company : SENIOR CITIZEN	Room No : 10

Timings	MON	TUE	WED	THU	FRI	SAT	SUN
Morning	09:00- 13:00	09:00- 13:00	09:00- 13:00	09:00- 13:00	09:00- 13:00	09:00- 13:00	
Evening		17:00- 19:00				17:00- 19:00	

Temp ..... °F      Pulse ..... Per minute      B.P. .... mmhg  
 Height ..... cm      Weight ..... Kg      Allergies .....



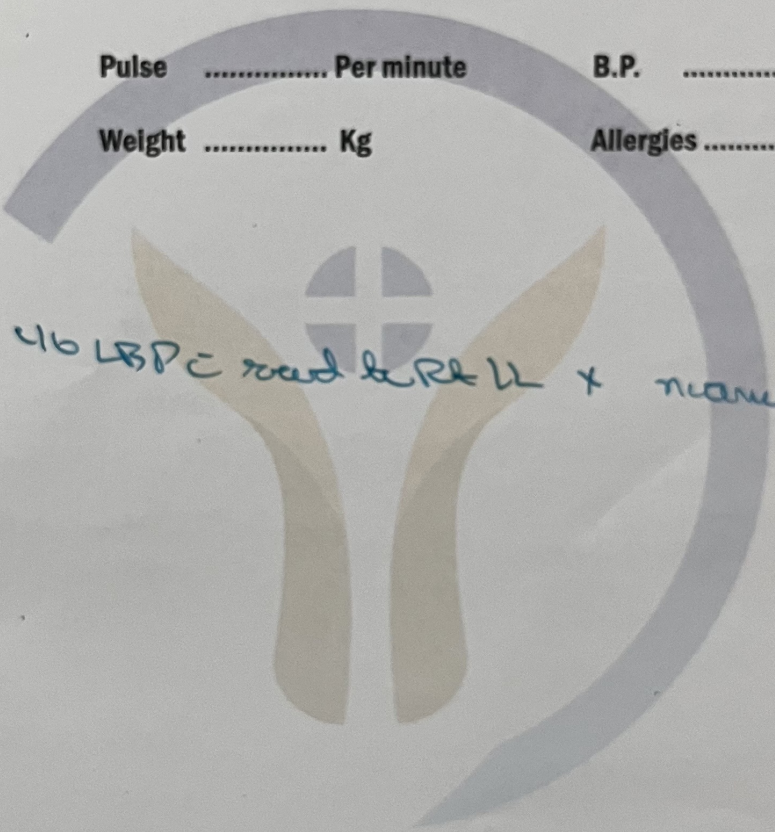

*46 LBPc read to Rt L + many days*

### CLINICAL ASSESSMENT

### PROVISIONAL DIAGNOSIS:

A Unit Of Yatharth Hospital & Trauma Care Services Ltd.

**YATHARTH WELLNESS HOSPITAL AND TRAUMA CENTRE**

NH-32 & H0-01 Sector Omega 1, Greater Noida, Uttar Pradesh - 201308, India  
 admin@yatharthhospitals.com www.yatharthhospitals.com

Home Collection Facility Available within 10 Km Call 8800550054



# PARAS CLINICS

CENTRE FOR

CHEST AND ALLERGY

EAR, NOSE & THROAT

**DR. ANJALIE UPADHYAY**

MBBS, MS (ENT)  
(Reg. MP 710)  
Mobile : +91-9891617889 / 8851091189

Available at :  
Mon-Sat : 10.00 Am - 1.30 Pm & 6.00 Pm-8.30 Pm  
Sun : 11.00 Am - 1.30 Pm

**DR. SUSHIL KUMAAR UPADHYAY**

MD(CHEST), FCCS (USA), EDARM(FRANCE)  
Reg. UP 040936, DMC : 36263  
Mobile : 9899393006 / 8851091189

Available at :  
Mon - Sat 1.00 Pm - 3.00 Pm & 6Pm-9Pm  
Sunday 11.30 Am - 2.00 Pm

Name..... Mu Dayawati ..... Age/Sex..... 71f ..... Date..... 16.4.24 .....

R/c BA/HTN

red cough / congestion / SOB  
x 15 day

Sputum 9/27 P. 94ml

Chest: 8u HVBS  
scattered rhonchi

	<u>Tab</u>	24mg	start
}	2 Tab	Defuro 12mg	BD 0 2 0 x 5 day
		↓	
		12mg	100 0 2 0 x 5 days
}	(2) meb	Pulmo smart 0.5mg	} BD 0 2 0
		+ Glycloflo 1mg	
	(3) Tab	montair - AR	HS x 2 0
	(2) Tab	Pantocid-D	100 0 2 0
	(5) Tab	Siole-Met-AM	100 0 2 0

10 day x

16/4/24

NOT FOR MEDICO LEGAL PURPOSE



**SHANTI GOPAL  
HOSPITAL**

**Discharge Summary**



Patient Name : Mrs. DAYAWATI	Admission No. : 6571/IP/23
Age / Gender : 72Y / F	UHID No. : 2024000104
Mobile No. : 9990956006	Room No. / Bed : 201
Address : LUKSAR, GAUTAM BUDDHA NAGAR	Date & Time of Admission : 02-Jan-2024 18.38
Empanelment : Cash Patient	Date of Discharge : 06-Jan-2024
Consultant : Dr. SUSHIL UPADHYAY UMC - 40936	Department : PULMONOLOGY Status : Improved

**PROVISIONAL DIAGNOSIS :**

Acute exacerbation of Bronchial asthma with Hypertension

**FINAL DIAGNOSIS :**

Acute exacerbation of Bronchial asthma with Newly diagnosed Type II Diabetes Mellitus with K/C/O Hypertension

**CHIEF COMPLAINTS :**

Cough / Shortness of breath  
Weakness / Poor oral intake

**HISTORY OF PRESENT ILLNESS :**

A 72 years old female patient presented with complaints of Cough / Shortness of breath and Weakness / Poor oral intake since 15 days and took oral medication but no relief in sign & symptoms hence admitted here for further management & evaluation.  
K/C/O: Bronchial asthma & Hypertension

**FINDINGS ON ADMISSION :**

Conscious, Oriented  
BP- 130/90 mmHg  
Pulse- 80/min  
RR- 20/min  
Temp- 98°F  
SpO2- 89% on RA  
CVS- S1 S2 (+)  
Lungs- B/L rhonchi (+)  
IY- Soft, BS (+)

**COURSE IN THE HOSPITAL :**

Patient was admitted with above mentioned complaints. Her provisional diagnosis Acute exacerbation of Bronchial asthma with Hypertension was kept. After initial evaluation conservative treatment was started with IV antibiotics, antiemetics, antacids, PPI, nebulization and other supportive treatment. All necessary investigations were done which showed Hb- 12.40, TLC- 16.30, PLT- 43, ASR- 28, Urea- 53.23, ALP- 104.52, HbA1c- 6.61%, Bil Direct- 0.21, Trop I- Negative, Blood sugar- 220. X-ray chest shows cardiopulmonary prominent bilaterally, haziness at left angle in noted- ? due to rotation ? pleural effusion. Dental reference was taken in view of Gum swelling and advise followed. Patient responded well to given treatment. Patient condition gradually improved, symptomatically better and is being discharged in stable condition with following advise.

**CONDITION AT DISCHARGE :**

Stable

**DRUGS ADMINISTERED DURING TOTAL COURSE OF TREATMENT :**

LUKSAR, Inj. Solumedrol, Inj. Pantocid, Inj. Paracip, Tab. Montair LC, Tab. Levoflox, Cap. Abflo SR, Nebulization with Foracort + Levoflox + Duclin, Syp. Ascoril, Syp. Lactoluse, Cazic gel

**FINAL SIGNS AT DISCHARGE (BP, Pulse, RR, Temp, SPO2, Wt.) :**

**DR. SUSHIL UPADHYAY**

MD (CHEST), EUR. DIP. RESP. MED. (EDRAM)

Senior Consultant Chest Physician  
shantigopalthospitals.com  
IP- 040936

## Discharge Summary



Patient Name : Mrs. DAYAWATI Age / Gender : 72Y / F Mobile No. : 9990956006 Address : LUKSAR, GAUTAM BUDDHA NAGAR	Admission No. : 6571/IP/23 UHID No. : 2024000104 Room No. / Bed : 201 Date & Time of Admission : 02-Jan-2024 18.38 Date of Discharge : 06-Jan-2024
Empanelment : Cash Patient Consultant : Dr. SUSHIL UPADHYAY UMC - 40936	Department : PULMONOLOGY Status : Improved

PR - 08/min, BP - 130/70 mmHg, RR - 20/min, Temp - 97.2°F, SPO2- 98% on Room Air

**CONDITION WHEN TO OBTAIN URGENT CARE :**

To report in case of cough, breathing difficulty or any other complaints.

**HOW TO OBTAIN URGENT CARE :**

In case of emergency please call- 0120-4777000 / 4777111.

**ADVISE ON DISCHARGE :**

- Rx:**  
 TAB. ZOSTAM O 200 MG 1 TAB TWICE A DAY FOR 5 DAYS  
 TAB. DEFECORT 12 MG 1 TAB TWICE A DAY FOR 5 DAYS  
 TAB. ABFLO N 1 TAB TWICE A DAY FOR 5 DAYS  
 CAP. PAN D 1 CAP ONCE A DAY FOR 5 DAYS (BBF)  
 TAB. MONTAIR LC 1 TAB AT BED TIME FOR 5 DAYS  
 TAB. CITAPIN XR 500 MG 1 TAB TWICE A DAY FOR 5 DAYS  
 GYP. AGCORIL SF 2 TSF TWICE A DAY FOR 5 DAYS  
 NEBULIZATION WITH FORACORT 0.5 MG TWICE A DAY FOR 5 DAYS  
 NEBULIZATION WITH NEBZMART G TWICE A DAY FOR 5 DAYS  
 REXIDIN M FORTE GEL L/A  
 BLOOD SUGAR MONITORING twice a day  
 Continue antihypertensive as previous

**DIETARY ADVICE :**

Diabetic diet soft

**FOLLOW UP :**

Review with Dr. Sushil Upadhyay in OPD after 5 days with prior appointment.

**DISCHARGE MADE BY :**

Dr. Sushil Upadhyay (R.M.O)

Note - In case of following signs and symptoms please contact SHANTI GOPAL HOSPITAL .01204777000/4777111

PATIENT / ATTENDANT SIG.

Consultant / Authorized team Doctor :

Dr. SUSHIL UPADHYAY  
 MBBS, M.D. (TUBERCULOSIS &  
 UMC - 40936  
 PULMONOLOGY

**DR. SUSHIL UPADHYAY**  
 MD (CHEST), EUR. DIP. RESP. MED. (EDRM)  
 Senior Consultant Chest Physician  
 U.P.-040936

# PARAS CLINICS

EAR, NOSE & THROAT

CENTRE FOR

CHEST AND ALLERGY

**DR. ANJALIE UPADHYAY**

MBBS, MS (ENT)

(Reg. MP 710)

Mobile : +91-9891617889 / 8851091189

Available at :

Mon-Sat : 10.00 Am - 1.30 Pm & 6.00 Pm-8.30 Pm

Sun : 11.00 Am - 1.30 Pm

**DR. SUSHIL KUMAAR UPADHYAY**

MD(CHEST), FCCS (USA), EDARM(FRANCE)

Reg. UP 040936, DMC : 36263

Mobile : 9899393006 / 8851091189

Available at :

Mon - Sat 1.00 Pm - 3.00 Pm & 6Pm-9Pm

Sunday 11.30 Am - 2.00 Pm

Name..... Age/Sex..... Date.....

To whom it may concern / Emergency Certificate

This is to state that ms Dayawati s/f presented to me on 2/1/24 with acute breathlessness / cough / chest congestion. she was admitted under me at Shanti Hospital through emergency as a case of acute exacerbation of bronchial asthma. she was discharge in stable condition on

6/1/24



DR. SUSHIL UPADHYAY  
MD (CHEST), EUR. DIP. RESP. MED. (EDRM)

# PARAS CLINICS

EAR, NOSE & THROAT

CENTRE FOR

CHEST AND ALLERGY

## DR. ANJALIE UPADHYAY

MBBS, MS (ENT)

(Reg. MP 710)

Mobile : +91-9891617889 / 8851091189

Available at :

Mon-Sat : 10.00 Am - 1.30 Pm & 6.00 Pm-8.30 Pm

Sun : 11.00 Am - 1.30 Pm

## DR. SUSHIL KUMAR UPADHYAY

MD(CHEST), FCCS (USA), EDARM(FRANCE)

Reg. UP 040936, DMC : 36263

Mobile : 9899393006 / 8851091189

Available at :

Mon - Sat 1.00 Pm - 3.00 Pm & 6Pm-9Pm

Sunday 11.30 Am - 2.00 Pm

Name..... Ms Bayanati ..... Age/Sex..... 21/f ..... Date..... 25.2.24 .....

For BA/1111

• Drip befor

• mult cough

• chest - 300 mm

• Spm 292% on RA

Rx


(1) INDA MET- 4 Rp 07  
E Duphalac

(2) Tab Asphylline 50 100  
200 077

(3) Tab Rabup 20 100  
077

(4) Tab Siste met - Am 100  
077

1ml x

  
25/2/24

# Dr. Kanwal K. Kapur

(M.D. Medicine) D.M. (Cardiology) D.M.C.24084

FESC, FICC, FIAE, FIMSA, FISCU

Senior Consultant Cardiologist APOLLO HOSPITALS, New Delhi

Formerly

- Cardiologist University of Alabama at Birmingham (U.S.A)
- Cardiologist P.G.I. Chandigarh / Sir Ganga Ram Hospital, New Delhi

16/08/23

Shreyashi 72yF

p HTN 10 years  
on Sustemeto AM 3-4 mths

② Chest discomfort on exertion

At present BP: 115/70 Pulse 70b/m

Chest ✓ H NON DIABETIC

↑ Chest discomfort 10-15 days  
on exertion

Urine R/E  
for ? UTI

Adv

ECG T1 V3-V6 T flat, V1-V2

Let's Sustemeto AM ① m  
50 + 5

Stop 48 hrs before stress ECG  
(2 days)

Substitute by Amltas 5mg ① m  
for 2 days

St. ECG  
Sunday 7.30 PM

## Off. Address:

Room No. 1049, Indraprastha Apollo Hospitals,  
Sarita Vihar, New Delhi-110044 (INDIA)  
Phones : 26925858, 26925801 Extn.: 1049 or 2183

## Clinic cum Resl.:

Meida-201301, Mob : 9818405586, 9871881780, 9654702193

Measurement Results:

QRS	88 ms
QT/QTcB	378 / 417 ms
PR	94 ms
P	68 ms
RR/PP	820 / 825 ms
P/QRS/T	-90 / 35 / -30 degrees
QTd/QTcBd	38 / 42 ms
Sokolow	1.5 mV
NK	10



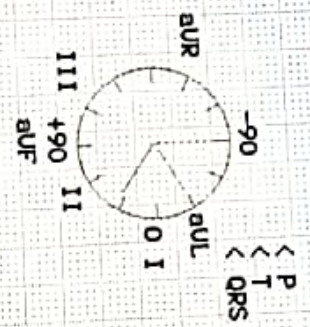

Interpretation:  
 permanent supraventricular rhythm  
 negative T-wave (lateral, anterior)  
 T-wave near baseline (inferior)  
 S waves up to U6  
 probably abnormal ECG

ST-TL V8-V6  
 flat V1-V2

Unconfirmed report  
 R K KAPUR

16/08/23  
 Dayanti  
 199 F  
 16/08/2023

