

प्रेषक,

राजेन्द्र प्रसाद श्रीवास्तव-III,
प्रधान न्यायाधीश,
परिवार न्यायालय, मीरजापुर।

सेवा में,

श्रीमान् महानिबन्धक,
माननीय उच्च न्यायालय,
इलाहाबाद।

महोदय,


ससम्मान विनम्रतापूर्वक निवेदन है कि प्रार्थी विगत एक वर्ष से प्रधान न्यायाधीश, परिवार न्यायालय, मीरजापुर के पद पर कार्यरत है और प्रार्थी दिनांक 31.03.2025 को सेवानिवृत्त होगा। इसके पूर्व प्रार्थी प्रधान न्यायाधीश, परिवार न्यायालय, बोंदा के पद पर कार्यरत था। दिनांक 10 जून, 2024 को प्रार्थी के छोटे पुत्र रितिक श्रीवास्तव को गिर जाने से Small posterocentral disc herniations at L4-5 & L5-S1 levels की समस्या आ गयी है, जिसका MRI दिनांक 12 जून, 2024 को Advanced Diagnostic Centre, Lucknow में कराया गया है, जिसकी रिपोर्ट संलग्न की गयी है और अपोलो हास्पिटल, लखनऊ में दिखाये जाने पर ऑपरेशन की सलाह दी गयी है। पुनः स्कोप हास्पिटल, लखनऊ में दिखाये जाने पर फीजियोथेरेपी और दवा दी जा रही है और सलाह दी गयी है कि इससे ठीक होने की संभावना है, नहीं तो ऑपरेशन करना पड़ेगा एवं स्कोप हास्पिटल लखनऊ में लगातार फीजियोथेरेपी हो रही है और जाने भी होनी है।

प्रार्थी की पत्नी भी शुगर व ब्लड प्रेशर की मरीज होने के कारण अस्वस्थ रहती हैं। छोटे पुत्र की फीजियोथेरेपी व ऑपरेशन की कोई सुविधा जनपद मीरजापुर में नहीं है। ऐसी स्थिति में यहाँ इलाज हो पाना संभव नहीं है।

अतः विनम्रतापूर्वक निवेदन है कि प्रार्थी का स्थानान्तरण जनपद लखनऊ में करने की कृपा करें, जिससे प्रार्थी अपने पत्नी व बेटे का इलाज समुचित रूप से करा सके। प्रार्थी आजीवन आपका आभारी रहेगा।

सादर!

दिनांक 08.07.2024

भवदीय,

(राजेन्द्र प्रसाद श्रीवास्तव-III),
प्रधान न्यायाधीश,
परिवार न्यायालय, मीरजापुर।

संलग्नक : MRI रिपोर्ट, फीजियोथेरेपी रिपोर्ट व
अन्य मेडिकल प्रपत्र 10 अदद।



Advanced Diagnostic Centre

• 3 Tesla MRI • 64 Slice CT • Ultrasound • True Digital X-Ray • Pathology

4B/218, Vrindavan Yojna-2, Near SGPGI, Durga Mandir Lane, Raebareilly Road, Lucknow-226029 Tel.: 0522-4248120, 2668666 e-mail: adccp36@gmail.com

Reg. No. PNDT/AUTH/659/2020

| | | | |
|----------------------|----------------------|---------------------|--------------|
| Patient Name: | Mr. RITIK SRIVASTAVA | Lab NO: | 022406120022 |
| Age/Sex: | 24 Y/Male | Test Date: | 12-Jun-2024 |
| Referred By: | SCOPE HOSPITAL | Report Date: | 12-Jun-2024 |

MRI: LUMBO-SACRAL SPINE

IMAGING SEQUENCES (NCMR)

AXIAL : T1 & TSE T2 Wis. ; SAGITTAL : T1 & TSE T2 Wis. CORONAL : TIRM Wis.

Lumbar spinal curvature is maintained. Vertebral bodies are showing normal height, alignment, curvature and marrow signal intensity pattern. No obvious inflammatory or infective pathology is seen.

Small posterocentral disc herniations (protrusions) are observed at L4-5 & L5-S1 levels producing extradural compression over ventral aspect of thecal sac and mild compromise of bilateral lateral recesses and neural foramina.

Rest of the intervertebral discs and neural foramina are showing normal MR morphology and signal intensity pattern. No significant disc bulge / herniation is seen at other levels.

Rest of the thecal sac with lower spinal cord including conus medullaris and cauda equina are showing normal MR morphology and signal intensity pattern. No obvious intramedullary or intra-dural lesion is seen. Spinal canal is adequately spacious. No evidence of primary canal stenosis.

Facet joints and ligamentum flavum are normal.

Pre and para vertebral soft tissues are normal.

Screening of rest of the spine was performed, which reveals ill-defined areas of T2 hyperintensities at anterior aspect of C5 & C6 vertebrae (? Romanus lesions).

Incidental note is made of mild synovial effusion in both hip joints. (Adv: Arthritis profile)

IMPRESSION:

- **MR images reveal small posterocentral disc herniations at L4-5 & L5-S1 levels.**

Please correlate clinically

Dr. Kallash Singh, M. D.
Reg. No.: 49634

Dr. Rohit Gumanl, M.D.
Reg. No.: 81861

Dr. Uday S. Singh MD. (SGPGIMS)
Reg. No.: 64785

Disclaimer : Impression is merely a professional opinion & not a diagnosis. It should be correlated clinically with other imaging and pathological tests. In case of any clinico-radiological discrepancy, second opinion should be taken before initiating the treatment. Patient's identification is not established, thus in no way whatsoever this report can be utilised for medico-legal purposes. Please intimate us for any typing mistakes and send the reports for correction within three days.

Timing : Mon. to Sat. : 9:00 A.M. to 7:00 P.M.

Sunday : 9:00 A.M. to 2:00 P.M.

ADVA...
12/2000, M. 24V
STUDY 1
12/2004
23:57 AM
01 MA 1/1

Advantage Diagnostic Centre
Spectra
MR E 11 W 10 C 1
HFS

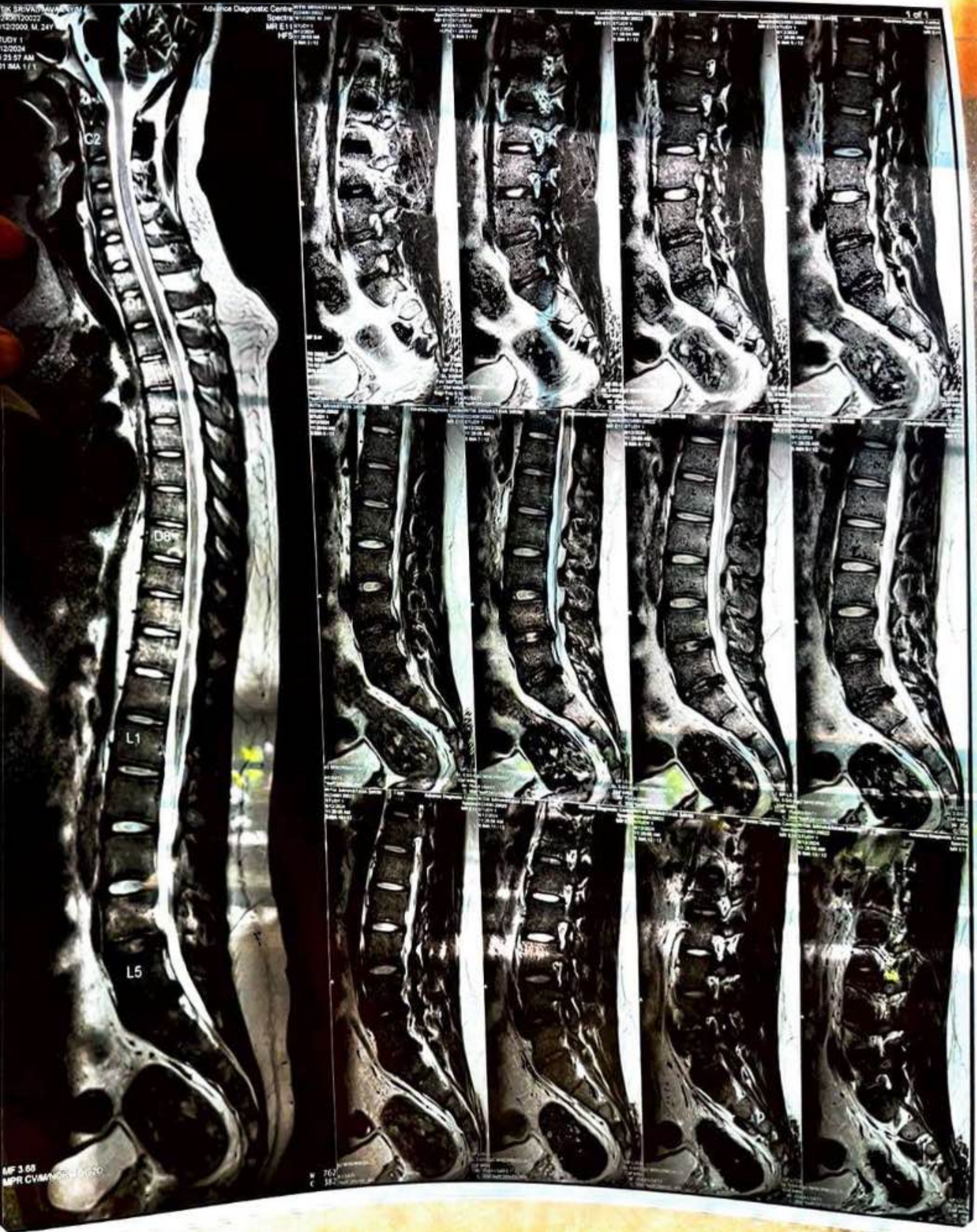

MF 3 63
MPR CVMMOR11650

W 762
C 342



DATE: 14 / JUNE / 2024

UHID: MILL0000494942

NAME: Mr. Ritik Shrivastava

AGE: 22/M

TEMP:


SPO2:

BP:

PR:

WT: 82.4 kg

Assessed.
Case to be
shown to
Dr. Apoorv,
Spine Surgeon.



From The Desk of

Col (Dr) Narinder Kumar

MS (Orthopaedics), Fellowship - Joint Replacement Surgery

Senior Consultant - Orthopaedics & Joint Replacement Surgery

Former Professor, Orthopaedics, Command Hospital, Lucknow

Former Professor, Orthopaedics, AFMC, Pune



14/6/2024

Mr. Ritesh Srivastava.

h94942

No low back pain.

Ⓛ leg pains

Come in history

↑ on study (w/ly)

Q/R - L5/S1 (L) |

- ~~L4/L5~~ (L).

MS - L5/S1 disc hernia

Re - L5 Endometriosis Discetomy

Re. T. Etienne ml 1st & 5 days.
T. Dyle L 12x x 5 days

he who ready for surgery/med.




11/06/2024



Mr. Nitik Srivastava

clo - Lambago & radiculitis

P/H - Cervical pain 5 year before

Rx -

My. Diclo 3rd 1 part

Tab. Paracetamol 1 000 0 600

Tab. Nervenee 1 600

Tab. Ultracet - P 1 600

X 3 days

Adv
MSE 1/12/24

Doctors :-

- ★ Dr. A.K. Misra
Ortho. Surgeon
- ★ Dr. P.K. Shukla
M.D. (Medicine)
- ★ Dr. Rajesh Arora
M. Ch. (Uro, Surgeon)
- ★ Dr. Neeru Mittal
M.S. (Gynae.)
- ★ Dr. Manish Srivastava
M.S. (Gen. Surgeon)
- ★ Dr. Piyush Srivastava
M.D. (T.B. Chest)
- ★ Dr. Sanjay Tripathi
D.M. (Pedla.)
- ★ Dr. Alok Verma
M. Ch. (Neuro)
- ★ Dr. D.B. Singh
(E.N.T.)
- ★ Dr. Madan Misra
M.D.S. (Maxillofacial Surgeon)
- ★ Dr. Sonal Shukla
B.D.S.
- ★ Dr. Deepak Misra
B.P.T.D.P.T. (Physiotherapy)

24 Hrs. Emergency
Well Equipped HDU
Not for Medicolegal Purposes

VALID FOR 5 DAYS,
O.P.D. Timing :
Morning : 10 am to 2 pm
Evening : 6 pm to 9 pm
(Sunday Evening Closed)
Emergency 24 hours



Scope Hospital

Dr. A. K. MISRA

ORTHOPAEDIC SURGEON
GOLD MEDALIST K.G.M.U., LUCKNOW

18.06.2024

Mr. Bhik Somasaini

24yrs/m

WBP's Radiculopathy

Chronic PIVD L5/S1 E Radiculopathy

Orthopaedic:-

- Polytrauma
- Arthroplasty (Joint Replacement)
- Arthroscopy (Sports Injuries)
- Spine Surgery
- Ilizarov Surgery

Other Specialities :-

- ❖ Critical Care Division
 - ICU
 - HDU
 - Ventilator
- ❖ Dialysis
- ❖ Physician & Cardiology
- ❖ Dentistry
- ❖ Dental Implantology
- ❖ Crown & Bridge
- ❖ Maxillofacial
- ❖ Dental X-Ray (Digital)
- ❖ Neuro Surgery
- ❖ Uro Surgery
- ❖ Gynaecology
- ❖ Pediatrics
- ❖ General Surgery
- ❖ Plastic Surgery
- ❖ Physiotherapy Unit
- ❖ E.N.T. Surgery
- ❖ Ophthalmology
- ❖ Digital X-Ray
- ❖ Emergency Services Available
- 24 Hrs. Full Pathology
- Well Equipped HDU

R
- Precautions $\left\{ \begin{array}{l} \text{Avoid forward bending -} \\ \text{Avoid wt. lifting -} \end{array} \right.$

- Hot saline fomentation

- Dressing locally

✓ P/T \rightarrow $\left. \begin{array}{l} \text{SOD} \\ \text{IFT} \\ \text{UIS} \end{array} \right\} \text{10 days Intermittent lumbar traction}$

L-Scorset Application

✓ T. Medrol 8mg 1 BD

→ T. Mycmax 1 BD

- T. Tobacin 90 - NR 1 BD

- T. Rutojac 1 BD

- T. Paroell D&R 1505 PC.

→ X 5 days

Amey

VALID FOR 5 DAYS,

O.P.D. Timing :

Morning : 10 am to 2 pm

Evening : 5 pm to 7 pm

(Sunday Closed)

EMERGENCY 24 HOURS

Web : www.scopehospital.in

Not For Medicolegal Purpose

Sec.-10A/9, Vrindavan Yojna, Behind Police Chowki, Shaheed Path, Telibagh, Lucknow,

Mob. : 8874411333, 7705908424, email : dranuragmisra@gmail.com



SCOPE HOSPITAL

10A/9, Vrindavan Yojna, Near Lucknow Public School, Shaheed Path, Teibagh, Lucknow
Ph: 05222972727, Email: dranuragmisra@gmail.com, Website: scopehospital.in

OPD BILL SLIP

| | | | | | |
|---------|----------------------|---------|------------------|--------------|---------------|
| CRNO | 13188 | OPID | OP.202406180019 | Bill No | OPB/2425/4604 |
| Date | 25 Jun 2024 19:55:40 | Name | RITIK SRIVASTAVA | | |
| Age-Sex | 24 Y[Male] | Contact | 9410024290 | Patient Type | General |
| REC NO | 42240 | Doctor | DR DEEPAK MISHRA | | |

| S no | Service/Investigation Name | Qty | Amount | Net Amount |
|------|-------------------------------------|-----|--------|------------|
| 1 | PHYSIOTHERAPY OPD - Disc Herniation | 1 | 200.00 | 200.00 |

Actual Bill Amount Rs 200.00

Net Amount Rs 200.00

Pay Mode: Cheque/DD

Amount in Words: Rupees Two Hundred Only

Pre-Authenticated By

For SCOPE HOSPITAL

Generated By: VYAKHYA

Vyakhya
Authorised Signatory

Remarks



SCOPE HOSPITAL

10A/9, Vrindavan Yojna, Near Lucknow Public School, Shaheed Path, Teibagh, Lucknow
Ph: 05222972727, Email: dranuragmisra@gmail.com, Website: scopehospital.in

OPD BILL SLIP

| | | | | | |
|---------|----------------------|---------|------------------|--------------|---------------|
| CRNO | 13188 | OPID | OP.202406180019 | Bill No | OPB/2425/4211 |
| Date | 18 Jun 2024 20:06:01 | Name | RITIK SRIVASTAVA | | |
| Age-Sex | 24 Y[Male] | Contact | 9410024290 | Patient Type | General |
| REC NO | 41847 | Doctor | Dr A K Misra | | |

| S no | Service/Investigation Name | Qty | Amount | Net Amount |
|------|-------------------------------------|-----|--------|------------|
| 1 | PHYSIOTHERAPY OPD - Disc Herniation | 1 | 200.00 | 200.00 |

Actual Bill Amount Rs 200.00

Net Amount Rs 200.00

Pay Mode: Cash

Amount in Words: Rupees Two Hundred Only

Pre-Authenticated By

For SCOPE HOSPITAL

Generated By: VYAKHYA

Vyakhya
Authorised Signatory

Remarks



SCOPE HOSPITAL

10A/9, Vrindavan Yojna, Near Lucknow Public School, Shaheed Path, Teibagh, Lucknow
Ph: 05222972727, Email: dranuragnisra@gmail.com, Website: scopehospital.in

OPD BILL SLIP

| | | | | | |
|---------|----------------------|---------|------------------|--------------|---------------|
| CRNO | 13188 | OPID | OP 202406180019 | Bill No | OPB/2425/4381 |
| Date | 21 Jun 2024 19:41:07 | Name | RITIK SRIVASTAVA | | |
| Age-Sex | 24 Y [Male] | Contact | 9410024290 | Patient Type | General |
| REC NO | 42017 | Doctor | DR DEEPAK MISHRA | | |

| S no | Service/Investigation Name | Qty | Amount | Net Amount |
|------|------------------------------------|-----|--------|------------|
| 1 | PHYSIOTHERAPY OPD - Disc formation | 1 | 200.00 | 200.00 |

Actual Bill Amount Rs 200.00

Net Amount Rs 200.00

Pay Mode: Cash

Amount in Words: Rupees Two Hundred Only

Pre-Authenticated By

For SCOPE HOSPITAL

For SCOPE HOSPITAL

Generated By: VYAKHYA

Authorised Signatory

Remarks:



SCOPE HOSPITAL

10A/9, Vrindavan Yojna, Near Lucknow Public School, Shaheed Path, Teibagh, Lucknow
Ph: 05222972727, Email: dranuragnisra@gmail.com, Website: scopehospital.in

OPD BILL SLIP

| | | | | | |
|---------|----------------------|---------|------------------|--------------|---------------|
| CRNO | 13188 | OPID | OP 202406180019 | Bill No | OPB/2425/4540 |
| Date | 24 Jun 2024 20:10:55 | Name | RITIK SRIVASTAVA | | |
| Age-Sex | 24 Y [Male] | Contact | 9410024290 | Patient Type | General |
| REC NO | 42176 | Doctor | DR DEEPAK MISHRA | | |

| S no | Service/Investigation Name | Qty | Amount | Net Amount |
|------|------------------------------------|-----|--------|------------|
| 1 | PHYSIOTHERAPY OPD - Disc formation | 1 | 200.00 | 200.00 |

Actual Bill Amount Rs 200.00

Net Amount Rs 200.00

Pay Mode: Cheque/DD

Amount in Words: Rupees Two Hundred Only

Pre-Authenticated By

For SCOPE HOSPITAL

For SCOPE HOSPITAL

Generated By: VYAKHYA

Authorised Signatory

Remarks:



SCOPE HOSPITAL

10A/9, Vrindavan Yojna, Near Lucknow Public School, Shaheed Path, Tolibagh, Lucknow
Ph. 05222972727, Email. dranuragmisra@gmail.com, Website: scopehospital.in

OPD BILL SLIP

| | | | | | |
|----------------|----------------------|----------------|-----------------------|---------------------|-----------------|
| CRNO | 13188 | OPID | : OP 202406180019 | Bill No | : OPB/2425/5173 |
| Date | 06 Jul 2024 19 59 10 | Name | : RITIK SRIVASTAVA | | |
| Age-Sex | 24 Y [Male] | Contact | : 9410024290 | Patient Type | : General |
| REC NO | 43808 | Doctor | : Dr A K Misra | | |

| S.no | Service/Investigation Name | Qty | Amount | Net Amount |
|------|-----------------------------------|-----|--------|------------|
| 1 | PHYSIOTHERAPY OPD - Disc fixation | 1 | 200.00 | 200.00 |

Actual Bill Amount Rs 200.00

Net Amount Rs 200.00

Pay Mode Cash

Amount in Words Rupees Two Hundred Only

Pre-Authenticated By

For SCOPE HOSPITAL

For SCOPE HOSPITAL

Generated By: VYAKHYA


Authorised Signatory

Remarks :