

From,

Dr. Anil Kumar Singh-II,
Additional District and Sessions Judge,
Court No. 6, Farrukhabad.

To,

The Registrar General,
Hon'ble High Court of Judicature at Allahabad.

Through,

The District Judge,
Farrukhabad.

Subject:- **Regarding premature transfer from District Court
Farrukhabad**

Respected Sir,

With humble submission, I have to submit:-

1. That I am posted as Additional District and Sessions Judge, Farrukhabad.
2. That my father Shri Nar Singh Pal Singh has died on 29.04.2021 due to Covid- 19 pandemic.
3. That my mother, age about 80 years is chronic patient of blood sugar, blood pressure and cardiac disease. (Medical prescriptions are attached herewith)
4. That my mother is under treatment for cardiac disease of mild and apical IVS, mild and apical anterior wall, basal and mild anterior septum are hypokinetic, at Aligarh and the doctor has advised for routine checkup every week. (Medical report is enclosed herewith)
5. That my mother is presently residing alone at my parental home in Aligarh and she does not want to come to Farrukhabad due to her health issues and her emotional issues related to my parental home.
6. That there is no one at my parental home to take care of her regarding get done her routine medical checkups and follow up treatments.
7. That the distance of Aligarh from District Court, Farrukhabad is so much that I cannot reach timely at my parental home during any emergency regarding my mother's health.

8. That I have to go to my parental home every week to get medical checkup of my mother which is not possible to do so from Farrukhabad.
9. That due to my mother's ill health, I must be posted in periphery of Aligarh district as I am the only person to take care of my mother.

I, therefore, request and humbly pray your goodself to kindly place my representation before the Hon'ble Court for kind perusal and sympathetic consideration for my premature transfer to a place in periphery of Aligarh District, so I can get done routine medical check up and follow up treatments of my elderly mother at Aligarh.

With Regards

Date: 31.07.2024

Yours faithfully

Anil Kumar Singh 31.07.2024
(Dr. Anil Kumar Singh-II)
Additional District and Sessions Judge,
Court No.6, Farrukhabad
JO Code No. UP1535

कार्यालय जनपद न्यायाधीश
पत्रांक-1985/J.....दिनांक-31.07.2024

अग्रसारित
Vinay Kumar
जनपद न्यायाधीश
फर्रुखाबाद

Dr. Anshui Gupta

M.B.B.S., M.D. (MEDICINE)

Formerly At:
Escorts Heart Institute, New Delhi
Max Hospital, New Delhi
Safdarjang Hospital, New Delhi

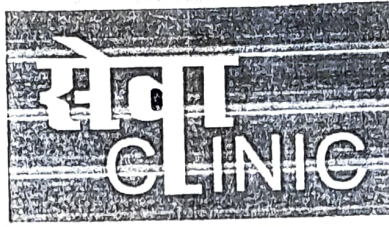

Kaveri Apartments,
Opp. Minakshi Cinema
Ramghat Road, Aligarh-202001

For Appointment
Ph.: 7520455328

Mrs Gyanwati Devi, Boyin

Date: 7/4/2021

B.P. - 145/95

SpO2 - 98

Pul - 108

B.S. - 275

Rx

Tab - Tenalgyn - M 500 mg

OD ABF

Gp - Ralston RD

OD ABF

Tab - Olkern 20mg

OD ABF

Gp - Nurup OD

OD RTA

1
X 1 month

Blood Test

Hb, HAc

Complete Health checkup.

Follow Diet

Self checked
Dr. Anshui Singh
31.07.2024

Dr. Anshul Gupta

M.B.B.S., M.D. (MEDICINE)

Formerly At :
Escorts Heart Institute, New Delhi
Max Hospital, New Delhi
Safdarjang Hospital, New Delhi



Kaveri Apartments,
Opp. Minakshi Cinema
Ramghat Road, Aligarh-202001

For Appointment
Ph.: 7520455328

Mrs Gyanwati Devi P. Boyin

Date: 2/6/2021

B.P - 138/88

Sb2 - 98

Pul - 98

Adh -

Cap - Pantocid DTR

OD ABP2.

Tab - Olkem 20 mg

OD ABP2

Cap - Wellwomen

OD ABP2 ~~ATP~~

Tab - Peniclyn M 500

OD ABP2

1
2 months

* follow Diet.

* LFT, RFT

Self observed
Anil Kumar Singh

31.07.2024

Dr. Anshul Gupta
M.B.B.S., M.D. (MEDICINE)

Formerly At
Escorts Heart Institute, New Delhi
Max Hospital, New Delhi
Safdarjang Hospital, New Delhi



Kaveri Apartments,
Opp. Minakshi Cinema
Ramghat Road, Aligarh-202001
For Appointment
Ph.: 7520455328

Mrs Gyanwati Devi

Date: 2/8/2024

R.P. - 149/105

SPO₂ - 99
HR - 108

BS - 295

Adv.

Tob - Olmy 20 mg

Tob - Tenglym M 500

Cap - Pantocid DTR

Cap - Alurup OD

Syp - Coemafin Plus
1

OD TBIF

OD MBF

OD MBF

OD AD VTA

2 tabs HS

2 months

(b)

Self collected
Anil Kumar Singh
31.07.2024

मिलन का समय - प्रातः 11 से दोपहर 03 बजे तक
सायं 07 से रात्रि 09 बजे तक

(Not Valid for Medicolegal Cases)
(केवल 3 दिनों के लिये मान्य)

(रविवार अवकाश)

Dr. Anshul Gupta

M.B.B.S., M.D. (MEDICINE)

Formerly At

Escorts Heart Institute, New Delhi

Max Hospital, New Delhi

Safdarjang Hospital, New Delhi



Kaveri Apartments,
Opp. Minakshi Cinema
Ramghat Road, Aligarh-202001

For Appointment
Ph.: 7520455328

Mrs. Gyanwanti Devi F-Boys

Date 29/10/2021

F-155/104
B-9C
C-9B
S-250

Adv.

Tab - Tenglym 1500mg

OD BDF

Tab - Olmy 20

OD BDF

Cap - Pantobid DSR

OD BDF (10)

Cap - Nexup OD

OD रात

Tab - Meva-C

OD रात

)
X 1 month

Tab - Coftis - 0

BD (5)

Tab - Nebelmg

BD (5)

Tab - Hom - 500

OD (5)

)
X 5 day

Self started
Dr. Kumar Singh
31.07.2024

Dr. Anshul Gupta

M.B.B.S., M.D. (MEDICINE)

Formerly At:
Escorts Heart Institute, New Delhi
Max Hospital, New Delhi
Safdarjang Hospital, New Delhi



Kaveri Apartments,
Opp. Minakshi Cinema
Ramghat Road, Aligarh-202001

For Appointment
Ph.: 7520455328

Mrs Gyanwati Devi 80/12

Date: 3/12/21

B.P - 142/98

SpO2 - 96

Pul - 61

BS - 315

Adv :-

Tab - Amlog MV1

OD BBF

Tab - Teluglyn M500

OD AD

Tab - Olkern A20

BBF

Tab - Pantocid 40

BBF

Cef - Nemsup OD

OD 115

2 months

* Follow Diet as Advice.

Blood Test

Complete Health checkup.

Self treated
Dr. Kumar Singh
31.07.2021

Dr. Anshul Gupta

M.B.B.S., M.D. (MEDICINE)

Formerly At:

Escorts Heart Institute, New Delhi

Max Hospital, New Delhi

Safdarjang Hospital, New Delhi



Kaveri Apartments,
Opp. Minakshi Cinema
Ramghat Road, Aligarh-202001

For Appointment

Ph.: 7520455328

Mrs. Gyanwati Devi 80/R

Date: 28/01/2022

BP - 118/80

PO2 - 92

Pul - 90

BS - 260

Adm:

Tob - Olkem A20

OD PRP

Tob - Amyl MV,

OD PRP

Tob - Teglym M500

OD PRP

Cap - Supranerve

OD AD

Tob - Pantocid DR

OD PRP

(10)

1
X 1 month

Pr

Self started
Dr. Anshul Gupta

31.07.2023

मिलने का समय - प्रातः 11 से दोपहर 03 बजे तक
सायं 07 से रात्रि 09 बजे तक

(Not Valid for Medicolegal Cases)

(रविवार अवकाश)

(केवल 3 दिनों के लिये मान्य)

Dr. Anshul Gupta

M.B.B.S., M.D. (MEDICINE)

Formerly At

Escorts Heart Institute, New Delhi

Max Hospital, New Delhi

Safdarjang Hospital, New Delhi



Kaveri Apartments,
Opp. Minakshi Cinema,
Ramghat Road, Aligarh-202001

For Appointment
Ph.: 7520455328

Mrs. Gyanwati Devi Boya

Date... 25/03/2022

B.P - 138/98

SPO2 - 98

Pul - 102

BS - 280

Adm :-

Tab - Amyl MV,

Tab - Telystin MS20

Cap - Pantocid DSR

Tab - Olanzapin

Cap - Suprasine

OD BBR

OD HS

OD BBR

OD BBR

OD AD

1
2 months

(Signature)

Self attested

Sind Kumar Singh

31.07.2024

Dr. Anshul Gupta

M.B.B.S., M.D. (MEDICINE)

Formerly At:

Escorts Heart Institute, New Delhi

Max Hospital, New Delhi

Safdarjang Hospital, New Delhi



Kaven Apartments,
Opp. Minakshi Cinema
Ramghat Road, Aligarh-202001

For Appointment
Ph.: 7520455328

80 years / F

MR. Gayenwanti Devi

Date 28/05/2022

B.P. = 150/96

SR₂ = 99

P.R. = 96

Sugar = 274

Adv :-

Tab - Zongl MV,

Tab - Terglym M 500

Tab - Oflox A 20

Cap - Pantocid DOR

Cap - Nurocap OD

↓

OD BBF

OD AD

OD DOR

OD ADP (15)

OD ADP

2 months

(Signature)

Self attested
Dr. Anshul Singh

31.07.2024

मिलने का समय - प्रातः 11 से दोपहर 03 बजे तक
सायं 07 से रात्रि 09 बजे तक

(Not Valid for Medicolegal Cases)
(केवल 3 दिनों के लिये मान्य)

(रविवार अवकाश)

Dr. Anshul Gupta

M.B.B.S., M.D. (MEDICINE)

Formerly At

Escorts Heart Institute, New Delhi

Max Hospital, New Delhi

Safdarjang Hospital, New Delhi



Kaveri Apartments,
Opp. Minakshi Cinema
Ramghat Road, Aligarh-202001

For Appointment
Ph.: 7520455328

B.P. = 140/86

RR2 = 96

P.R. = 87

Sugar = 260

MRS. Gyanwati Devi F/80ys

Date: 25/07/2022

Adm.

Tab - Zonyl MV,

OD BBF

Tab - Peniclym M 500

OD AD

Cap - Paracetol BBF

OD BBF

Tab - Ollkem A 20

OD BBF

Tab - Gabapex CRJ

OD BBF

1
Go Dup

Self attested

Anil Kumar Singh

31.07.2022

Dr. Anshul Gupta

M.B.B.S., M.D. (MEDICINE)

Formerly At:

Escorts Heart Institute, New Delhi

Max Hospital, New Delhi

Safdarjang Hospital, New Delhi



Kaveri Apartments,
Opp. Minakshi Cinema
Ramghat Road, Aligarh-202001

For Appointment
Ph.: 7520455328

B.P = 160/87

S.P. = 95

P.R = 88

Sugar = 275

MRS. Hyawati Devi

Date: 28/09/2022

Adh:

Tab - Amulya MV₂

Tab - Tenglym M500

Tab - Ollam A20

Cap - Pantocid 300

Cap - Meruup 01

OD BBP

OD AD

OD ABP

OD ABP

OD AL

↓
2 months

(M)

Self attested

Anil Kumar Singh

31.07.2024

Dr. Anshul Gupta

M.B.B.S., M.D. (MEDICINE)

Formerly At:

Escorts Heart Institute, New Delhi

Max Hospital, New Delhi

Safdarjang Hospital, New Delhi



Kaveri Apartments,
Opp. Minakshi Cinema
Ramghat Road, Aligarh-202001

For Appointment
Ph.: 7520455328

B.P = 166/90

MRS. Gyanwati Devi

Date: 2/12/2022

SBP = 98

PR = 87

Sugar = 265

Adm:

Tab - Amaryl MU₂

OD BBR

Tab - Fenglyn M500

OD AD

Cap - Pantocid DOR

OD BBR (15)

Cap - Neomyp OD

OD NS

Tab - Olkain A 20

OD DOR

1

2 weeks

Tab - Ceflex - O

BD

Tab - Nobel MD

BD

Tab - Homu 500

BD

3 days

Self attested
Dr. Anshul Gupta
31.07.2024

Dr. Anshul Gupta

M.B.B.S., M.D. (MEDICINE)

Formerly At :

Escorts Heart Institute, New Delhi

Max Hospital, New Delhi

Safdarjang Hospital, New Delhi



Kaveri Apartments,
Opp. Minakshi Cinema
Ramghat Road, Aligarh-202001

For Appointment

Ph.: 7520455328

Mrs. Gyanwali Devi Jyoti

Date: 4/2/2023

B.P - 156/95

Sr - 96

Pul - 98

BS - 220

Adv:

Tab - Amuly MV2

Tab - Nerglym 500

Tab - Oflem A 20

Cap - Pantocend 200

Cap - Nurove Up OD

OD PRR
रविवार परामर्श

OD AD रित

OD AMR (9) am

OD AMR (15)

OD रित

Immunar

(Signature)

Blood Test

Complete Healthcheck up.
Super-F At Lab Pakk.

Self attested

Dr. Anshul Singh

31.07.2024

Dr. Anshul Gupta

M.B.B.S., M.D. (MEDICINE)

Formerly At:

Escorts Heart Institute, New Delhi
Max Hospital, New Delhi
Safdarjang Hospital, New Delhi



Kaveri Apartments.
Opp. Minakshi Cinema
Ramghat Road, Aligarh-202001

For Appointment
Ph.: 7520455328

Mrs. Gyanwati Devi Female - 80ys

Date: 6/4/2023

BP - 135/98

Sr - 92

HR - 96

ES - 260

Advi:

Tab - Amulya MN₂

Tab - Tenalyn M500

Cp - Olkex 20mg

Cp - Pantocid DR

Cp - Nurve Up 012

OD BBF रक्तचाप

OD AD रक्त

OD MBF (3) Am

OD AD (15) Day

OD AD रक्त

2 months

(Signature)

Self started

and under high

31.07.2024

Dr. Anshul Gupta

INTERVENTIONAL CARDIOLOGIST
M.B.B.S.
MD (MEDICINE)
DM (CARDIOLOGY)

Formerly At
Escorts Heart Institute, New Delhi
Max Hospital, New Delhi
Sardarjag Hospital, New Delhi
Chiranjeev Hospital, Kolkata

Dr. ANSHUL'S YPG HEART CLINIC

HIG-15, Avantiika Phase II, ADA Colony, Ramohat Road, Anand

29-6-2024



AMC

Pulse 92
BP 160/92
Resp. Rate
Temp.
Spo2 95
Height
Weight
Blood Sugar 147

FACILITIES :

ECG-Electrocardiography

2D Echocardiography

Color Doppler

TMT

Holter Monitoring

Angiography

Angioplasty-PTCA

Permanent Pacemaker

WVIR, DDDR

ICD

CRT

17th June 2024

AP
 1) MORA - AS? 90/20 4) (M)
 2) DCM 70 5) (U)
 3) PAVM 50 6) 181
 4) TELMS in YPG - 8mm
 5) TOTAL mv2 REF
 6) DROGUA 5ml 10/10
 7) ANGIO 43 8)
 8) ANGIO 45 9) (M)
 9) XHP

12 92
 SCV 0.5
 12 12 150

For Appointment Ph.: 7520455328

वित्त से राशि प्राप्त 11-05-2024

(Not Valid for Medical Insurance)
 (अवैध है) (अवैध है)

संसाधन

(Not Valid for Medical Insurance)
 (अवैध है) (अवैध है)

Dr. Anshul Gupta

INTERVENTIONAL CARDIOLOGIST
M.B.B.S.
MD (MEDICINE)
DM (CARDIOLOGY)

Formerly At:
Esdora Heart Institute, New Delhi
Max Hospital, New Delhi
Babington Hospital, New Delhi
Chiranjeev Hospital, Kolkata

Dr. ANSHUL'S YPG HEART CLINIC

HIG-15, Avantis Phase II, ADA Colony, Ranigal Road, Aligarh



AYHC

REC NO.: 0009218
 UNID NO.: AYHC2850
 NAME: Mrs. GYANWATI DEVI
 HUSBAND NAME:
 ADDRESS:
 Doctor Name: Dr. ANSHUL GUPTA

DATE: 29-J-2024
 OPD NO.: 28
 AGE: 70 Female
 Mob. NO.: 0
 VALIDITY DATE: 31-J-2024

Pulse 100bpm
 BP 172/102
 Resp. Rate
 Temp.
 SpO2 98%
 Height
 Weight
 Blood Sugar 212

Mrs. Gyanwati Devi

HP

→ ANJALI - GUD AT/20/2005
 → TEL PRAWAL - SHYOD (H)
 → PRAWAL - SHYOD (H)

[→ 2022 M2 YR08
 → PRAWAL - SM 10/10/2005 (H)

→ PRAWAL - SHYOD (H)
 → PRAWAL - SHYOD (H)

Handwritten signature

FACILITIES :

- ECG-Electrocardiography
- 2D Echocardiography
- Color Doppler
- TMT
- Hotter Monitoring
- Angiography
- Angioplasty-PTCA
- Permanent Pacemaker
- VVIR, DDDR
- ICD
- CRT

10.50
 50/120

Self attached

Dr. Anshul Gupta
 31.0

For Appointment Ph.: 7520455328

10mm/mV

10mm/mV

10mm/mV

I

aVR

V1

II

aVL

V2

III

aVF

V3

II

25mm/s ADS AC50 EMG25 2024-06-20 11:20:23

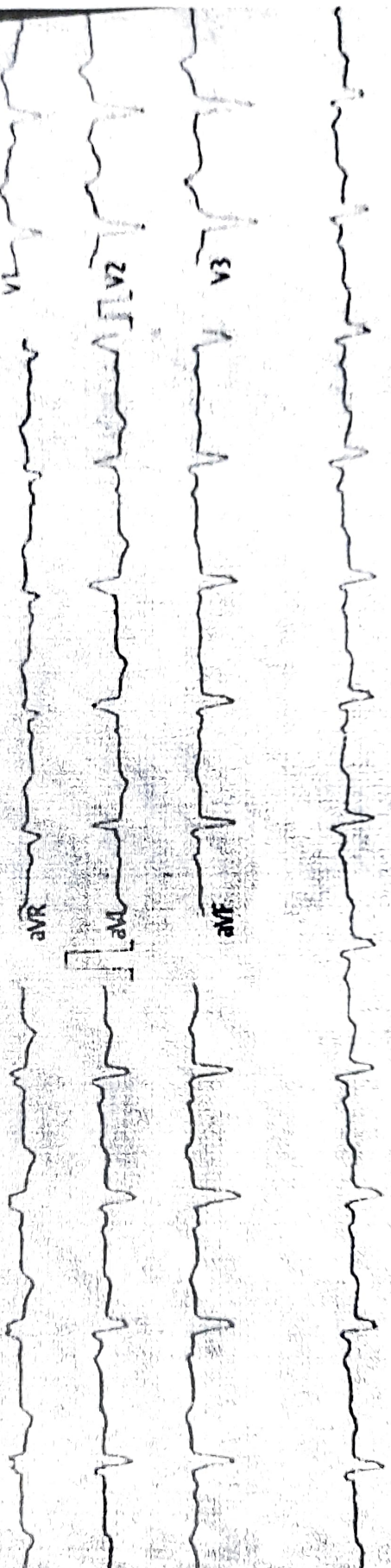

Dr. Anshul Gupta

INTERVENTIONAL CARDIOLOGIST
 MBBS
 MD (MEDICINE)
 DM (CARDIOLOGY)

Formerly At
 Escorts Heart Institute, New Delhi
 Max Hospital, New Delhi
 Saket Hospital, New Delhi
 Chitranjan Hospital, Kolkata

Dr. ANSHUL'S YPG HEART CLINIC

HIG-15, Avantika Phase-II, ADA Colony, Ringhal Road, Aligarh



Patient Name:	MRS GYARWATI DEVI	DATE: 29.06.2024
REF BY:	DR BUSHMI SINGH, MD	
INVESTIGATION:	ECHOCARDIOGRAPHY WITH COLOUR DOPPLER	

MEASUREMENTS:

Aortic root diameter (2.0-3.7 cm)	3.0cm
Aortic valve opening (1.5-2.6 cm)	2.2cm
Right ventricular dimension (0.7-3.4 cm <1.4 cm/M ²)	2.4cm
Right ventricular thickness (0.3 cm - 0.9)	0.6cm
Left atrial dimension (1.9 - 4.0)	3.2cm
Left ventricular ED dimension (3.7-5.6 cm)	4.6cm
Left ventricular ES dimension (2.2 - 4.0 cm)	2.5cm
Inter ventricular septal thickness ED = 1.0cm	ES = 1.3cm
Left vent PW thickness ED = 1.0cm	ES = 1.5cm

INDICES OF LEFT VENTRICLE FUNCTION

LV Ejection Fraction ———— 44%

2D imaging in PLAX SAX and apical views revealed normal sized LA and LV. Mid and Apical IVS, Mid and Apical Anterior wall, Basal and Mid Anterior Septum are Hypokinetic seen. LVEF is 44%. Mitral valve opening is normal. No evidence of mitral valve prolapse is seen. Aortic valve has three cusps and its opening is not restricted. Tricuspid valve leaflets move normally. Pulmonary valve is normal. Interatrial and Interventricular septa are intact. No intracardiac mass or thrombus is seen. No pericardial pathology is observed.

LV WALL MOTION

Mid and Apical IVS, Mid and Apical Anterior wall, Basal and Mid Anterior Septum are Hypokinetic seen.

DOPPLER

MV (e/a)	68/133	cm/sec
Ao V	165	cm/sec
TV	45	cm/sec
PV	114	cm/sec

COLOUR FLOW

Mild MR, Mild TR (PASP=36mmHg). Aortic valve cusps are sclerosed seen. Mild AR PHT 524ms

FINAL DIAGNOSIS

- Mid and Apical IVS, Mid and Apical Anterior wall, Basal and Mid Anterior Septum are Hypokinetic seen.
- LVEF ———— 44%
- Normal chamber dimension seen.
- Mild MR, Mild TR (PASP=36mmHg). Aortic valve cusps are sclerosed seen. Mild AR PHT 524ms
- Grade I diastolic dysfunction seen.
- No intracardiac clot/ vegetation or pericardial effusion.

CONCLUSION: CAD WITH INVOLVEMENT OF LAD

DR. ANSHUL GUPTA
 MBBS, MD (MEDICINE)
 DM (CARDIOLOGY)
 Senior Interventional Cardiologist

Self Attested
Anil Kumar Singh
 31-07-2024

For Appointment Ph.: 7520456321