



Critical Care

Name: Mrs. Pushpa Pandey

Gender: F

Doctor: DrDilip D./DrSandeep M/DrVipul

UHID: ML10272145

DOB: 15 Aug 1955
(68 years)

Date: 22 Mar 2024

Department of Radiology -

MOB XRAY CHEST

Radiology Report
ML10272145

X-RAY CHEST (AP VIEW) {22.03.2024}

FINDINGS:

Chest leads artefacts are noted.
Bronchovascular markings are prominent in both lung fields.
Both CP angles are blunted ----- ? Pleural effusion/thickening.
Apparent cardiomegaly is noted (Adv: 2D echo correlation).
No evidence of mediastinal shift is seen.
Rest of the lung fields are clear.
Both domes of diaphragm are normal.

Please correlate clinically

Dr. Sunil Kumar
MBBS, MD
Director, Radiology & Imaging

Authorized by:

Dr Sunil Kumar

Director

Authorized On: 22 Mar 2024 13:20, Ordered On: 22 Mar 2024 00:39

Note: Hospital policy mandates the films records to be maintained for the period of 3 months only. Kindly collect the films before this period.

Page No. 1 of 1

Printed By Pankaj Singh (01000621) on 24 Mar 2024 03:43 AM

Regd. Office: Medanta Holdings Private Limited, E-18 Defence colony, New Delhi, 110024, India.

Tel: +91 11 4411 4411

Fax: +91 11 2433 1433

Email: info@medanta.org

www.medanta.org

Password to access via QR code: 348000

Emergency: 1068

CIN: U74140DL2013PTC250579



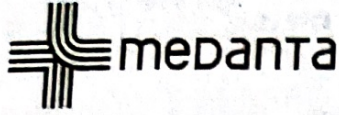

Critical Care

Name: Mrs. Pushpa Pandey

Gender: F

Doctor: DrDillip D./DrSandeep M/DrVipul

UHID: ML10272145

DOB: 15 Aug 1955
(68 years)

Date: 23 Mar 2024

Department of Radiology -

MOB XRAY CHEST

Radiology Report

ML10272145

X-RAY CHEST (AP VIEW) (23.03.2024)

FINDINGS:

Chest leads artefacts are noted.
Bronchovascular markings are prominent in both lung fields.
Both CP angles are obscured.
Apparent cardiomegaly is noted (Adv: 2D echo correlation).
No evidence of mediastinal shift is seen.
Rest of the lung fields are clear.
Both domes of diaphragm are normal.

Please correlate clinically

Dr. Sunil Kumar
MBBS, MD
Director, Radiology & Imaging

Authorized by:

Dr Sunil Kumar

Director

Authorized On: 23 Mar 2024 12:34, Ordered On: 23 Mar 2024 00:45

Note: Hospital policy mandates the films records to be maintained for the period of 3 months only. Kindly collect the films before this period.

Printed By Pankaj Singh (01000621) on 24 Mar 2024 03:43 AM

Page No. 1 of 1

Regd. Office: Medanta Holdings Private Limited, E-18 Defence colony, New Delhi, 110024, India.

Tel: +91 11 4411 4411

Fax: +91 11 2433 1433

Email: info@medanta.org

www.medanta.org

24X7 hot-line: +91(522)4505050

Password to access via QR code:348000

Emergency: 1068

CIN: U74140DL2013PTC250579

