

Dr. Ashwarya Gupta

M.B.B.S., MS (GYNAE & OBST.)

CONSULTANT GYNAECOLOGIST & OBSTRETIICIAN
ADVANCE GYNAE, LAPAROSCOPIC SURGEON &
INFERTILITY SPECIALIST



NABH Pre-Accreditation QCI Approved An ISO 9001: 2015 Certified

NEW G.T. NURSING HOME

7/223, Gutalya Swaroop Nagar, G.T. Road, Kanpur - 208 002
Contact No.: +91-9621487001, 9451546480, 7704000177
E-mail: info@newgtnursinghome.com website: www.newgtnursinghome.com



02.09.2024

MRS. SNEHA

Date.....



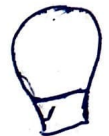

4P0+2
LMP - 24.1.24
EDD - 31.10.24

.....35YR/F.....

7 months 9 days.
31w 3 2ds.

USG - 28/8/24
31w 3 d.
SLURF
Doppler study (D)
Single loop of cord
around neck.

P.R:
B.P: 110/70 mmHg
Temp:
Wt: 29.6 kg
R.B.S:
S.P.O2:

→ Marginal placental
previa
(right posterior)

IA ut 32-3wk
ceph
FNSR and doppler
152 bpm.

Ps }
Pv } ND.

(15) d.

SH - 3.8
PT - 68

Adv
Bed rest.

Self-attested
Sneha

Tb	Eltoxim	100mg	10D →
Tb	Calshine X	10D	→
Cp	Fol 123MP	10D	→
Cp	Alamni M forte	10D	→
Tb	Gestofit SR	300 14s	2TA
Syr	Hepnan	2TSP	BD
GDM	safe sachet	1BD	ē wali
Asg	-9	1BD	ē wali
Cp	tonofecon	SF	10D →
Enema	powder	ē Milk	
Syr	Overzyme	2TSP	BD
Syr	Erict	2.3	ē to 2TA
Syr	Bhangjob	1/m	- 3 weekly

Signature