

**The Registrar General,**  
High Court of Judicature at Allahabad  
High Court, Allahabad.

**Through:** The District Judge, Faizabad,

**Subject: Request for accommodating on any post at Lucknow on account of ailment of parents and change of station in mid-session.**

**Respected Sir,**

With due respect and humility at my command, I wish to bring in your honour kind notice the following facts:-

1. That the applicant has joined the judicial Service as Civil Judge (Junior Division) in the year 2009 and was given posting as Addl. Civil Judge (JD), Gonda where he remained till July,2011 and thereafter was posted at different places in the State of Uttar Pradesh.
2. That vide notification dated 19.4.2018, the applicant was given posting on the post of Addl. Chief Metropolitan Magistrate, Kanpur Nagar where he took charge on 26.4.2018.
3. That within a very short span, the applicant was sent on deputation as Chief Law Officer, U.P.Pollution Control Board, Lucknow where he took charge on 15.5.2018.
4. That here it is important to mention that the applicant opted for Lucknow posting in preference to Kanpur Nagar on account of serious ailment of his parents. The applicant's father, namely, Mr Digvijay Singh was diagnosed retinal detachment and loss vision in the eye, for which he was put to surgery at Prakash Netra Kendra, Gomti Nagar, Lucknow, where he has to go for regular check-up. The mother of the applicant, who was the patient of Sarcodysis

*A*  
16-9-19

(lungs disease) is also under regular follow up. Copies of the Medical prescription of the parents are enclosed and marked as **Annexure-1** for kind perusal.

5. That the applicant further humbly submits that his wife Smt. Shiva Singh is the only child of her parents, who are at the fag end of their life. Therefore, her parents are also residing at the applicant's home and are being looked after by me and my wife. It may be added that mother-in law of the applicant, namely, Smt. Suniti Singh has a renal problem, for which she is under treatment at RML Insitute, Gomti Nagar, Lucknow, while the father-in-law, Shri S.P.Singh, who is a septugenarian, has developed Scoliosis in lumbar spine and has a restricted movement on account of knee replacement, which was done last year. It may be added that replacement of other knee is to be done soon. Copies of the medical prescriptions are collectitvely enclosed and marked as **Annexure-2**.
6. That it is respectfully submitted that after assuming charge in May, 2018 he got her daugther, namely, Baby Vaghisa Singh admitted in one of the prestigious college of Lucknow i.e. La Martiniere College, where she is studying in Class III.
7. That recently vide notification dated 20.8.2019, the applicant has been promoted and reverted to regular line and has been given posting as Additional District & Sessions Judge, (Fast Track Court) Faizabad.
8. That the applicant submits with respect that on account of change in station in mid-session, it would be highly difficult to get the daughter admitted in any reputed college at Faizabad resulting in adverse effect on the studies of the applicant's daughter.
9. That in view of the aforesaid difficult situation on account of serious illness of parents of the applicant and his wife, who is the sole child of her parent together with the fact that the studies of the child would be adversely affected, the applicant humbly prays for his accommodation/posting at any place in District Lucknow otherwise

  
16-9-19

medical treatment of old ailing parents would be adversely affected. As mentioned above, the applicant has to look after not only his ailing parents, but of his wife too.

Wherefore, it is most respectfully prayed to kindly move the Hon'ble Court for sympathetic consideration of my representation and accommodating the applicant at any post in district Lucknow looking to the serious ailment of parents and adverse effect on the studies of the school going daughter.

For this act of kindness, the applicant shall be highly grateful.

Enclosure : as above

Yours faithfully

*Ajayvikram*  
*16.9.19*

**[ Ajay Vikram Singh ]**  
Additional District & Sessions Judge,  
Fast Track Court, Faizabad.

file-1

Medical paper of father



**PRAKASH NETRA KENDR**  
 NH - 2, Vipul Khand - IV, Gomti Nagar, Lucknow  
 Phone - 0522-4242164, 4076369  
 Email - prk\_netra@hotmail.com, Website - www.prknetracare.com  
 Hospital Registration No. : 2792004

|                 |                    |             |             |
|-----------------|--------------------|-------------|-------------|
| Patient ID      | 1826               | Visit Date  | 02/May/2019 |
| Patient Name    | Mr. Digvijay Singh | Age/Sex     | 67 Yrs / M  |
| Patient Address | 701 MAHODIPUR      | Contact No. | 9415195808  |
| Category        | General            | Old MR No.  | 3010031014  |

**Present Complaints**

FOLLOW UP

| Vision  | Distance Vision |            | Near Vision |          | Method Name | IOP Time | Right Eye | Left Eye |
|---------|-----------------|------------|-------------|----------|-------------|----------|-----------|----------|
|         | Right Eye       | Left Eye   | Right Eye   | Left Eye |             |          |           |          |
| Unaided | 6/6p            | PL+PR INAC |             |          | NCT         | 10:29    |           |          |

| Adv. Glasses | Right Eye |       |      |       |     |     | Left Eye |     |      |       |     |     |
|--------------|-----------|-------|------|-------|-----|-----|----------|-----|------|-------|-----|-----|
|              | Sph       | Cyl   | Axis | Prism | V/A | N/V | Sph      | Cyl | Axis | Prism | V/A | N/V |
| Distance     | +0.00     | -0.50 | 90   |       | 6/6 |     | +0.00    |     |      |       |     |     |
| Add          | +2.50     |       |      |       | N6  |     | +2.50    |     |      |       |     |     |

USE OF GLASSES : BIFOCAL

**Examination Details**

| Finding Name | Right Eye | Left Eye |
|--------------|-----------|----------|
| Lens         | PC IOL    | PC IOL   |
| Fundus       | PVD       | PVD      |

**Diagnosis**

PSEUDOPHAKIA in Both Eyes

**Rx**

1. ARA EYE DROP  
one three times in a day in both eyes
2. LPRED EYE DROPS  
one three times in a day in left eye for 7 Days
3. ARA EYE DROP  
one three times in a day in both eyes
4. LPRED EYE DROPS  
one as required in left eye

Next Review : As and when required

16.5.19

Doctor's Signature  
 Dr. Shobhit Chawla  
 M.S. F.M.R.F.



ne- No-1 Medical paper of father.

वर्णन  
वर्णन



**PRESCRIPTION SLIP**

of E very painful on the eye.  
Exytherate pyruale etur abolo.

उप  
Δ: Boils on face.

Chief complaints

वर्णन  
वर्णन

Physical Examination

R. Adsil WTON - 4th 2-3 times/day

Provisional Diagnosis

- Fungal cream - 4th (Max 6ths Eve)

Nutritional Assessment  
(Whenever required)

- Tab Allegra 120. 100 → 4th

Investigation

16.3.19

Preventive Aspects

SAHARA HOSPITAL, Viraj Khand, Gomti Nagar, Lucknow-226010

**24 HOURS HELP DESK FOR EMERGENCY AND TRAUMA CARE CALL: 0522 6780001/2**

दवाओं की विश्वसनीयता हेतु अस्पताल की फार्मसी से ही दवाएं लें।

For OPD Registration and Appointment, Call: 0522 6782159/63  
Telefax: +91 522 6782110, Website: www.saharahospitals.com

सुविधाएं- 24 X 7 फार्मसी, पैथालॉजी एवं रेडियोलॉजी

CONSULTATION IS VALID FOR 7 DAYS, Monday to Saturday- 9 am to 4 pm

# Medical Papers of Father



**Prakash Netra Kendr**  
NH - 2, Vipul Khand - IV, Gomti Nagar, Lucknow  
Phone - 0522-4033000, 4046700, 4076399  
Email : pnk\_netra@hotmail.com, Website: www.pnkeyecare.com  
Hospital Registration No. : 2376/2004

|                 |                    |            |             |
|-----------------|--------------------|------------|-------------|
| Patient ID      | 1826               | Visit Date | 13-May-2017 |
| Patient Name    | Mr. Digvijay Singh | Age/Sex    | 67 yrs / M  |
| Patient Address | 701 MAHODIPUR      | Contact No | 9415185808  |

### Presenting Complaints

REDNESS, SWELLING Since 2 MONTH. HEAVINESS.

| Vision     | Distance Vision |            | Near Vision |          | Method Name | IOP Time | Right Eye | Left Eye |
|------------|-----------------|------------|-------------|----------|-------------|----------|-----------|----------|
|            | Right Eye       | Left Eye   | Right Eye   | Left Eye |             |          |           |          |
| Unaided    |                 | PL+PR INAC |             |          | NCT         | 12:35    | 16        | 4        |
| With Glass | 6/6             |            |             |          |             |          |           |          |

| Adv. Glasses | Right Eye |      |      |       |     | Left Eye |     |      |       |     |
|--------------|-----------|------|------|-------|-----|----------|-----|------|-------|-----|
|              | Sph       | Cyl  | Axis | Prism | V/A | Sph      | Cyl | Axis | Prism | V/A |
| Distance     | +0.00     | -075 | 90   |       | 6/6 | +0.00    |     |      |       |     |
| Add          | +2.50     |      |      |       | N6  | +2.50    |     |      |       |     |

### Examination Detail

| Finding Name | Right Eye | Left Eye |
|--------------|-----------|----------|
| Lens         | PC IOL    | PC IOL   |
| Fundus       | PVD       | PVD      |

### Rx

#### 1. ARA EYE DROP

three times in a day in both eyes →

#### 2. LPRED EYE DROPS

three times in a day in left eye for 7 Days → LE

Next Review : As and when required

*Ar*  
16.9.19

*Ar*

Doctor's Signature

Dr. Shobhit Chawla

*Ar*  
16.9.19

*Ar*

# Medical Paper of Father

PNK/070601



## EYE Q-PNK SUPER-SPECIALITY EYE HOSPITAL

An Associate of Prakash Netra Kendra  
An ISO 9001-2008 Certified Eye Hospital

Gomti Nagar Hospital  
NH-2, Vipul Khand-IV  
Gomti Nagar, Lucknow-226010  
Tel.: (0522) 4033000, 6537199, 4009421-22-23  
Mob.: +91-9335906759  
visit us at : [www.eyeqindia.com](http://www.eyeqindia.com)  
[www.pnkeyecare.com](http://www.pnkeyecare.com)  
email : [pnk\\_netra@hotmail.com](mailto:pnk_netra@hotmail.com)  
[pnk\\_tpa@hotmail.com](mailto:pnk_tpa@hotmail.com)  
[lucknow@eyeqindia.com](mailto:lucknow@eyeqindia.com)

### CASE SUMMARY

A 64 yrs old male patient, Mr. Digvijay Singh, presented to us on 03/09/12 with decrease of vision in the left eye since 3 weeks. On examination he had Cataract with dense vitreous haemorrhage in the left eye. B-Scan of the left eye showed few dot like medium reflective echos along with a high reflective membrane echo in the temporal quadrant. He was advised Phaco + Vit + EL in LE. On table retinal detachment with features of old RD was noted which was settled with C3F8 gas on 19/09/12.

His vision recovered to 6/36 in the left eye. He again presented to us on 20/11/12 with decrease of vision. On examination he had developed thick PCO for which Yag Capsulotomy LE was done. He again had drop in his left eye vision on 06/12/12, fundus examination showed recurrence of retinal detachment. He was posted for Revit + SO Injection LE which was done on 07/12/12. On his last follow up on 20/12/12 his fundus examination showed traction in infero temporal quadrant with sub retinal fluid sparing the fovea, his vision was finger counting in LE. Then patient underwent Phaco + IOL in RE for cataract on 09/02/13. Patient developed sub-retinal band in LE for which he underwent sub-retinal band removal + SOR + PFCL + EL + SOI + PI surgery on 16/02/13. On 05/04/13 patient was posted again for AC Wash with PFCL removal in LE. On last follow-up 15/09/13 his vision with glasses was HM+ in LE & 6/6P in RE.

Date: 10/12/13  
Place: Lucknow

  
Dr. Shobhit Chawla  
M.S  
Medical Director

*Dr. 16.9.19*



Medical Paper of Mother. Annexure No. 1

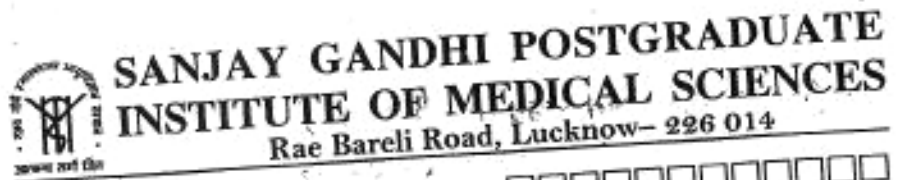

**SANJAY GANDHI POSTGRADUATE  
INSTITUTE OF MEDICAL SCIENCES**  
Rae Bareli Road, Lucknow- 226 014

Name..... CR. No.

Diagnosis..... 08/09/12

**Investigations Ordered**

- Hematology
- Coagulation
- Cl. Chemistry
- Urinalysis & Fluids
- Cytology
- Bacteriology
- Serology
- Plain X-ray
- Ultrasound
- CT
- MRI
- Nuclear Medicine
- Immunology
- Medical Genetics
- Endocrinology
- GI Endoscopy

Others

121

- .....
- .....
- .....
- .....

**B**

Dr. Usha Singh / 62/F

2012569684

Sarcoidosis

♀

① TB - Nephrology 500mg  
1-0-1

② TB - Laboure 20mg  
1-0-0

③ TB - total 50mg  
0-0-1

Review on 06/10/12

Next Appointment on.....at.....in

Dr. Usha Singh  
(Signature)

16.9.19

06/10/12

① TB. Naprosyn 500mg  
1-0-1/2 x 4 weeks  
1-0-0 x 4 weeks  
1/2-0-0 x 4 weeks  
STOP

② TB. Rifampin 200mg 1-0-0

③ TB. Loxal 50mg 0-0-1

Review on 22/12/12

Seum active / ESR.  
Hb / Tlc / ptc count.

Aty  
R. S. J.

22/12/12 - Lotgson's syndrome  
(in remission)  
clinically

- To keep  
constant  
NSAID  
intake

- Hypertension

R. 1. Tab. Naprosyn 250mg od

- रफाम्पिन 200mg  
- लोखाल 50mg  
- खोल के दवा

- To monitor  
BP at local  
hospital

2. Tab. Loxal 50mg od

Review 02 March 2013  
2 Hb, Tlc, Platelet  
c. Head, ESR

Aty  
22/12/12

MEDICAL PAPERS OF MOTHER  
Medical Papers of Mother  
 BP -



**SANJAY GANDHI POSTGRADUATE  
 INSTITUTE OF MEDICAL SCIENCES**  
 Rae Bareilly Road, Lucknow- 226 014

Name Dr. Ushe Singh CR. No.

Diagnosis Lofgren Syndrome in rem

Investigations Ordered

- Hematology
- Coagulation
- Cl. Chemistry
- Urinalysis & Fluids
- Cytology
- Bacteriology
- Serology
- Plain X-ray
- Ultrasound
- CT
- MRI
- Nuclear Medicine
- Immunology
- Medical Genetics
- Endocrinology
- GI Endoscopy

Others Esr (wasting)  
S. in cells  
Hb

\_\_\_\_\_  
 \_\_\_\_\_  
 \_\_\_\_\_  
 \_\_\_\_\_  
115

**Rx**

Adv

- 1) T. Losar song 1-c-1
- 2) T. Naprosyn 2song 305

Monthly for BP check up  
 from local hospital

Next Appointment on 20/7/2012 at \_\_\_\_\_ in \_\_\_\_\_

Taw  
 Physician (Signature)

4

16.3.19

*[Handwritten mark]*

# Medical Papers of Mother



## SANJAY GANDHI POSTGRADUATE INSTITUTE OF MEDICAL SCIENCES

Rae Bareilly Road, Lucknow- 226 014

Name..... CR.No.

Diagnosis..... 04/09/12

### Investigations Ordered

- Hematology
- Coagulation
- Cl. Chemistry
- Urinalysis & Fluids
- Cytology
- Bacteriology
- Serology
- Plain X-ray
- Ultrasound
- CT
- MRI
- Nuclear Medicine
- Immunology
- Medical Genetics
- Endocrinology
- GI Endoscopy

### Others

- .....
- .....
- .....
- .....

B

Dr Usha Singh (62) F  
2012569684  
? sarcoidosis

R

- ① Tds. Noprosyn 50mg  
1-0-1
- ② Tds. Robosure 20mg  
1-0-1
- ③ Tds. Alproax 0.25mg  
0-0-1
- ④ Tds. loras 50mg 0-0-1  
Review on 08/09/12

Next Appointment on.....at.....in

Dr. Saini  
(Signature)

16.9.19

# Medical Paper of Mother.



## SANJAY GANDHI POSTGRADUATE INSTITUTE OF MEDICAL SCIENCES

Rae Bareilly Road, Lucknow- 226 014

Name... Uma Singh CR. No.   
2012 569 684

Diagnosis.....

### Investigations Ordered

- Hematology
- Coagulation
- Cl. Chemistry
- Urinalysis & Fluids
- Cytology
- Bacteriology
- Serology
- Plain X-ray
- Ultrasound
- CT
- MRI
- Nuclear Medicine
- Immunology
- Medical Genetics
- Endocrinology
- GI Endoscopy

B 16/11/13 Logmen con Lyod HTM

S. uncal / WNL  
ESR

R  
1) Tab Lasar 50 mg

2) Tab

[Signature]  
16/11/13

106  
Others

R/V  
(6m)  
Hb / S. uncal  
ESR  
ALP

Next Appointment on.....at.....in

106  
20/5/14 (Sat)  
24/5/14

(Signature)

[Signature]  
16.9.19

15/14

Ady

① Tab. Lhasar 50 mg qod

② Tab. Ultrazac - ER. sas  
(1 — 1)

③ Next 8/01/14  
(ALP / Creatinine / ER / HB)

103

*Ranjan*

14/11/14

① T. dolan 50 mg eo.

16/5/15

Hu @ 6m on Saturday

Hb / ALP / Ca / P / Ca. WA <sup>925</sup> or data

- eye slit exam yearly. 16/5/15

# Medical Paper of Mother



## SANJAY GANDHI POSTGRADUATE INSTITUTE OF MEDICAL SCIENCES

Rae Bareilly Road, Lucknow- 226 014

Name Usha Singh CR. No.

Diagnosis..... 2012569684

### Investigations Ordered

- Hematology
- Coagulation
- Cl. Chemistry
- Urinalysis & Fluids
- Cytology
- Bacteriology
- Serology
- Plain X-ray
- Ultrasound
- CT
- MRI
- Nuclear Medicine
- Immunology
- Medical Genetics
- Endocrinology
- GI Endoscopy

### Others

- .....
- .....
- .....
- .....

Rx 16/5/18

tab Lator 50j OD.

Review x 6 months (P.O. - 10/18)

leaves

Hb, T12, 12, 13, 14, 15, 16, 17, 18, 19, 20, 21, 22, 23, 24, 25, 26, 27, 28, 29, 30, 31, 32, 33, 34, 35, 36, 37, 38, 39, 40, 41, 42, 43, 44, 45, 46, 47, 48, 49, 50, 51, 52, 53, 54, 55, 56, 57, 58, 59, 60, 61, 62, 63, 64, 65, 66, 67, 68, 69, 70, 71, 72, 73, 74, 75, 76, 77, 78, 79, 80, 81, 82, 83, 84, 85, 86, 87, 88, 89, 90, 91, 92, 93, 94, 95, 96, 97, 98, 99, 100

S. ACE  
S. CRP, S. P. Dir  
S. Ferritin

14/11/18

Next Appointment on.....at.....in

(Signature)

16.9.19

S-12-15

Hb = 11.1  
TLC = 9200  
P<sub>67</sub> L29  
ESR = 22  
SGOT = 27  
SGPT = 16  
Creat = 0.95  
AKK = 61  
p<sub>04</sub>.

BP = 130/90

Rp

T. Losae sorry ☹

  
Dr Ashisudh

~~12 months~~

12 months

Hb, TLC, PLU, PLT  
ESR, Ca<sup>2+</sup>, AKK p<sub>04</sub>  
SGOT, SGPT, creat

3/12/16



# Medical Paper of Mother



**SANJAY GANDHI POSTGRADUATE  
INSTITUTE OF MEDICAL SCIENCES**

Rae Bareilly Road, Lucknow- 226 014

Name..... Usha ..... CR. No.

Diagnosis..... Sarcomatous .....  
2012 SC 914 84

### Investigations Ordered

- Hematology
- Coagulation
- Cl. Chemistry
- Urinalysis & Fluids
- Cytology
- Bacteriology
- Serology
- Plain X-ray
- Ultrasound
- CT
- MRI
- Nuclear Medicine
- Immunology
- Medical Genetics
- Endocrinology
- GI Endoscopy

### Others

- .....
- .....
- .....
- .....

**Rx**

No ofo sarcomatous  
disease activity

Ca 7.77 ALP-60

Hb 12.5 Ru 8200

DH-2.20

Ct Losartan, T-Dolo (50mg)  
sol

up to 13 Cox 1/monly  
-6

Ram Sol

Next Appointment on.....at.....in

(Signature)

16.9.19

# Medical Paper of Mother



**SANJAY GANDHI POSTGRADUATE  
INSTITUTE OF MEDICAL SCIENCES**  
Rae Bareli Road, Lucknow- 226 014

Name..... CR. No.

Diagnosis.....

### Investigations Ordered

- Hematology
- Coagulation
- Cl. Chemistry
- Urinalysis & Fluids
- Cytology
- Bacteriology
- Serology
- Plain X-ray
- Ultrasound
- CT
- MRI
- Nuclear Medicine
- Immunology
- Medical Genetics
- Endocrinology
- GI Endoscopy

### Others

- .....
- .....
- .....
- .....

**R**

04/09/12

Dr. Usha Singh (62) F

2012569684

? Sarcoidosis

4

① Tds. Noprosyn 500mg  
1-0-1

② Tds. Robesure 20mg  
1-0-1

③ Tds. Alproax 0.25mg  
0-0-1

④ Tds. losar 50mg 0-0-1

Review on 08/09/12

Next Appointment on.....at.....in

*Aty*  
D. Sain  
(Signature)

16.9.19

**Department of Nephrology**

Dr Ram Manohar Lohia Institute of Medical Sciences  
Vibhuti Khand, Gomti Nagar, Lucknow - 226010,  
Ph. No.0522-6692004,05 Fax No.0522-4918506

**Discharge Summary**

|                    |                               |                 |                           |
|--------------------|-------------------------------|-----------------|---------------------------|
| IP No. :           | IP:2018/006466                | Patient ID No:  | PP:2018/024627            |
| Patient's Name :   | SUNITI SINGH                  | Admission Date: | 12/04/2018                |
| Age/Sex :          | 65Y                           | Discharge Date: | 13/04/2018 5:38:29 PM     |
| Address :          | 4/5 SAHEED SMARAK,            | Phone No. :     |                           |
| City :             | Barabanki,                    | Mobile No. :    | 9935508884                |
| Discharge Doctor : | Dr. Namrata Rao(Asstt. Prof.) | Bed No. :       | 10/Private Ward 5th Floor |

**DIAGNOSIS**

FUC OF TYPE2DM/HTN

CKD

HYPERKALEMIA ?ARB INDUCED - RECEIVED ONE SESSION OF HEMODIALYSIS

SERUM POTASSIUM AT DISCHARGE : 4.7 MEQ/L

**HISTORY AND EXAMINATION-**

PEDAL EDEMA ON AND OFF x2-3 YEARS

**O/E AT ADMISSION**

BP= 110/70 mm Hg

PALLOR+, EDEMA+

NO CLUBBING, ICTERUS, CYANOSIS, LYMPHADENOPATHY

CVS: S1S2 NORMAL, NO PERICARDIAL RUB

CHEST: B/L NVBS

P/A: SOFT, NON TENDER, NO FREE FLUID.

CNS: NORMAL CONSCIOUS ORIENTED

**HOSPITAL COURSE-**

PT. WAS ADMITTED IN PRIVATE WARD UNDER NEPHROLOGY AND RECEIVED ONE SESSION OF HEMODIALYSIS FOR REFRACTORY HYPERKALEMIA (LIKELY ARB INDUCED). PRESENTLY, HER POTASSIUM LEVELS HAVE REACHED < 5 MEQ/L. DIETARY AND DRUG ADVICE HAS BEEN GIVEN.

**TREATMENT**

TAB GLYNASE 5MG 1BD

10

Medical Paper of  
Mother-in-law

TAB TENIVA 20MG 1 OD

TAB TORPRESS 40MG 1 OD

TAB FEBURIC 40MG 1 OD

TAB ECOSPRIN-AV 75/10 1 HS

TAB RANTAC 150MG 1 BD

TAB CETANIL 20MG 1 OD

INJ CRESP 40 MG S/C ONCE A WEEK

REN-X SACHET IN 15 ML DUPHLAC BD x3 DAYS (WITH LUNCH AND DINNER)

FOLLOW UP

TO FOLLOW NEPHROLOGY OPD MON TO FRIDAY AFTER 4 DAYS WITH FRESH S. CREATININE, S. POTASSIUM, URINE RME, SPOT URINE FOR POTASSIUM, SERUM AND URINE OSMOLALITY.

REFER TO OPHTHALMOLOGIST FOR FUNDUS EXAMINATION (TO LOOK FOR CHANGES OF DIABETIC RETINOPATHY)

Discharge Summary Prepared By

Discharge Summary Checked By

*Signature*  
16.9.19

*Signature*  
13/04/2013

# Medical Paper of Mother-in-Law Annexure No. 2

डा० राम मनोहर लोहिया आयुर्विज्ञान संस्थान, गोमती नगर, लखनऊ  
 Dr. Ram Manohar Lohia Institute of Medical Sciences.  
 Gomti Nagar, Lucknow - 226010

## OPD Follow-up Visiting Card

Patient's Name Suniti Singh Age & Sex.....

CR. No. 1901020027 Consultant.....

Diagnosis PVC (7200) (H7N) JWD RP (UKD) 2 NDKD /

410 Hyperkalemia

| Date     | Clinical Details & Advice   |
|----------|---|
| 12/2/18  | 254-5-14. BUN-21.38<br>UA-7.7L S/G 1.11<br>Creat-142 Ca <sup>2+</sup> -10.04. Na <sup>+</sup> -141<br>S-alb-4.28 TG-259, LDL-59<br>SPT-29.4 TC-166<br>S-K <sup>+</sup> -4.01 Hb 110<br>HDL-47 |
| 12/28/20 | T. Cetamil 20g 20D<br>↓ T. Tor 10g 20D<br>X7 <del>Amoxicillin 100 x</del><br>T. Febroc 40g 10D<br>T. Wadonis 170S<br>T. Rantac 150, 180   |

2020-52  
 7180-311g  
 17-18-29  
 43A20-63  
 12/28/20  
 Urea  
 - Lb  
 - RFT  
 - S-Potassium  
 - S-Urea and  
 BS F/PP

दवाओं द्वारा दुष्प्रभाव (Drug Reactions) होने पर तत्काल फोन नं०- 7000951782 एवं टोल फ्री नं०- 18001803024 पर सम्पर्क करें।

16.9.19

| Date | Clinical Details & Advice  |
|------|--|
|      | <p>7. Ecospin 75, (4)</p> <p>7. Atorva 20g (4)</p> <p>7. Glyrene 7.5g 2BD</p> <p>7. Teniva 20g 1OD</p> <p>7. Glucopa 0.5g (TDS)<br/>with meals</p> <p>x 3 mths</p> <p>Acad</p> |



**Dr. R.P. Elhence**  
 MD, DM (Nephro.)  
 Consultant Nephrologist  
 Badshah Nagar Circle, Faizabad Road, Lucknow

Ref. Dr. S.P. Jhari  
 Family Physician

Name, Age/Sex: <sup>TM</sup> Mrs. Suniti Singh, 63/F. W/o Mr. S.P. Singh, Agriculture  
 Address: Distt. Fatehpur

Diagnosis: DM<sup>2012</sup> HT<sup>2012</sup> Renal Impairment Dec 16

H/o. Hysterectomy 2009-97 for Tumor

S. Creat -  $\frac{1.5}{10.12.16} \rightarrow \frac{1.7}{13.4.17} \rightarrow \frac{2.0(Hb-7.0)}{8.8.17} \rightarrow \frac{2.5(Hb-8.1)}{24.5.17} \rightarrow \frac{2.07}{6.6.17} \rightarrow \frac{1.8(Hb-8.2)}{30.6.17}$

Ur. Alb -  $\frac{Trace}{23.5.17}$

Renal Imaging -

Date: 26.9.17 (1st)

Complaints: Asymptomatic

Examination -  
 Wt. 85 Kg  
 Pulse 94 BP 130/80  
 Hydration -

Current Labs - Sugar - 135

Suggested Investigation -

- HB, TLC, DLC
- Urine Albumin, Microscopy
- BUN/Creat
- Na/K
- S. Uric Acid
- S Protein / S. Albumin
- S. Bilirubin, AST / ALT
- U/S KUB, post void

- Adv
- Glipizide XL (5) OD } Sugar
  - Teneligliptin (20) OD }
  - No Metformin to be taken in RF
  - Telmisartan (40) BD ✓
  - Torsemide (20) OD (Dytor)
  - Febuxostat (40) OD ✓
  - Stop Fenofibrate (Lipikind F)
  - Aspirin + Atorvastatin (75/10) HS
  - Calcium acetate 667 2 meals
  - RIA - 1 Month / 50s
- देवे मित्रक दवा न ले।

Patient Education -

- Nature of illness
- Treatment options
- Prognosis
- Diet
- Avoidance of nephrotoxics
- Potential S/E of drugs

सामान्य समय - 12 बजे से सायं 6 बजे तक • बर्तनिक रुनियार एवं खनियार बन्द रहनी है। • इमरजेन्सी एवं भर्ती सुविधा नहीं है, ऐसी परिस्थिति में किसी स्थानीय चिकित्सालय की सुविधा लें।  
 एम्बुलेंस के लिए निम्न नम्बरों पर प्रातः 10:00 बजे से सायं 6:00 बजे तक ही सम्पर्क करें - 94534-30700, 93076-10700, 93358-96700, 90440-12700

16-9-19  
 87.7/5  
 20/7

Kush Kumar Tyagi

M.D. (Medicine), D.M. (Cardiology)  
Consultant Cardiology  
Regd. No. 34398

Mrs. Sunit Singh Gayf

4-10-16  
Date.....

for - HTN  
MIDDM

Diab anadu

① Torvad 10 100-0 800 gai

EKG - MID  
20 EKG - MID  
5-1)  
5-2 det

② Telmitaf 40 100/0

③ Cab Hemub 100-0

④ Febutas 40 100-0

Jan, met 5/12/16 1000 } 00000  
200000

Sipor Dg dok 1 in 100000

Hub...  
M...  
C...  
E...  
E...  
L...  
K...  
L...  
@...

9/11/15  
R...  
M...  
C...  
E...  
S...  
2...  
-...

R...  
C...  
9/11/15

1  
4/10/16

16.9.19



1955/19 1955/19  
KING GEORGE'S MEDICAL UNIVERSITY, U.P., LUCKNOW  
Gandhi Memorial & Associated Hospitals

Medical paper of father-in-law



PRATAP SINGH M BSV  
200  
MUMBAI

COD E BPH E HIN 7 2M  
FIC of TKR (L.K.)

- R
- Tb Nulong 10 mg 1 00
  - Tb Dexamax XP (650 mg) 1 00
  - Tb Chericap 1 00
  - Cap Pantocid DSR 1 00
  - Tb Rozavel 10 mg TMS
  - Tb Telma CT (4-125) 1 00
  - Tb Janmet (50/500) 1 00
  - R/c Forglin (6/15) 1 00
  - Tb Unimax 0.4 mg 1 00
  - Tb Conical D 1 00
  - Tb Nitrofix SR 1 00

14/19

16.9.19



|                |                     |           |            |
|----------------|---------------------|-----------|------------|
| ID. NO.        | RSL/MR/JM-6764      | DATE      | 30/05/2014 |
| PATIENT'S NAME | S. P. SINGH         | AGE/SEX   | 70Y/M      |
| REFERRED BY    | DR. SANDEEP SINGHAL | ENCL FILM | (03)       |

**MRI: LUMBO-SACRAL SPINE**

IMAGING SEQUENCES (NCMR)  
 AXIAL: T1 & TSE T2 Wis.; SAGITTAL: T1 & TSE T2 Wis. CORONAL: TIRM

Scoliosis is seen in lumbar spine with concavity towards the right. There is evidence of degenerative changes affecting lumbar spine. All the intervertebral discs are desiccated. Vertebrae are also showing degenerative changes in form of anterior osteophytosis and signal changes adjacent to end plates. Schmorl's nodes are seen at multiple levels.

Right posterior paracentral disc herniation (protrusion) is observed at L2-3 level producing moderate compromise of right lateral recess with extradural compression over thecal sac.

Disc bulges are observed at L3-4, L4-5 & L5-S1 levels producing mild compromise of bilateral lateral recesses with mild extradural compression over thecal sac.

Lower dorsal spinal cord and conus medullaris are showing normal morphology, outline and signal intensity. Cord CSF interface is normally visualised.

Facet joint hypertrophy is seen at multiple levels.

Pre and para vertebral soft tissues are normal.

Screening of rest of the spine was performed, which reveals prominent posterior osteophytes - disc bulges at C3-4, C4-5, C5-6 & C6-7 levels producing compromise of bilateral lateral recesses with extradural compression over thecal sac - spinal cord. No obvious myelopathic changes are seen.

**IMPRESSION**

- Degenerative changes affecting lumbar spine with disc herniation at L2-3 level and disc bulges at multiple levels.

Please correlate clinically.

**DR. KAILASH SINGH**  
 M. D.

*Gaurav*  
**DR. GAURAV LUTHRA**  
 M. D.

*Dr 16.9.19*

*Dr*

# Medical Papers of Father-in-law of Knee Replacement.

Page 1 of 2

**Health City**  
Trauma Centre & Super Speciality Hospital



**Department of Orthopedics & Joint Replacement Surgery**

**Discharge Summary**

---

**PATIENT NAME:** MR. SHAILENDRA PRATAP SINGH      **AGE/SEX:** 66Y/M

**FATHER'S NAME:** MR. SURENDRA PRATAP SINGH      **CONTACT NO:** 99355 08884 & 99354 78884

**ADDRESS:** RAJBHAWAN, JALANABAD, FAIZABAD, U.P.

**UID NO:** 100031189      **IP NO:** 2018-19/S/2472

**Surgeon Incharge:** Dr. Sandeep Garg (MS)

**Category:** Corporate - Paramount Health Insurance TPA Pvt. Ltd.

**DOA:** 16 Oct. 2018      **DOO:** 17 Oct. 2018      **DOD:** 21 Oct. 2018

---

**DIAGNOSIS:** BILATERAL OSTEOARTHRITIS KNEES

**Co MORBIDITIES:** Diabetes Mellitus, Hypertension, COPD & BPH

**HISTORY:** Patient admitted with chief complaints of pain in both knee, swelling, deformity with difficulty in walking, climbing upstairs, bending knee & sitting cross legged.

**OPERATION:** TOTAL KNEE REPLACEMENT LEFT SIDE USING ATTUNE FEMORAL COMPONENT ATTUNE FIXED BEARING TRAY (DEPUY SYNTHES) DONE UNDER EPIDURAL ANAESTHESIA ON 17 OCTOBER 2018. ANAESTHETIST: DR. PRAMESH AGARWAL, MD. DR. SUBODH KUMAR, MD. (IMPLANT STICKER ON OVERLEAF).

**OPERATIVE FINDING:**

- Arthritic changes in left knee.
- Marginal osteophytes with abutment of left knee joint surface.
- Posterior osteophytes extracted.

**INVESTIGATIONS:** All reports attached and duly received by the patient.

**POST OP COURSE:** Post op period uneventful.

16

A  
16-9-19  
A

CONDITION ON DISCHARGE: Satisfactory, wound healthy, full weight ambulation with walker.

ADVISE ON DISCHARGE:

1. Tab. Keflex CV 625 mg 3 BD X 12 days
2. Tab. Maxil 400 1 OD X 5 days
- 3. Tab. Dolo 650 1 TDS X 12 days *Infected tract (x)*
4. Tab. Ketorol DI 1 TDS X 10 days
5. Cap. Gin OK 1 BD X 12 days
6. Cap. Robinock D 1 OD X 12 days
7. Tab. Proxym 300mg 1 BD X 7 days
8. Tab. Xarelto 10mg 1 OD X 15 days
9. Continue treatment of other medical illness as earlier
10. Strict control of sugar/B.P., diet and monitoring as advised

PHYSIOTHERAPY:-

- > Full weight bearing ambulation with walker
- > Static quadriceps exercises as advised
- > Knee bending with thigh support as advised
- > Pre cautions as advised

FOLLOW UP:

- ✓ Dressing on 25<sup>th</sup> October 2018
- ✓ Stitch removal on 01<sup>st</sup> November 2018
- ✓ for Physiotherapy contact - Dr. Virendra Pratap @ 98397 00231
- ✓ Review after one month in Ortho OPD (Room No.02) at 11:30 AM or earlier if needed.
- ✓ For general enquiries call at following numbers
- ✓ 0522-2304177, 2304377 & 4063608
- ✓ Inform S.O.S. on following numbers in emergency (not for follow up/general enquiries).

(Dr. Pulki) Singh - 9415593321, Dr. A.S. Pandey - 9839083331, Dr. A.M. Siddiqui-9415029196, Dr. Sandeep Garg - 94151 07485)

Tab. Augmentin NI (b) tabs 800  
 Cap. Bismocod Man 1/0  
 Tab. Dolo 650, tabs 120  
 000/00/0/001  
 W L

*[Signature]*  
 DR. SANDEEP GARG  
 Senior Consultant Orthopedic  
 Trauma and Joint Replacement Surgeon  
 Reg.No.: 31087(U)

*[Signature]*  
 16.9.19



S.P. Singh

ASi b/w RA knee

How

7704008718

Del

Spinal flexion exercises  
Quadriceps exercises

9451246311

Mukesh

Physiotherapy checkup &

Sp/TKR

May both knee  
Al-standig  
Lat

May 4/5 spine  
Al  
Lat

How

May chest RA new.

Tue/Thu/Sat.

Admit 16/10/2NB

Discharge 19/11/18

12.9.19

4/15/2018

Diagnosis

Plan for B1K T42

4/0 N/A, 2m.  
COPD.  
ASTH

But controlled on medical

Good overall  
Good  
etc  
K&L

Child  
care  
Spin - mild asthma.

Admission

It can be operated  
de CESA  
to operate  
on by an

Ques

Medical Paper



Medical Paper of  
Father-in-law

Form No. F/TH/03-01

VIRAJ KHAND, GOMTI NAGAR, LUCKNOW-226010

(A Unit of Sahara India Medical Institute Limited)

24 hours help desk for emergency and Trauma Care call : 0522 6780001/2

For OPD Registration and Appointment Call : 0522 6782159/62

Telefax: +91 522 6782110 Website: www.saharahospitals.com

**PRESCRIPTION SLIP**

Cash  Credit  Discharge Medicines  Refund Medicines

Patient Name Mr SP Singh Age 67 Sex M

MRN \_\_\_\_\_ IPD No. \_\_\_\_\_

Date 8/10/16 Time \_\_\_\_\_ Panel/TPA \_\_\_\_\_

Name of Consultant Dr. Nauf OPD/Ward/Bed No. \_\_\_\_\_

Diagnosis \_\_\_\_\_

Bk 130/70

By

no known atherosclerosis  
Mild Coarctation  
AVSD. Mild AR  
Lungs clear  
EF 67%  
no coarctation  
no progressive  
glaucoma

Tb Nubup 1A 0 - (E)  
Tb Telmo CT  
(40/12.5) 0 - (M)  
Tb Rosuvcl 10 (45)

Can be taken for suprap to  
cardiac side under age  
related risk

Signature of Consultant  
Name & Stamp

8/10/16

Mr S.P Singh

COPD / BPH / HTN / D

R

Tb. Nulong 10 mg 1 OD

Tb Doxomax XP (650mg) 1 OD

Tb Chencap 1 OD

Tb Pantocid DSR 1 OD (BBF)

Tb Rozavel 10 mg 1 HS

Tb Urimax 0.4 1 HS

Tb Telma CT (40/12.5) 1 OD

Tb Janumet (50/500) 1 BN

~~Tb Pregabid NT 1/2 tb at (8:00 PM)~~

v. R/c Forglyn (6/25) 1 BN

R/c ~~Forglyn Formofa (250)~~ 1 BN

Via  
Zentylor / Lupihole

Syr ~~Aptisyr~~ 2 tbf BD  
(Aptimust)

Nitrofix SR 30 - OD

  
03/11/2018

  
16.9.19



Medical Paper of  
Father-in-Law

Mr. S P Singh

11/2/19

COPD/BPH/H7M, DM)  
Fuc of TKR @ Klu

Acu: ->

Tab Nurolog 10mg 100 ->

Tab Doxomax RP (650mg) 100 ->

Tab Chericap 100 ->

Tab Pantocid DSR 100 (BBR)

Tab Rozavel 10mg 1HS -> रत में सोते समय

X ~~Tab Doxomax 0.4 1HS -> रत में सोते समय~~ X

Tab Telona CT (40/12.5) 100 ->

X Tab Janumat (50/500) 1 BDK

R/c Forglum (6/25) 1 BDK

Tab Wimax 0.4 -> OD

Tab Convical D 1 BDK

Nitrofix SR 30 -> 0

X ~~By Aracitol 6 Leds 20 at eng 2 months~~

~~Wimax 0.4 -> OD or 505~~

21

11/2/19

16.9.19

Prostina - tab (Days)

English Grammar

Naming words

| Person        | Thing      | Animal    | Bird       |
|---------------|------------|-----------|------------|
| Boy           | Toy        | monkey    | woodpecker |
| <u>girl</u>   | Book       | Crocodile | strich     |
| Boy - Rani    | Puzzle     | Monti     | Sweety     |
| girl - Sohama | Cinderella | Casper    | peko       |
| Pouya         |            |           |            |