

CR No. 2012042929
Name Geeta Devi
Age/Sex 47 Years Female
Address Vajid Pur
Harahua Vanarasi
Uttar Pradesh

Neurology

Prof. J. K. Kalia

Regn. No.-

--	--	--	--	--	--	--	--	--	--

SANJAY GANDHI POST GRADUATE INSTITUTE OF MEDICAL SCIENCES LKO



O. P. D. CASE FILE

20

Artes...
4/11

SANJAY GANDHI POSTGRADUATE INSTITUTE OF MEDICAL SCIENCES, LUCKNOW

(9c) - Headache

Department	Unit/Consultant
for	15 yrs

Referring Doctor/Hospital:

Name:

Address:

Date	History
------	---------

* Headache → holocranium,
 ↳ throbbing in nature
 ↳ mod. in intensity
 ↳ No aura
 ↳ associated with → Allodynia,
 ↳ photophobia
 ↳ phonophobia
 ↳ nausea, Vomit
 ↳ vertiginous sens

frequency = 2 to 4/months,
 duration hr to 1 day

Associated with → backache
 ↳ lower spine to low
 ↳ No deficit

No recent change in character

Past History

Treatment History

No H/O ↑ fever, wt loss, loss of appetite
 Personal/Social/Family History ↳ trauma, bulbar symptom, diabetes

Personal history ↳ Housewife
 ↳ Vegetarian

Past history ↳ No mllc
 ↳ H/O CSOM - Bone chond. fiss -
 ↳ Non-diabetic, Non-hypertensive

Attended
 Dr. [Signature]

Physical Examination

Nutrition Status: Good/Adequate/Reduced

Anaemia	No	<input type="checkbox"/>	Yes	<input type="checkbox"/>	W		Kg
Dyspnea	No	<input type="checkbox"/>	Yes	<input type="checkbox"/>	H		Cm
Cyanosis	No	<input type="checkbox"/>	Yes	<input type="checkbox"/>	BP		mmHg
Jaundice	No	<input type="checkbox"/>	Yes	<input type="checkbox"/>	Pulse		/min
Edema	No	<input type="checkbox"/>	Yes	<input type="checkbox"/>	Extremities		
Exanthem	No	<input type="checkbox"/>	Yes	<input type="checkbox"/>	Skin		

Thyroid FHT = No Ho Myxain

Lymph Nodes MS = Conscious & oriented

Head & Neck MR-U, VS U

Chest Eye = full eye ball motion
Pupils CVS ROSNR
Tendons = (N)

Abdomen Motor = (N)
Sensory, JPS (N)
DTR = All 2+

CNS Plantar: B/L ↓
Thrombolytic

Provisional Diagnosis

A.H. 2015
4/11

0/0/0/ Prof J. Kalita, D.D.
Plan

Common migraine e. enlarged thy

Follwoup Notes

Rx

→ Hemogram / Biochem / TSH / FT4 / Thy

→ Tab. Tryptomer 10 mg 1HS for 7 d
↓
25 mg 1HS

→ Acivir ointment
→ Tab. Valacyclovir 1 gm TDS for 7 d
→ Tab. Wycolone 30 mg 10.0 for 7 days
20 mg 10.0 for 7 d
10 mg 10.0 for 7 d

X 1 month Sahib

24/11

Handwritten signature and date 4/11

Sanjay Gandhi Postgraduate Institute of Medical Sciences

Department of Endocrinology

Lab Report : Endocrinology

CR No : 2012042929
Name : Geeta Devi
Age : 47 Y Sex : F Status: OP

Department : Neurology
Unit : 4

Sample No L06050402123753 Collected on 04 FEB 2012 At 10:48 AM Specimen Blood - Plain

Test Name	Result	Units	Reference Range
FT4 (Free Thyroxine)	12.40 ✓	pmol/L	10.3 - 25.7
TSH (Thyrotropin)	3.02 ✓	mIU/L	Adult 0.3 - 5

Remarks :

Report Date Feb. 08, 2012

Report By : Dr. Madan Madhav God

Handwritten signature and date:
4/11/12

Sanjay Gandhi Postgraduate Institute of Medical Sciences

Department of Pathology

Lab Report : Clinical Chemistry

CR No : 2012042929
Name : Geeta Devi
Age : 47 Y **Sex** : F **Status**: OP

Department : Neurology
Unit : 4

Sample No L15040402120258 **Collected on** 04 FEB 2012 **At** 10:48 AM **Specimen** Blood - Plain

Test Name	Result	Units	Reference Range
03. S. Glucose (R)	109	mg/dl	-
05. S. Creatinine	0.94	mg/dl	0.5 - 1.6
11. S. Proteins, Total	8.1	g/dl	6.00 - 8.40
12. S. Albumin	4.7	g/dl	3.5 - 5.5
13. S. Bilirubin, Total	0.61	mg/dl	0.10 - 1.30
17. S. Alkaline Phosphatase	296	U/L	35 - 150
26. S. Lipid Profile			
Triglyceride	397	mg/dl	45 - 150
Total Cholesterol	263	mg/dl	125 - 250
HDL Cholesterol	44	mg/dl	23 - 60
LDL Cholesterol	140	mg/dl	92 - 148
VLDL Cholesterol	79	mg/dl	10 - 30
33. S. Calcium , Total & Ionised			
Total Calcium	9.9	mg/dl	8.5 - 10.8
Ionised Calcium	5.1	mg/dl	4.6 - 5.3
34. S. Phosphorus, Inorganic	4.7	mg/dl	2.5 - 4.5

Remarks :

Report Date Feb. 06, 2012

Report By : Dr. V Ramesh

(Handwritten signature and initials)
 4/11

Sanjay Gandhi Postgraduate Institute of Medical Sciences

Department of Pathology

Lab Report : Hematology

CR No : 2012042929
 Name : Geeta Devi
 Age : 47 Y Sex : F Status: OP

Department : Neurology
 Unit : 4


Sample No L15020402120191 Collected on 04 FEB 2012 At 10:48 AM Specimen Blood - EDTA

Test Name	Result	Units	Reference Range
01. HGB	13.4	Gm/dl	-
03. TLC	5.6	x1000/ul	4.0 - 10.0
04. DLC			
Neutrophils	73	%	-
Lymphocytes	22	%	-
Eosinophils	05	%	-
06. PLT	193	x1000/cmm.	150 - 400
07. Blood Film Morphology			
Remarks	ncnc		
09. RETIC	0.6	%	-
10. MCV/MCH/MCHC			
MCV	93.6	fl	76 - 96
MCH	30.6	pg	27 - 32
MCHC	32.7	%	30 - 34

Remarks :

Report Date Feb. 06, 2012

Report By : Dr. Kamlesh Yadava

Kamlesh Yadava

 9/11/12

जन सम्पर्क पटल (इमर्जेन्सी) द्वारा सम्पादित कार्य

Patient Name:
C.R No.:
Date:

- | | |
|---------------------------------------------------------------------------------------------------|-----|
| 1. Registration Done | Y/N |
| 2. Bed Charges emergency / HRF done | Y/N |
| 3. Met the patient / attendant, if required spoke to EMO | Y/N |
| 4. In case of (No Bed) situation, suggestion given / counseling done | Y/N |
| 5. Call sent for the patient to Sr. Resident,
(if required information sent to the consultant) | Y/N |
| 6. Patient attended / admitted to suitable wards | Y/N |
| 7. If detained, seen by EMO (Morning/ Evening/ Night) | Y/N |
| 8. BPL if required, policies explained for financial assistance | Y/N |
| 9. Payments deposited bed / investigation / admission | Y/N |
| 10. In case of VIP. seniors informed proper assistance given | Y/N |
| 11. In case of death, moral support / official task done | Y/N |
| 12. In case of medico-legal, formalities done / police informed | Y/N |

No bed is available in referred department, staying is at own risk, otherwise he has been referred to other hospital.

No bed is in emergency patients is waiting at his/her own risk, otherwise he has been informed.

Consent

Patient/ Attendant(Name) & Signature

Sign. of P.R. Staff(M)

Sign. of P.R. Staff(E)

Sign. of P.R. Staff(N)

Sign. of P.R. Staff(M)

Sign. of P.R. Staff(E)

Sign. of P.R. Staff(N)

Sign. of P.R. Staff(M)

Sign. of P.R. Staff(E)

Sign. of P.R. Staff(N)

Handwritten signature
4/11



State Referral Center For Lab Investigations

Dr. Ram Manohar Lohia Institute of Medical Sciences

Vibhuti Khand, Gomti Nagar, Lucknow, 226010

Ph. No. 0522-4918555, 504. Fax No. 0522-4918506



Barcode

Prop

Bill Cum Receipt

CR No: IV:2019/061487 Name: GEETA DEVI
 Invoice No: SF:2019-020439 Age: 56Y
 Bill Date: 26/10/2019 Address: LKC
 Nodal Center: GH Nodal Center Sex: F
 Referred By: Mobile No: 8006794190

Sr No.	Lab Reference No	Test Name	Qty	Rate	Amount	Expected Date of Delivery
1	201928-079187	VITAMIN D	1	800	800.00	N.A

₹ Eight Hundred and Five Only

Total Amount: 805.00 (Including 5 Rs. for Registration Charges)

Received Amount By Cash
 Cash/Cheque:-
 Billed By: gbnodal
 Print Date and Time: 26/10/2019 09:51:21 AM

(Authorized Signature)

[Handwritten Signature]



Dr Ram Manohar Lohia Combined Hospital Lucknow Uttar Pradesh
Vibhuti Khand, Gomtinagar, Lucknow,
Uttar Pradesh



UHID:20190549607

CONSULTING ROOM NO : 15,16,17,18,19,20,23

CLINIC: Gynae Obs OPD TOKEN NO: 21

DAYS: MON,TUE,WED,THU,FRI,SAT



OUT PATIENT RECORD

EHR ID :19000891001389495

Name : MRS. GEETA DEVI

Department : Gynaecology & Obs

Dept No. : 2019/077/0049746

Date of Registration : 26-10-2019 09:14:59 AM

Unit: GYNAE & OBS UNIT-1

Billing Type : GENERAL

Mobile No. :

Address : LUCKNOW LUCKNOW, UTTAR PRADESH, INDIA

Fees : ₹ 1

Sex : Female

W/O SAMAJEET YADAV

Age : 55Y

Email :

Occupation : OTHER

Patient Type : NON MLC Prepared

By : Mrs.SHAIL KUMARI

P600
L0307

Memorandum by

Gyanu Sharma

034 for beta hCG

OPD पर्चे की वैधता 15 दिन तथा आकस्मिक पर्चे की वैधता 24 घंटे होती है !
चिकित्सालय आपका है कृपया इसे स्वच्छ रखे ! चिकित्सालय में पान, गुटखा, मसाला, धूमपान
एवं पॉलीथीन का प्रयोग वर्जित है पकड़े जाने पर नियमानुसार जुर्माना देना होगा !
सभी तरह के देय की रसीद अवश्य प्राप्त करें - धन्यवाद

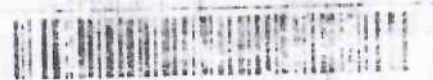

Manohar Lohia Combined Hospital Lucknow Uttar Pradesh
 Vibhuti Khand, Gomtinagar, Lucknow.
 Uttar Pradesh

LI.ID:20190408385

Phn: 725843
 6226 / 288156
 56 Yr / Gests Dev / 26 Oct 09: 1
 Cash, elect.

6226 / 288156

TOKEN NO: 28



OUT PATIENT RECORD

EHR ID:2019000809904018

Regd. No. 7019/511/007219
 449 2019 08 26 56 AM
 KANSAR MEDICINE UNIT
 Billing type: GENERAL
 Med. No. 00000000
 Address: STAPUR STAPUR, UTTAR PRADESH, INDIA

Face: 1
 Sex: female
 W/O SYADAV
 Age: 56 Y
 Final
 Occupation: OTHER

42.
 14/08

Patient Type: NON MLC Prepared By: Mr. Durge n Awasthi

113
 14/8/19

Chest pain Cause? 2 H²O

C/O

Re

Chest pain
 gastritis

Tab Gemcal-DS 1000
 (रात)

Ado

Gy Sompra-L 1000
 (जागरूक)

CBC 125 (X15/15-1)
 S.Cott
 Serit D
 CRP Antico-14

Syl. Ranidom - 0 first 1000
 1 glass of water before
 meal 1.7.0

रोगियों को 15 दिनों तथा आकारेणिक पर्यवेक्षण 24 घंटे होना है।

यदि रोगी को कोई भी असह्य लक्षण हो तो तुरंत डॉक्टर से संपर्क करें।

रोगी को घर पर रहना है। यदि रोगी को कोई भी असह्य लक्षण हो तो तुरंत डॉक्टर से संपर्क करें।

Handwritten signature

DR. RAM MANOHAR LOHIA COMBINED HOSPITAL



LAB INVESTIGATION REPORT DEPARTMENT OF PATHOLOGY ISO-15189:2012 NABL ACCREDITED LAB

Date : 26-Oct-2019 **Reg/Ref:** 62/26 / 280356
Name : MRS. GEETA DEVI **Age/Sex** : 56 Yrs./Female
Ref.By : Dr. _____ **Ward** : OPD
Receipt : NA
Requested Test : CBC, Ca++, electo.
Coll Time : 26-Oct-2019 09:31 AM **Validate** : 29-Oct-2019 09:42 AM **Prn. Time** : 29-Oct-2019 09:42 AM

Investigation	Observed Values	Biological Ref. Interval
---------------	-----------------	--------------------------

HAEMATOLOGY

CBC		
Haernoglobin	13.3 gm/dL	12-15 gm/dl
Total Leucocyte Count (TLC)	4100 cells/mm ³	4000- 11000 cells/mm ³
Differential Leucocyte Counts:		
Neutrophils	54 %	40 - 70%
Lymphocytes	38 %	20 - 40 %
Eosinophils	06 %	01-06 %
Monocyte	02 %	02-08 %
Basophil	00 %	00-02 %
Platelet Count	1.58 Lac cells/mm ³	1.5 - 4.5 Lac cells/mm ³
MCV (Mean Cell Volume)	86.4 fl.	80 - 100 fl.
MCH (Mean Corpus. Haemoglobin)	30.1 pg	27 - 32 pg
MCHC (Mean Corpus. Hb Conc.)	34.9 g/dl	32 - 35 g/dl
HCT (hematocrit)	38.1 %	36 - 46 %
Total RBCs	4.41 Million cells/ μ L	3.8 - 4.8 Million cells/ μ L
RDW	13.7 %	11.5 - 14.5 %

BIOCHEMISTRY

Serum Ionic Calcium (Ca++)	1.26 mmol/l	0.96-1.34 mmol/l
----------------------------	-------------	------------------

ELECTROLYTE

Serum Sodium (Na+)	145 mmol/l	135-145 mmol/l
Serum Potassium (K+)	4.51 mmol/l	3.5 - 5.3 mmol/l
Serum Ionic Calcium (Ca++)	1.26 mmol/l	0.96-1.34 mmol/l

DR. SANJAY JAISWAL
 PATHOLOGIST

End of report



571594 Regn By: AS (COLLECT-PC)
 Printed: 29-Oct-2019 09:42:37 AM SKVERMA (LENOVO-PC)

Page 1 of 1

LAB TECHNICIAN
Checked by:-

* Marked in NABL scope
 Note - This Report is to help for better patient management .This is not valid for Medico Legal Purpose.
 Discrepancies Technical or in typing should be reported with in three days for correction. No compensation liability stands. please correlate clinically . Biochemistry Done By Fully Computerized Automated Analyser.



Dr. Kam Manohar Lohia Institute of Medical Sciences

Vibhuti Khand, Gomti Nagar, Lucknow 226010

Ph. No. 0522-4918555, 504. Fax No. 0522-4918506

CR No. : IV:2019/061487
Name : **GEETA DEVI**
Bill Date : 26/10/2019
Date of Collection : 26/10/2019
Report Delivery Date :
Referred By : Self,
Age : 56 Y , Sex - F
Bill No. : SF:2019-020439
Lab.Ref.No. : 201928-079187
Report Delivery No :

Immunopathology Report

Test Description	Result	Unit	Reference Range
VITAMIN D	< 4.20	ng/ml	Deficiency <10 Insufficiency 10-29 Sufficiency 30-100 Toxicity >100

Machines Used:ADVIA_CENTAUR

Manish

Dr. Manish Raj Kulshrestha
Assistant Professor

Report Ready on :26/10/2019 - 16:0:41

AB-22-62
Manish

DR. RAM MANOHAR LOHIA HOSPITAL, LUCKNOW
DEPARTMENT OF RADIODIAGNOSIS
(U.P.GOVERNMENT)

USG REPORT

Patient's Name:- Geeta Devi Age/Sex:- 55 yrs/Female
Referring Clinician:-RML
Investigation:-USG of Lower Abdomen OPD/S-
USG NO:- 19695 Date: 26/10/2019

Live @ size fatty
GB - @
Study shows:- Pancreas - @
B/L Kidney - R renal cyst of 3.7 x 2.2 cm
L renal an of 2.4 x 2

- Urinary Bladder:-Lumen echo free .Walls normal.
- Uterus:-Ante-verted, ante-flexed and normal in size measuring 6.4 x 4.3 x 3.3 cm with homogenous myometrium. ET- 51 mm. Cervix is normal.
- Right ovary:-Normal in size shape and echo-genecity.
- Left ovary:-Normal in size shape and echo-genecity.
- Cul-de-sac:-Clear.

Impression:- - Fatty liver grade 1
- B/L renal cysts.

ink
Abhishek
4/11/19