

From,

Amit Kumar Pande  
Addl. Distt. & Sessions Judge / Spl. Judge Rape & Pocso  
Court No.1 Bahraich.

To,

The Assistant Registrar (services)  
High Court of Judicature at  
Allahabad .

Sub :- Stay of Transfer, 2021.

Respected Sir ,

With due respect, it is submitted that by order of the Hon'ble High court, I took charge of the court of Addl. District & Sessions Judge/ Fast Track court 2<sup>nd</sup> in the month of february 2018. My tenure of 3 year is going to complete in the year 2021 .

Due to critical illness of my mother, I have submitted stay of my transfer, due in 2021, in the prescribed proforma along with all medical prescriptions of my mother. Alternatively, I have also mentioned my choice of stations. In addition to it Stations, where my close and near & blood relations reside, has also been mentioned .

I therefore most humbly request you to kindly place my request for stay of transfer in the prescribed proforma before the Hon'ble High Court for kind and sympathetic consideration.

Thanking you.

Date :- 23.11.2020

Your faithfully  
*Amit 23/11/20*  
(Amit Kumar Pande)  
Addl. Distt. & Sesion Judge/  
Spl. Judge Pocso & Rape  
Cases Court No. 1  
Bahraich.  
ID No. UP 6246

Enclosures :- As Above mentioned.



ID NO:- UP6246

PROFORMA OF TRANSFER / STAY APPLICATION-2021  
(SEE APPENDIX "A" TO THE APPLICATION)

- 1. NAME OF THE JUDGESHIP... **BAHRAICH**
- 2. FULL NAME OF THE OFFICER **AMIT KUMAR PANDE**  
(In Block letters)
- 3. NAME & ID OF SPOUSE... **N.A.**  
(In case of Judicial Officer)
- 4. HOME TOWN OF THE OFFICER... **GONDA**
- 5. AT PRESENT POSTED AS **ADDL. DISTRICT JUDGE / SPL. JUDGE RAPE & POCSO BAHRAICH.**
- 6. Date of posting in the Judgeship... **24-02-2018**
- 7. Places of posting during last 6 years with date  
**JAUNPUR - 18-04-12 TO 15-04-15 ; MORADABAD - 18-4-15 TO 22-02-18**

8. NATURE OF TRANSFER (Write "YES" in any one box against options given below)

- (A) Due for transfer (On completion of tenure at headquarter or 2 years tenure outlying court or at Sonbhadra by 31st of the year)
- (B) Stay of transfers (after completion of tenure of 3 years in District or 2 years in an outlying court or at Sonbhadra)
- (C) Premature transfer (before completion of normal tenure of 3 years in District or 2 years tenure in an outlying court or at Sonbhadra)

**YES**

9. CHOICE OF STATIONS (as per guide lines)

- (1) **FAIZABAD** : **SULTANPUR**
- (2) **UNNAO** : **KANPUR NAGAR**
- (3) **SHAHJAHANPUR** : **BAREILLY.**

10. Grounds in support request

**My Mother who is a 76 yrs old widow resides with me. She has been suffering with Arthritis, Hypertension, Hyponatremia, Diabetes and Insomnia/Depression. Recently she suffered Brain Stroke and was admitted in Chandan Hospital and Medanta Hospital Lucknow. Being near to Lko, it was possible to provide timely treatment. She is in constant supervision of Doctors in Lucknow. Hence stay at Bahraich or any station near Lucknow is requested.**

11. Places in U.P. where near & blood related business. **GAHAZIABAD, GAUTAM BODH NAGAR, MEERUT, HAPUR, ALLAHABAD, Lucknow, MATHURA, FIROZABAD.**

12. Number & age of children alongwith places where they are receiving education. **One child (F) - Age - 7 yrs ; studying at BAHRAICH**

13. REMARKS, if any. **Due to critical illness of Mother, stay at Bahraich or any station near Lucknow is most humbly requested.**

**DECLARATION**

I **AMIT KUMAR PANDE**, read and understood the contents of appendix "A" to this application and do hereby declare that the facts mentioned above by me are correct, true and in conformity with the Guide lines laid down by the High Court.

DATED: 23-11-2020

**Amid 23/11/20**  
SIGNATURE OF THE OFFICER

ID NO. UP 6246



प्रेषक,

अमित कुमार पाण्डेय,  
अपर सत्र न्यायाधीश/रेप व पॉक्सो ऐक्ट  
कोर्ट संख्या-१, बहराइच।

सेवा में,

महानिबन्धक,  
माननीय उच्च न्यायालय लखनऊ खण्ड-पीठ,  
लखनऊ। इलाहाबाद

द्वारा,

जनपद न्यायाधीश,  
बहराइच।

विषय: वर्ष २०२१ में होने वाले स्थानान्तरण को स्थगित किये जाने के सम्बन्ध में।  
महोदय,

सादर निवेदन करना है कि माह फरवरी वर्ष २०१८ में, मैंने प्रोन्नत एवं स्थानान्तरित होकर जनपद बहराइच में अपर सत्र न्यायाधीश/फास्ट ट्रैक कोर्ट द्वितीय का पदभार ग्रहण किया है। वर्तमान में मैं जनपद बहराइच में अपर सत्र न्यायाधीश/विशेष न्यायाधीश पाक्सो ऐक्ट एवं रेप केसेज कोर्ट संख्या १ के पद पर कार्यरत हूँ। इस जनपद बहराइच में मेरा तीन वर्ष का कार्यकाल वर्ष २०२१ में पूर्ण हो रहा है। अतः मेरा स्थानान्तरण इस जनपद से अन्यत्र होना है।

महोदय मेरी माता जी, जिनकी उम्र लगभग ७५ वर्ष है, मेरे साथ ही निवास करती है। मेरे पिता जी की मृत्यु वर्ष २०१२ में एक सड़क दुर्घटना में हो चुकी है। मेरी माता जी गम्भीर रूप से बीमार रहती हैं और वे Arthritis, Hyponatremia, Type 2 Diabetes Mellitus, Hypertension एवं Insomnia/Depression जैसी बीमारियों से ग्रसित हैं। विगत दो वर्षों में उन्हें दो बार Stroke (TIA) भी पड़ चुका है जिसका इलाज जनपद लखनऊ में कराया गया और वर्तमान में भी जनपद लखनऊ से उनका इलाज चल रहा है और वे लगातार जनपद लखनऊ के चिकित्सकों की देख-रेख व परामर्श पर रहती हैं। जनपद बहराइच में मेरी नियुक्ति के दौरान वे कई बार गम्भीर रूप से बीमार हुईं और उन्हें जनपद लखनऊ में स्थित चन्दन हास्पिटल एवं मेदान्ता हास्पिटल में भर्ती कराना पड़ा जहाँ उनका इलाज चला। मेरी माता जी जिन बीमारियों से ग्रसित हैं उनका उचित एवं विशिष्ट इलाज जनपद लखनऊ में ही होना सम्भव है। जनपद बहराइच का, लखनऊ के करीब होने के कारण उन्हें समय से उचित इलाज उपलब्ध कराया जा सका। आज भी मेरी माता जी की तबियत खराब रहती है और वे लगातार मेदान्ता अस्पताल लखनऊ के डाक्टरों की निगरानी एवं परामर्श पर हैं। सुलभ सुदर्भ हेतु जनपद लखनऊ में स्थित चन्दन हास्पिटल एवं मेदान्ता हास्पिटल में हुए उनके इलाज के पत्रों की छाया प्रति संलग्न किया जा रहा है।

महोदय वृद्धावस्था होने के कारण एवं लगातार गम्भीर बीमारियों से ग्रसित होने के कारण मुझे अपनी माता जी को लगातार समय-समय पर लखनऊ स्थित चिकित्सकों को दिखाना पड़ता है। जनपद लखनऊ के नजदीक होने के कारण ही, उनका इलाज उचित प्रकार से हो पा रहा है।

अतः विनम्र अनुरोध है कि वर्ष २०२१ में जनपद बहराइच से होने वाले मेरे स्थानान्तरण को एक वर्ष के लिए स्थगित करने वास्ते मेरा प्रत्यावेदन माननीय उच्च न्यायालय के समक्ष सहानुभूतिपूर्वक विचार करने हेतु रखने की महती कृपा करें।

सादर।

भवदीय,

GAMBIAH JUDGESM.

1887-I-8-18 Date 11-11-2020

Forwarded

  
3/ District Judge  
Bihar

दिनांक ११-११-२०२०

संलग्नक उपरोक्तानुसार।

  
(अमित कुमार पाण्डेय)

अपर सत्र न्यायाधीश/रेप व पॉक्सो ऐक्ट  
कोर्ट संख्या-१, बहराइच।





Medanta Holdings Pvt. Ltd.

Medanta Lucknow

Discharge Summary

Patient Name	: Mrs. Krishna Pandey	Patient UHID	: ML10020994
Age	: 76Y	Gender	: Female
Admission Date	: 21/08/2020 16:03	Discharge Date	:
Encounter Type	: Inpatient	Encounter ID	: 20066020
Consultant Incharge	: Dr Ruchita Sharma	Specialty	: Internal Medicine
Location	: 7th floor B wing	Bed No	: B730

### Discharge summary

**Patients Address** : 12/518,INDIRA NAGAR,LUCKNOW,Indira Nagar S.,LUCKNOW,India,226016  
**Date of Discharge** : 26/08/2020  
**Name of Consultant** : Dr Ruchita Sharma  
**Bed No** : B730  
**Reason for admissions** : Medical Management \*

#### Diagnosis & Co-morbidities

Enteric Fever  
Hyponatremia  
Non-Organic Insomnia  
Type 2 Diabetes Mellitus  
Hypertension  
Osteoarthritis (Old)  
COVID-19 NEGATIVE (21.08.2020)

#### Allergies

Not Known

#### Medical History & Presenting Complaints

Mrs. Krishna Pandey, 76 years old female is a known case of Arthritis, Hyponatremia, Type 2 Diabetes Mellitus & Hypertension, presented in Emergency Department with complaints of multiple episodes of vomiting, nausea and abdominal discomfort since 2 days. On evaluation her Sodium Level - 124 (20.08.2020). Now she was admitted here for further evaluation and management.

#### Physical & Systemic Examination

On admission patient was conscious, oriented  
Temp : 98.8°F  
Pulse : 68/min  
RR : 16/min  
BP : 200/90 mmHg  
Chest : Bilateral clear  
P/A : Soft, BS present, No organomegaly; No tenderness  
CNS : No focal neurological deficit  
CVS : S1 & S2 normal

### Investigations

#### Laboratory

Attached

#### Radiology

Attached

Medanta - Lucknow  
Medanta - Mediclinic

✦ Sector - A, Pocket - 1, Shikhar Golf City, Amar Shaheed Path, Lucknow - 228030 ☎ +91 522 4505 050  
✦ B - 25, Ashok Marg, Sikanderbagh Chauraha, Lucknow, UP ☎ +91 522 4257 900, +91 99100 88000

Regd. Office: Medanta Holdings Private Limited, E-18, Defence Colony, New Delhi -110024, India

✉ info@medanta.org

www.medanta.org

Corporate Identity Number - U74140DL2013PTC250579







**Patient Name** : Mrs. Krishna Pandey  
**Age** : 76Y  
**Admission Date** : 21/08/2020 16:03  
**Encounter Type** : Inpatient  
**Consultant Incharge** : Dr Ruchita Sharma  
**Location** : 7th floor B wing

**Patient UHID** : ML10020994  
**Gender** : Female  
**Discharge Date** :  
**Encounter ID** : 20066020  
**Specialty** : Internal Medicine  
**Bed No** : B730

**Course in Hospital**

Patient was admitted under Dr. Ruchita Sharma with above mentioned complaints for which all relevant investigations were done which showed Hb- 12.8 gm/dl, WBC-  $7.82 \times 10^3$  /uL, Platelet Count-  $204 \times 10^3$ /uL, Total Bilirubin- 0.6 mg/dl, Direct Bilirubin- 0.3 mg/dl, SGOT/SGPT- 25/25 U/L, GGT- 34 U/L & Alk Phos.- 102 U/L, Blood Urea- 21 mg/dl, Serum Creatinine- 0.80 mg/dl, Uric acid- 4.3 mg/dl, Serum sodium- 123 mmol/L, Serum Potassium- 3.6 mmol/L. She was started on IV antibiotics, IV fluids along with supportive measures. Her COVID-19 report found negative and patient shifted to ward for further management. Her urine analysis was done which revealed Glucose - 1+, Aerobic C&S Urine (21.08.2020) - No micro-organism grown after 2 days of aerobic incubation. Her Typhidot IgG - Negative, but Typhidot IgM - Positive. USG Whole Abdomen (22.08.2020) showed generalized grade I fatty changes in liver. Cardiology team consult was taken in view of hypertension and they advised for Holter. ECHO screening showed no RWMA, mild concentric LVH, LVEF 55-60%, aortic valve sclerosis, mild AR (Degenerative), mild AR, Trace TR, normal RV systolic function, MIP - Grade I DRA. Patient developed low SPO2 for which Pulmonologist consult was taken and their advice followed. Her HRCT Chest was done on 22.08.2020 which showed left lower lobe pleural thickening, fibrotic changes. In view of increased urinary frequency Uroflowmetry was done which revealed poor effort with mild restriction. Mental Health review was taken for decreased sleep and their advice followed. Her Holter monitoring was done which revealed baseline rhythm is sinus, heart rate variability normal, occasional ventricular ectopic seen in the form of isolated beats. No couplets, no bigeminy, no trigeminy, no triplets. No episode of supraventricular tachycardia seen, no significant pauses / brady event seen, no dynamic ST-T changes seen in channel 1 and 2, occasional 2:1 AV block. During the hospital stay she was managed conservatively with IV antibiotics, IV fluids, nutritional support and other supportive measures. Patient has similar history of recurrent hyponatremia in past, so she was evaluated for the same her cortisol was within normal limit. So cause of hyponatremia was considered to be due to recurrent vomiting due to typhoid is considered. Patient & her family well counselled regarding disease condition. At present, patient is afebrile, hemodynamically stable and accepting orally well. Now she is being discharged in stable condition with following advice and medication.

**Significant Medication Given**

As per record

**Advice on Discharge**

**Discharge Medication**

- Tablet NICARDIA-XL 30 mg twice daily
- Tablet METOLAR-XL 50 mg twice daily
- Tablet JANUVIA 100 mg once daily
- Tablet GLYCOMET-SR 1 gm once daily
- Tablet TELMA 40 mg once daily
- Tablet ECOSPRIN 75 mg once daily at bed time
- Capsule SALT 1 capsule twice daily for 5 days then stop
- Tablet ZIFI 200 mg twice daily for 5 days then stop
- Tablet SOMPRAZ-D 1 tablet once daily before breakfast
- Tablet CLOPITAB 75 mg once daily at bed time
- Tablet SHELICAL 1 tablet twice daily
- Tablet MIRTAZ 7.5 mg once daily at bed time
- Tablet ZOLFRESH 5 mg once daily at bed time
- Tablet TALVAPTAN 15 mg once daily for 7 days
- Tablet LUBRIJOINT 500 mg twice daily
- Syrup DUPHALAC 10 ml once daily at bed time
- Nebulization with DUOLIN twice daily

**Diet**

As advised

**Medanta - Lucknow**  
**Medanta - Medicine**

✦ Sector A, Pocket 1, Sitapuri Gull City, Amar Shaheed Path, Lucknow - 226030 ☎ +91 522 4505 050  
 ✦ B-25, Ashok Marg, Sitapurhigh Chauraha, Lucknow, UP ☎ +91 522 4257 900, +91 99100 88800

Regd. Office: Medanta Holdings Private Limited, E-18, Defence Colony, New Delhi - 110024, India

✉ info@medanta.org

www.medanta.org

Corporate Identity Number - U71111DL2013PTC250579







Patient Name	: Mrs. Krishna Pandey	Patient UHID	: ML10020994
Age	: 76Y	Gender	: Female
Admission Date	: 21/08/2020 16:03	Discharge Date	: ↓
Encounter Type	: Inpatient	Encounter ID	: 20066020
Consultant Incharge	: Dr Ruchita Sharma	Specialty	: Internal Medicine
Location	: 7th floor B wing	Bed No	: B730

**WHEN TO OBTAIN URGENT CARE:**

In case of any problem like:-

1. Fever
2. Loose stools/motions/vomiting or passing black stools like coal tar.
3. Bleeding from any site
4. Chest pain, breathing difficulty, profuse sweating, giddiness, pain in abdomen.
5. Reduced urine output.
6. Severe weakness/severe mouth ulcers.
7. Rash over skin, swelling over body.

**Contact:-** 0522-4505050

**Follow up**

To follow up in Internal Medicine OPD with Dr. Ruchita Sharma after 7 days with Serum Sodium & Potassium reports and with prior appointment.

To follow up in Cardiology OPD after 7 days with prior appointment.

To follow up in Pulmonology OPD with Dr. Rajneesh Kumar Srivastava after 7 days with prior appointment.

To follow up in Mental Health OPD with Dr. Shantanu Bharti after 7 days with prior appointment.

DR. RUCHITA SHARMA  
ASSOCIATE CONSULTANT - DEPARTMENT OF INTERNAL MEDICINE  
MEDANTA - LUCKNOW

Medanta - Lucknow  
Medanta - Mediclinic

- ✦ Sector - A, Pocket - 1, Shikhar Golf City, Amar Shaheed Path, Lucknow - 226030 ☎ +91 522 4505 050
- ✦ B - 25, Ashok Marg, Sikandarbagh Chauraha, Lucknow, UP ☎ +91 522 4257 900, +91 99100 88800

Regd. Office: Medanta Holdings Private Limited, E-18, Defence Colony, New Delhi - 110024, India

✉ info@medanta.in

www.medanta.org

Corporate Identity Number - U74140DL2013FT0298579



PULMONARY FUNCTION TEST

Last name: PAMLEY  
 First name: KRISTINA  
 Date of birth: 7/1/1964  
 Patient id: M: 100,00004

Age: 76 years  
 Height: 154.0 cm  
 Weight: 63.0 kg  
 Gender: female

BMI: 27.0  
 Visit ID: 01  
 Smoker:  
 Diagnosis:

Doc: 07/24/2020 12:30 PM LEX 1.8.3  
 Base: 07/24/2020 12:30 PM LEX 1.8.3

Ambient: 22.9 °C, 1000 hPa, 40%  
 Ambient: 21.1 °C, 1000 hPa, 40%

8/24/2020 12:33 PM LFX 1.8.3  
 Ref. module: ECCS93



		 Pre	Pre % Pred	Post	% Pred	Z-Score	% Change
IC	(L)	1.75	90%	1.25	81%		-39%
FVC	(L)	1.25	74%	1.11	67%		-10%
FVC IN	(L)	1.27	66%	1.20	70%		-6%
FEV1	(L)	1.00	74%	1.13	82%		+12%
FEV1/FVC	(L)	0.80	80%	0.74	79%		-7%
MMEF 25	(L)	0.75	62%	0.79	67%		+7%
MMEF 50	(L)	0.60	60%	0.60	60%		0%
MMEF 75	(L)	0.40	60%	0.44	60%		+10%
PEF	(L)	1.00	60%	1.11	60%		+11%
PIV	(L)	1.15		1.11			-3%
RFI	(L)	1.00		1.00			0%





# CHANDAN HOSPITAL

Add.: Faizabad Road , Near Chinhat Flyover, Vijayant Khand, Gomti Nagar Lucknow-226010  
Email: care@chandanhospital.in Web: www.chandanhospital.in



Patient NAME	: Mrs. KRISHNA PANDEY	UHID	: CH/19/034185
Age/Sex	: 74 YRS Sex : Female	IPDN <sub>o</sub>	: 8686
Mobile No.	: 9648429831	Admission Date	: 29-Oct-2019 3:12 PM
Address	: 12/518,INDIRA NAGAR LKO,,INDIA	Discharge Date	: 31-Oct-2019 2:16 PM
Doctor	: Dr. Laxmi Shankar Singh	Ward	: SPR/Third Floor/320/1

## DISCHARGE SUMMARY

### Diagnosis :

RECURRENT INFARCT/ HYPONATREMIA  
TYPE 2 DM/HTN/GOUTY ARTHRITIS/ CH LBA

### Reason for Admission :

HEADACHE X 1 DAY  
SLURRING OF SPEECH X 1 DAY  
LOWER BACKACHE X 1 DAY

### History Of Present Illness :

AS STATED BY PATIENT'S ATTENDENT PATIENT WAS ASYMPTOMATIC 1 DAY BACK THE SHE DEVELOPED HEADACHE ALONG WITH SLURRING OF SPEECH AND LOWER BACK ACHE.SHE'S A K/C/O T2DM/HTN/GOUTY ARTHRITIS/REC.HYPONATREMIA.

### History of Past Illness :

K/C/O HTN /T2DM/GOUTY ARTHRITIS  
SURGERY FOR FRACTURED HUMERUS 8 YEARS BACK  
CATRACT SURGERY 2 YEARS BACK

### Significant Findings/Course of stay :

PATIENT WAS ADMITTED HERE ON 29/10/19 WITH CHIEF COMPLAINTS OF HEADACHE,SLURRING OF SPEECH, GEN.WEAKNESS,LOWER BACKACHE.FOR WHICH SHE HAS BEEN TREATED HERE ACCORDINGLY.AT THE TIME OF ADMISSION SHE WASCONSCIOUS AND HER VITALS WERE BP-140/90mmHg,HR-65/min,RR-18/min,TEMP-98,SpO2-99%.

### Investigations :

ATTACHED



EMERGENCY NO  
0522-6666666

Oct. 2019





# CHANDAN HOSPITAL

Add.: Faizabad Road, Near Chinhat Flyover, Vijayant Khand, Gomti Nagar Lucknow-226010  
Email: cnre@chandanhospital.in Web: www.chandanhospital.in



Patient NAME	: Mrs. KRISHNA PANDEY	UHID	: CH/19/034185
Age/Sex	: 74 YRS Sex : Female	IPDNo	: 8686
Mobile No.	: 9648429831	Admission Date	: 29-Oct-2019 3:12 PM
Address	: 12/518,INDIRA NAGAR LKO,,INDIA	Discharge Date	: 31-Oct-2019 2:16 PM
Doctor	: Dr. Laxmi Shankar Singh	Ward	: SPR/Third Floor/320/1

### Treatment Given :

- TAB GULVUS-MET 50/1000MG BD
- TAB TELMA 40 MG BD
- TAB ECOSPRIN AV 75/20 HS
- TAB PANTOP OD BBF
- TAB TAPAL ER 50 MG BD
- TAB NEBI 5 MG OD
- TAB SHELCAL HD 1 OD
- CALCETROL SATCHET 60000 UNIT 8 WEEK
- TAB CLOPITAB 75 MG HS
- TAB CILACAR 10 MG OD
- TAB TRIKA 1 MG HS/SOS

### Condition At Discharge :

STABLE

### Treatment Advice on Discharge :

- TAB. GALVUS MET (50/1000) TWICE DAILY ...15 MIN BEFORE MEAL
- TAB. TELMA 40 MG TWICE DAILY (8am) - (4pm)
- TAB. ECOSPRIN AV 75/20 ~~ONCE DAILY~~ ONCE DAILY.
- TAB. CLOPITAB 75 MG ~~ONCE DAILY~~ ONCE DAILY.
- TAB. PANTOCID 40 MG ONCE DAILY
- TAB. TAPAL ER 50 MG TWICE DAILY
- TAB. NEBI 5 MG ONCE DAILY — 10 AM
- TAB. SHELCAL HD ONCE DAILY
- TAB. NUHENZ ONCE DAILY
- TAB. CILACAR 10 MG ONCE DAILY => 1 BD. (8am - 6pm)
- TAB. TRIKA 1 MG HS/SOS
- CALCIROL SATCHET 60 K ONCE WEEKLY WITH WATER
- REGULAR SUGAR/B.P MONITORING
- REVIEW IN NEUROLOGY OPD AFTER 7 DAYS WITH REPORT OF BLOOD SUGAR F...PP

### Follow-up Instructions



EMERGENCY NO.  
0522-6666666

Oct. 2019





# MVT DIAGNOSTIC CENTRE P. LTD.

PATIENT NAME - MS. KRISHNA PANDEY

AGE - 73 YRS / F

REFERRED BY - DR. SANDEEP SINGHAL

DATE - 15 - OCT - 2018

## MRI - BRAIN

IMAGING OF BRAIN DONE USING SPIN ECHO, TURBO SPIN ECHO & FLAIR TECHNIQUES & MULTIPLANAR SEQUENCES WERE OBTAINED USING DEDICATED CP ARRAY HEAD COIL.

Study shows evidence of bilateral basal nuclei, left thalamic, brain stem and periventricular white matter multiple coalescing lacunar chronic infarcts.

Cerebellum and corpus callosum are normally visualized.

Both lateral ventricles, III and IV ventricles are normal.

External spaces, sylvian fissure and sulci over the cortical surfaces are within normal limits. No definite evidence of basal exudate present.

Lower parts of the cranial nerves are normally visualized. Cerebellopontine angle cistern is normally visualized.

Intra, parasellar and suprasellar areas are free. Pituitary gland is normal.

Intracranial vascular structures are normal.

Orbits and retrobulbar areas are normal.

### IMPRESSION:

BILATERAL BASAL NUCLEI, LEFT THALAMIC, BRAIN STEM AND PERIVENTRICULAR WHITE MATTER MULTIPLE COALESCING LACUNAR CHRONIC INFARCTS.

PLEASE - REVIEW WITH CLINICAL FINDINGS.

  
DR. RAVINDRA VIHARI TRIVEDI  
MBBS DMRE IMAGING CONSULTANT  
(REG. NO. 40864)

### ADDRESS :

466, Sector-18,

Opp. LIC Training Center

Ring Road,

Indira Nagar,

Lucknow

### PHONE :

0522-2357300

0522-2355515

7081909999

### E-MAIL :

ravindratrivedi@gmail.com

### INVESTIGATIONS :

MRI

CT SCAN

ULTRASOUND

DIGITAL X-RAY

EEG

EKG

PATHOLOGY

THIS REPORT IS AN INTERPRETATION OF IMAGES AND REQUIRES EXTENSIVE CLINICAL & PATHOLOGICAL ASSESSMENT WITH CORRELATION FOR THE FINAL DIAGNOSIS  
REPORT IS NOT VALID FOR MEDICO LEGAL PURPOSES.





# SARKAR DIAGNOSTICS

Making a difference in patient care

Founder Chairman

Dr. Sabya Sachi Sarkar  
MBBS, MD



An ISO 9001-2008 Certified Organisation

B-307, SECTOR-B, MAHANAGAR, LUCKNOW-226006

PADMA SHRI AWARDEE

Date	19/10/2018	Patient Id	101879372	Age	73 Yrs	Sex	Female
Name	Mrs. KRISHNA PANDEY	Collected					
Ref Dr	Prof NAKUL SINHA MD DM	Authenticated		19/10/2018 12:32:23			

DOPPLER 2D ECHO B/W

## 2D ECHO / M MODE / DOPPLER, PW & CW / COLOUR FLOW IMAGING REPORT

### MEASUREMENTS

(NORMALS)

<b>MITRAL VALVE :</b>	DE	12.0					
	EF Slope	03.0			(50 - 150mm/s)		
	EPSS	04.0			(<9mm)		
	VALVE AREA (MVOA) Perimetry =				cm <sup>2</sup> FHT=	cm <sup>2</sup>	
<b>AORTIC VALVE :</b>	Aortic Root	33.0			(<22 mm/M <sup>2</sup> )		
	Valve Opening	15.0					
<b>LEFT ATRIUM :</b>	Diameter	32.0			(<22 mm/M <sup>2</sup> )		
	LA/AO Ratio	0.97			(≤1.5)		
<b>LEFT VENTRICLE</b>	IVS ED =	11.0	mm, ES =	18.0	mm	EDV =	ml
	LVPW ED =	08.0	mm, ES =	19.0	mm	ESV =	ml
	LVID D =	53.0				(37-56/mm/<28mm/ M <sup>2</sup> )	
	S =	30.0				(22 - 44 mm)	
	<b>EJECTION FRACTION =</b>					(60 ± 7 %)	
	Shortening Fraction =					(24 - 42 %)	
<b>RIGHT VENTRICLE:</b>	ID					(7 - 26/mm/14mm/ M <sup>2</sup> )	

### IMAGING:

MITRAL VALVE	CA+		
AORTIC VALVE	NORMAL		
PULMONARY VALVE	NORMAL	TRICUSPID VALVE	NORMAL
RIGHT VENTRICLE	NORMAL	RIGHT ATRIUM	NORMAL
INTER VENTRICULAR SEPTUM	INTACT	INTER ATRIAL SEPTUM	INTACT

IN CASE OF ANY DISCREPANCY, KINDLY GET YOUR TEST REPEATED

Latest Introduction - NUCLEAR MEDICINE AND LIVER ELASTOGRAPHY

DUAL SOURCE, DUAL ENERGY, HIGH RESOLUTION - 128 SLICE CT SCANNER WITH ALL LATEST APPLICATIONS

16 CHANNEL 3D VOLUME Hdxt 1.5 Tesla Hi - Definition FUNCTIONAL MRI with 3D MULTI - VOXEL Spectroscopy

- MRI ● WHOLE BODY CT SCAN ● WHOLE BODY ULTRASOUND ● HIGH RESOLUTION ULTRASOUND ● EEG ● MAMMOGRAPHY ● PFT ● BMI
- TRANSVAGINAL/TRANSRECTAL & SOFT TISSUE ULTRASOUND ● ENDOSCOPY (Upper & Lower G.I.) ● BRONCHOSCOPY ● TMT & ECG ● VEI
- FETAL COLOUR DOPPLER ● 2D ECHO WITH COLOUR DOPPLER & TISSUE HARMONIC IMAGING ● PERIPHERAL VASCULAR WITH PW & CW PROBE
- 12 CHANNEL DIGITAL HOLTER ● IMAGE INTENSIFIER (IITV) ● MOTORIZED DOUBLE TUBE 500 & 300 mA X-RAY ● COMPUTERISED PATHOLOGY

Contd. 2

TIMING : 9 a.m. To 8 p.m.

SUNDAY : 9 a.m. To 4 p.m.

AMBULANCE AVAILABLE  
P.T.O.





# SARKAR DIAGNOSTICS

*Making a difference in patient care*

Founder Chairman

*Dr. Sabya Sachi Sarkar*

MBBS, MD

PADMA SHRI AWARDEE



An ISO 9001-2008 Certified Organisation

B-307, SECTOR-B, MAHANAGAR, LUCKNOW-226006

Date	19/10/2018	Patient id	101879372	Age	73 Yrs	Sex	Female
Name	Mrs. KRISHNA PANDEY	Collected		Authenticated	19/10/2018 12:32:23		
Ref Dr.	Prof NAKUL SINHA MD DM						

INTRACARDIAC CLOT/VEGETATION/MYXOMA	ABSENT
LEFT ATRIUM	NORMAL
LEFT VENTRICLE	NORMAL
PERICARDIUM	NORMAL
OTHERS	NONE

### LV WALL MOTION ANALYSIS (From Feigenbaum)



	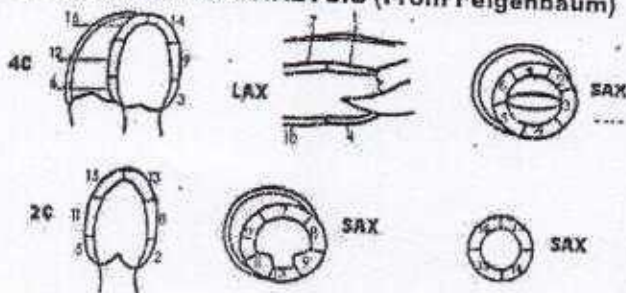 Ant septal	Ant	Lat	Post	Inf	Septal
BASAL	1	2	3	4	5	6
MIDDLE	7	8	9	10	11	12
APICAL	-	13	14	-	15	16
Regional Wall Motion Abnormality		ABSENT				

COLOUR FLOW MAPPING  
NIL

IN CASE OF ANY DISCREPANCY, KINDLY GET YOUR TEST REPEATED

VENTURE OF SARKAR MEDICAL DIAGNOSTIC CENTRE PVT. LTD.

### Latest Introduction - NUCLEAR MEDICINE AND LIVER ELASTOGRAPHY

DUAL SOURCE, DUAL ENERGY, HIGH RESOLUTION - 128 SLICE CT SCANNER WITH ALL LATEST APPLICATIONS  
16 CHANNEL 3D VOLUME Hdxt 1.5 Tesla Hi - Definition FUNCTIONAL MRI with 3D MULTI - VOXEL Spectroscopy

- MRI • WHOLE BODY CT SCAN • WHOLE BODY ULTRASOUND • HIGH RESOLUTION ULTRASOUND • EEG • MAMMOGRAPHY • PFT • BMD
- TRANSVAGINAL/TRANSRECTAL & SOFT TISSUE ULTRASOUND • ENDOSCOPY (Upper & Lower G.I.) • BRONCHOSCOPY • TMT & ECG • VEP
- FETAL COLOUR DOPPLER • 2D ECHO WITH COLOUR DOPPLER & TISSUE HARMONIC IMAGING • PERIPHERAL VASCULAR WITH PW & CW PROBES
- 12 CHANNEL DIGITAL HOLTER • IMAGE INTENSIFIER (IITV) • MOTORIZED DOUBLE TUBE 500 & 300 mA X-RAY • COMPUTERISED PATHOLOGY

TIMING : 9 a.m. To 8 p.m.

SUNDAY : 9 a.m. To 4 p.m.

AMBULANCE AVAILABLE  
P.T.O.

Contd. 3





# SARKAR DIAGNOSTICS

Making a difference in patient care

Founder Chairman

Dr. Sabya Sachi Sarkar

MBBS, MD

PADMA SHRI AWARDEE



An ISO 9001-2008 Certified Organisation

B-307, SECTOR-B, MAHANAGAR, LUCKNOW-226006

Date	19/10/2018	Patient Id	101879372	Age	73 Yrs	Sex	Female
Name	Mrs. KRISHNA PANDEY		Collected				
Ref Dr	Prof NAKUL SINHA MD DM		Authenticated		19/10/2018 12:32:23		

### DOPPLER STUDY

	Velocity M/sec	Flow Pattern	Gradient Peak / Mean	Regurgitation
Mitral Flow	e=0.92 a=1.19	NORMAL		0/4
Aortic Flow	1.08	NORMAL		0/4
Pulmonary flow	1.03	NORMAL		0/4
Tricuspid flow	e=0.65 a=0.46	NORMAL		0/4
OTHERS				
Echo Window :	Good / Fair / Unsatisfactory / Very Poor			

### SUMMARY OF FINDINGS AND ECHOCARDIOGRAPHIC DIAGNOSIS

NOTE: 2D ECHO IS DONE ON HIGH RESOLUTION TISSUE HARMONIC IMAGING WITH ANATOMICAL M MODE & TISSUE DOPPLER.

- \* MITRAL VALVE IS CALCIFIED.
- \* MITRAL REGURGITATION (MILD).
- \* NO REGIONAL WALL MOTION ABNORMALITY OF LEFT VENTRICLE.
- \* DIASTOLIC DYSFUNCTION OF LV (A > E).
- \* TVI SHOWS E/e' IS 18.4.
- \* NORMAL LV SYSTOLIC FUNCTION (LVEF 86%).

DR. RAKESH J. LOTA, MD  
FICA, FCCP, FIAPSC.

\*\*\* End of Report \*\*\*

प  
र  
क  
  
ना  
ह  
प्रौर

VENTURE OF SARKAR MEDICAL DIAGNOSTIC CENTRE PVT. LTD.

### Latest Introduction - NUCLEAR MEDICINE AND LIVER ELASTOGRAPHY

AL SOURCE, DUAL ENERGY, HIGH RESOLUTION - 128 SLICE CT SCANNER WITH ALL LATEST APPLICATIONS  
CHANNEL 3D VOLUME Hdx 1.5 Tesla Hi - Definition FUNCTIONAL MRI with 3D MULTI - VOXEL Spectroscopy

● WHOLE BODY CT SCAN ● WHOLE BODY ULTRASOUND ● HIGH RESOLUTION ULTRASOUND ● EEG ● MAMMOGRAPHY ● PFT ● BMD  
ANSVAGINAL/TRANSRECTAL & SOFT TISSUE ULTRASOUND ● ENDOSCOPY (Upper & Lower G.I.) ● BRONCHOSCOPY ● TMT & ECG ● VEP  
TAL COLOUR DOPPLER ● 2D ECHO WITH COLOUR DOPPLER & TISSUE HARMONIC IMAGING ● PERIPHERAL VASCULAR WITH PW & CW PROBES  
CHANNEL DIGITAL HOLTHER ● IMAGE INTENSIFIER (IITV) ● MOTORIZED DOUBLE TUBE 500 & 300 mA X-RAY ● COMPUTERISED PATHOLOGY.

NG : 9 a.m. To 8 p.m.

SUNDAY : 9 a.m. To 4 p.m.

AMBULANCE AVAILABLE

R.T.O.



ID. NO	RSL/MR/JJ20898	DATE	13/08/2020
PATIENT'S NAME	KRISHNA PANDEY	AGE / SEX	75 Y / F
REFERRED BY	DR. SANDEEP SINGHAL		

## MRI: BRAIN

### IMAGING SEQUENCES (NCMR)

*AXIAL : DIFF, T1, TIRM & TSE T2 Wis. ; SAGITTAL : TSE T2 Wis.; CORONAL : T1Wis.  
3D CISS*

Clinical profile: Right trigeminal neuralgia.

There is evidence of diffuse cortical atrophy involving both cerebral hemispheres with secondary enlargement of supratentorial sulci and cisternal spaces.

Mild periventricular white matter hyperintensities are noted in T2 / TIRM images forming halo around the lateral ventricles suggestive of microangiopathic periventricular ischemic changes. No fresh infarct is seen on DWI.

Both lateral ventricles and third ventricle are prominent, though they are normal in outline and shape. Septum pellucidum is in midline, no midline shift is observed.

Bilateral 5<sup>th</sup> cranial nerves are normally visualized in the cisternal segments. No abnormal vascular loop is seen around the right 5<sup>th</sup> cranial nerve.

Prominent Virchow Robin space is seen in right paramedian region of pons. Old lacunar infarct is seen in left middle cerebellar peduncle. Rest of the brain stem and rest of the cerebellar hemispheres are showing normal morphology, signal intensity and outline. Fourth ventricle is normal in size and midline in position.

Major intracranial dural venous sinuses are showing normal outline and flow void.


Sella, supra-sellar and para-sellar structures are normally visualized.

### IMPRESSION

- Diffuse cerebral atrophy with mild periventricular microangiopathic ischemic changes.
- Old lacunar infarct in left middle cerebellar peduncle.

*Please correlate clinically.*

DR. K. A. MANNAN  
M.D.

  
DR. GAURAV LUTHRA  
M.D.

TRANSCRIBED BY: DMG



Krishna Pandey 75yrs 13.09.2020

DMII + HTN (1 Dr RK Singh) + Depression of MM in R eye  
 2° episode of Hypertensive + on Clopidogrel + Aspirin +  
 Lisinopril + Statin - xh + treated xh long + to be done - (F)  
 Temporal hemianopia seen - 1st time - 1st time - 1st time  
 Trigeminal neuralgia - NNT + Gabapentin

MRI Brain - better than repeat (F) (unstable fracture)  
 - no abnormality seen trigeminal neuralgia

14.08.2020

T All Previous medications continue - with follow up

11.09.2020

Zen Relax (200mg) 1/2 x BID qd - - qd

x 10 days

↓

Zen Relax (200mg) 1 x BID qd

x 10 days

14.09.2020

Consultation Timings :

Mornings

Neera Hospital, Aliganj, Lucknow, Ph.: 9455194551, 9918488444  
 Monday to Saturday - 9 am to 1 pm, Sunday - 9 am to 12 noon.

Evenings

Sec. 18, H No. 17, Indira Nagar, Lucknow, Ph.: (0522) 2356179, 2357192  
 Monday to Friday - 4 pm to 8 pm, Saturday & Sunday - Closed.

For all emergencies, please contact Neera Hospital.

Please check the doctor's availability on mobile no. 9839131413  
 (within working hours) before coming on the date of appointment.

No consultation will be entertained on the phone.

PRESCRIPTION VALID FOR 5 DAYS

Reg. No. : 30189 (U.P.)

परामर्श का समय :

रजि. नं. : 30189 (उ.प्र.)

प्रातः

नीरा अस्पताल, अलीगंज, लखनऊ, फोन : 9455194551, 9918488444

सोमवार से शनिवार - सुबह 9 बजे से 1 बजे, रविवार - सुबह 9 बजे से दोपहर 12 बजे

सांय

सेक्टर 18, घर सं. 17, इन्दिरा नगर, लखनऊ, फोन : (0522) 2356179, 2357192

सोमवार से शुक्रवार - सांय 4 बजे से 8 बजे तक, शनिवार और रविवार - अवकाश।

सभी आपात स्थितियों में नीरा अस्पताल को सम्पर्क करें।

निर्धारित दिन पर आने से पूर्व मोबाइल नं. 9839131413 (कार्य काल के अंतर्गत)

पर डाक्टर की उपस्थिति की पुष्टि कर लें।

फोन पर कोई भी परामर्श नहीं दिया जाएगा।

पर्चे की वैधता 5 दिन



# Practical Management of Diabetes & Thyroid

**Dr. R.K. Singh**

M.B.B.S.

Consultant Physician

New Phone No  
0522-4006310

Valid for 5 days

Regd. No. 27174 (U.P.)

B-1057, Indira Nagar

Lucknow

Tel.: 0522-2353688

S/S

Name.....

Krishna Pandey

Age.....

74

Date.....

16/9/19

F → 89  
RR - 106.

- Galvas-met  
(50, 1000) → Pre Bed

Pre Dinner

Investig. Adv.

4/3 of  
whole  
Abdomen

- Rosukem-A → 0  
(75, 10) HS (रात)

- Zilokem → 0  
(80mg) 1 Tab/DAY

- Nebi (5mg) 1 Tab/DAY

- Becosul PLUS  
100

Pain



Timings : Morn. : 9:00 a.m. to 1:00 p.m.  
Even. : 6:00 p.m. to 9:00 p.m.