



श्री गौरी मल्टी स्पेशलिटी हॉस्पिटल

AN ISO 9001:2015 CERTIFIED HOSPITAL

यू.पी.एस.आई.डी.सी., जैनपुर, नवीपुर, कानपुर देहात

Mobile: 7310106661, 7310106662, 7310106663

Ref No. 07119

Dr. Sanjay Tripathi
M.B.B.S MD
General Medicine
Fellow-Critical Care (AIIMS)
Chief Managing Director
Reg. No. (MCI-65724)

Dr. Jaideep Das
M.B.B.S. DCH
Child & New Born Specialist
Reg. No. MP/MCI-6995

Dr. Prashant Rajput
M.B.B.S. MS. Gen Surgery
Gen & Laparoscopic Surgeon
Reg. No. UPMC-48921

Dr. Meha Singh
M.B.B.S. DNB OBS & Gynae
Gynecologist & Infertility (Specialist)
Reg. No. 68019

Dr. Tushar
M.B.B.S. MS (Ortho)
Orthopedic Surgeon
Reg. No. 65495

Dr. Sandeep Pandey
M.B.B.S. MD, KGMU,
PGDCC, (BHU, IMS)
Intensive Care &
Pain Management Specialist
Reg. No. MCI-44735

Dr. A.K. Singh
M.B.B.S. MS Gen Surgery
Gen Surgeon & Sonologist
Reg. No. UPMC-39308

Dr. Nivedita Gangwani
M.B.B.S. MD. DM. Cardiology
Interventional Cardiologist
Reg. No. 5838

Dr. Shivendra Tiwari
M.B.B.S. (EMO)
Trained in Emergency Management
Reg. No. 48362

Dr. A. N. Sethi
M.B.B.S. D.C.P.
Pathologist
Reg. No. 11558

Dr. Arvind Kumar
(EMO)

Date: 18/11/2020
TO THE HIGHER AUTHORITY RELATED TO JUDICIAL SERVICES

Dear,

Sir/ Madam,

I would like to inform you that Mrs. Mridula Pardey, aged 51 years, W/o Mr. Praveen Kumar Pandey, Addtional District Judge, Kanpur Dehat, R/o Jaudicial Officer Colony, Kanpur Dehat, their treatment is going on in Shri Gauri Multi Speciality Hospital here. she was diagnosed as L.S. spine injury, with traumatic collection / abscess in left gluteal region, LBP, PID, she was injured on 16/09/2018 due to RTA, after this, he got admitted in Fortis hospital Noida she received treatment from 17/9/2018 to 21/09/2018. After this she was treated in other institutes, after this, she has been continuously being treated in our institute since 14/05/20, under us (Dr. Sanjay Tripathi MBBS, MD Medicine, Fellowship Critical Care) Dr. Tushar MBBS MS Ortho orthopedic & Spine Surgeon, sir, I have to inform you that our hospital is equipped with all facilities and team of senior doctors. The doctors concerned with the treatment of their disease are available for treatment here, so there is no need to go for treatment to the other centre, and she will get complete treatment here, due to such a serious injury of Spine it can be dangerous to treavel for long distance. Kindly accept our request to extend the service and tenure of her husband to this station (Dist Court Kanpur Dehat) so that his wife's treatment can run smoothly here and she recovers soon.

Tushar
Dr. Tushar
MBBS
MS Orthopaedic Surgeon
Reg.No. 65495

S. J. Tripathi
Dr. Sanjay Kumar Tripathi
MBBS MD Gen Medicine Gen Physiatry
Fellowship Critical Care Specialist CMO
Shri Gauri Hospital & Trauma Center
Jainpur, Kanpur Dehat
U.P.

[NOT FOR MEDICO LEGAL PURPOSE]

Self attested
Additional District Judge
Kanpur Dehat
24/11/20

Dr. AVANISH RAI

M.B.B.S, M.S (General Surgery)
 D.N.B. (Neuro Surgery- New Delhi)
 Ex Senior Resident (Neuro Surgery)
 (Safdarjung Hospital & Vardhaman Mahavir Medical College - New Delhi)
 LNJP, GB Pant Hospital & Maulana Azad Medical College - New Delhi
 GTB Hospital & UCMS Medical College - New Delhi
 Member - Neurosurgical Society of India
 - A O (Spine)
 - Neurological Society of India



Regd. No. **Mrs MRIDULA PANDEY**
 VNS

Age : 40 Y Sex : F

Date: 24-02-2020
 (2019015541)
 AR - 54

Megpore

Handwritten notes:
 (T) ...
 (T) ...
 (T) ...
 (T) ...
 (T) ...
 (T) ...

Ref. # 0

Resi. Clinic
9.00 am - 11.00 am
 Day Hospital
12.00 pm - 4.00 pm
 DLW-BHU Road, Sunderpur, Varanasi-221005
 B-1/5-6, Ravindrapuri Extension, Assi, Varanasi.
 Phone - 0542-2319256
 Email - avanishrai@yahoo.co.uk

Self Attest
 Addl. Distt. & Sessions Judge
 Court No 7 Kachaur Dehri
 24.11.2019

Ref by Dr.

ONLY EMERGENCY

संदर्भन-प्रपत्र (Referral-Slip)

संयुक्त जिला चिकित्सालय (पुरुष)

अकबरपुर-माती, कानपुर देहात

रोगी का नाम - Smt. Madula Pandey, आयु/लिंग 41 Yr. F.
 पिता/पति का नाम व पता Sh. Baveen Kumar Pandey
 OPD/Indoor No. E 2597 समय 4:40 P.M.
 संदर्भन का दिनांक व समय :- 15-04-2020
 Prov. Diagnosis :- Acute L.B.P. 3 P. 12

MLPC/MLVC Exam	Done	Not done
Poince Informed/Not Informed/Not applicable		
Dying Declaration taken	YES	NO
<u>M/ Jaim 9 (RTA)</u>	<u>16-9-2018</u>	

Investigations Carried out Adv MRI - L.S. Spine
ST. P. Pandey
Dr. P. Pandey
2
3
4

किया गया उपचार P. Jay. Metformin 3000 mg
15 - Enzymac Plus Pro.
100 Powergen MR 1 TB

संदर्भन का कारण I PAN 200g B0 Emphysema
Cerebral 1 packet
Rt Referral to Higher Centre for Investigation & management
&

Countersigned
(Spl. on Call/C.M.S.)

15/4/2020
 Sign & Seat of
 Medical Officer

आंचि० अधिकारी
 जिला चिकित्सालय
 अकबरपुर, कानपुर

Self Attest
15-4-2020
2020

नोट- 01. आकस्मिक संदर्भन को छोड़कर सामान्य संदर्भन में मुख्य चिकित्सा अधिकारी से प्रति इलाखार करा लिया जाए।
 02. अगर Emergency OPD से ही रोगी को उच्च स्तर पर संदर्भित करना अपरिहार्य हो तो भी EMO इसे EOPD में पंजीकृत कर प्राथमिक उपचार अवश्य देंगे।

DR. AVANSHRAI SHUKLA

M.B.S. General Surgery
M.B. General Surgery - New Delhi
Senior Resident (Gen. Surgery)
Postgraduate Hospital & Centre - Maulana Azad Medical College - New Delhi
Senior Resident (Gen. Surgery) - All India Institute of Medical Sciences - New Delhi
Senior Resident (Gen. Surgery) - All India Institute of Medical Sciences - New Delhi
Member - Neurological Society of India
- A.D. (Spine)
- Neurological Society of India

Regd. No.

Date 17.4.2020

Hrudaya Paraly

BP = 130/80 mmHg

1
① Tab Casapin NT
MSOD x 15 day

② Tab Lisinacil 20mg
TAB 600 x 10 day

③ Cap Paracetamol
OD x 15 day

④ Sepi Regon - 1000 BD x 15 day

⑤ Tab Refral - 6
TAB 200 x 3 day

BD - 0 x 3 day

OD - 0 x 3 day

(L-S Belt)

9.00 am - 11.00 am

12.00 pm - 6.00 pm

DLW-BHU Road, Sunderpur, Varanasi-221005
B-1-5-6, Ravindrapuri Extension, Assi, Varanasi.
- 0542-2319266
avanshrai@yahoo.co.uk

Ref by Dr.

Self Referral
24.11.2020

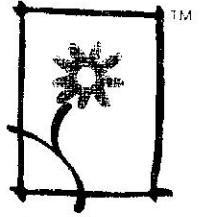

NAME: MRIDULA PANDEY Age/Sex: 40 Yrs/FEMALE MR No.: 1035
Ref. By.: DR.AVANISH RAI Date: 17-Apr.-2020

High resolution MRI was performed on a 1.5 Tesla MR Scanner, Siemens Magnetom
Essenza TIM+DOT (16 channels)

MRI – LUMBAR SPINE/ SCREENING PELVIS

A plain high resolution MRI of the lumbar spine was performed with whole spine screening study. A screening study through the pelvis and S.I. joints was also obtained.

Normal alignment and curvature is seen.

Disc desiccation with mild asymmetric posterior and left paracentral disc bulge is seen at L4-L5 level , indenting thecal sac with partial effacement of left lateral recess. No significant central canal or neural foraminal stenosis is seen. AP diameter of spinal canal is 13mm.

No significant disc herniation is seen at other levels.

The vertebrae show normal marrow signal with preserved height.

The spinal cord and conus are normal. The perivertebral soft tissues are normal. The sagittal bony canal dimensions are within normal limits.

The screening study through the rest of the spine reveals no significant abnormality.

The screening study through the pelvis and S.I. joints does not reveal any significant abnormality.

Remarks:

Disc desiccation with mild asymmetric posterior and left paracentral disc bulge at L4-L5 level , indenting thecal sac with partial effacement of left lateral recess.

The rest of the features are as described.

Dr. Khushboo Pilonia Agrawal
MBBS MD, Consultant Radiologist
Jankharia Imaging Centre (Mumbai)


Dr. Pankaj Jha
MBBS, MD, DNB, MNAMS
DICR, EDIR
SR-L.T.M.M.C. (Mumbai)

Note: (1) This report is NOT valid for medico-legal purpose
(2) In case of any discrepancy due to machine error or typing error, please get it rectified immediately.
Thanks for your kind reference

N.B - High definition quality images enclosed. Please protect from sunlight & moisture

Self Attested
24-11-2020



श्री गौरी मथी स्पेशलिटी हॉस्पिटल

AN ISO 9001:2015 CERTIFIED HOSPITAL

यू.पी.एस.आई.डी.सी., जैनपुर, नवीपुर, कानपुर देहात

Mobile: 7310106661, 7310106662, 7310106663

Ref No.....

Date: 14/5/20

Dr. Sanjay Tripathi
M.B.B.S. MD
General Medicine
Fellow-Critical Care (AIIMS)
Chief Managing Director
Reg. No. (MCI-65724)

Dr. Jaideep Das
M.B.B.S. DCH
Child & New Born Specialist
Reg. No. MP/MCI-6995

Dr. Prashant Rajput
M.B.B.S. MS. Gen Surgery
Gen & Laparoscopic Surgeon
Reg. No. UPMC-48921

Dr. Neha Singh
M.B.B.S. DNB OBS & Gynae
Gynecologist & Infertility (Specialist)
Reg. No. 68019

Dr. Tushar
M.B.B.S. MS (Ortho)
Orthopedic Surgeon
Reg. No. 65495

Dr. Sandeep Pandey
M.B.B.S. MD, KGMU,
PGDCC, (BHU, IMS)
Intensive Care &
Pain Management Specialist
Reg. No. MCI-44735

Dr. A.K. Singh
M.B.B.S. MS Gen Surgery
Gen Surgeon & Sonologist
Reg. No. UPMC-39308

Dr. Ritesh Gangwar
M.B.B.S. MD. DM. Cardiology
Interventional Cardiologist
Reg. No. 5838

Dr. Shivendra Tiwari
M.B.B.S. (EMO)
Trained In Emergency Management
Reg. No. 48362

Dr. A. N. Seth
M.B.B.S. D.C.P.
Pathologist
Reg. No. 11558

Dr. Arvind Kumar
(EMO)

Smt. Meenu Pandey
40 year / R

A OD Spine Gujay - L Pop & PLO

40 having pain in back & neck & upper limbs

of the neck and limbs is relieved
using Active physiotherapy

ortho padic
hyper genus
Dr. Tushar

- T. Gabapin NT - 1 tab
- T. cytra D - 1 tab
- T. roxol SP 1 tab
- T. riacet -
- T. nigranon 00 M?
- T. Defloraal LP 1 tab
- T. rita m 1 tab
- T. none name 1 tab

[NOT FOR MEDICO LEGAL PURPOSE]

Selt Arvind
24/11/2020



श्री गौरी माली स्पेशलिटी हॉस्पिटल

AN ISO 9001:2015 CERTIFIED HOSPITAL

यू.पी.एस.आई.डी.सी., जैनपुर, नवीपुर, कानपुर देहात

Mobile: 7310106661, 7310106662, 7310106663

Ref No.....

Smt. nidula pandey

Date: 20/6/20

Dr. Sanjay Tripathi
M.B.B.S. MD
General Medicine
Fellow-Critical Care (AIIMS)
Chief Managing Director
Reg. No. (MCI-65724)

41 year F

Dr. Jaideep Das
M.B.B.S. DCH
Child & New Born Specialist
Reg. No. MP/MCI-6995

40 lung prob in to be due to lung
numbness in the upper limb
depending edema ⊕
pedal edema ⊕

Dr. Prashant Rajput
M.B.B.S. MS. Gen Surgery
Gen & Laparoscopic Surgeon
Reg. No. UPMC-48921

47 spine surgeon

Dr. Neha Singh
M.B.B.S. DNB OBS & Gynae
Gynecologist & Infertility (Specialist)
Reg. No. 68019

- to be due to 3 year back

Dr. Tushar
M.B.B.S. MS (Ortho)
Orthopedic Surgeon
Reg. No. 65495

Diagnosed as - L5 spine guy

Dr. Sandeep Pandey
M.B.B.S. MD, KGMU,
PGDCC, (BHU, IMS)
Intensive Care &
Pain Management Specialist
Reg. No. MCI-44735

5 last 5 PMO

2
2

Dr. A.K. Singh
M.B.B.S. MS Gen Surgery
Gen Surgeon & Sonologist
Reg. No. UPMC-39308

T. Nigraurova at per o

T. niro let - in

Dr. Ritesh Gangwar
M.B.B.S. MD. DM. Cardiology
Interventional Cardiologist
Reg. No. 5838

Secret T. ketanova 60k
an in ok

Dr. Shivendra Tiwari
M.B.B.S. (EMO)
Trained In Emergency Management
Reg. No. 48362

T. bo at trac o

T. serodol sp o

Dr. A. N. Seth
M.B.B.S. D.C.P.
Pathologist
Reg. No. 11558

T. g o o - in

Dr. Arvind Kumar
(EMO)

h

[NOT FOR MEDICO LEGAL PURPOSE]

Smt. Anamika
24-11-2020



श्री गौरी मत्नी स्पेशलिटी हॉस्पिटल

AN ISO 9001:2015 CERTIFIED HOSPITAL

यू.पी.एस.आई.डी.सी., जैनपुर, नवीपुर, कानपुर देहात

Mobile: 7310106661, 7310106662, 7310106663

Ref No.....

Date: 24/7/20

Dr. Sanjay Tripathi
M.B.B.S. MD
General Medicine
Fellow-Critical Care (AIIMS)
Chief Managing Director
Reg. No. (MCI-65724)

Dr. Jaideep Das
M.B.B.S. DCH
Child & New Born Specialist
Reg. No. MP/MCI-6995

Dr. Prashant Rajput
M.B.B.S. MS. Gen Surgery
Gen & Laparoscopic Surgeon
Reg. No. UPMC-48921

Dr. Neha Singh
M.B.B.S. DNB OBS & Gynae
Gynecologist & Infertility (Specialist)
Reg. No. 68019

Dr. Tushar
M.B.B.S. MS (Ortho)
Orthopedic Surgeon
Reg. No. 65495

Dr. Sandeep Pandey
M.B.B.S. MD, KGMU,
PGDCC, (BHU, IMS)
Intensive Care &
Pain Management Specialist
Reg. No. MCI-44735

Dr. A.K. Singh
M.B.B.S. MS Gen Surgery
Gen Surgeon & Sonologist
Reg. No. UPMC-39308

Dr. Ritesh Gangwar
M.B.B.S. MD. DM. Cardiology
Interventional Cardiologist
Reg. No. 5838

Dr. Shivendra Tiwari
M.B.B.S. (EMO)
Trained In Emergency Management
Reg. No. 48362

Dr. A. N. Seth
M.B.B.S. D.C.P.
Pathologist
Reg. No. 11558

Dr. Arvind Kumar
(EMO)

Smt. Anindita Pandey
41 year old F

Present by
- Dr. Tushar / Mr. Sanjay
(MS)

Δ

- Boiled water

T. Megaloblastic NT - L / x 100

T. Hyper B - v

T. Neuroxia NR - L / x 100

T. Prostaglandin L / x 100

T. Bone marrow - v
MC
MC / x 100

Mr. Sandeep Pandey

Dr. Sanjay & Dr. Tushar

Long duration in low back upper
- limb

No - any neurological deficit -

- long and history in low back

up and present - no fever in up
L1 level sign

MRI full = Disc desiccation
with mild compression post
permanental + in both levels

[NOT FOR MEDICO LEGAL PURPOSE]

Selti AH 2020
24-11-2020



श्री गौरी मल्ही स्पेशलिटी हॉस्पिटल

AN ISO 9001:2015 CERTIFIED HOSPITAL

यू.पी.एस.आई.डी.सी., जैनपुर, नवीपुर, कानपुर देहात
Mobile: 7310106661, 7310106662, 7310106663

Ref No.....

Indira Pandey Date: 31/8/20

89 year IF

△

C/o - heavy pain in both lower limb.
- numbness in both upper & lower limb.
- depending edema ⊕
- pedal edema on feet

Acc - hyp spine injury trauma
3 years back

CBC

RBS

RF?

LF?

73 74 75H

diastolic conduction (intercal
abscess - spreaded &
treated then cured)

MRI showing -

Lipid profile ✓

Disc desiccation with
mild myeloma path left para
central disc bulge L4 L5 - parlier
Left low back.

75 heavy power against gravity ⊕

- cup ⊕

with tenderness in left distal area

- New spine layer per

Dr Gulsan (numbers)

Dr. Sanjay Tripathi

M.B.B.S. MD

General Medicine

Fellow-Critical Care (AIIMS)

Chief Managing Director

Reg. No. (MCI-65724)

Dr. Jaideep Das

M.B.B.S. DCH

Child & New Born Specialist

Reg. No. MP/MCI-6995

Dr. Prashant Rajput

M.B.B.S. MS. Gen Surgery

Gen & Laparoscopic Surgeon

Reg. No. UPMC-48921

Dr. Neha Singh

M.B.B.S. DNB OBS & Gynae

Gynecologist & Infertility (Specialist)

Reg. No. 68019

Dr. Tushar

M.B.B.S. MS (Ortho)

Orthopedic Surgeon

Reg. No. 65495

Dr. Sandeep Pandey

M.B.B.S. MD, KGMU,

PGDCC, (BHU, IMS)

Intensive Care &

Pain Management Specialist

Reg. No. MCI-44735

Dr. A.K. Singh

M.B.B.S. MS Gen Surgery

Gen Surgeon & Sonologist

Reg. No. UPMC-39308

Dr. Ritesh Gangwar

M.B.B.S. MD. DM. Cardiology

Interventional Cardiologist

Reg. No. 5838

Dr. Shivendra Tiwari

M.B.B.S. (EMO)

Trained In Emergency Management

Reg. No. 48362

Dr. A. N. Seth

M.B.B.S. D.C.P.

Pathologist

Reg. No. 11558

Dr. Arvind Kumar

(EMO)

[NOT FOR MEDICO LEGAL PURPOSE]

Self Auth
24-11-2020

Q

⑤x ✓ T. zoroastri - NR L_2 / x ① ✓
detrital

✓ T. zoroastri - ✓
and detrital

✓ T. zoroastri L_2 / x 150

✓ T. zoroastri L_2 / x 100

✓ T. zoroastri - ✓ x ①

~~✓ T. zoroastri L_2 / x ①~~

~~✓ T. zoroastri L_2 / x 100~~

~~✓ T. zoroastri - ✓~~

✓ T. zoroastri - ✓ detrital

- L1 best application

- Dynatrac 1600 L_2

Selt Attenu
Date: 20/11/2022
Time: 11:20 AM

✓



श्री गौरी मत्नी स्पेशलिटी हॉस्पिटल

AN ISO 9001:2015 CERTIFIED HOSPITAL

यू.पी.एस.आई.डी.सी., जैनपुर, नवीपुर, कानपुर देहात

Mobile: 7310106661, 7310106662, 7310106663

Ref No.....

Date: 19/9/20

Dr. Sanjay Tripathi
M.B.B.S. MD
General Medicine
Fellow-Critical Care (AIIMS)
Chief Managing Director
Reg. No. (MCI-65724)

Dr. Jaideep Das
M.B.B.S. DCH
Child & New Born Specialist
Reg. No. MP/MCI-6995

Dr. Prashant Rajput
M.B.B.S. MS. Gen Surgery
Gen & Laparoscopic Surgeon
Reg. No. UPMC-48921

Dr. Neha Singh
M.B.B.S. DNB OBS & Gynae
Gynecologist & Infertility (Specialist)
Reg. No. 68019

Dr. Tushar
M.B.B.S. MS (Ortho)
Orthopedic Surgeon
Reg. No. 65495

Dr. Sandeep Pandey
M.B.B.S. MD, KGMU,
PGDCC, (BHU, IMS)
Intensive Care &
Pain Management Specialist
Reg. No. MCI-44735

Dr. A.K. Singh
M.B.B.S. MS Gen Surgery
Gen Surgeon & Sonologist
Reg. No. UPMC-39308

Dr. Ritesh Gangwar
M.B.B.S. MD. DM. Cardiology
Interventional Cardiologist
Reg. No. 5838

Dr. Shivendra Tiwari
M.B.B.S. (EMO)
Trained In Emergency Management
Reg. No. 48362

Dr. A. N. Seth
M.B.B.S. D.C.P.
Pathologist
Reg. No. 11558

Dr. Arvind Kumar
(EMO)

Suati mudeka parakey
41 year

Δ 0W L's spine geyceep v PPO v CRP

- Bend in Back pain

- are muscle weakness

?

T - modol P 66 / + 6

T. Narsent - 1 / 100

T. megrawana 100 - 1 / 100

T. Bone scan L5 / 1 x 100

Scant. v 100 m 100

self ~~stated~~
24/11/2022

S

[NOT FOR MEDICO LEGAL PURPOSE]



श्री गौरी मल्नी स्पेशलिटी हॉस्पिटल

AN ISO 9001:2015 CERTIFIED HOSPITAL

यू.पी.एस.आई.डी.सी., जैनपुर, नवीपुर, कानपुर देहात

Mobile: 7310106661, 7310106662, 7310106663

Ref No.....

Date: 24/10/20

Dr. Sanjay Tripathi
M.B.B.S. MD
General Medicine
Fellow-Critical Care (AIIMS)
Chief Managing Director
Reg. No. (MCI-65724)

Dr. Jaideep Das
M.B.B.S. DCH
Child & New Born Specialist
Reg. No. MP/MCI-6995

Dr. Prashant Rajput
M.B.B.S. MS. Gen Surgery
Gen & Laparoscopic Surgeon
Reg. No. UPMC-48921

Dr. Neha Singh
M.B.B.S. DNB OBS & Gynae
Gynecologist & Infertility (Specialist)
Reg. No. 68019

Dr. Tushar
M.B.B.S. MS (Ortho)
Orthopedic Surgeon
Reg. No. 65495

Dr. Sandeep Pandey
M.B.B.S. MD, KGMU,
PGDCC, (BHU, IMS)
Intensive Care &
Pain Management Specialist
Reg. No. MCI-44735

Dr. A.K. Singh
M.B.B.S. MS Gen Surgery
Gen Surgeon & Sonologist
Reg. No. UPMC-39308

Dr. Ritesh Gangwar
M.B.B.S. MD. DM. Cardiology
Interventional Cardiologist
Reg. No. 5838

Dr. Shivendra Tiwari
M.B.B.S. (EMO)
Trained In Emergency Management
Reg. No. 48362

Dr. A. N. Seth
M.B.B.S. D.C.P.
Pathologist
Reg. No. 11558

Dr. Arvind Kumar
(EMO)

Smt. Anindita Pandey

A ENT Ls spine injury ✓ L4/5 or
L5/S1 (Ls level) P20
und faw
conf. 2
on chest
- 2 ribs on L1/2
- 2 ribs on L2/3
- 2 ribs on L3/4
- 2 ribs on L4/5
T. Bone scan L 8
T. Dolo + ro G (L4/5)

Perp (L1) 1 cm in

Smt. Anindita
24/10/20

[NOT FOR MEDICO LEGAL PURPOSE]